

LETTERS TO THE EDITOR

Herpes zoster and alopecia areata following mRNA BNT162b2 COVID-19 vaccine: Controversial immune effects

Dear Editor,

The Severe acute respiratory syndrome coronavirus 2 (SARS-CoV-2) pandemic spread over the world in 2019. Research advances have been produced vaccines to contain morbidity and mortality associated with COVID-19 and in order to stop viral transmission.¹ The Pfizer-BioNTech-162b2 is one of the most inoculated vaccines in Italy. Particularly, the mRNA-162b2 vaccine is a lipid nanoparticle-encapsulated mRNA-based vaccine that encodes the prefusion stabilized full-length spike protein of the SARS-CoV-2.¹ Due to vaccination, adverse effects were classified in early and delayed reactions. The first one usually occurs with messenger RNA (mRNA) COVID-19 vaccines within the first 30 min after the vaccination and can likely be interpreted as immunoglobulin E-mediated hypersensitivity. Delayed cutaneous adverse events reported are injection site inflammation (the most frequent one) followed by other rare reactions.²

To date in literature, there are reported few cases of delayed cutaneous reactions, such as delayed urticaria, an erythema multiforme like eruption, eczematous eruptions, generalized pruritic morbilliform, urticarial vasculitis and leukocytoclastic vasculitis.² Both for immediate and delayed reactions it could be useful to perform skin testing to demonstrate the culprit role of vaccine.² Few cases of bullous pemphigoid up to more unusual reactions, for example, erythromelalgia, pernio/chilblains, filling reactions and pityriasis rosea-like rashes have also been reported.³⁻⁵

Here, we report a case of child who presented alopecia areata and herpes zoster.

after the second dose of the vaccine (Pfizer-BioNTech-162b2). At our clinical output, a 7-year-old girl presented with erythematous and vesiculous unilateral lesions localized mainly to the trunk associated with a burning sensation (Figure 1). Contextually, physical examination showed a nonscarring alopecic patch localized on occipital region with foci of hair regrowth. (Figure 2).

During anamnesis, parents referred that both manifestations (alopecia areata and Herpes zoster) begin 20 days after the inoculation of the second dose of Pfizer-162b2. Clinical history was negative for other disease, and she does not take drugs. Laboratory tests were performed (all negative), in particular we evaluated IgM for Varicella Virus which was negative.

The temporal correlation of the onset of these two diseases after vaccination and the absence of concomitant events and the laboratory tests negative allows us to relate these events. The underlying mechanisms that would explain the onset of these two diseases are still being studied: on the one hand probably, the COVID-19 vaccine may cause some immunomodulation that allows VZV to escape from its latent phase,⁶ on the contrary, the occurrence of alopecia areata could be explained by a possible trigger role of vaccination leading to an autoimmune response in predisposed individuals as already described in the literature.^{7,8}

To our knowledge, there are no cases described in the literature reporting two reactions at the same time after vaccination. We would like to emphasize that we consider it essential and unavoidable that vaccination be carried out even though it may be related to some reactions such as our case because the efficacy and safety far



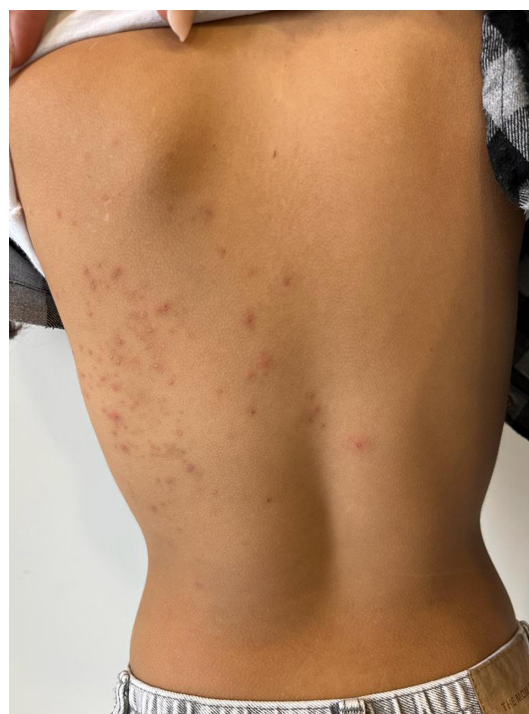

FIGURE 1 Erythematous and vesiculous unilateral lesions localized mainly to the trunk associated with a burning sensation



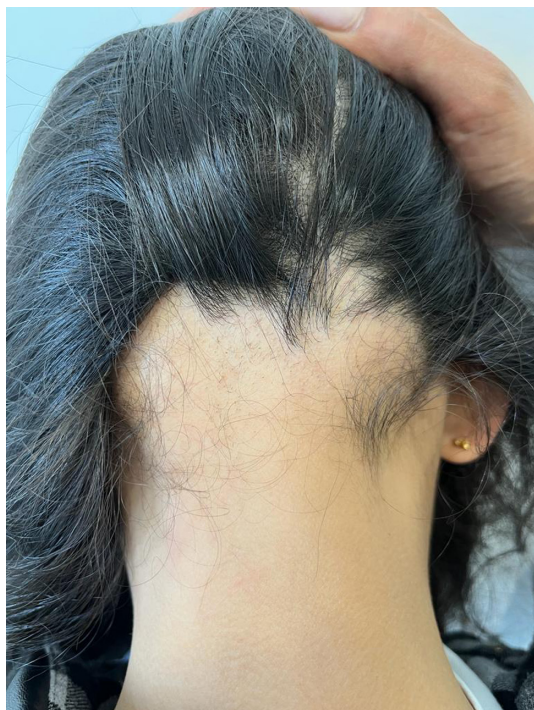

FIGURE 2 An alopecic patch localized on occipital region with foci of hair regrowth

outweigh the possible side effects. Certainly, further studies are still needed to confirm our hypothesis.

AUTHOR CONTRIBUTIONS

Martora Fabrizio: data curation, formal analysis, investigation, visualization, writing-original draft preparation, writing - review & editing. **Luigi Fornaro:** conceptualization, validation, visualization, writing-original draft preparation, writing - review & editing. **Fabbrocini Gabriella:** conceptualization, validation, visualization, writing-review & editing, supervision. **Vincenzo Picone:** data curation, formal analysis, investigation, visualization, writing-original draft preparation, writing - review & editing. **Dario Marasca:** data curation, formal analysis, investigation. **Maurizio Gargiulo:** data curation, formal analysis, investigation. **Maria Carmela Annunziata:** data curation, formal analysis, investigation. **Claudio Marasca:** data curation, formal analysis, investigation, visualization, writing-original draft preparation, writing - review & editing. All authors read and approved the final version of the manuscript.

KEYWORDS

alopecia areata, COVID-19, herpes zoster, vaccine

CONFLICT OF INTEREST

None to declare.

DATA AVAILABILITY STATEMENT

Data sharing not applicable to this article as no datasets were generated or analyzed during the current study.

ETHICAL APPROVAL

The authors confirm that the ethical policies of the journal, as noted on the journal's author guidelines page, have been adhered to. No ethical approval was required as this is a review article with no original research data.

INFORMED CONSENT

The patients in this manuscript have given written informed consent to publication of their case details.

Fabrizio Martora MD¹

Luigi Fornaro MD¹

Vincenzo Picone MD¹

Dario Marasca MD²

Maurizio Gargiulo MD³

Maria Carmela Annunziata MD¹

Gabriella Fabbrocini PROF-MD¹

Claudio Marasca MD¹

¹Dermatology Unit, Department of Clinical Medicine and Surgery, University of Naples Federico II, Naples, Italy

²Department of Dentistry, University Hospital Federico II, Naples, Italy

³Unit of Maxillofacial Surgery, Department of Medicine and Surgery, A. Cardarelli Hospital, Naples, Italy

Correspondence

Fabrizio Martora, Section of Dermatology - Department of Clinical Medicine and Surgery, University of Naples Federico II, Via Pansini 5, 80131 Napoli, Italy.

Email: fabriziomartora92@libero.it

ORCID

Fabrizio Martora <https://orcid.org/0000-0003-2523-050X>

Vincenzo Picone <https://orcid.org/0000-0002-8137-8392>

Gabriella Fabbrocini <https://orcid.org/0000-0002-0064-1874>

REFERENCES

- Francis AI, Ghany S, Gilkes T, Umakanthan S. Review of COVID-19 vaccine subtypes, efficacy, and geographical distributions. *Postgrad Med J*. 2022;98(1159):389-394. doi:10.1136/postgradmedj-2021-140654
- McMahon DE, Amerson E, Rosenbach M, et al. Cutaneous reactions reported after Moderna and Pfizer COVID-19 vaccination: a registry-based study of 414 cases. *J Am Acad Dermatol*. 2021;85(1):46-55. doi:10.1016/j.jaad.2021.03.092
- Martora F, Fabbrocini G, Marasca C. Pityriasis rosea after Moderna mRNA-1273 vaccine: a case series. *Dermatol Ther*. 2022;35(2):e15225. doi:10.1111/dth.15225
- Picone V, Martora F, Fabbrocini G, Marano L. "Covid arm": abnormal side effect after Moderna COVID-19 vaccine. *Dermatol Ther*. 2022;35(1):e15197. doi:10.1111/dth.15197
- Martora F, Picone V, Fornaro L, Fabbrocini G, Marasca C. Can COVID-19 cause atypical forms of pityriasis rosea refractory to conventional therapies? *J Med Virol*. 2022;94(4):1292-1293. doi:10.1002/jmv.27535

6. Martora F, Fabbrocini G, Picone V. A case of herpes zoster ophthalmicus after third dose of Comirnaty (BNT162b2 mRNA) vaccine. *Dermatol Ther*. 2022;35(5):e15411. doi:10.1111/dth.15411
7. May Lee M, Bertolani M, Pierobon E, Lotti T, Feliciani C, Satolli F. Alopecia areata following COVID-19 vaccination: vaccine-induced autoimmunity? *Int J Dermatol*. 2022;61(5):634-635. doi:10.1111/ijd.16113
8. Martora F, Fabbrocini G, Nappa P, Megna M. Impact of the COVID-19 pandemic on hospital admissions of patients with rare diseases: an experience of a southern Italy referral center. *Int J Dermatol*. 2022;61(7):e237-e238. doi:10.1111/ijd.16236