



Since January 2020 Elsevier has created a COVID-19 resource centre with free information in English and Mandarin on the novel coronavirus COVID-19. The COVID-19 resource centre is hosted on Elsevier Connect, the company's public news and information website.

Elsevier hereby grants permission to make all its COVID-19-related research that is available on the COVID-19 resource centre - including this research content - immediately available in PubMed Central and other publicly funded repositories, such as the WHO COVID database with rights for unrestricted research re-use and analyses in any form or by any means with acknowledgement of the original source. These permissions are granted for free by Elsevier for as long as the COVID-19 resource centre remains active.

Journal Pre-proof

Pulmonary embolism with junctional tachycardia: A serious complication after COVID-19 vaccination

Chaymae miri, Amine Bouchlarhem, Soumia boulouiz, Noha El ouafi, Zakaria Bazid



PII: S2049-0801(22)00743-9

DOI: <https://doi.org/10.1016/j.amsu.2022.103983>

Reference: AMSU 103983

To appear in: *Annals of Medicine and Surgery*

Received Date: 29 April 2022

Revised Date: 7 June 2022

Accepted Date: 8 June 2022

Please cite this article as: miri C, Bouchlarhem A, boulouiz S, El ouafi N, Bazid Z, Pulmonary embolism with junctional tachycardia: A serious complication after COVID-19 vaccination, *Annals of Medicine and Surgery* (2022), doi: <https://doi.org/10.1016/j.amsu.2022.103983>.

This is a PDF file of an article that has undergone enhancements after acceptance, such as the addition of a cover page and metadata, and formatting for readability, but it is not yet the definitive version of record. This version will undergo additional copyediting, typesetting and review before it is published in its final form, but we are providing this version to give early visibility of the article. Please note that, during the production process, errors may be discovered which could affect the content, and all legal disclaimers that apply to the journal pertain.

© 2022 The Author(s). Published by Elsevier Ltd on behalf of IJS Publishing Group Ltd.

Pulmonary embolism with junctional tachycardia: a serious complication after COVID-19 vaccination

**Chaymae miri^{1,2}, Amine Bouchlarhem^{1,2}, Soumia boulouiz^{1,2}, Noha El ouafi^{1,2}
Zakaria Bazid^{1,2}**

¹ Faculty of Medicine and Pharmacy, Mohammed Ist University, Oujda, Morocco

² Department of Cardiology, Mohammed VI University Hospital Mohammed I University Oujda Morocco.

Corresponding author:

Chaymae Miri

Tel: + 2120642893551

Email: <mailto:aminbouchlarhem63@gmail.com>mirichaymae@gmail.com

ABSTARCT

Introduction: the association between the development of a thromboembolic event following COVID-19 vaccination is very rare, it represents less than 0.1% of vaccinated cases. Until now this association remains to be discussed.

Case presentation: A 49-year-old man presented to the Emergency Department a 7-day after receiving her second dose of BNT162b2 mRNA COVID-19 (Pfizer-BioNTech), and he was diagnosed with pulmonary embolism (PE) with junctional tachycardia on ECG. The biological workup showed an increase in CRP with elevated D-dimer, but no abnormalities in cardiac markers, including troponin and BNP, the COVID-19 testing was negative and absence of thrombocytopenia. The patient was put under curative anticoagulation by rivaroxabon.

Discussion: Studies have reported the association of venous thrombosis after administration of the COVID-19 vaccine with negative FP4 antibodies and normal platelet count which is similar with our patient. Moreover, spike proteins generated by mRNA vaccines can produce a pro-inflammatory state, a cascade of events guiding to endothelial dysfunction and afterwards to the development of venous thrombosis.

Conclusion: All the same that some studies association COVID-19 immunizations to the development of VTE, we nevertheless recommend COVID-19 vaccination, due to the rarity of these events, compared to the hypercoagulable effects and other serious complications of COVID-19 infection.

KEY WORDS

COVID-19 ; Vaccin ; Pulmonary embolism ; Pharmacovigilance

INTRODUCTION

Severe Acute Respiratory Syndrome Coronavirus 2 (SARS-CoV-2) was declared a global health emergency and it was having a negative impact on the global economy. COVID-19 vaccines were developed as a result of coordinated global efforts, they were intended for public administration and are now widely available [1]. The vaccines have been shown to be safe and effective in reducing serious infections, hospitalizations and deaths [2,3]. However, some cardiovascular adverse effects have been demonstrated in the situation of SARS-CoV-2 RNA vaccination, such as cerebral venous sinus thromboembolism, portal vein thrombosis and lower limbs and among them pulmonary embolism. (EP). [4]

With the frequency number of suspected COVID vaccine-associated thrombosis rises, we report extensive thromboembolism in a 59-year-old man that occurred 7 days after receiving the first dose of the BNT162b2 Pfizer-BioNTech mRNA vaccine.

CASE PRESENTATION

We report the case of a 49-year-old man, with no medical history, admitted to the emergency department for the management of acute respiratory failure 7 days after receiving the second dose of the Pfizer COVID-19 vaccine 4 days before. On admission, the patient was hemodynamically and neurologically stable, dyspneic with a respiratory rate of 28 cpm/min and a room air SpO₂% of 92%, T°=38.7, weight 95kg with a height of 1.76cm and a BMI of 31.96kg/m². The examination was unremarkable. ECG found a junctional tachycardia with a HR at 156 bpm (**Figure 1**), An echocardiography is performed objectifying an aspect of acute pulmonary heart with dilatation of the right cavities with right ventricular dysfunction. Given the suspicion of a pulmonary embolism with an intermediate clinical probability (Welles score of 4.5) with an increase in D-

dimer levels, a thoracic angioscanner with injection was performed confirming the presence of a proximal right pulmonary embolism (**Figure 2**). The biological workup showed an increase in CRP, but no abnormalities in cardiac markers, including troponin and BNP, the COVID-19 testing was negative and absence of thrombocytopenia.

The history did not indicate any recent bed rest, prolonged travel or surgery in the last 3 months, and given the notion of vaccination and the reports published in this sense, a causal link was made between the vaccination and the pulmonary embolism.

The patient was put under curative anticoagulation by rivaroxaban, with a good initial clinical evolution, the junctional tachycardia was regressed spontaneously in sinus rhythm. A report was made to the pharmacovigilance center. and the patient is discharged home and he is followed in consultation with a control 3 months after his release.

DISCUSSION

In the fight against the COVID-19 pandemic, a collective vaccination campaign is critical. Several vaccines, including Pfizer's (BNT162b2mRNA), Moderna's (mRNA-1273), J&J's (Ad26.COV2.S), and AstraZeneca's (AZD1222), have been approved as a result of these efforts. Nevertheless, adverse effects have been observed following vaccine injections. Rare undesirable damage has been reported such as myocarditis, pericarditis, vascular syndromes, thrombosis complication and other diseases [5,6,7,8,9].

The association between COVID-19 vaccine and thromboembolic complication is increasingly demonstrated in the literature. The timing of vaccination with the development of thrombosis is nonspecific. Thrombosis can develop within the first 7–10 days[10]. Our case involves a patient who had PE 7 days after

receiving the second dose of the Pfizer vaccination and who had no other recognized risk factors for developing PE. Several nations have documented a rare thromboembolic events, more often deep venous thrombosis (DVT) and pulmonary embolism (PE), which occurred 7–14 days following vaccination with specific COVID-19 vaccines and were either linked or not with thrombocytopenia. [11]

Scientific research are discussing the relevance of vaccine-induced thrombotic thrombocytopenia (VITT) in the thrombosis episodes after COVID-19 vaccination. The VITT condition is intentionally similar to heparin-induced thrombocytopenia (HIT)[12], because it is characterized by a positive anti-platelet factor 4 (PF4) IgG antibodies. However, some cases show that VITT can occur following receiving the mRNA-1273 vaccination [13,14]. Unfortunately, the factor 4 was not verified in our patient to assess the VITT.

Some studies have discussed the resemblance between COVID-19 vaccines and virus COVID-19. COVID-19 infection leads to a major thrombotic state proven by several studies, the same thrombogenic effect can occur after vaccination, the mechanism of which remains unknown until now. Moreover, spike proteins generated by mRNA vaccines can produce a pro-inflammatory state, a cascade of events leading to endothelial dysfunction and afterwards to the development of venous thrombosis [15].

Indeed, our patient had no risk factor predisposing to the development of acute venous thrombosis, in particular pulmonary embolism, and he tested negative for COVID-19 infection, however the development of this thrombosis due to the mRNA-1273 vaccine is the most reasonable explanation. The formation of emboli may be secondary to a cause other than VITT, with a predilection for the venous circuit after mRNA vaccination. Studies have reported the association of venous thrombosis after administration of the COVID-19 vaccine with negative

FP4 antibodies and normal platelet count which is similar with our patient. [16,15].

The SCARE guildlines were used in the writing of this paper [17].

CONCLUSION

Despite the fact that some studies association COVID-19 immunizations to the development of VTE, we nevertheless recommend COVID-19 vaccination, due to the rarity of these events, fewer than 0.01 percent of the overall vaccinated population has been affected. Compared to the hypercoagulable effects and other serious complications of COVID-19 infection are well established by several studies and in the literature. further research is needed to better assess the causality and specificity between vaccine-induced thromboembolism and take into account patient characteristics.

CONSENT FOR PUBLICATION

Written informed Consent was obtained from the Child's patients for publication of this case report and accompanying images. A copy of the written consent is available for review by the Editor-in-Chief of this journal on request.

FUNDING

This research did not receive any specific grant from funding agencies in the public, commercial, or not-for-profit sectors

CONFLICTS OF INTEREST

The authors declare no conflicts of interest

PROVENANCE AND PEER REVIEW

Not commissioned, externally peer reviewed.

REFERENCES

- [1] . M.C. Castells, E.J. Phillips. Maintaining safety with SARS-CoV-2 vaccines. *N. Engl. J. Med.*, 384 (7) (2021), pp. 643-649, [10.1056/NEJMr2035343](https://doi.org/10.1056/NEJMr2035343)
- [2] . Vaccine efficacy, effectiveness and protection .n.d
[.https://www.who.int/news-room/feature-stories/detail/vaccine-efficacy-effectiveness-and-protection](https://www.who.int/news-room/feature-stories/detail/vaccine-efficacy-effectiveness-and-protection), Accessed 27th Aug 2021
- [3] . K. Ramanathan, D. Antognini, A. Combes, *et al.* Planning and provision of ECMO services for severe ARDS during the COVID-19 pandemic and other outbreaks of emerging infectious diseases. *Lancet Respir Med*, 8 (5) (2020), pp. 518-526, [10.1016/S2213-2600\(20\)30121-1](https://doi.org/10.1016/S2213-2600(20)30121-1)
- [4] . M.J. Jabagi, J. Botton, M. Bertrand, A. Weill, P. Farrington, M. Zureik, R. Dray-Spira, Myocardial infarction, stroke, and pulmonary embolism after BNT162b2 mRNA COVID-19 vaccine in people aged 75 years or older, *JAMA* 327 (2022) 80–82,
- [5] . Spellberg, B.; Nielsen, T.B.; Casadevall, A. Antibodies, immunity, and COVID-19. *JAMA Int. Med.* 2021, 81, 460–462.
- [6] . Kounis, N.G.; Konari, I.; de Gregorio, C.; Velissaris, D.; Petalas, K.; Brinia, A.; Assimakopoulos, S.F.; Gogos, C.; Kouni, S.N.; Kounis, G.N.; et al. Allergic reactions to current available COVID-19 vaccinations:

Pathophysiology, causality, and therapeutic considerations. *Vaccines* 2021, 9, 221.

[7] . Kantarcioglu, B.; Iqbal, O.; Walenga, J.M.; Lewis, B.; Lewis, J.; Carter, C.A.; Singh, M.; Lievano, F.; Tafur, A.; Ramacciotti, E. An update on the Pathogenesis of COVID-19 and the reportedly rare thrombotic events following vaccination. *Clin. Appl. Thromb. Hemost.* 2021, 27, 14

[8] . Kounis, N.G.; Konari, I.; de Gregorio, C.; Assimakopoulos, S.F.; Velissaris, D.; Hung, M.Y.; Mplani, V.; Saba, L.; Brinia, A.; Kouni, S.N.; et al. COVID-19 disease, women's predominant non-heparin vaccine-induced thrombotic thrombocytopenia and Kounis Syndrome: A passepartout cytokine storm interplay. *Biomedicines* 2021, 9, 959.

[9] .Greinacher, A.; Thiele, T.; Warkentin, T.E.; Weissner, K.; Kyrle, P.A.; Eichinger, S. Thrombotic thrombocytopenia after ChAdOx1 nCov-19 vaccination. *N. Engl. J. Med.* 2021, 384, 2092–2101

[10] Schultz NH, Sørvoll IH, Michelsen AE, et al. Thrombosis and thrombocytopenia after ChAdOx1 nCoV-19 vaccination. *N Engl J Med.* 2021. Apr 9;384(22):2124–2130.

[11] von Hundelshausen P, Lorenz R, Siess W, *et al.* Vaccine-Induced immune thrombotic thrombocytopenia (VITT): targeting pathomechanisms with Bruton tyrosine kinase inhibitors. *Thromb Haemost* 2021

[12] Kelton, J.G. Heparin-induced thrombocytopenia. *Haemostasis* 1986, 16, 173–186.

[13] . Thrombosis with thrombocytopenia after the messenger RNA-1273 vaccine. Sangli S, Virani A, Cheronis N, et al. *Ann Intern Med.* 2021;174:1480–1482.

[14] . Case report: Vaccine-induced immune thrombotic thrombocytopenia in a pancreatic cancer patient after vaccination with messenger RNA-1273. Su PH, Yu YC, Chen WH, Lin HC, Chen YT, Cheng MH, Huang YM. *Front Med.* 2021;8:772424.

[15] . Cerebral venous thrombosis post BNT162b2 mRNA SARS-CoV-2 vaccination: a black swan event. Fan BE, Shen JY, Lim XR, et al. *Am J Hematol.* 2021;96:0–61.

[16] A 59-year-old woman with extensive deep vein thrombosis and pulmonary thromboembolism 7 days following a first dose of the Pfizer-BioNTech BNT162b2 mRNA COVID-19 vaccine. Al-Maqbali JS, Al Rasbi S, Kashoub MS, Al Hinaai AM, Farhan H, Al Rawahi B, Al Alawi AM. *Am J Case Rep.* 2021;22:0.

[17] R.A. Agha, T. Franchi, C. Sohrabi, G. Mathew, for the SCARE GroupThe SCARE 2020 guideline: updating consensus surgical CAse REport (SCARE) guidelines *Int. J. Surg.*, 84 (2020), pp. 226-230

Figures legends

Figure 1: ECG shows a regular fine QRS tachycardia with retrograde P waves in favor of a junctional tachycardia.

Figure 2 : Chest CT scan with contrast injection showing hypodense material in both pulmonary arteries (red arrow) in favor of a pulmonary embolism





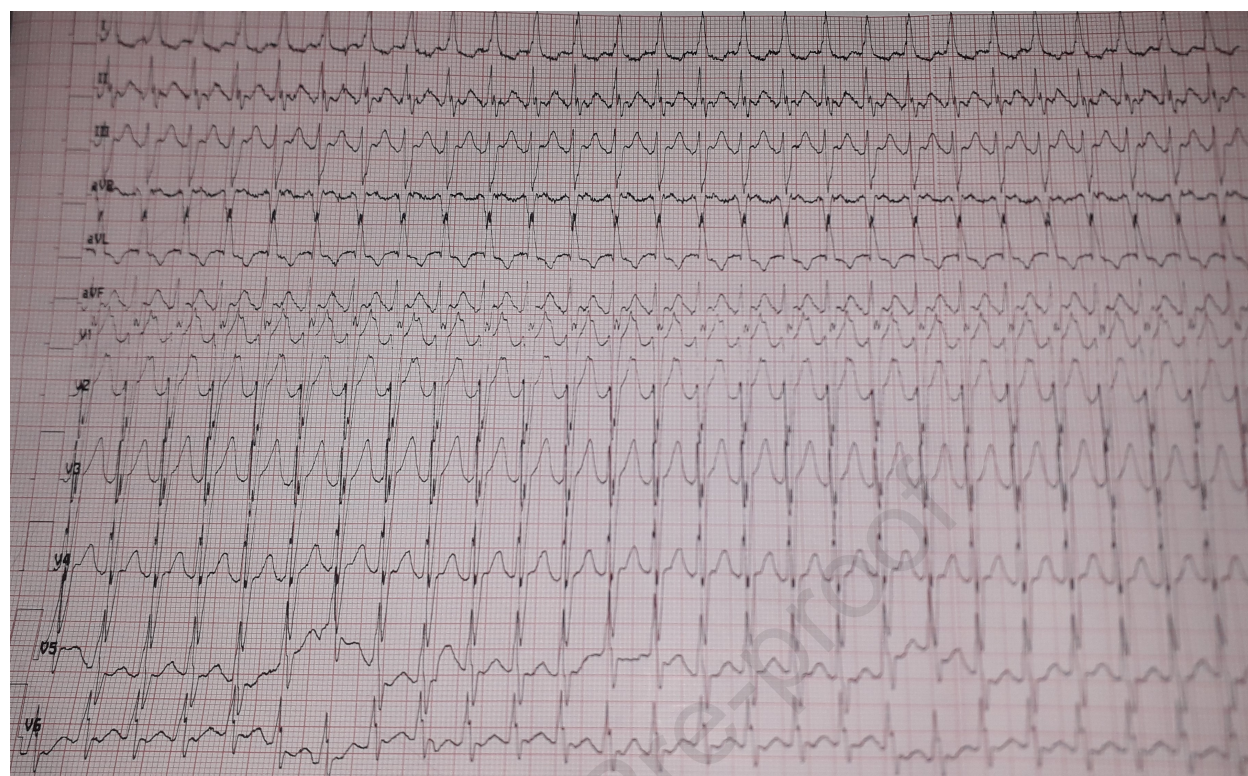

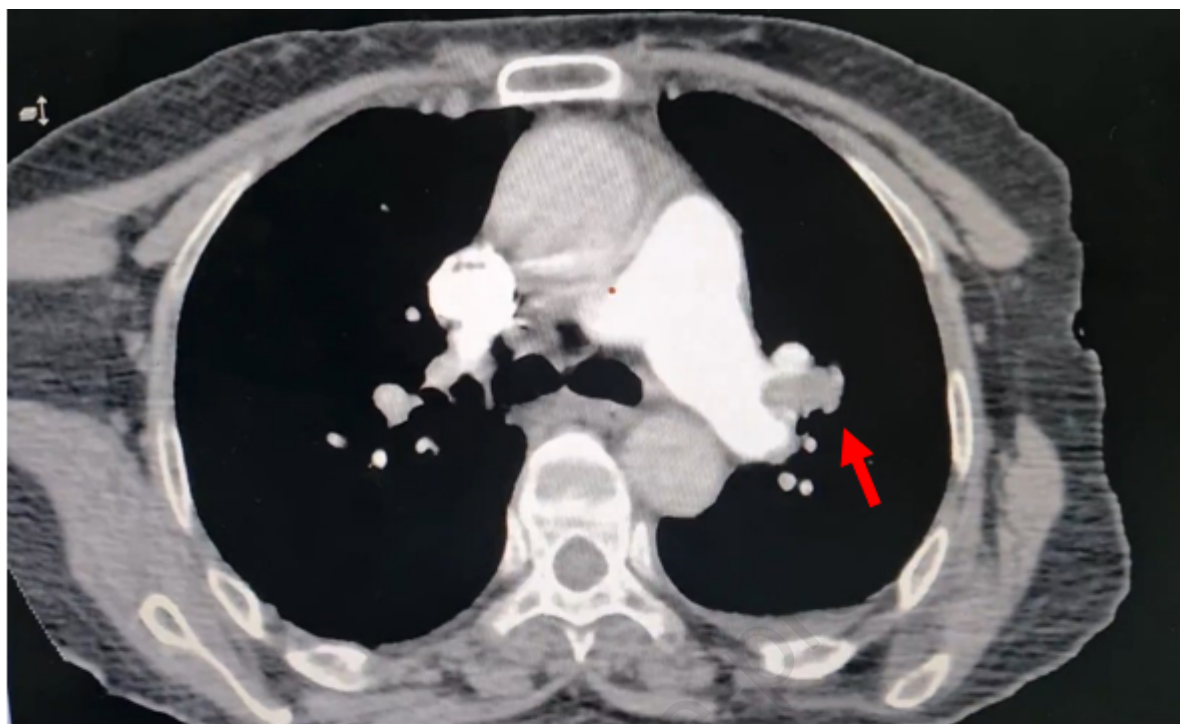

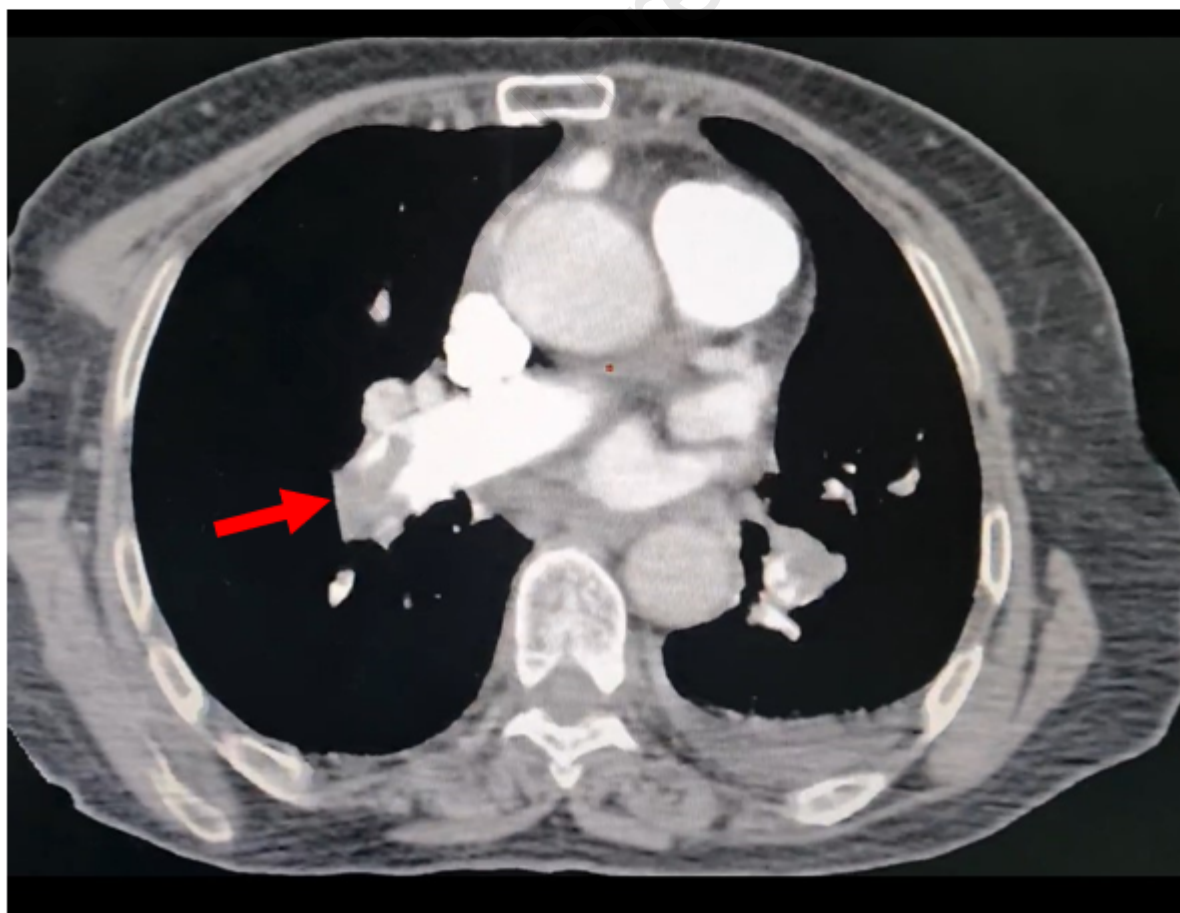

Highlights

- the association between the development of a thromboembolic event following COVID-19 vaccination is very rare.
- Studies have reported the association of venous thrombosis after administration of the COVID-19 vaccine with negative FP4 antibodies and normal platelet count which is similar with our patient
- we nevertheless recommend COVID-19 vaccination, due to the rarity of these events, compared to the hypercoagulable effects and other serious complications of COVID-19 infection

Annals of Medicine and Surgery

The following information is required for submission. Please note that failure to respond to these questions/statements will mean your submission will be returned. If you have nothing to declare in any of these categories then this should be stated.

Please state any conflicts of interest

All authors must disclose any financial and personal relationships with other people or organisations that could inappropriately influence (bias) their work. Examples of potential conflicts of interest include employment, consultancies, stock ownership, honoraria, paid expert testimony, patent applications/registrations, and grants or other funding.

NONE

Please state any sources of funding for your research

All sources of funding should be declared as an acknowledgement at the end of the text. Authors should declare the role of study sponsors, if any, in the collection, analysis and interpretation of data; in the writing of the manuscript; and in the decision to submit the manuscript for publication. If the study sponsors had no such involvement, the authors should so state.

NONE

Ethical Approval

Research studies involving patients require ethical approval. Please state whether approval has been given, name the relevant ethics committee and the state the reference number for their judgement.

The ethical committee approval was not required give the article type (case report)
.However , the written consent to publish the clinical data of the patients was given
and is available to check by the handling editor if needed

Consent

Studies on patients or volunteers require ethics committee approval and fully informed written consent which should be documented in the paper.

Authors must obtain written and signed consent to publish a case report from the patient (or, where applicable, the patient's guardian or next of kin) prior to submission. We ask Authors to confirm as part of the submission process that such consent has been obtained, and the manuscript must include a statement to this effect in a consent section at the end of the manuscript, as follows: "Written informed consent was obtained from the patient for publication of this case report and accompanying images. A copy of the written consent is available for review by the Editor-in-Chief of this journal on request".

Patients have a right to privacy. Patients' and volunteers' names, initials, or hospital numbers should not be used. Images of patients or volunteers should not be used unless the information is essential for scientific purposes and explicit permission has been given as part of the consent. If such consent is made subject to any conditions, the Editor in Chief must be made aware of all such conditions.

Even where consent has been given, identifying details should be omitted if they are not essential. If identifying characteristics are altered to protect anonymity, such as in genetic pedigrees, authors should provide assurance that alterations do not distort scientific meaning and editors should so note.

Written informed Consent was obtained from the patients for publication of this case report and accompanying images. A copy of the written consent is available for review by the Editor-in-Chief of this journal on request.

Author contribution

Please specify the contribution of each author to the paper, e.g. study concept or design, data collection, data analysis or interpretation, writing the paper, others, who have contributed in other ways should be listed as contributors.

CHAYMAE MIRI: study concept or design, data collection, data analysis or interpretation, writing the paper

AMINE BOUCLARHEM: Data collection, data analysis

SOUMIA BOULOUIZ: Data collection, data analysis

NOHA EL OUAFI: supervision and data validation

ZAKARIA BAZID: supervision and data validation

Registration of Research Studies

In accordance with the Declaration of Helsinki 2013, all research involving human participants has to be registered in a publicly accessible database. Please enter the name of the registry and the unique identifying number (UIN) of your study.

You can register any type of research at <http://www.researchregistry.com> to obtain your UIN if you have not already registered. This is mandatory for human studies only. Trials and certain observational research can also be registered elsewhere such as: ClinicalTrials.gov or ISRCTN or numerous other registries.

This is not an original research project involving human participants in an interventional or an observational study but a case report . This registration is was not required
--

Guarantor

The Guarantor is the one or more people who accept full responsibility for the work and/or the conduct of the study, had access to the data, and controlled the decision to publish

CHAYMAE MIRI
