

## **Supplementary figure 1.** Grading of pulmonary abnormalities in patients with history of COVID-19 pneumonitis



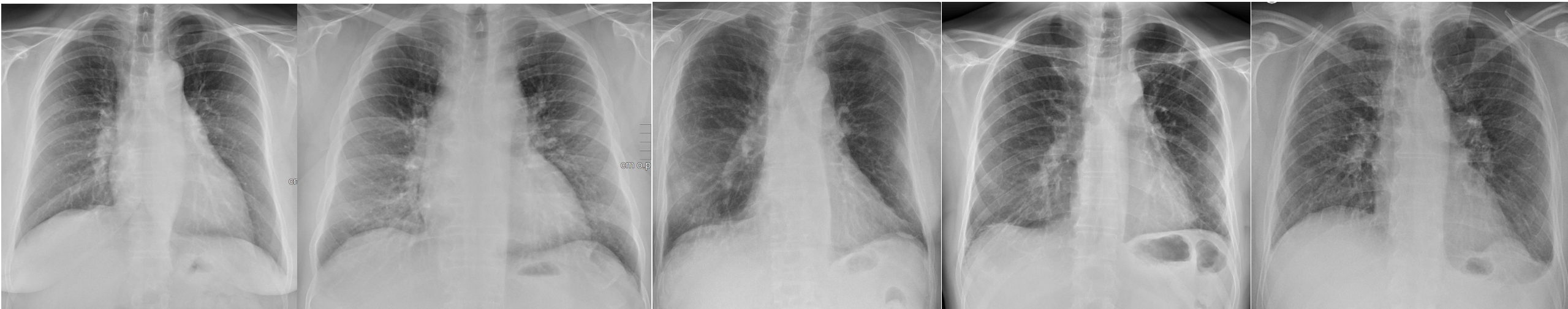

**0** = Normal with no abnormalities

**1** = Very little

**2** = Little

**3** = Some

**4** = Moderate