

Supplementary Material

ABCD Criteria to Improve Visual Inspection with Acetic Acid (VIA) Triage in HPV-positive Women: a prospective analysis

Patrick Petignat, Bruno Kenfack, Ania Wisniak, Essia Saiji, Jean-Christophe Tille, Jovanny Tsuala Fouogue, Rosa Catarino, Evelyn Foguem Tincho and Pierre Vassilakos

Figure S1. Cases of cervical cancer not identified by ABCD criteria on site

A



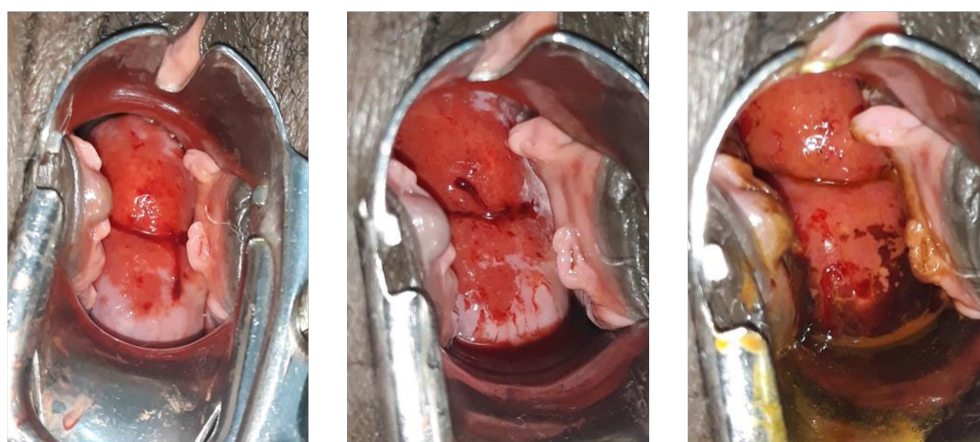

B



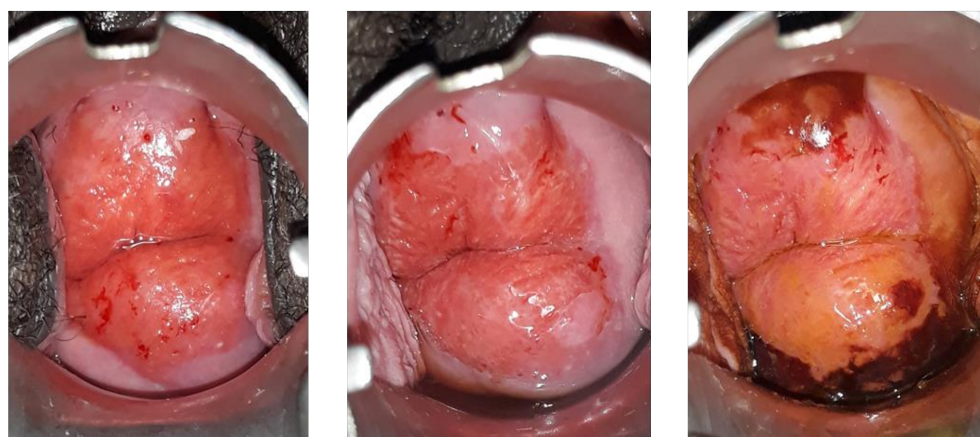

A. Poorly differentiated carcinoma, positive for criterion B (bleeding); B. Invasive adenocarcinoma, positive for criterion B. From left to right, smartphone photos of (i) the native cervix, (ii) after application of acetic acid and (iii) after application of Lugol's iodine.