

Calcaneal Osteomyelitis Treated with Antibiotic Mixed Calcium Sulphate Pellets. A Case Report

Alok Chandra Agrawal¹, Mukund Madhav Ojha¹, Deepak Kumar Garg¹, E Pandiyarajan¹

Learning Point of the Article:

Chronic osteomyelitis of calcaneum is troublesome for surgeons. Simultaneous debridement and local delivery of large dosage of antibiotics through calcium sulphate pellets is a promising single stage treatment modality.

Abstract

Background: Calcaneal osteomyelitis is a complicated entity and much more challenging to treat. We present a case of calcaneal osteomyelitis treated with debridement, curettage and filling bone defect with antibiotic mixed calcium sulphate pellets.

Case Report: A female patient presented with pain, swelling and purulent discharge from the left heel. Culture studies and magnetic resonance imaging findings were suggestive of osteomyelitis of the calcaneum. The patient was planned for definitive treatment, and remission was achieved with systemic antibiotics, debridement, curettage, and filling dead space with antibiotic mixed calcium sulphate pellets.

Conclusion: Calcaneal osteomyelitis is very resistant to treatment and results in poor functional outcome. Management of calcaneal osteomyelitis with single-stage strategy using antibiotic mixed calcium sulphate effectively eradicates the disease to attain overall good functional outcome for the patient.

Keywords: Calcaneum, osteomyelitis, debridement, calcium sulphate.

Introduction

Amongst all the bone infections, calcaneal osteomyelitis accounts for 3–10% [1]. They are very notorious and difficult to eradicate, and with a chronic condition, operative steps are necessary to get away with them [1]. Calcaneal osteomyelitis usually sets in after trauma, post-surgery, or as a complication of the diabetic foot and through hematogenous spread when in children [2]. Overall, *Staphylococcus aureus* remains the most familiar causative bacteria in all age group [2]. The usual course of management consist of early definitive diagnosis by culture, imaging studies, and blood parameters and treatment in the form of tailored systemic antibiotic coverage, off-loading total contact casting, wound irrigation, debridement, curettage, partial or total calcaneal resection with or without soft tissue coverage, and as per the severity of the disease, may even land up into proximal

limb amputation [3]. Nevertheless, whatsoever the treatment is, the main aim is to provide an excellent functional limb as early as possible. We are reporting a case of calcaneal osteomyelitis in a young female treated with wound debridement, curettage and commercially available bone graft substitute (calcium sulphate), which was used as the carrier for local antibiotic dissemination and for dead space management.

Case Report

A 12-year-old female patient presented to us with the complaint of pain, swelling and purulent discharge from her left heel. She had a history of similar episodes in the near past, for which she underwent incision and drainage elsewhere. She had a swollen red heel with a linear scar on its lateral aspect with pus discharge from the site on examination. Her blood parameters like WBC,

Author's Photo Gallery



Prof. Dr. Alok Chandra Agrawal



Dr. Mukund Madhav Ojha



Dr. Deepak Kumar Garg



Dr. E Pandiyarajan

Access this article online

Website:
www.jocr.co.in

DOI:
10.13107/jocr.2021.v11.i10.2480

¹Department of Orthopaedic Surgery, All India Institute of Medical Sciences, Raipur, Chhattisgarh, India.

Address of Correspondence:

Dr. Mukund Madhav Ojha,
Department of Orthopaedic Surgery, All India Institute of Medical Sciences, Raipur, Chhattisgarh, India.
E-mail: mukund1203@gmail.com

Submitted: 28/08/2021; Review: 15/09/2021; Accepted: September 2021; Published: October 2021

DOI:10.13107/jocr.2021.v11.i10.2480

This is an open access journal, and articles are distributed under the terms of the Creative Commons Attribution-NonCommercial-ShareAlike 4.0 License <https://creativecommons.org/licenses/by-nc-sa/4.0/>, which allows others to remix, tweak, and build upon the work non-commercially, as long as appropriate credit is given and the new creations are licensed under the identical terms





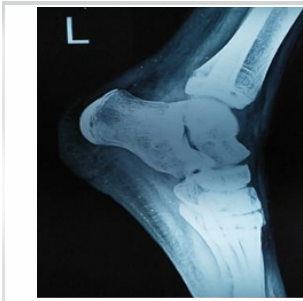

Figure 1: Lateral radiograph of left calcaneum showing soft tissue rarefaction and osteopenia.



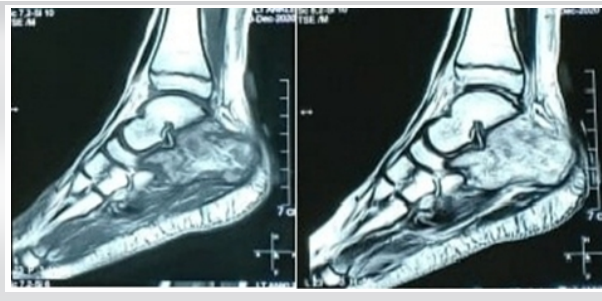

Figure 2: Magnetic resonance imaging (T1 left, T2 right) increased signal intensity in the body of calcaneum in T2 image.



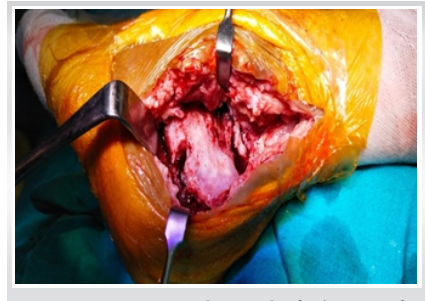

Figure 3: Intraoperative photograph of calcaneum after debridement and curettage.

ESR and CRP were elevated. A radiograph of the region revealed calcaneal bone destruction and surrounding osteopenia (Fig. 1). Sinogram tracks the sinus, which was arising from the body of the calcaneum. Magnetic resonance imaging was suggestive of osteomyelitis of the body of calcaneum (Fig. 2). A culture study of the swab, taken from a deeper aspect of the wound, showed the growth of methicillin-resistant *S. aureus* bacteria. After diagnosing chronic osteomyelitis of calcaneum was confirmed, the patient was planned for a single-stage operative procedure under systemic antibiotic coverage.

The calcaneum was approached laterally with an L shaped incision. Thorough debridement was done; the infected bone was curetted out and sent for culture examination (Fig. 3). We use 10cc of calcium sulphate (STIMULAN®, Biocomposites) [4] as bone defect filler, and for local antibiotic delivery, stimulan® paste was mixed with 1g of vancomycin moulded into multiple pellets through a sterile cast. The bone defect was filled with these pellets (Fig. 4), and the wound was primarily closed, and the limb was supported by below-knee posterior POP (Plaster of Paris) slab. Postoperatively, on day 2, the wound was okay, and there was no discharge, and the radiograph showed the excellent placement of stimulan® (Fig. 5). Intravenous antibiotics were continued for 1 week postoperatively. The patient was discharged with slab support and on oral antibiotics and calcium supplements. Post-operatively, after 2 weeks, the wound was healthy, and all sutures were removed.

The patient was followed up after 1 month, 3 months and 6 months. After 1-month oral antibiotics were discontinued, and she was allowed to do walker assisted partial weight-bearing. Clinically (Fig. 6) and through radiographs (Fig. 7), she showed

no signs of recurrence of infection and was utterly allowed to weight bear after 3rd month follow-up. Further, follow-up visits were uneventful.

Discussion

Osteomyelitis of the calcaneum is tough to cure, and any delay in the management will result in poor functional outcome [1]. Treatment of any osteomyelitis comprises debridement, sequestrectomy and dead space management [2]. Dead space management can be achieved by using bone grafts or their substitutes and flap coverage [2]. PMMA can be used as bone defect filler and for local antibiotic delivery system because of its higher mechanical durability. However, as it is non-biodegradable, it requires second surgery for its removal [5]. Biodegradable substances like calcium sulphate (STIMULAN®, Biocomposites) can be used for the same purpose but are less mechanically robust. In their study on the efficacy of stimulan® antibiotic beads in diabetic foot infection, Chon et al. concluded that usage of stimulan® beads is safe and has a higher healing rate in foot infection [6]. Another study by Papagelopoulos et al. promoted calcium sulphate pellets as an antibiotic delivery system in chronic osteomyelitis of calcaneum because they are safe, readily available and biocompatible [7]. Morley et al. stated that local delivery of antibiotics is good. It reduces systemic overload, reduces kidney and liver toxicity, and bone graft substitutes such as calcium sulphate acts as a sound carrier system for local delivery of antibiotics [8]. Although expensive due to ease in availability, good antibiotic delivery and biodegradability, which allows us to go for a single-stage procedure, we also used calcium sulphate (STIMULAN®, Biocomposites) pellets mixed with antibiotics



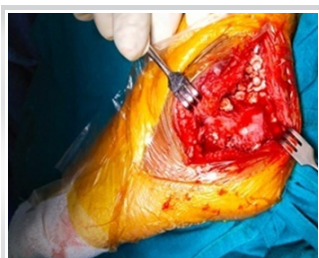

Figure 4: Intraoperative photograph of calcaneum after stimulan® placement.



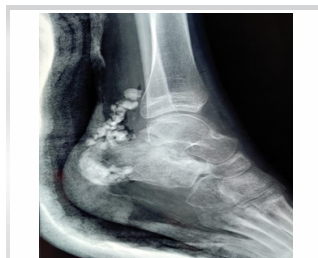

Figure 5: Postoperative lateral radiograph of calcaneum with stimulan® in situ.



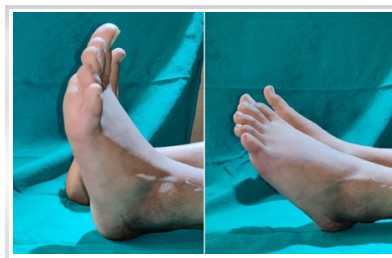

Figure 6: Clinical photograph of patient's foot with good functional outcome.



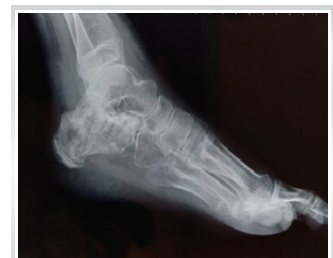

Figure 7: Lateral radiograph of calcaneum showing healing of bone.

to eradicate the sepsis from calcaneum and also to fill the bone defect in our case. Only a few case studies of calcaneal osteomyelitis treated with antibiotic mixed calcium sulphate pellets as an adjunct to debridement and curettage were reported in the past. Nevertheless, this case report has demonstrated the efficacy of stimulan® in the effective management of calcaneal osteomyelitis. However, still more case studies will be required for making it a standard modality of treatment.

Conclusion

Calcaneal osteomyelitis comes as an arduous task for surgeons. A meticulous multidisciplinary approach involving orthopaedic and plastic surgeons is usually indicated. Application of stimulan® as bone defect filler and for local antibiotic delivery in calcaneal osteomyelitis is safe and efficient in achieving early remission of the disease in a single-stage

surgery with good functional outcome.

Clinical Message

Chronic osteomyelitis of calcaneum is troublesome for surgeons. Simultaneous debridement and local delivery of large dosage of antibiotics through calcium sulphate pellets is a promising single stage treatment modality.

Declaration of patient consent : The authors certify that they have obtained all appropriate patient consent forms. In the form, the patient's parents have given their consent for patient images and other clinical information to be reported in the journal. The patient's parents understand that his names and initials will not be published and due efforts will be made to conceal their identity, but anonymity cannot be guaranteed.

Conflict of interest: Nil **Source of support:** None

References

1. Sabater-Martos M, Sigmund IK, Loizou C, McNally M. Surgical treatment and outcomes of calcaneal osteomyelitis in adults: A systematic review. *J Bone Jt Infect* 2019;4:146-54.
2. Chen K, Balloch R. Management of calcaneal osteomyelitis. *Clin Podiatr Med Surg* 2010;27:417-29.
3. McCann MJ, Wells A. Calcaneal osteomyelitis: Current treatment concepts. *Int J Low Extrem Wounds* 2020;19:230-5.
4. Biocomposites. STIMULAN® Biocomposites; 2020. Available from: <https://www.biocomposites.com/our-products/stimulan>
5. Kim Y, Inori F, Yamanaka K, Murakami S, Narita E, Yamamura K, et al. A case of osteomyelitis after calcaneal fracture treated by antibiotic-containing calcium phosphate cements. *Case Rep Orthop* 2018;2018:9321830.
6. Wai Chon HT, Hamish M, Kirupananthan P, Gmati A, Abdalla H, Hicks R. Stimulan® Antibiotic impregnated beads for the treatment of diabetic foot infection. *Arab J Intervent Radiol* 2020;4:73-8.
7. Papagelopoulos PJ, Mavrogenis AF, Tsiodras S, Vlastou C, Giamarellou H, Soucacos PN. Calcium sulphate delivery system with tobramycin for the treatment of chronic calcaneal osteomyelitis. *J Int Med Res* 2006;34:704-12.
8. Morley R, Lopez F, Webb F. Calcium sulphate as a drug delivery system in a deep diabetic foot infection. *Foot (Edinb)* 2016;27:36-40.

Conflict of Interest: Nil

Source of Support: Nil

Consent: The authors confirm that informed consent was obtained from the patient for publication of this case report

How to Cite this Article

Agrawal AC, Ojha MM, Garg DK, Pandiyarajan E. Calcaneal Osteomyelitis Treated with Antibiotic Mixed Calcium Sulphate Pellets. A Case Report. *Journal of Orthopaedic Case Reports* 2021 October;11(10): 80-82.

