



Strongyloides stercoralis and cytomegalovirus coinfection in a patient with a transplanted kidney

Mohammad Amin Fallahzadeh, MD, MPH^a , Nina T. Rico, NP^{a,b}, Elham Vahhab, MD^c, Huang He, MD, PhD^c, Dina Abdelwahab Elhamahmi, MD^{a,b}, and Uriel Sandkovsky, MD, MS^{a,d} 

^aDepartment of Internal Medicine, Baylor University Medical Center, Dallas, Texas; ^bTransplant Nephrology, Baylor University Medical Center, Dallas, Texas; ^cDepartment of Pathology, Baylor University Medical Center, Dallas, Texas; ^dDivision of Infectious Diseases, Baylor University Medical Center, Dallas, Texas

ABSTRACT

Cytomegalovirus is a major opportunistic infection after transplantation with significant morbidity and mortality for solid organ transplant recipients. Unrecognized infection with *Strongyloides stercoralis* may result in significant morbidity and mortality in immunocompromised patients. Coinfection with multiple pathogens is possible, leading to diagnostic delays, and may make treatment more challenging. We report a case of coinfection with *S. stercoralis* and cytomegalovirus in a kidney transplant patient that resulted in pneumonitis, gastritis, and cholecystitis.

KEYWORDS Cholecystitis; gastritis; hyperinfection; immunosuppression; ivermectin; pneumonitis

S*trongyloides stercoralis* is an opportunistic nematode that can cause hyperinfection syndrome and death through autoinfection of the human host.^{1,2} Cytomegalovirus (CMV) is a major opportunistic infection in transplant recipients resulting in significant morbidity, graft loss, and mortality.^{3,4} Patients with *S. stercoralis* typically present with nonspecific gastrointestinal symptoms including abdominal pain, nausea, vomiting, bloating, diarrhea, and malabsorption.⁵ Acute cholecystitis is possible due to obstruction caused by increased parasite burden.^{6,7} We present a case of concomitant infection with *S. stercoralis* and CMV in a kidney transplant recipient who presented with pneumonitis and significant gastrointestinal symptoms and experienced resolution of the symptoms only after treatment for both pathogens.

CASE PRESENTATION

A 46-year-old woman who underwent deceased donor kidney transplant 2 months before presentation was seen for nausea, vomiting, and dyspnea for 2 weeks. Her CMV serostatus was +/+; she had received thymoglobulin induction, and her maintenance immunosuppression consisted of mycophenolate, tacrolimus, and prednisone. She was receiving

trimethoprim-sulfamethoxazole and valganciclovir 450 mg daily for opportunistic infection chemoprophylaxis. Her baseline creatinine was 1.4 mg/dL. She had lived in Dallas, Texas, all her life. She worked in an office, denied any history of travel or sick contacts, lived alone, and had no pets.

On initial presentation, she was found to have bilateral pulmonary infiltrates and left lower lobe consolidation on computed tomography, and procalcitonin was mildly elevated at 0.29 ng/mL. Thus, she was started on empiric ceftriaxone and doxycycline. A 1–3 beta glucan was <31 pg/mL, and a CMV polymerase chain reaction test returned elevated at 16,478 IU/mL. Treatment with intravenous ganciclovir was begun, and she was given three doses of intravenous immunoglobulin with clinical improvement and hospital discharge.

Four days after discharge, she was readmitted with persistent nausea, vomiting, and diffuse abdominal pain. Physical exam revealed epigastric tenderness. Laboratory values included a normal white blood cell count, normal liver function tests, and normal bilirubin. Abdominal ultrasound suggested chronic cholecystitis, while cholescintigraphy was indicative of acute cholecystitis. Therefore, she was started on intravenous eravacycline, and intravenous ganciclovir was continued.

Corresponding author: Uriel Sandkovsky, MD, MS, Division of Infectious Diseases, Department of Internal Medicine, Baylor University Medical Center, 3409 Worth St., Dallas, TX 75246 (e-mail: Uriel.Sandkovsky@BSWHealth.org)

The authors report no conflict of interest. The patient gave permission for the report to be published.

Received September 13, 2021; Revised October 17, 2021; Accepted October 21, 2021.

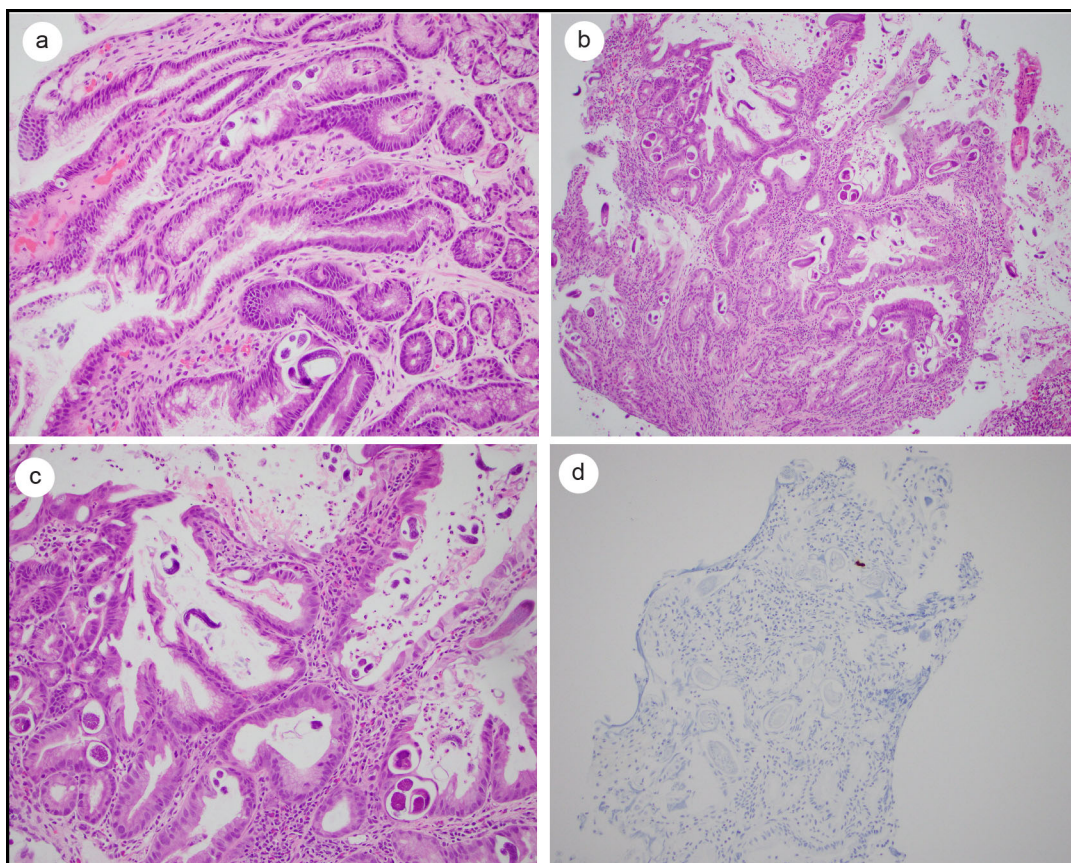

Figure 1. Hematoxylin and eosin stain of the gastric (a, 200 \times) and duodenal (b, 100 \times ; c, 200 \times) biopsy showing multiple *Strongyloides* nematodes within the mucosal crypts and lamina propria. (d) Immunohistochemical stain of the duodenal biopsy demonstrating the cytomegalovirus inclusion (200 \times).

Esophagogastroduodenoscopy showed gastritis and duodenitis. Histopathologic examination of both duodenum and stomach revealed *S. stercoralis* in mucosal crypts and lamina propria, while one CMV viral inclusion was found in the immunohistochemical stain of the duodenal biopsy (Figure 1). Treatment with ivermectin was started along with concomitant reduction in immunosuppression, resulting in symptomatic improvement. *Strongyloides* serology eventually returned negative. The patient was discharged from the hospital to complete a 14-day course of ivermectin. She continues to do well during follow-up outpatient visits.

DISCUSSION

S. stercoralis is a roundworm endemic to the southeastern United States.^{2,8} Clinical syndromes range from acute infection and chronic infection to autoinfection and hyperinfection syndrome with dissemination.⁶ Immunosuppression with corticosteroids, steroid-sparing agents, and human T lymphotropic virus type 1 are common triggers for hyperinfection syndrome.⁹ The diagnosis via conventional stool examination is often challenging because of low parasite load and irregular larval output.⁵ Serological testing is the preferred and most sensitive diagnostic method but may be falsely negative in immunocompromised hosts, similar to our patient who had recently received induction therapy with

thymoglobulin.^{10,11} Endoscopy for evaluation of gastrointestinal symptoms can help with the diagnosis through the histopathology specimens.¹² Ivermectin is considered the drug of choice to treat strongyloidiasis, with albendazole being a second-line alternative.^{6,13}

Concomitant infection with *S. stercoralis* and CMV is rare and has been reported in a few patients who were all immunosuppressed; it has also been found occasionally on postmortem examination.^{9,14–18} *Strongyloides* infection in solid organ transplant recipients can be due to reactivation of a previous infection or can be newly acquired, either through contaminated food or water or donor derived.^{6,17} CMV may down-regulate the TH-2-dependent immune response against *S. stercoralis*, leading to severe infection.^{9,17} As both *Strongyloides* and CMV can present with nonspecific gastrointestinal symptoms, a high index of suspicion is required for early diagnosis and treatment in immunocompromised patients with unclear etiology. Thus, it is important to remember that immunosuppressed patients may present with more than one opportunistic infection at a given time.¹⁹

We considered the possibility of this being a donor-derived infection. Other transplant recipients from the same donor were also screened and were negative. An investigation of the donor in the United Network for Organ Sharing did not reveal any suspicion; moreover, serology testing was

performed on the donor plasma and was negative for *Strongyloides*. It is possible that the diagnosis of cholecystitis in our patient was related to high parasite burden causing biliary obstruction, with improvement following therapy with ivermectin. *S. stercoralis* screening should be considered for patients who will undergo immunosuppression in endemic areas.²⁰ Screening with serology is not routinely performed in our center.

In summary, we present a case of coinfection with *S. stercoralis* and CMV in a kidney transplant recipient and highlight the need for a broad diagnostic investigation in immunosuppressed patients with unexplained symptoms.

ORCID

Mohammad Amin Fallahzadeh  <http://orcid.org/0000-0002-4308-9856>
Uriel Sandkovsky  <http://orcid.org/0000-0001-9077-3426>

1. Keiser PB, Nutman TB. *Strongyloides stercoralis* in the immunocompromised population. *Clin Microbiol Rev.* 2004;17(1):208–217. doi:10.1128/CMR.17.1.208-217.2004.
2. Croker C, Reporter R, Redelings M, Mascola L. Strongyloidiasis-related deaths in the United States, 1991–2006. *Am J Trop Med Hygiene.* 2010;83(2):422–426. doi:10.4269/ajtmh.2010.09-0750.
3. Kotton CN, Kumar D, Caliendo AM, et al. The third international consensus guidelines on the management of cytomegalovirus in solid-organ transplantation. *Transplantation.* 2018;102(6):900–931. doi:10.1097/tp.0000000000002191.
4. Razonable RR, Humar A. Cytomegalovirus in solid organ transplant recipients—Guidelines of the American Society of Transplantation Infectious Diseases Community of Practice. *Clin Transplant.* 2019;33(9):e13512. doi:10.1111/ctr.13512.
5. Ericsson CD, Steffen R, Siddiqui AA, Berk SL. Diagnosis of *Strongyloides stercoralis* infection. *Clin Infect Dis.* 2001;33(7):1040–1047. doi:10.1086/322707.
6. La Hoz RM, Morris MI, AST Infectious Diseases Community of Practice. Intestinal parasites including *Cryptosporidium*, *Cyclospora*, *Giardia*, and *Microsporidia*, *Entamoeba histolytica*, *Strongyloides*, *Schistosomiasis*, and *Echinococcus*: Guidelines from the American Society of Transplantation Infectious Diseases Community of Practice. *Clin Transplant.* 2019;33(9):e13618. doi:10.1111/ctr.13618.
7. Filkins LM, Gaston DC, Mathison B, et al. Biliary *Strongyloides stercoralis* with cholecystitis and extensive portal vein thrombosis. *Open Forum Infect Dis.* 2017;4(4):ofx217. doi:10.1093/ofid/ofx217.
8. Thompson BF, Fry LC, Wells CD, et al. The spectrum of GI strongyloidiasis: an endoscopic-pathologic study. *Gastrointest Endosc.* 2004;59(7):906–910. doi:10.1016/S0016-5107(04)00337-2.
9. Crowe BR, Duenas SM, Serrano A, Kingsbery J, Williams R. *Strongyloides stercoralis* hyperinfection and concomitant cytomegalovirus gastroenteritis in an immunocompromised host. *ACG Case Rep J.* 2019;6(7):e00135. doi:10.14309/crj.0000000000000135.
10. Buonfrate D, Formenti F, Perandin F, Bisoffi Z. Novel approaches to the diagnosis of *Strongyloides stercoralis* infection. *Clin Microbiol Infect.* 2015;21(6):543–552. doi:10.1016/j.cmi.2015.04.001.
11. Luvira V, Trakulhun K, Mungthin M, et al. Comparative diagnosis of strongyloidiasis in immunocompromised patients. *Am J Trop Med Hyg.* 2016;95(2):401–404. doi:10.4269/ajtmh.16-0068.
12. Overstreet K, Chen J, Rodriguez JW, Wiener G. Endoscopic and histopathologic findings of *Strongyloides stercoralis* infection in a patient with AIDS. *Gastrointest Endosc.* 2003;58(6):928–931. doi:10.1016/S0016-5107(03)02280-6.
13. Buonfrate D, Salas-Coronas J, Muñoz J, et al. Multiple-dose versus single-dose ivermectin for *Strongyloides stercoralis* infection (Strong Treat 1 to 4): a multicentre, open-label, phase 3, randomised controlled superiority trial. *Lancet Infect Dis.* 2019;19(11):1181–1190. doi:10.1016/S1473-3099(19)30289-0.
14. Elzein FE, Alsaeed M, Ballool S, Attia A. *Strongyloides* hyperinfection syndrome combined with cytomegalovirus infection. *Case Rep Transplant.* 2016;2016:1786265. doi:10.1155/2016/1786265.
15. Wang BY, Krishnan S, Isenberg HD. Mortality associated with concurrent strongyloidosis and cytomegalovirus infection in a patient on steroid therapy. *Mt Sinai J Med.* 1999;66(2):128–132.
16. Ashida C, Kinoshita K, Nozaki Y, Funauuchi M. Fatal outcome in a patient under immunosuppressant therapy infected with human T-lymphotropic virus type 1 (HTLV-1), cytomegalovirus (CMV) and *Strongyloides stercoralis*: a case report. *BMC Infect Dis.* 2020;20(1):470. doi:10.1186/s12879-020-05195-0.
17. Rahman F, Mishkin A, Jacobs SE, Caplivski D, Ward S, Taimur S. *Strongyloides stercoralis*, human T-cell lymphotropic virus type-1 and *Cytomegalovirus* coinfection in an allogeneic hematopoietic stem-cell transplant recipient. *Transplant Direct.* 2020;6(7):e573. doi:10.1097/TXD.0000000000001021.
18. Rehman JU, Rao TV, AlKindi S, Dennison D, Pathare AV. Disseminated strongyloidiasis and cytomegalovirus infection in a patient with anaplastic large cell lymphoma. *Ann Hematol.* 2007;86(12):925–926. doi:10.1007/s00277-007-0319-1.
19. Jorgenson MR, Descourouez JL, Cardinale B, et al. Risk of opportunistic infection in kidney transplant recipients with cytomegalovirus infection and associated outcomes. *Transpl Infect Dis.* 2019;21(3):e13080. doi:10.1111/tid.13080.
20. van Doorn HR, Koelewijn R, Hofwegen H, et al. Use of enzyme-linked immunosorbent assay and dipstick assay for detection of *Strongyloides stercoralis* infection in humans. *J Clin Microbiol.* 2007;45(2):438–442. doi:10.1128/JCM.01735-06.