

LETTER TO THE EDITOR

Pfizer/BioNTech-associated perniosis in two young adults with re-challenge evidence

Dear Editor,

The employment of novel mRNA delivery with Pfizer/BioNTech (BNT162b2) and Moderna (mRNA-1273) SARS-CoV-2 vaccines has cultivated close scrutiny for adverse events. The novel immunogenic nature of the SARS-CoV-2 virus and its peculiar cutaneous clinical sequelae has further compounded this behaviour. Authors of the American Academy of Dermatology (AAD) and the International League of Dermatological Societies (ILDS) recently published a registry demonstrating a breadth of cutaneous reactions related to the mRNA vaccines.¹ Unsurprisingly, the most frequent is local injection site reactions, seen also in Bogdanov *et al.*,² but the degree of atypical adverse events, such as erythromelalgia in 6%,¹ is striking. Chilblains, or perniosis, are an infrequent reaction in this registry of 414 patients; it was seen eight times as frequently in Pfizer/BioNTech vaccination (8.8%) than amongst patients who received Moderna (1.1%). In contrast, in the setting of natural infection from a registry of 716 patients from 31 countries, up to 18% and 33% of patients with either a confirmed or suspected natural infection, respectively, developed a pernio-like reaction; in the setting of natural infection in this registry, and it was the second most common COVID-19-associated dermatologic manifestation.³

We report two cases of Pfizer/BioNTech vaccine-associated chilblains in previously healthy patients, both with re-challenge

evidence and negative viral nasopharyngeal detection. The 31- and 33-year-old men developed lower extremity dorsal acral and periungual pruritus as well as slight tenderness with erythema and oedema at days 5 and 7 following their first vaccine dose. In both cases, the erythema, pruritus and slight tenderness subsided almost entirely by the second dose (28 days later). However, 24-h following their second dose, both had a recurrence of symptoms; in one case, this proceeded to the point of ulceration (Fig. 1). Natural resolution was achieved within 6 weeks in both patients with no residual skin or neurovascular changes. The Naranjo Algorithm was used to score the probability of an adverse drug reaction, which yielded a score of 6 (probable) in both cases.⁴

The morphological findings in vaccine-induced chilblains appear indistinguishable from idiopathic perniosis and that associated with autoimmune connective tissue disease (AiCTD) with accompanying histologic lymphocytic vasculitis.⁵

Both the Pfizer/BioNTech and Moderna (mRNA-1273) vaccines encode spike protein antigens with a very high degree of similarity between the generated antibody responses targeted at epitopes from the receptor-binding domain.⁶ While both cases reported here were secondary to the Pfizer/BioNTech vaccine, as well as those reported by McMahon *et al.*¹ ($n = 2$) and Lesort *et al.*⁷ ($n = 1$), we suspect that this cutaneous adverse event is not limited to Pfizer/BioNTech, but instead represents a phenomenon of immunogenic response; further work is needed to better understand the pathogenesis and relevance to systemic immunity.

In conclusion, we report two cases of SARS-CoV-2 perniosis associated with mRNA Pfizer/BioNTech vaccine, which recurred



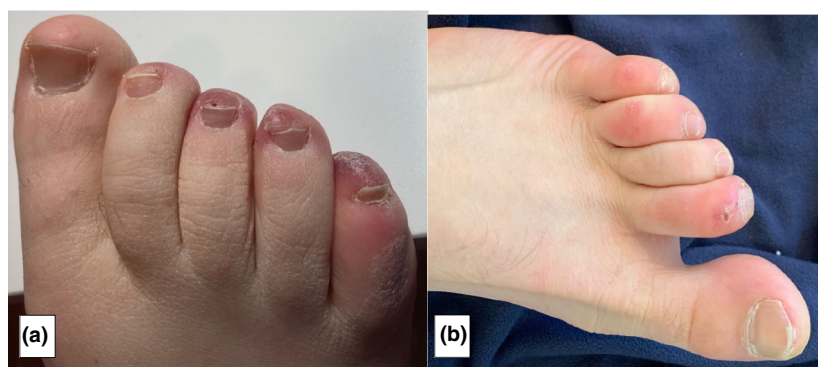

Figure 1 Pernio-like lesions on the toes of two male patients, 24 h post-Pfizer/BioNTech vaccine. Both cases demonstrate digital oedema and deeply erythematous-violaceous plaques on the dorsal, periungual and distal toes (Patient a; initial presentation), as well as ulceration of the second and later multiple digit (Patient b; 96 h postrechallenge).

with re-challenge and were self-limited. Vaccine-related pernio-sis appears to be an indolent cutaneous reaction, which abates in short term, but further documentation and awareness are needed to understand the natural history in larger case numbers.

Acknowledgement

The patients in this manuscript have given written informed consent to the publication of their case details.

Conflict of interest



None.

Funding source

None.

Data Availability Statement

Not applicable, and no new data were generated.

S.G. Brooks,¹  R. Alhusayen,^{1,2,3} V. Piguet,^{1,2,4,*}
D. Croitoru^{1,2} 

¹Temerty Faculty of Medicine, University of Toronto, Toronto, ON, Canada, ²Division of Dermatology, Department of Medicine, University of Toronto, Toronto, ON, Canada, ³Division of Dermatology, Sunnybrook Hospital, Toronto, ON, Canada, ⁴Division of Dermatology, Women's College Hospital, Toronto, ON, Canada

*Correspondence: V. Piguet. E-mail: vincent.piguet@utoronto.ca

References

- 1 McMahon DE, Amerson E, Rosenbach M, Blumenthal KG, Fox LP, Freeman EE. Cutaneous reactions reported after Moderna and Pfizer COVID-19 vaccination: a registry-based study of 414 cases. *J Am Acad Dermatol* 2021; **85**: 46–55.
- 2 Bogdanov G, Bogdanov I, Kazandjieva J, Tsankov N. Cutaneous adverse effects of the available COVID-19 vaccines. *Clin Dermatol* 2021; **39**: 523–531.
- 3 Freeman EE, McMahon DE, Lipoff JB *et al*. The spectrum of COVID-19-associated dermatologic manifestations: an international registry of 716 patients from 31 countries. *J Am Acad Dermatol* 2020; **83**: 1118–1129.
- 4 Adverse drug reaction probability scale (Naranjo) in drug induced liver injury. In: LiverTox: Clinical and Research Information on Drug-Induced Liver Injury. National Institute of Diabetes and Digestive and Kidney Diseases, Bethesda, MD, 2019. URL <https://www.ncbi.nlm.nih.gov/books/NBK548069/> (last accessed: 4 June 2021).
- 5 Fernandez-Nieto D, Jimenez-Cauhe J, Suarez-Valle A *et al*. Characterization of acute acral skin lesions in nonhospitalized patients: a case series of 132 patients during the COVID-19 outbreak. *J Am Acad Dermatol* 2020; **83**: e61–e63.
- 6 Wang Z, Schmidt F, Weisblum Y *et al*. mRNA vaccine-elicited antibodies to SARS-CoV-2 and circulating variants. *Nature* 2021; **592**: 616–622. <https://doi.org/10.1038/s41586-021-03324-6>
- 7 Lesort C, Kanitakis J, Donzier L, Jullien D. Chilblain-like lesions after BNT162b2 mRNA COVID-19 vaccine: a case report suggesting that 'COVID toes' are due to the immune reaction to SARS-CoV-2. *J Eur Acad Dermatol Venereol* 2021; **35**: e630–e632. <https://doi.org/10.1111/jdv.17451>

DOI: 10.1111/jdv.17719