



Since January 2020 Elsevier has created a COVID-19 resource centre with free information in English and Mandarin on the novel coronavirus COVID-19. The COVID-19 resource centre is hosted on Elsevier Connect, the company's public news and information website.

Elsevier hereby grants permission to make all its COVID-19-related research that is available on the COVID-19 resource centre - including this research content - immediately available in PubMed Central and other publicly funded repositories, such as the WHO COVID database with rights for unrestricted research re-use and analyses in any form or by any means with acknowledgement of the original source. These permissions are granted for free by Elsevier for as long as the COVID-19 resource centre remains active.

Journal Pre-proof

COVID-19, Acute Myocardial Injury and Infarction

Armando Del Prete, MD, Francesca Conway, MD, Domenico Giovanni Della Rocca, MD, PhD, Giuseppe Biondi-Zoccai, MD, MStat, Francesco De Felice, MD, PhD, Carmine Musto, MD, Marco Picichè, MD, Eugenio Martuscelli, MD PhD, Andrea Natale, MD, PhD, Francesco Versaci, MD



PII: S1877-9182(21)00101-5

DOI: <https://doi.org/10.1016/j.ccep.2021.10.004>

Reference: CCEP 901

To appear in: *CARDIAC ELECTROPHYSIOLOGY CLINICS*

Please cite this article as: Del Prete A, Conway F, Della Rocca DG, Biondi-Zoccai G, De Felice F, Musto C, Picichè M, Martuscelli E, Natale A, Versaci F, COVID-19, Acute Myocardial Injury and Infarction, *CARDIAC ELECTROPHYSIOLOGY CLINICS* (2021), doi: <https://doi.org/10.1016/j.ccep.2021.10.004>.

This is a PDF file of an article that has undergone enhancements after acceptance, such as the addition of a cover page and metadata, and formatting for readability, but it is not yet the definitive version of record. This version will undergo additional copyediting, typesetting and review before it is published in its final form, but we are providing this version to give early visibility of the article. Please note that, during the production process, errors may be discovered which could affect the content, and all legal disclaimers that apply to the journal pertain.

© 2021 Published by Elsevier Inc.

COVID-19, Acute Myocardial Injury and Infarction

Armando Del Prete, MD ^{a,b}, Francesca Conway, MD ^c, Domenico Giovanni Della Rocca, MD, PhD ^d, Giuseppe Biondi-Zoccai, MD, MStat ^{a,e,f}, Francesco De Felice, MD, PhD^g, Carmine Musto, MD ^g, Marco Picichè, MD ^h, Eugenio Martuscelli, MD PhD ⁱ, Andrea Natale, MD, PhD ^{d,l,m,n} and Francesco Versaci, MD ^a.

^a Division of Cardiology, Santa Maria Goretti Hospital, Latina, Italy

^b Department of Systems Medicine, University of Rome “Tor Vergata”, Rome, Italy

^c Msc Candidate London School of Hygiene and Tropical Medicine, London, UK.

^d Texas Cardiac Arrhythmia Institute, St. David's Medical Center, Austin, Texas, USA.

^e Department of Medical-Surgical Sciences and Biotechnologies, Sapienza University, Latina, Italy.

^f Mediterranea Cardiocentro, Naples, Italy.

^g Division of Cardiology, San Camillo Hospital, Rome, Italy.

^h Department of Cardiac Surgery, San Bortolo Hospital, Vicenza, Italy.

ⁱ Department of Biomedicine and Prevention, University of Rome “Tor Vergata” Rome, Italy.

^l Interventional Electrophysiology, Scripps Clinic, San Diego, California, USA.

^m Metro Health Medical Center, Case Western Reserve University School of Medicine, Cleveland, Ohio, USA.

ⁿ HCA National Medical Director of Cardiac Electrophysiology, Nashville, Tennessee, USA.

Email addresses:

armando.delprete85@gmail.com (Armando Del Prete)

francesca.conway@gmail.com (Francesca Conway)

domenicodellarocca@hotmail.it (Domenico Giovanni Della Rocca)

giuseppe.biondizoccai@uniroma1.it (Giuseppe Biondi-Zoccai)

f.defelice1966@gmail.com (Francesco De Felice)

cmusto@hotmail.it (Carmine Musto)

marco.piciche@libero.it (Marco Picichè)

eugenio.martuscelli@uniroma2.it (Eugenio Martuscelli)

andrea.natale@stdavids.com (Andrea Natale)

francesco.versaci@yahoo.it (Francesco Versaci)

Corresponding author: Armando Del Prete (armando.delprete85@gmail.com)

Conflict of interest: all the authors report no conflict of interest.

Key words : COVID-19, myocardial injury, myocardial infarction, SARS-CoV-2.

Synopsis: SARS-CoV-2 can affect the cardiovascular system yielding a wide range of complications, including acute myocardial injury. The myocardium can be damaged by direct viral invasion or indirect mechanisms, sustained by systemic inflammation, immune-mediated response and dysregulation of the renin-angiotensin system. Myocardial injury affects about one-quarter of patients with COVID-19, can manifest even in the absence of previous cardiovascular disease and is associated to higher mortality rates and long-term sequelae. This review describes the pathophysiological mechanisms of myocardial injury and infarction and discusses the main clinical outcomes and diagnostic challenges associated with myocardial damage during COVID-19.

Key points:

- SARS-CoV-2 primarily infects the respiratory tract but can broadly affect the cardiovascular system too.

- SARS-CoV-2 can damage the myocardium by direct viral invasion or indirectly through inflammation, endothelial activation and microvascular thrombosis.
- Myocardial injury affects about one-quarter of patients with COVID-19, even those without prior cardiovascular disease.
- Patients with COVID-19 that experience myocardial injury have higher hospital mortality rates and can present long-term complications.
- The diagnosis of myocardial injury can be particularly challenging in the context of COVID-19, particularly in patients with advanced disease.

Introduction.

The new coronavirus-associated disease 2019 (COVID-19), due to severe acute respiratory syndrome coronavirus-2 (SARS-CoV-2), represents an unprecedented public health emergency that has been accompanied by a global health crisis. Although SARS-CoV-2 primarily infects the respiratory system, causing a variety of clinical presentations, from asymptomatic infection to interstitial pneumonia and severe acute respiratory distress syndrome (ARDS), the cardiovascular implications are also significant, especially in their contribution to disease morbidity and mortality.

When the cardiovascular system is affected, complications can include myocardial injury, acute myocardial infarction, heart failure, myocarditis, dysrhythmias, and venous thromboembolic events (1). While various studies have demonstrated an association between pre-existing cardiovascular disease and severe COVID-19 manifestations, it is possible that the viral infection itself may lead to cardiac complications or exacerbate pre-existing cardiovascular conditions (2,3).

Acute myocardial injury is not uncommon in patients with COVID-19 and correlates with disease severity (4). Additionally, patients with long-term coronary artery disease or with risk factors for atherosclerotic disease are at heightened risk of acute coronary syndromes (ACS) if infected with SARS-CoV-2. Acute coronary events in COVID-19 patients may be the result of the systemic inflammatory hyperactivity, triggered by the viral infection and mediated by circulating cytokines

that interact with pre-existing atherosclerotic plaques, potentially causing plaque instability and rupture, ultimately leading to a type 1 myocardial infarction (5). In patients that eventually overcome myocardial injury and SARS-CoV-2 infection there is evidence of long term cardiovascular complications, although the magnitude of these sequelae is still unclear.

Physiopathological Involvement of the Cardiovascular System.

SARS-CoV-2 primarily infects cells in the respiratory tract, causing a wide spectrum of respiratory manifestations, from asymptomatic or mild infection to bilateral interstitial pneumonia and severe acute respiratory distress syndrome (ARDS) (1). There is also evidence supporting the affinity of the virus for multiple tissues, suggesting that SARS-CoV-2 has an organotropism that extends beyond the respiratory system, involving the brain, the liver, the kidney and the cardiovascular district (6). When the cardiovascular system is affected a vast range of complications can occur, from myocardial injury and acute myocardial infarction to heart failure, myocarditis, dysrhythmias, and venous thromboembolic events (1).

Previously published reports have described increased incidence of myocardial injury among COVID-19 patients (7). During SARS-COV-2 infection the myocardium may be damaged by the viral invasion of cardiac muscle cells, by inflammation and production of free radicals and reactive oxygen species, by microvascular thrombosis and a disproportion between oxygen supply and demand (8). As a result, myocardial dysfunction, HF, myocardial injury and both type I and type 2 myocardial infarction may manifest, mediated by these one or more of these underlying mechanisms. Cardiac tissue tropism of SARS-CoV-2 is supported by the findings of an autopsy series of 20 patients: detectable viral SARS-CoV genome was found in 7 of the 20 heart samples, along with increased myocardial fibrosis and inflammation (9).

Direct viral invasion is not the only mechanism through which SARS-CoV-2 can damage the heart. A particularly interesting interaction has been described between SARS-CoV-2 and the renin angiotensin system (RAS) (10). The main hypothesis is that the RAS may be involved the pathophysiology of COVID-19 via activation of the classic pathway. The angiotensin converting enzyme-2 (ACE2) serves as a master regulator of the RAS. By metabolizing the vasoconstricting and pro-inflammatory angiotensin II (Ang II), ACE2 generates Ang 1-7, which counteracts the

pro-inflammatory and pro-oxidant effects of Ang II (11). Molecular studies have demonstrated that ACE2 is the SARS-CoV-2 cell entry receptor, through the activation of the viral outer membrane spike protein S by transmembrane protease serine 2 (TMPRSS2) (12). SARS-CoV-2 uses ACE2 as the port of entry by binding the extracellular domain of the host receptor through the S1/S2 subunits of the transmembrane spike glycoprotein (13,14). Once a cell becomes infected with SARS-CoV-2, ACE2 is internalised, the virus can enter the cell and release its RNA to initiate and replication and transcription of the viral genome. After synthesis and assembly of structural proteins, new virus is released from the cell by exocytosis, while host cells may be disabled or destroyed in the process (15). Beyond causing direct cell damage through viral infiltration, SARS-CoV-2 downregulates ACE 2 expression and Ang 1-7 production, leading to the loss of the RAS counter-regulatory protective arm (16). By hampering the expression of ACE2, the beneficial degradation of Ang II to the counter-regulatory Ang (1–7) decreases, leading to unopposed Ang II effects, mediated by the receptor AT1. The AngII/AT1 activation yields a number of unfavorable effects, which include vasoconstrictive effects, but also host potentially detrimental effects on the endothelium, inflammation, and coagulation, ultimately inceasing vascular permeability and promoting organ damage (Figure 1) (17,18). These findings are supported by the fact that COVID-19 patients often present with raised AngII levels (19,20). ACE2 is widely expressed in the lung, but can also be found in high concentrations in the circulatory system at the level of arterial and venous endothelium as well largely expressed by myocardial pericytes (21, 22).

Cardiovascular damage mediated by SARS-CoV-2 may therefore be the results of three different pathways:

- Direct myocardial damage due to viral entry through ACE2, resulting in myocardial cell destruction and inflammation;
- Indirect injury due to ACE2 downregulation following viral replication, with subsequent hyperactivation of the Ang II/AT1 system, responsible of vasoconstrictive, pro-inflammatory and pro-oxidant effects
- Indirect injury through the activation of B and T immune cells, leading to a systemic inflammatory response and increased cardiac stress due to hypoxemia (23,24).

The immune-mediated pathway can generate a cytokine storm with high circulating levels of IL-2, IL-7, IL-10 and TNF, as a result of altered immune response. This mechanism has been observed in severe forms of COVID-19 and can mediate myocardial injury as well as lung injury (particularly diffuse alveolar damage) finally leading to multiorgan failure. Components of the systemic inflammatory response can exert a negative inotropic effect, promote cardiomyocyte apoptosis and fibrosis and induce the release of pro-coagulant factors (25). The high plasma levels of activated macrophages that usually accompany conditions of hypercytopenia, can lead to further release of cytokines, including IL-1 β and IL-6, which promote the expression of adhesion molecules, inflammatory cell infiltration, and vascular inflammation, contributing to formation and propagation of microcirculatory lesions and endothelial dysfunction (26). Macrophages can also release procoagulant factors, further accelerating inflammation and augmenting a pro-thrombotic condition and to thrombotic micro-angiopathy (27). High circulating levels of macrophages might also interact with pre-existing atherosclerotic plaques, leading to rupture of the fibrous cap and possibly causing type 1 myocardial infarction (28). These pathways are not unique to SARS-CoV-2 as viral infections are known to determine adverse cardiovascular events by precipitating plaque rupture in the setting of inflammation and a prothrombotic state (29). It is also possible that hyper-inflammation may generate a supply-demand mismatch at the level of the myocardium. SARS-CoV-2 infection can therefore precipitate myocardial injury by determining an oxygen supply-demand imbalance, either with or without acute coronary plaque pathology (type 1 and 2 myocardial infarction).

SARS-CoV-2 can attack the cardiovascular system through different strategies. Through direct damage of myocytes mediated by the virus as well as indirect mechanisms due to RAS pathway dysregulation, hyperinflammation leading to endothelial dysfunction in different districts, activation of procoagulant factors with microvascular thrombosis and oxygen supply-demand imbalance (Figure 2). These mechanisms can take place in the presence of pre-existing cardiovascular conditions or in patients without a clinical history of CVD. Nonetheless, individuals with cardiovascular comorbidities or diabetes are at greater risk of experiencing a more aggressive SARS-CoV2 infection and the related cardiovascular complications (30).

Prevalence and clinical outcome of myocardial injury in COVID-19.

The detection of least one elevated cardiac troponin value above the 99th percentile upper reference limit defines myocardial injury. While myocardial infarction (MI) represents a manifestation of myocardial injury, it requires clinical evidence of acute myocardial ischemia in order to perform the diagnosis. There are various sub-types of MI, the most common being type 1 infarction (T1MI; characterized by plaque rupture, ulceration, erosion, or dissection resulting in coronary thrombosis) and type 2 infarction (T2MI, secondary to myocardial oxygen supply-demand mismatch in the absence of coronary thrombosis) (31). Individuals infected with SARS-CoV-2 appear to be in a condition of increased susceptibility to various forms of myocardial injury (32).

A study conducted in Wuhan showed evidence of cardiac damage with high levels of circulating troponin in up to 28% of patients with SARS-CoV-2. Furthermore, patients with evidence of cardiac injury had higher mortality rates compared those without (51.2% vs. 4.55%, $p < 0.001$). Complications such as acute respiratory syndrome distress, electrolyte alteration and acute kidney injury were prevalent in patients with cardiac injury suggesting how the cardiac involvement plays a detrimental effect in the prognosis of these patients (33)

A recently published review, comprised of 26 studies including a total of 11,685 patients, estimated a lower prevalence of acute myocardial injury among SARS-CoV-2 infected patients, with around 20% showing evidence of myocardial injury (detected through the sample of troponin and/or creatine-kinase MB). In discussing the physiopathological mechanisms, the Authors also suggest a possible clinical role of cardiac biomarkers in the risk stratification of COVID-19 (34, 35).

A systematic review published in 2021 estimated the rate of new cardiac injury between 7.2 and 77% respectively in live and dead SARS-CoV-2 infected cases, reiterating the concept that cardiac injury is associated to worse outcomes and higher rates of mortality, predominantly driven by development of shock and malignant arrhythmias. In fact, about 46.3% of patients with cardiac injury required mechanical ventilation, 58.5% experienced acute respiratory distress syndrome and 15.9% suffered from electrolyte disturbance. In addition, the levels of troponin I appeared to be inversely correlated with the days of survival (36).

In a multicenter retrospective cohort study including 2736 patients, 36 % were found to have elevated troponin concentration. Even small increases in troponin I levels (ranging from 0.03 to 0.09 ng/ml), found in the 16% of the entire cohort of patients, were significantly associated with the death of the patients (adjusted hazard ratio: 1.75; 95% CI: 1.37 to 2.24; $p < 0.001$). Patients with evidence of more robust damage to the myocardium may experience over a three-fold increase in the risk of mortality. Patients with pre-existing cardiovascular disease (CVD) are more likely to experience myocardial injury compared to those without (37).

Principal imaging findings in COVID-19 patients with myocardial injury.

The clinical presentation of myocardial injury in patients with COVID-19 is usually atypical and therefore hard to diagnose. The aetiology of the rise in troponin levels in patients with COVID-19 has not been clearly defined. Cardiac damage can arise in patients with no previous history of CVD and in the absence of chest pain. Diagnosing pathologies like myocarditis in patients with COVID-19 and increased levels of troponin is quite challenging, given the scarcity of studies that correlate the evidence from imaging techniques such as cardiac MRI or from invasive methods such as endomyocardial biopsy to the clinical and echocardiographic findings in these patients. Additionally, the latency between the onset of symptoms and the evidence of myocardial injury (about 14 days) raises doubts as to whether myocyte damage can be considered only as a marker of advanced disease severity or if should directly imply a greater risk of COVID-19 mortality (8, 38, 39, 40). A recent study evaluating a total of 201 COVID-19 patients with critical and non-critical clinical conditions and with myocardial injury, detected through an elevation of CK-MB and Troponin-I levels, reported 18.7% of cases showing evidence of echocardiographic abnormalities. The main abnormalities were: right ventricular dilatation and dysfunction (prevalent in critical patients). The Authors were able to highlight the direct contribution of COVID-19 to the myocardial injury of these patients. In addition, 43.7% of patients had new changes at electrocardiography (ECG) and 36.3% had signs of ST depression (41).

Cardiac MRI (CMR) represents the hallmark of the morphological definition and classification of myocardial tissue pathology, especially in patients with myocardial edema. In a systematic review by Ojha et al including 199 patients from 34 studies, myocarditis was the most common diagnosis at cardiac MRI in patients with evidence of myocardial injury (40.2% of cases). Mapping

abnormalities, edema and late gadolinium enhancement (LGE) represented the most frequently detected myocardial findings (42). In a prospective observational trial by Puntmann et al. including 100 recently recovered COVID-19 cases, abnormal findings at CMR were found in 78% of patients, of which 60% showed ongoing myocardial inflammation with an increased native T2 (in a minority of cases regional scar and pericardial enhancement were detected), regardless of pre-existing conditions and COVID-19 severity, raising concerns on the long term consequences of SARS-CoV-2 (43). The majority of patients experienced only mild forms of illness (43).

The prevalence of cardiac damage at CMR was quite lower in another recent multicenter trial involving 148 cases of severe COVID-19 recruited from six different facilities and with laboratory evidence troponin elevation. The trial evaluated patients after discharge through CMR. The CMR protocol included adenosine stress perfusion (where clinically appropriate) and was performed at a median of 68 days post-discharge. 26% of CMRs showed evidence of a myocarditis-like scar, 22% of infarction or ischemia, 6% were characterised by combination of both. The majority of myocarditis-like lesions involved 3 or less segments and was not accompanied by left ventricular dysfunction, although 30% of these patients had active myocarditis. Stress perfusion revealed inducible ischemia in 26% of cases and myocardial infarction findings in 19%. These findings suggest how even after discharge the rate of cardiac injury remains high. About a quarter of all patients included in the trial experienced ischemic heart disease (in the absence of previous CVD history in 2/3 of cases) (44). The discrepancy in prevalence of cardiac abnormalities at CMR that emerges from the two previously cited studies can be explained by differences in the selection of study participants and in the definition of myocardial injury and inflammation using isolated or combined CMR parameters and, additionally, by the different latency periods between the acute phase of COVID-19 and the timing of CMR. Moreover, abnormal T1 sequences and LGE may overdiagnose myocardial inflammation if used alone. The studies did not investigate the possibility of underlying and silent pathological cardiac conditions not directly related to COVID-19. Several limitations affected these studies, including the absence of a description of patients' symptoms and their correlation to imaging findings (45). A recent literature review examining 277 COVID-19 patients undergoing autopsy showed that the true prevalence of myocarditis was lower than 2%. Cardiovascular histopathologic findings potentially related to COVID-19 infections were found in the 47.8% of cases. The findings included myocardial microvascular thrombi, inflammation or intraluminal megakaryocytes. The authors specified that the wide differences in histology reports

found in the studies may be a marker of observer bias (46). There are several ongoing studies with larger sample sizes, an accurate standard protocol of imaging assessment and longer follow up periods that aim to explore the mid-term and long-term cardiac sequelae following COVID-19 and identify factors that could significantly affect the outcomes of these patients.

Myocardial infarction type 1, 2 and 3.

This paragraph explores the challenges in the management of the different types of MI and the possible overlap of acute pathologies (whether myocardial, pulmonary or systemic) that further nuance the diagnosis (47, 48).

The largest study investigating COVID-19 and acute cardiovascular events is a Swedish study involving 86,742 patients diagnosed with COVID-19 and a matched population of controls (348,481 patients). The Authors calculated the incidence rate ratio (IRR) of acute MI following COVID-19. The IRR was calculated in two separate analyses: including the day of exposure to SARS-CoV-2 (day 0) and excluding day 0. Excluding day 0 from the analysis lead to the estimation of the IRR of acute MI of 2.89 (95% CI 1.51-5.55) in the first week of infection, 2.53 (95% CI 1.29-4.94) and 1.60 (95% CI 0.84-3.04) respectively in the second week and in the third and fourth weeks. The inclusion of day 0 in the analysis resulted in a significant rise in the IRR during the first week (IRR 8.44; 95% CI 5.45-13.08) followed by comparable rate ratios in the remaining weeks. The analysis that excludes the day of viral exposure ensures potential elimination of testing bias since there is a possibility of a higher likelihood of detecting even asymptomatic forms of SARS-COV-2 in patients that are admitted to the hospital for MI or ischemic stroke. On the other hand, the exclusion of the day of viral exposure may lead to an underestimation of the true risk of cardiovascular events (49). These results seem to clash with the significant reduction in hospital admission rates for acute ischemic cardiovascular events (both acute coronary syndromes and ischemic strokes) that has been described during the initial phases of the pandemic (50, 51). A possible explanation of this discrepancy is that particularly during the first wave of the pandemic a large amount of patients experiencing acute coronary syndromes (ACS) and acute ischemic stroke did not seek timely medical attention for fear of exposure to SARS-CoV-2 at the hospital or to respect measures of physical distancing. Another possible explanation is related to the

clinical instability of patients with COVID-19 and the rapid deteriorating of the conditions of patients with severe forms, preventing a complete diagnostic evaluation (49,52)

There are also certain characteristics of patients hospitalized for STEMI and affected by COVID-19 that have been recently described in the literature and that raise concern among providers. Specifically, a study including a nationwide registry of 1010 consecutive patients treated within 42 specific STEMI care networks, investigated the clinical, procedural and in-hospital prognostic features of COVID-19 patients affected by STEMI. This population showed a significant rise in stent thrombosis (3.3% vs 0.8%, $p=0.020$), cardiogenic shock (9.9% vs 3.8%, $p=0.007$) and in-hospital mortality compared to non-COVID-19 STEMI patients (23.1% vs 5.7%, $p<0.0001$) (53).

A single center observational study of 115 consecutive patients with STEMI managed by primary percutaneous coronary intervention (PCI) showed a higher thrombus burden and higher rates of multivessel thrombosis (17.9% vs 0%, $p=0.003$) and stent thrombosis (10.3% vs 1.2%, $p=0.04$) in patients with COVID-19 compared to non-COVID patients. Although TIMI flow and thrombus grade were similar in the two groups, the modified thrombus grade after first device resulted higher in patients with COVID-STEMI (75% vs. 31%; $p=1/4\ 0.0006$). Of these cases of COVID-STEMI a high percentage (about 60% vs 9.2% $p=0.002$) received a Gp IIb/IIIa and underwent thrombectomy (17.9% VS 1.3%) when compared to non-COVID patients. The patients in the COVID-19 group had higher proportions of hypertension, diabetes, dyslipidemia and previous PCI. The myocardial blush grade (MBG) resulted significantly lower in the COVID-STEMI (MBG of 2 to 3 in 54% vs. 93%, $p<0.0001$); the post-procedural median left ventricular ejection fraction (LVEF) resulted lower in COVID-STEMI patients (42.5% vs 45.0%; $p=0.019$) as well as higher peak plasma troponin levels. The higher thrombus burden found in the COVID-STEMI group may represent a requirement for a more aggressive antithrombotic therapy in selected cases, although the actual evidence supporting this conduct is still poor (54).

Data investigating ACS and COVID-19 remain conflictual and the association is still uncertain. A systematic review and meta-analysis including 50123 patients from 10 studies revealed a non statistically significant difference in admission rates of patients with STEMI during the pandemic compared to the previous year (incidence rate ratio=0.789, 95% CI 0.730 to 0.852 $p=0.01$) and no increases in mortality for STEMI patients treated during the pandemic (OR=1.178, 95% CI 0.926 to 1.498, $p=0.01$). What emerged from this review is that door-to-balloon time was

significantly prolonged in STEMIIs treated during the pandemic. While these results harbor uncertainty regarding the impact of the pandemic on STEMI admission rates or mortality, they shed light on the organizational strain that facilities faced in the midst of the pandemic response (55).

Diagnosis and management in patients with type 2 MI and COVID-19 are challenging, with repercussions on time to coronary angiographic evaluation. Inaccurate diagnosis of type 1 MI instead of type 2 and difficulties with differential diagnosis between MI and myocarditis might lead to an overestimation of acute MI. In a study by Stefanini et al. conducted on 28 patients with a diagnosis of STEMI that were promptly referred to the catheterization lab for urgent coronary angiography, 60.7% had a culprit lesion requiring urgent percutaneous treatment while 39.3% didn't show any signs of coronary obstructive lesion at angiography (56).

Unfortunately the Authors didn't investigate if the clinical presentation was attributable to a type 2 MI or to myocarditis or to SARS-CoV-2 related endothelial dysfunction. It is reasonable to hypothesize that a type 2 MI due to demand ischemia might be much more common in patients experiencing COVID-19. The condition of systemic inflammation triggered by viral infections, such as coronavirus and influenza virus, (57) may lead to oxygen supply-demand mismatch in the myocardium. It is also critical to highlight that it is clinically challenging to perform a correct differential diagnosis between non-STEMI ACS from other conditions that imply a form of myocardial injury such as hypoxemia, arrhythmias, sepsis or from myocarditis. To further complicate the matter, it is possible that these conditions may overlap, particularly in complex patients experiencing severe COVID-19. Sudden cardiac deaths or unexplained deaths have been reported in patients with SARS-CoV-2 infection and a previously diagnosed coronary artery disease. In this subset of patients it is possible to speculate a type 3 MI as the cause of the demise (58,59,60)

The Tako-Tsubo syndrome (TTS) is another cardiomyopathy that may determine myocardial injury in COVID-19 patients. TTS consists in a transient acute myocardial dysfunction, often characterized by circumferential myocardial regional akinesis/ipokinesis, leading to clinical acute heart failure, and in some cases mimicking an acute MI. Although the definite physiopathology of TTS has not yet been totally clarified, it is known that the sympathetic stimulation (i.e. catecholamine-induced microvascular impairment) driven by sudden stress represents a trigger and

other evidences suggest how ongoing inflammation, infections and other clinical conditions such as respiratory failure may be involved in the aetiology (61).

A case series of 118 consecutive COVID-19 patients undergoing trans-thoracic evaluation found ultrasound features of TTS in 4.2%. These patients also had higher level of plasmatic Troponin compared to patients without TTS myocardial injury and high rates of in-hospital complications and mortality (62). These findings are in line other authors that reported high rates of severe respiratory and cardiac insufficiency eventually leading to greater oxygen requirements, use of vasopressors and eventually cardiac ventricular support devices in patients with TTS myocardial injury associated with COVID-19 (63-65).

The available evidence on COVID-19 and myocardial injury highlights the necessity to perform an accurate evaluation of the troponin elevation (i.e of the myocardial injury), of the patients' clinical features and an appropriate risk stratification. Direct invasive testing should be reserved for patients with a high pre-test probability of coronary artery disease (CAD), while CT-scan or CMR are appropriate tests for patients with an intermediate probability of CAD, in order to either evaluate epicardial arteries coronary arteries and rule out myocarditis. Patients with a low risk of CAD should be referred to strict follow up.

Patients with COVID-19 that in addition experience a STEMI or very high risk NSTEMI should be referred to the cathlab within the timeframe suggested by the current guidelines. Fibrinolysis should be considered only in case of difficulties in patients' transfer to a hub center in order to perform timely PCIs (66, 67).

Multisystem inflammatory syndrome in children (MIS-C).

Although COVID-19 usually represents a mild entity among children, with approximately 2 to 6% requiring intensive care, the infection should not be underestimated in the pediatric population (68). A multisystem inflammatory syndrome (MIS-C) caused by SARS-CoV-2 has been reported among the pediatric population from several countries. MIS-C can lead to a large spectrum of symptoms that mimic a Kawasaki-like disease. Clinical manifestations range from persistent pyrexia to polymorphic rash, conjunctivitis, mucosal abnormalities and myocardial involvement (including acute myocardial dysfunction, arrhythmias and acute pericarditis) (68).

Once again the cytokine storm plays a role in the pathogenesis of MIS-C. The condition of hyperinflammation can generate multiple consequences within the cardiac district. In severe cases there have been reports of coronary artery dilatation and aneurysm (8-24% of patients), which may be due to the state of hyperinflammation with disruption of the arterial wall, as seen in Kawasaki disease(KD) (69).

Other clinical features described in children affected by MIS-C are acute myocardial dysfunction, hypotension requiring fluid resuscitation and, in some cases, cardiogenic shock requiring cardiac inotropic support, mechanical ventilation and extracorporeal membrane oxygenation (69).

A key clinical difference between MIS-C and KD is represented by the fact that ventricular dysfunction and eventually shock are common presentations in MIS-C (50% of cases) and occur less frequently in children with KD (5-10%) (69).

Recent evidence suggests that the administration of immunomodulatory drugs during the acute phase of the illness, such as intravenous immunoglobulines and steroids, may reverse the dysregulated inflammatory response yielding to recovery within days or a few weeks. Anticoagulation therapy is also suggested in the pediatric patients presenting with severe ventricular dysfunction and in case of evidence of giant coronary aneurysm (69).

Although MIS-C is associated to low mortality, nothing is known of its mid and long term sequelae.

Conclusions.

On the basis of the current literature on myocardial injury during COVID-19 it is possible to conclude that this association is not uncommon. Myocardial injury can be considered as a concerning complication of SARS-CoV-2 infection, that can eventually lead to a large spectrum of myocardial pathologies (i.e. myocarditis, myocardial infarction, Tako-tsubo syndrome) through the interaction between the virus and myocardial and endothelial cells, mediated by direct viral invasion or indirect mechanisms such as the down-regulation of ACE2 receptor expression. Immune-mediate over-response, cytokine storm and activation of prothrombotic pathways are

further mechanisms of myocardial damage that contribute to the various forms of myocardial injury that have been described (22,23,70).

Although a trend of reduction in the number of hospital admissions for MI has been described, particularly during the first wave of pandemic, it is necessary to interpret these findings with caution and to consider the weight of other factors such as patient's reluctance to seek medical attention due to fear of in-hospital SARS-CoV-2 exposure or the strain on the organizational capacity of facilities in building the response to the pandemic (49,52, 71).

While the direct impact of acute myocardial injury on the mortality of COVID-19 patients has been described there is also evidence of long-term sequelae of myocardial injury (both inflammatory and ischemic) that are particularly concerning in older patients and in patients with cardiovascular comorbidities (72).

There is therefore a pressing need to continue investigating these new and complex clinical entities in order to understand how to treat and manage these patients. It is possible to hypothesize the need for dedicated protocols that involve a strict cardiovascular follow-up through both clinical and sequential imaging evaluation, based on the patients' comorbidities and overall risk stratification.

References.

1. Long B, Brady WJ, Koyfman A, Gottlieb M. Cardiovascular complications in COVID-19. *Am J Emerg Med.* 2020 Jul;38(7):1504-1507.
2. Huang C, Wang Y, Li X, et al Clinical features of patients infected with 2019 novel coronavirus in Wuhan, China. *The Lancet.* 2020;395:497–506.
3. Guan WJ, Ni ZY, Hu Y et al. China Medical Treatment Expert Group for Covid-19. Clinical Characteristics of Coronavirus Disease 2019 in China. *N Engl J Med.* 2020 Apr 30;382(18):1708-1720. doi: 10.1056/NEJMoa2002032.
4. Efros O, Barda N, Meisel E et al. Myocardial injury in hospitalized patients with COVID-19 infection-Risk factors and outcomes. *PLoS One.* 2021 Feb 26;16(2):e0247800. doi: 10.1371/journal.pone.0247800.
5. Sheth AR, Grewal US, Patel HP, Thakkar S, Garikipati S, Gaddam J, Bawa D. Possible mechanisms responsible for acute coronary events in COVID-19. *Med Hypotheses.* 2020 Oct;143:110125. doi: 10.1016/j.mehy.2020.110125
6. Puelles VG, Lütgehetmann M, Lindenmeyer MT et al. Multiorgan and Renal Tropism of SARS-CoV-2. *N Engl J Med.* 2020 Aug 6;383(6):590-592. doi: 10.1056/NEJMc2011400.
7. Gu ZC, Zhang C, Kong LC et al. Incidence of myocardial injury in coronavirus disease 2019 (COVID-19): a pooled analysis of 7,679 patients from 53 studies. *Cardiovasc Diagn Ther.* 2020 Aug;10(4):667-677.
8. Giustino G, Croft LB, Stefanini GG et al. Characterization of Myocardial Injury in Patients With COVID-19. *J Am Coll Cardiol.* 2020 Nov 3;76(18):2043-2055.
9. Oudit GY, Kassiri Z, Jiang C, Liu PP, Poutanen SM, Penninger JM, Butany J. SARS-coronavirus modulation of myocardial ACE2 expression and inflammation in patients with SARS. *Eur J Clin Invest.* 2009;39:618–625.
10. Babapoor-Farrokhran S, Gill D, Walker J, Rasekhi RT, Bozorgnia B, Amanullah A. Myocardial injury and COVID-19: Possible mechanisms. *Life Sci.* 2020 Jul 15;253:117723.

11. Laghnam D, Jozwiak M, Nguyen LS. Renin-Angiotensin-Aldosterone System and Immunomodulation: A State-of-the-Art Review. *Cells*. 2021 Jul 13;10(7):1767.
12. Hoffmann M, Kleine-Weber H, Schroeder S et al. SARS-CoV-2 Cell Entry Depends on ACE2 and TMPRSS2 and Is Blocked by a Clinically Proven Protease Inhibitor. *Cell*. 2020 Apr 16;181(2):271-280.e8.
13. Li W., Moore M.J., Vasllieva N., Sui J., Wong S.K., Berne M.A. Angiotensin-converting enzyme 2 is a functional receptor for the SARS coronavirus. *Nature*. 2003;426(6965):450–454.
14. Huang Y, Yang C, Xu XF et al. Structural and functional properties of SARS-CoV-2 spike protein: potential antivirus drug development for COVID-19. *Acta Pharmacol Sin*. 2020 Sep;41(9):1141-1149.
15. Liu PP, Blet A, Smyth D, Li H. The science underlying COVID-19: implications for the cardiovascular system. *Circulation* 2020;142:68–78.
16. Sankrityayan H, Kale A, Sharma N et al. Evidence for Use or Disuse of Renin-Angiotensin System Modulators in Patients Having COVID-19 With an Underlying Cardiorenal Disorder. *J Cardiovasc Pharmacol Ther*. 2020 Jul;25(4):299-306.
17. Walls AC, Park YJ, Tortorici MA et al. Structure, Function, and Antigenicity of the SARS-CoV-2 Spike Glycoprotein. *Cell*. 2020 Apr 16;181(2):281-292.e6.
18. Kuba K., Imai Y., Penninger J.M. Angiotensin-converting enzyme 2 in lung diseases. *Curr Opin Pharmacol*. 2006;6(3):271–276.
19. Arentz M., Yim E., Klaff L., Lokhandwala S., Riedo F.X., Chong M. Characteristics and outcomes of 21 critically ill patients with COVID-19 in Washington State. *JAMA – J Am Med Assoc*. 2020;323:1612–1614.
20. Liu Y., Yang Y., Zhang C. et al. Clinical and biochemical indexes from 2019-nCoV infected patients linked to viral loads and lung injury. *Sci China Life Sci*. 2020;63:364–374.
21. Zhou F, Yu T, Du R, et al Clinical course and risk factors for mortality of adult inpatients with COVID-19 in Wuhan, China: a retrospective cohort study. *The Lancet*. 2020;395:1054–1062.

22. Chen L, Li X, Chen M, Feng Y, Xiong C. The ACE2 expression in human heart indicates new potential mechanism of heart injury among patients infected with SARS-CoV-2. *Cardiovasc Res*. 2020 May 1;116(6):1097-1100.
23. Mehta P, McAuley DF, Brown M et al. HLH Across Speciality Collaboration, UK. COVID-19: consider cytokine storm syndromes and immunosuppression. *Lancet*. 2020 Mar 28;395(10229):1033-1034.
24. Clerkin KJ, Fried JA, Raikhelkar J et al. COVID-19 and Cardiovascular Disease. *Circulation*. 2020 May 19;141(20):1648-1655.
25. Moccia F, Gerbino A, Lionetti V et al. COVID-19-associated cardiovascular morbidity in older adults: a position paper from the Italian Society of Cardiovascular Researches. *Geroscience*. 2020 Aug;42(4):1021-1049.
26. Tay MZ, Poh CM, Rénia L et al. Ng LFP (2020) The trinity of COVID-19: immunity, inflammation and intervention. *Nat Rev Immunol* 20:363–374.
27. Ramadan MS, Bertolino L, Marrazzo T, et al. The Monaldi Hospital Cardiovascular Infection Study Group. Cardiac complications during the active phase of COVID-19: review of the current evidence. *Intern Emerg Med*. 2021 May 27:1–11.
28. Nencioni A, Trzeciak S, Shapiro NI. The microcirculation as a diagnostic and therapeutic target in sepsis. *Intern Emerg Med*. 2009 Oct;4(5):413-8.
29. Xiong TY, Redwood S, Prendergast B, Chen M. Coronaviruses and the cardiovascular system: acute and long-term implications. *Eur Heart J*. 2020 May 14;41(19):1798-1800.
30. Perrotta F, Corbi G, Mazzeo G et al. COVID-19 and the elderly: insights into pathogenesis and clinical decision-making. *Aging Clin Exp Res*. 2020 Aug;32(8):1599-1608.
31. Thygesen K, Alpert JS, Jaffe AS, et al. Executive Group on behalf of the Joint European Society of Cardiology (ESC)/American College of Cardiology (ACC)/American Heart Association (AHA)/World Heart Federation (WHF) Task Force for the Universal Definition of Myocardial Infarction. Fourth universal definition of myocardial infarction (2018). *J Am Coll Cardiol*. 2018;72(18):2231-2264.

32. Bonow RO, Fonarow GC, O'Gara PT et al. Association of Coronavirus Disease 2019 (COVID-19) With Myocardial Injury and Mortality. *JAMA Cardiol.* 2020 Jul 1;5(7):751-753.
33. ShiS, QinM, ShenB, CaiY et al. Association of cardiac injury with mortality in hospitalized patients with COVID-19 in Wuhan, China [published online March 25, 2020]. *JAMA Cardiol.*
34. Bavishi C, Bonow RO, Trivedi V, et al. DL (2020) Special article—Acute myocardial injury in patients hospitalized with COVID-19 infection: a review. *Prog Cardiovasc Dis* 63:682–689.
35. Nishiga M, Wang DW, Han Y et al. (2020) COVID- 19 and cardiovascular disease: from basic mechanisms to clinical perspectives. *Nat Rev Cardiol* 17:543–558.
36. Moayed MS, Rahimi-Bashar F, Vahedian-Azimi A et al. Cardiac Injury in COVID-19: A Systematic Review. *Adv Exp Med Biol.* 2021;1321:325-333.
37. Lala A, Johnson KW, Januzzi JL, et al. Prevalence and impact of myocardial injury in patients hospitalized with COVID-19 infection. *J Am Coll Cardiol* 2020;76:533–46.
38. Guo T, Fan Y, Chen M, et al. Cardiovascular implications of fatal outcomes of patients with coronavirus disease 2019 (COVID-19). *JAMA Cardiol* 2020;27:1–8.
39. Shi S, Qin M, Shen B, et al. Association of cardiac injury with mortality in hospitalized patients with COVID-19 in Wuhan, China. *JAMA Cardiol* 2020;25:802–10.
40. Romero J, Alviz I, Parides M, Della Rocca D et al. T-wave inversion as a manifestation of COVID-19 infection: a case series. *J Interv Card Electrophysiol.* 2020 Dec;59(3):485-493.
41. Liaqat, A., Ali-Khan, R.S., Asad, M. et al. Evaluation of myocardial injury patterns and ST changes among critical and non-critical patients with coronavirus-19 disease. *Sci Rep*11, 4828 (2021).
42. Ojha V, Verma M, Pandey NN et al. Cardiac magnetic resonance imaging in coronavirus disease 2019 (COVID-19): a systematic review of cardiac magnetic resonance imaging findings in 199 patients. *J Thorac Imaging* 2021;36:73–83.

43. Puntmann VO, Carerj ML, Wieters I et al. Outcomes of cardiovascular magnetic resonance imaging in patients recently recovered from coronavirus disease 2019 (COVID-19). *JAMA Cardiol* 2020;5:1265–1273.
44. Kotecha T, Knight DS, Razvi Y et al. Patterns of myocardial injury in recovered troponin-positive COVID-19 patients assessed by cardiovascular magnetic resonance *European Heart Journal*, Volume 42, Issue 19, 14 May 2021, Pages 1866–1878.
45. Friedrich MG, Cooper, LT What we (don't) know about myocardial injury after COVID-19 *European Heart Journal*, Volume 42, Issue 19, 14 May 2021, Pages 1879–1882.
46. Halushka MK, Vander Heide RS. Myocarditis is rare in COVID-19 autopsies: cardiovascular findings across 277 postmortem examinations. *Cardiovasc Pathol* 2021;50:107300.
47. Solomon MD, McNulty EJ, Rana JS, et al. The COVID-19 pandemic and the incidence of acute myocardial infarction. *N Engl J Med* 2020; 383: 691–9
48. Tejada Meza H, Lambea Gil Á, Saldaña AS, et al. Impact of COVID-19 outbreak on ischemic stroke admissions and in-hospital mortality in North-West Spain. *Int J Stroke* 2020; 15: 755–62.
49. Katsoularis I, MD, Fonseca-Rodriguez O, Farrington P et al. Risk of acute myocardial infarction and ischaemic stroke following COVID-19 in Sweden: a self-controlled case series and matched cohort study *Lancet*. 2021 14-20 August; 398(10300): 599–607.
50. Mafham MM, Spata E, Goldacre R, et al. COVID-19 pandemic and admission rates for and management of acute coronary syndromes in England. *Lancet* 2020; 396: 381–89.
51. D'Anna L, Brown M, Oishi S, et al. Impact of national lockdown on the hyperacute stroke care and rapid transient ischaemic attack outpatient service in a comprehensive tertiary stroke centre during the COVID-19 pandemic. *Front Neurol* 2021.
52. Rudilosso S, Laredo C, Vera V, et al. Acute stroke care is at risk in the era of COVID-19: experience at a comprehensive stroke center in Barcelona. *Stroke* 2020; 51: 1991–95.
53. Rodriguez-Leor O, Cid Alvarez AB, Pérez de Prado A. In-hospital outcomes of COVID-19 ST-elevation myocardial infarction patients. *EuroIntervention* 2021;16:1426-1433.

54. Choudry FA, Hamshire SM, Rathod KS et al. High Thrombus Burden in Patients With COVID-19 Presenting With ST-Segment Elevation Myocardial Infarction. *J Am Coll Cardiol*. 2020 Sep 8;76(10):1168-1176.
55. Rattka M, Dreyhaupt J, Winsauer C et al. (2020) Effect of the COVID- 19 pandemic on mortality of patients with STEMI: a systematic review and meta-analysis. *Heart*.
56. Stefanini GG, Montorfano M, Trabattoni D, et al. ST-elevation myocardial infarction in patients with COVID-19: clinical and angiographic outcomes. *Circulation* 2020; 141: 2113–16.
57. Smeeth L, Thomas SL, Hall AJ et al. Risk of myocardial infarction and stroke after acute infection or vaccination. *N Engl J Med* 2004;351:2611–8.
58. Ebinger JE, Shah PK. Declining admissions for acute cardiovascular illness: the Covid-19 paradox. *J Am Coll Cardiol* 2020;76:289–91.
59. Metzler B, Siostrzonek P, Binder RK et al. Decline of acute coronary syndrome admissions in Austria since the outbreak of COVID-19: the pandemic response causes cardiac collateral damage. *Eur Heart J* 2020;41:1852–3.
60. De Rosa S, Spaccarotella C, Basso C, et al. Reduction of hospitalizations for myocardial infarction in Italy in the COVID-19 era. *Eur Heart J* 2020;41:2083–8.
61. Medina de Chazal H, Del Buono MG, Keyser-Marcus L et al. Stress cardiomyopathy diagnosis and treatment: JACC state-of-the-art review *J Am Coll Cardiol*, 72 (2018), pp. 1955-1971).
62. Giustino G, Croft LB, Oates CP, et al. Takotsubo cardiomyopathy in males with Covid-19. *J Am Coll Cardiol* 2020;76:628–9.
63. E, Lombardi C, Campana M, Vivaldi O, Bigni B, Bertozzi B, Passalacqua G (2020) Takotsubo syndrome associated with COVID-19. *Eur J Case Rep Intern Med* 7:001665.
64. Park JH, Moon JY, Sohn KM, Kim YS (2020) Two fatal cases of stress-induced cardiomyopathy in COVID-19 patients. *J Cardio- vasc Imaging* 28:300–303.
65. Nguyen D, Nguyen T, De Bels D, Castro Rodriguez J (2020) A case of Takotsubo cardiomyopathy with COVID 19. *Eur Heart J Cardiovasc Imaging* 21:1052.

66. Matteo Cameli , Maria Concetta Pastore, Giulia Elena Mandoli et al COVID-19 and Acute Coronary Syndromes: Current Data and Future Implications. *Front. Cardiovasc. Med.*, 28 January 2021.
67. Impact of COVID-19 Pandemic on Mechanical Reperfusion for Patients With STEMI. De Luca G, Verdoia M, Cerchek M et al. *Am Coll Cardiol* 2020 Nov 17;76(20):2321-2330.
68. Sperotto F, Friedman K, Son MB et al. Cardiac manifestations in SARS-CoV-2-associated multisystem inflammatory syndrome in children: a comprehensive review and proposed clinical approach. *Eur J Pediatr*. 2021; 180(2): 307–322.
69. Alsaied T, Tremoulet AH, Burns JC et al. Review of Cardiac Involvement in Multisystem Inflammatory Syndrome in Children. *Circulation* 2021 Jan 5;143(1):78-88.
70. Della Rocca DG, Magnocavallo M, Lavallo C. et al Evidence of systemic endothelial injury and microthrombosis in hospitalized COVID-19 patients at different stages of the disease. *J Thromb Thrombolysis*. 2021 Apr;51(3):571-576. doi: 10.1007/s11239-020-02330-1.
71. Versaci F, Scappaticci M, Calcagno S, Del Prete A et al. ST-elevation myocardial infarction in the COVID-19 era. *Minerva Cardiol Angiol* 2021 Feb;69(1):6-8.
72. De Luca G, Cercek M, Jensen LO et al. Impact of COVID-19 pandemic and diabetes on mechanical reperfusion in patients with STEMI: insights from the ISACS STEMI COVID 19 Registry. *Cardiovasc Diabetol*. 2020 Dec 18;19(1):215.

Figure Legends.

Figure 1. SARS-CoV-2 entry in host cells (A and B) and down-regulation of ACE2 expression (C).

Figure 2. Direct (A) and indirect (B) mechanisms of acute myocardial injury during SARS-CoV-2 infection and clinical outcomes.

SARS-CoV-2 Infection & RAS Dysregulation

SARS-CoV-2 surface spike glycoprotein is composed of two sub-units (S1/S2) which enable recognition of ACE2 receptor and cell membrane fusion.



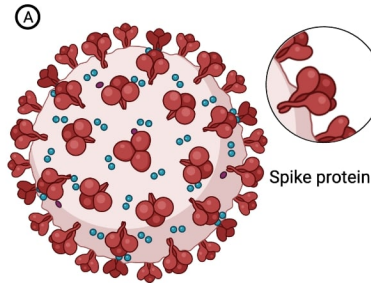

Through the spike proteins SARS-CoV-2 binds ACE2 and enters in the host cell. ACE2 is expressed in various tissues, including the myocardium and endothelial cells.



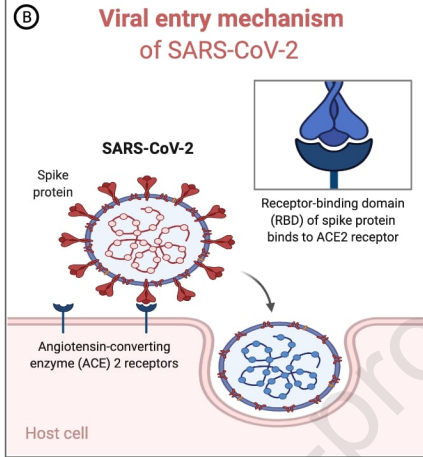

SARS-CoV-2 infection downregulates ACE2 expression leading to detrimental and unopposed Angiotensin II effects



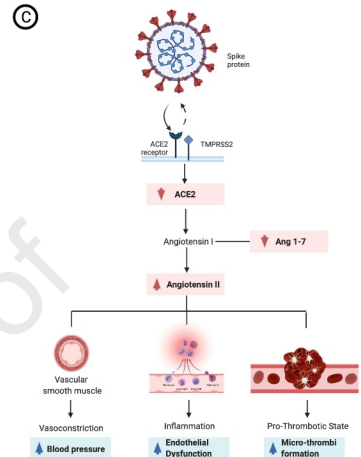

Mechanisms of Myocardial Injury during SARS-CoV-2 Infection

