



Since January 2020 Elsevier has created a COVID-19 resource centre with free information in English and Mandarin on the novel coronavirus COVID-19. The COVID-19 resource centre is hosted on Elsevier Connect, the company's public news and information website.

Elsevier hereby grants permission to make all its COVID-19-related research that is available on the COVID-19 resource centre - including this research content - immediately available in PubMed Central and other publicly funded repositories, such as the WHO COVID database with rights for unrestricted research re-use and analyses in any form or by any means with acknowledgement of the original source. These permissions are granted for free by Elsevier for as long as the COVID-19 resource centre remains active.



# NEUROLOGÍA

[www.elsevier.es/neurologia](http://www.elsevier.es/neurologia)



## LETTER TO THE EDITOR

### Co-expression of anti-NMDAR and anti-GAD65 antibodies. A case of autoimmune encephalitis in a post-COVID-19 patient

### Coexpresión de anticuerpos anti-NMDAR y anti-GAD65. Un caso de encefalitis autoinmune en un paciente post-COVID-19

Dear Editor:

One condition recently associated with coronavirus disease 2019 (COVID-19) is autoimmune encephalitis (AE). This disease presents deficits in cognition, memory, psychosis, abnormal movements, seizures, and coma.<sup>1</sup> All previously reported cases were associated with antibodies against the N-methyl-D-aspartate receptor (anti-NMDAR).<sup>2</sup>

The presence of antibody co-expression in AE has rarely been reported. These cases were related to symptom overlapping and difficult-to-control seizures.<sup>3</sup> To our knowledge, there are no reported cases of antibodies co-expression encephalitis after COVID-19.

We present a case of anti-NMDAR and anti-glutamic acid decarboxylase 65 (anti-GAD65) co-expression encephalitis in a post-COVID-19 patient.

The patient is a 28-year-old man with no history of chronic disease. Two weeks before presentation, he was diagnosed with mild COVID-19. During home isolation, he presented an altered mental state characterized by incoherent speech, somnolence, auditory hallucinations, suicidal ideation, and generalized tonic-clonic seizures. At the evaluation, he presented front-orbital syndrome characterized by catatonic symptoms; no neck stiffness or focal signs were found. The initial laboratory and cerebrospinal fluid (CSF) were normal; the FilmArray meningitis/encephalitis panel (BioFire Diagnostics, Salt Lake City, UT) was negative. However, the brain's magnetic resonance imaging (MRI) revealed hyperintensities in the bilateral anterior cingulate cortex and temporal lobes [Fig. 1A, B]. Electroencephalogram reported subcortical dysfunction in frontal, temporal, and occipital regions; due to suspected viral encephalitis, acyclovir and levetiracetam treatment were started. However, two days later, he presented status epilepticus

requiring orotracheal intubation. Due to his bad evolution, further studies of the CSF were requested, SARS-CoV-2 PCR and anti-SARS-CoV-2 IgG (enzyme-linked immunosorbent assay) were negatives; immunoblotting revealed IgGs against neuronal proteins 150 kDa and 75–50 kDa (NMDAR and GAD65/67), dot-blotting was positive for NMDA, and GAD65 antigen and tissue-based assay with direct immunofluorescence revealed intracellular and cell-surface antigens [Fig. 1C, D]. All laboratory supplies were purchased from Santa Cruz Biotechnology, Inc. Malignancy, systemic autoimmune disease and infections were ruled out.

The patient was treated with methylprednisolone 1 g/daily for five days with partial clinical response. Therefore, we started immunoglobulin at 0.4 g/kg/day for five days with clinical improvement. One week later, he was extubated and discharged home. At six weeks-follow-up, he continues physical rehabilitation and presents neurological sequelae related to mood changes, irritability, and agitation episodes.

The clinical spectrum of autoimmune encephalitis (AE) varies from seizures, psychosis and dysesthesias as seen in the most common presentation (anti-NMDAR) to rare syndromes such as Stiff Person syndrome and limbic encephalitis; these last ones presented in anti-GAD65 encephalitis.<sup>1</sup>

As in our patient, an abnormal electroencephalogram is present in almost 90% of the cases, and T2 hyperintensities are the most common MRI findings.<sup>4</sup>

Recent information suggests that genetic susceptibility patients after SARS-CoV-2 infection can develop neurological damage due to antibodies against viral particles that can affect neurons due to molecular mimicry. Also, during mild-severe infection, lymphopenia could induce regulatory T cell depletion, triggering associated immune hyperactivation.<sup>5</sup>

Besides, there are different techniques to diagnose AE; immunoblotting is still a practice, low-cost sensitive way to detect the classic antibodies.<sup>4</sup> In this case, it was possible to corroborate the presence of the antigens GAD65 and NMDA in the dot-blotting technique and the intracellular and cell-surface antigens in the tissue-based assay.

We hypothesized that an indirect mechanism could have stimulated the production of neuronal antibodies in this patient, where SARS-CoV-2 activated both cellular and humoral immunological that could have generated

<https://doi.org/10.1016/j.nrl.2021.09.003>

0213-4853/© 2021 Sociedad Española de Neurología. Published by Elsevier España, S.L.U. This is an open access article under the CC BY-NC-ND license (<http://creativecommons.org/licenses/by-nc-nd/4.0/>).

Please cite this article as: J. Valadez-Calderon, A. Ordinola Navarro, E. Rodriguez-Chavez et al., Co-expression of anti-NMDAR and anti-GAD65 antibodies. A case of autoimmune encephalitis in a post-COVID-19 patient, *Neurología*, <https://doi.org/10.1016/j.nrl.2021.09.003>



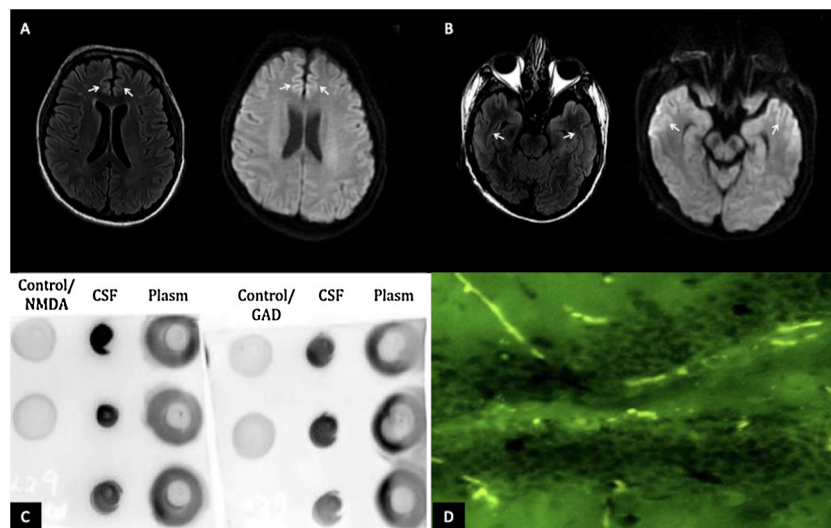

**Figure 1** (A) MRI of the brain in T2 FLAIR and diffusion-weighted imaging showing hyperintensities in the bilateral anterior cingulate cortex and (B) bilateral temporal lobes (white arrows). (C) Dot blot (1:1000 dilution); revealing positivity for the presence of GAD65 and NMDA antigens in the CSF. (D) Tissue-based assay in CSF with direct immunofluorescence showing intracellular and cell-surface antigens (GAD65, NMDA).

antibodies that mimicked NMDAR and GAD65 as a spectrum of the neuropathology in COVID-19.<sup>1,6</sup>

We suggest considering AE as a differential diagnosis in patients with similar presentations and making allowances of unusual antibodies as the cause of the encephalitis.

## Funding

This research did not receive any specific grant from funding agencies in the public, commercial, or not-for-profit sectors.

## Conflicts of interest

The authors declare no conflict of interest.

## Acknowledgments

We thank the patient for providing consent to share his clinical history. Informed consent was obtained from the patient.

## References

1. Dalmau J, Graus F. Antibody-mediated encephalitis. *N Engl J Med*. 2018;378:840–51, <http://dx.doi.org/10.1056/NEJMr1708712>.
2. McHattie AW, Coebergh J, Khan F, Morgante F. Palilalia as a prominent feature of anti-NMDA receptor encephalitis in a woman

with COVID-19. *J Neurol*. 2021;1–3, <http://dx.doi.org/10.1007/s00415-021-10542-5>.

3. Kammeyer R, Piquet AL. Multiple co-existing antibodies in autoimmune encephalitis: a case and review of the literature. *J Neuroimmunol*. 2019;337:577084, <http://dx.doi.org/10.1016/j.jneuroim.2019.577084>.
4. Lee SK, Lee ST. The laboratory diagnosis of autoimmune encephalitis. *J Epilepsy Res*. 2016;6:45–50, <http://dx.doi.org/10.14581/jer.16010>. Published online 2016 Dec 31.
5. Sheu TT, Chiang BL. Lymphopenia, lymphopenia-induced proliferation, and autoimmunity. *Int J Mol Sci*. 2021;22:4152, <http://dx.doi.org/10.3390/ijms22084152>.
6. Al-Sarraj S, Troakes C, Hanley B, Osborn M, Richardson MP, Hotopf M, et al. Invited review: The spectrum of neuropathology in COVID-19. *Neuropathol Appl Neurobiol*. 2021;47:3–16, <http://dx.doi.org/10.1111/nan.12667>.

J. Valadez-Calderon<sup>a,b</sup>, A. Ordinola Navarro<sup>a,b</sup>,  
E. Rodriguez-Chavez<sup>c</sup>, O. Vera-Lastra<sup>a,b,\*</sup>

<sup>a</sup> Department of Internal Medicine, Hospital de Especialidades "Dr. Antonio Fraga Mouret", Centro Médico Nacional La Raza, Mexico City, Mexico

<sup>b</sup> Division of Postgraduate Studies, Universidad Nacional Autónoma de México City, Mexico, Mexico

<sup>c</sup> Department of Neurology and Neuroimmunology Clinic, Hospital de Especialidades "Dr. Antonio Fraga Mouret", Centro Médico Nacional La Raza, Mexico City, Mexico

\* Corresponding author.

E-mail address: [olgavera62@yahoo.com.mx](mailto:olgavera62@yahoo.com.mx)  
(O. Vera-Lastra).