

Management of full-thickness skin grafts

Mitchell Davis, MD^a, Daniel Baird, MD^b, Dane Hill, MD^b, Heather Layher, DO^b, and Russell Akin, MD^b

^aDepartment of Internal Medicine, HCA Las Palmas Del Sol Healthcare, El Paso, Texas; ^bDepartment of Dermatology, Texas Tech University Health Sciences Center, Lubbock, Texas

ABSTRACT

Full-thickness skin grafts are a commonly used reconstructive method following Mohs micrographic surgery. The literature varies on the most appropriate methods of suturing and securing grafts as well as best practices to dress the graft postoperatively. Our objective was to review various approaches to management of full-thickness skin grafts, including suturing the graft, securing the graft, and topical emollient use on the graft postoperatively. It was found that absorbable sutures, plain gut, provide preferable outcomes with full-thickness skin grafts. The tie-over bolster is the most-used method for securing skin grafts after placement, although several other methods have demonstrated efficacy, including the polyurethane foam, sandwich, and quilting suture methods. While various topical emollients are used in the immediate postoperative period, plain white petrolatum is the least likely to form allergic contact dermatitis.

KEYWORDS Full-thickness skin graft; Mohs micrographic surgery; suture; topical emollient

Skin grafts, particularly full-thickness skin grafts (FTSG), are commonly used in cutaneous reconstruction following Mohs micrographic surgery. These grafts rely on imbibition, inosculation, and neovascularization within the recipient bed to survive.^{1–5} In an effort to reduce the frequency of graft complications (e.g., infection, necrosis, contracture) and to optimize esthetic outcomes, several methods of graft management have been developed.^{6–13} Unfortunately, there is a lack of consensus and consistency in the management of the FTSG. This literature review assessed various approaches in the management of FTSG, including suturing, securement, and the use of topical emollients.

LITERATURE SEARCH METHODS

A PubMed search using the keywords *full-thickness skin grafting*, *Mohs surgery*, *emollient*, *tie-over bolster*, and *suture* was performed for published literature in English. Additional keywords included *dressing*, *management*, and *white petrolatum*. Results from this search pertaining to sutures, graft dressings, and topical emollients were included in this literature review. A total of 23 articles were found addressing these topics in the context of FTSG or Mohs micrographic surgery.

SUTURING THE GRAFT

Although a consensus has not been reached among Mohs surgeons on the type of suture most suitable for securing the FTSG, the literature suggests that absorbable sutures, particularly plain gut, are preferred, as the removal step becomes unnecessary and comparable outcomes are achieved.^{14–17} Fast-absorbing plain gut sutures provide a stable method of securing the graft without bunching and with minimal skin reaction.^{14,18} Additionally, topical skin adhesives, such as N-butyl-2 cyanoacrylate, have shown comparable outcomes to conventional suturing while requiring less time in application.¹⁹

SECURING THE GRAFT

Several methods of securing FTSG have been discussed in the literature. Most methods involve the use of a suture (*Figure 1a*) or staples to fasten various materials on top of the graft, thus protecting and securing the graft. Examples of materials used include gauze, sponges, buttons, and even sections of tongue depressors (*Figure 1b, 1c*).

Tie-over bolster dressing

The classic and arguably most popular method of securing the FTSG involves the tie-over bolster dressing.^{16,20} This dressing method uses various dressings or “stents” that are

Corresponding author: Mitchell Davis, MD, 1508 N. Alta Mesa Dr., Unit 107, Mesa, AZ 85205 (e-mail: mitchsparringdavis@gmail.com)

The authors report no conflicts of interest.

Received May 29, 2021; Revised June 25, 2021; Accepted July 6, 2021.

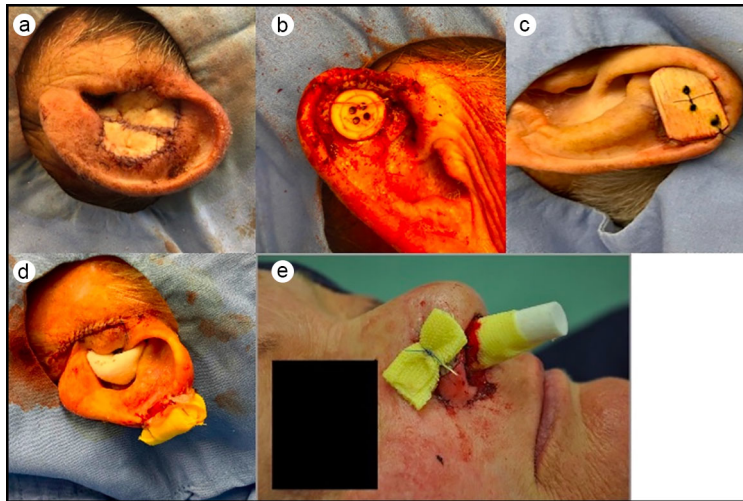

Figure 1. Methods to secure full-thickness skin grafts: (a) running plain gut suture, (b) button bolster, (c) tongue depressor bolster, (d) Xeroform tie-over bolster, (e) sandwich suture.

sutured over the graft to ensure that the graft remains in contact with the underlying recipient bed and to support inosculation (*Figure 1d*).⁶ The pressure applied by the bolster prevents mobilization and shearing forces and decreases the risk of infection, hematoma, and desiccation.^{21,22} Since it is one of the most widely used methods of securing the FTSG, the tie-over bolster has often been tested against alternative methods.^{20,22–26} These techniques have been developed in an effort to avoid the potential disadvantages of the tie-over bolster (e.g., bulkiness, impairment of normal blood flow, and impairment of wound inspection).^{22,25,27}

Running bolster suture

An alternative method of securing the bolster dressing is the running bolster suture. This technique uses one continuous length of suture and one knot to secure the bolster material.¹ With that approach, the likelihood of uneven suture loading is decreased and the risk of suture breakage or potential skin pull-through is minimized.¹ The primary disadvantage of this method comes from using one suture and knot. If either becomes disrupted, the entire bolster can fail.¹

Stapled telfa bolster

Hoffman et al documented the use of stapled Telfa bolsters to secure skin grafts.²⁸ After securing the periphery of the graft in the conventional manner, antibiotic ointment and one layer of nonadherent petrolatum gauze are placed over the graft. Next, three to four layers of Telfa are placed over the defect and stapled circumferentially around the graft.²⁹ This creates an airtight seal and avoids bulky bolster dressings.²⁸

Sponge bolster

Egan et al advocated for use of a sponge bolster over the commonly used tie-over bolster.³⁰ In this method, the sponge from a standard disposable scrub brush is removed and cut to the shape of the graft with a 3 mm to 4 mm graft overlap.³⁰ Next, the sponge is secured over a nonadherent dressing by an adhesive dressing such as Mefix.³⁰

Polyurethane foam technique

The polyurethane foam technique uses layers of gas-sterilized foam secured with 4-0 or 5-0 sutures around the periphery of the foam.³¹ The amount of pressure on the graft is determined by the number of sheets of foam layered on top of the graft. In 26 patients who underwent FTSG with this technique, the graft survival rate was 88.9%; Nakamura et al stated that this technique is a simple and effective method that increases graft survival compared to traditional tie-over bolsters.³²

Sandwich suture

For FTSG placed in locations such as the nasal ala or ear, the “sandwich suture” (*Figure 1e*) proposed by Hussain and colleagues may be best suited.³³ In this method, the FTSG is secured to the recipient site by an overlying bolster on one side and a paraffin-impregnated gauze plug on the other side of the tissue. This creates a “sandwich” of the graft and recipient bed between the bolster and gauze plug.¹⁶ In a retrospective analysis of 181 patients, it was found that those who received FTSG with the sandwich suture technique had good functional and cosmetic outcomes with few postoperative complications.³⁴

The racket graft

In 2013, Vargas-Diez et al shared their inventive technique, the “racket graft.” This method utilizes a smaller version of FTSG and decreases tension from securing sutures.³⁵ After a cutaneous lesion is removed, hooks or temporary sutures are used to pull on the boundaries of the defect and measure the maximal advancement of tissue.³⁵ Next, a comparatively smaller graft is harvested from a usual donor site. Finally, two to four sutures are placed across and through the graft in a design resembling a tennis racket, thus securing the graft to the boundaries of the defect.³⁵ Placing the racket sutures in this fashion prevents tension from being transmitted to the graft itself.³⁵

Unisuture technique

Mention should be made of the “unisuture” technique for securing a bolster. Orengo et al described a method of securing a bolster over a skin graft with half-inch Steri-Strips rather than sutures as in the tie-over technique. The proposed benefits of this method include protecting the graft without tenting wound edges, leaving less tension on the wound, and avoiding suture marks.^{14,32}

Basting sutures

“Quilting” is an alternative method for securing grafts.^{36–38} In this method, the graft is first secured to the recipient bed with continuous absorbable sutures. Next, two or three quilting/basting absorbable sutures are placed along the midline of the graft.¹⁶ In 2018, Kromka et al reviewed the literature comparing the use of tie-over bolster dressings and quilting using basting sutures and concluded that graft take, cosmetic outcomes, and postoperative complications were comparable between the two methods.¹⁶

Dressing removal and wound care

Typically, if material is used to bolster the graft, the material is removed 5 to 7 days postoperatively.^{14,23,32} The literature suggests that blood and lymphatic circulation have been fully restored to the graft within 7 days.^{1,5,39} After removal of the bolster, the dermatologist may instruct the patient that no further wound care is needed.³² However, as grafts are temperamental for several days after bolster removal, our patients are advised to clean the wound gently. We also instruct our patients to apply white petroleum jelly to keep the wound moist. Lastly, our patients are advised to keep the wound covered for an additional week and to avoid sun exposure for several months.

TOPICAL EMOLLIENTS

The results of a survey completed by 294 Mohs surgeons in 2013 suggested that the topical emollient most commonly used after securing a FTSG was petroleum jelly (53.11%), followed by Aquaphor (19.4%) and Bacitracin (8.2%).⁴⁰ In that same survey, the surgeons were asked about recommendations they gave to patients for home management of the graft. Surgeons recommended the use of petroleum jelly (69.4%), Aquaphor (38.4%), bacitracin (10.0%), mupirocin (9.2%), polymyxin (8.8%), neomycin (2.0%), and gentamicin (1.0%).⁴⁰ These findings differ from the study in 2010, in which Park et al reported that the most commonly used postoperative ointment was Aquaphor Healing Ointment (60%), followed by petrolatum (34%).⁴¹ Further, many surgeons recommended against use of neomycin (92.8%), polymyxin (44.3%), and bacitracin (44.3%).⁴⁰

The relatively low use of topical antibiotics after surgery is likely due to the allergenic potential in these products,^{42,43} with triple antibiotic ointment and bacitracin commonly listed among the most common allergic contact allergens. Similarly,

the higher prevalence of white petroleum use over Aquaphor may stem from the potential allergic contact dermatitis to Aquaphor, likely due to lanolin.⁴⁴ In a study evaluating wound reactivity postoperatively, it was found that use of Aquaphor Healing Ointment had a higher incidence of wound redness (52%) than plain white petrolatum (12%).⁴⁵

DISCUSSION

While the FTSG is commonly used to repair defects in Mohs micrographic surgery, optimal management of the graft has not been elucidated due to the lack of high-quality evidence in the literature. Few comparative studies or randomized controlled trials have been conducted to determine the best sutures, dressings, and emollients to use to secure the graft and produce the best esthetic outcome. The literature suggests that absorbable sutures, plain gut, may be preferable as they produce clinical outcomes similar to nonabsorbable sutures without the potential disruption of the neovascular network and need for painful suture removal. When it comes to securing the graft, the tie-over bolster is the most widely used method. However, many alternative methods have been published in the literature. In particular, the polyurethane foam and the “quilting” method using basting sutures have been studied in direct comparison to the tie-over bolster and have shown comparable results. In addition, the “sandwich” suture method and use of the tissue adhesive N-butyl-2 cyanoacrylate have been studied and found to produce favorable results with minimal complications. Lastly, various topical emollients have been used on FTSG, with plain white petroleum being the most used and the least reactive.

The main limitations of this study include the sparsity of comparative studies or clinical trials. We suggest that additional comparison studies be conducted, e.g., comparing the use of ointment under dressings with not using ointment. These, in addition to comparison studies investigating sutures and dressings, would undoubtedly be beneficial in determining the ideal management of FTSG.

1. Adams C, Ramsey L, Marks J. The running bolster suture for full-thickness skin grafts. *Dermatol Surg.* 2004;30(1):92–94. doi:10.1111/j.1524-4725.2004.30015.x.
2. Clemmesen T, Ronhovde DA. Restoration of the blood-supply to human skin autografts. *Scand J Plast Reconstr Surg.* 1968;2(1):44–46. doi:10.3109/02844316809026204.
3. Converse JM, Uhlschmid GK, Ballantyne DL. “Plasmatic circulation” in skin grafts. The phase of serum imbibition. *Plast Reconstr Surg.* 1969;43(5):495–499.
4. Converse JM, Smahel J, Ballantyne DL, Harper AD. Inosculation of vessels of skin graft and host bed: a fortuitous encounter. *Br J Plast Surg.* 1975;28(4):274–282. doi:10.1016/0007-1226(75)90031-4.
5. Johnson TM, Ratner D, Nelson BR. Soft tissue reconstruction with skin grafting. *J Am Acad Dermatol.* 1992;27(2 Pt 1):151–165. doi:10.1016/0190-9622(92)70164-B.
6. Olson M, Hamilton GS. III. Scalp and forehead defects in the post-Mohs surgery patient. *Facial Plast Surg Clin North Am.* 2017;25(3):365–375. doi:10.1016/j.fsc.2017.03.008.

7. Quilichini J, Benjoar M-D, Hivelin M, et al. Split-thickness skin graft harvested from the scalp for the coverage of extensive temple or forehead defects in elderly patients. *Arch Facial Plast Surg*. 2012;14(2):137–139. doi:10.1001/archfaci.2011.1345.
8. Leibovitch I, Huilgol SC, Hsuan JD, Selva D. Incidence of host site complications in periocular full thickness skin grafts. *Br J Ophthalmol*. 2005;89(2):219–222. doi:10.1136/bjo.2004.052639.
9. Harrison CA, MacNeil S. The mechanism of skin graft contraction: an update on current research and potential future therapies. *Burns*. 2008;34(2):153–163. doi:10.1016/j.burns.2007.08.011.
10. Nasser E. Prospective study of wound infections in Mohs micrographic surgery using a single set of instruments. *Dermatol Surg*. 2015;41(9):1008–1012. doi:10.1097/DSS.0000000000000458.
11. Mailler-Savage EA, Neal KW, Godsey T, Adams BB, Gloster HM. Is levofloxacin necessary to prevent postoperative infections of auricular second-intention wounds? *Dermatol Surg*. 2008;34(1):26–30; discussion 30–31. doi:10.1111/j.1524-4725.2007.34004.x.
12. Maragh SLH, Brown MD. Prospective evaluation of surgical site infection rate among patients with Mohs micrographic surgery without the use of prophylactic antibiotics. *J Am Acad Dermatol*. 2008;59(2):275–278. doi:10.1016/j.jaad.2008.03.042.
13. Liu A, Lawrence N. Incidence of infection after Mohs micrographic and dermatologic surgery before and after implementation of new sterilization guidelines. *J Am Acad Dermatol*. 2014;70(6):1088–1091. doi:10.1016/j.jaad.2014.02.014.
14. Orengo I, Lee M-WC. Surgical pearl: The “unsuture” technique for skin grafts. *J Am Acad Dermatol*. 1998;38(5 Pt 1):758–759. doi:10.1016/S0190-9622(98)70595-X.
15. Brackeen AR, Wells MJ, Freed JM. Irradiated polyglactin 910 (vicryl rapide) for placement of full-thickness skin grafts. *Dermatol Surg*. 2005;31(12):1707–1709. doi:10.2310/6350.2005.31313.
16. Kromka W, Cameron M, Fathi R. Tie-over bolster dressings vs basting sutures for the closure of full-thickness skin grafts: a review of the literature. *J Cutan Med Surg*. 2018;22(6):602–606. doi:10.1177/1203475418782152.
17. Thomas JR, Mechlin DC, Templer J. Skin grafts: the “unsuture” technique. *Arch Otolaryngol*. 1982;108(7):437–438. doi:10.1001/arch-otol.1982.00790550041010.
18. Weathers WM, Bhadkamkar M, Wolfswinkel EM, Thornton JF. Full-thickness skin grafting in nasal reconstruction. *Semin Plast Surg*. 2013;27(2):90–95. doi:10.1055/s-0033-1351227.
19. Craven NM, Telfer NR. An open study of tissue adhesive in full-thickness skin grafting. *J Am Acad Dermatol*. 1999;40(4):607–611. doi:10.1016/S0190-9622(99)70445-7.
20. Pulvermacker B, Chaouat M, Seroussi D, Mimoun M. Tie-over dressings in full-thickness skin grafts. *Dermatol Surg*. 2008;34(1):40–44. doi:10.1111/j.1524-4725.2007.34006.x.
21. Stone P, Prigozen J, Hofeldt M, Hass S, DeLuca J, Fla S. Bolster versus negative pressure wound therapy for securing split-thickness skin grafts in trauma patients. *Wounds Compend Clin Res Pract*. 2004;16(7):219–223.
22. Langtry AA, Kirkham C, Martin C, Fordyce C. Tie-over bolster dressings may not be necessary to secure small full thickness skin grafts. *Dermatol Surg*. 1998;24(12):1350–1353. doi:10.1111/j.1524-4725.1998.tb00013.x.
23. Davenport M, Daly J, Harvey I, Griffiths RW. The bolus tie-over “pressure” dressing in the management of full thickness skin grafts. Is it necessary? *Br J Plast Surg*. 1988;41(1):28–32. doi:10.1016/0007-1226(88)90140-3.
24. Yuki A, Takenouchi T, Takatsuka S, Fujikawa H, Abe R. Investigating the use of tie-over dressing after skin grafting. *J Dermatol*. 2017;44(11):1317–1319. doi:10.1111/1346-8138.13916.
25. Shimizu I, MacFarlane DF. Full-thickness skin grafts may not need tie-over bolster dressings. *Dermatol Surg*. 2013;39(5):726–728. doi:10.1111/dsu.12119.
26. Moisidis E, Heath T, Boorer C, Ho K, Deva AK. A prospective, blinded, randomized, controlled clinical trial of topical negative pressure use in skin grafting. *Plast Reconstr Surg*. 2004;114(4):917–922. doi:10.1097/01.PRS.0000133168.57199.E1.
27. Marsidi N, Boteva K, Vermeulen SAM, van Kester MS, Genders RE. To tie or not to tie-over full-thickness skin grafts in dermatologic surgery: a systematic review of the literature. *Dermatol Surg*. 2021;47(1):18–22. doi:10.1097/DSS.0000000000002549.
28. Hoffman HT, Rouere ML. A simple bolster technique for skin grafting. *Laryngoscope*. 1989;99(5):558–559. doi:10.1288/00005537-198905000-00018.
29. Akhavan MA, McKinnell T, Kang NV. Quilting of full thickness grafts in the hand. *J Plast Reconstr Aesthet Surg*. 2010;63(9):1534–1537. doi:10.1016/j.bjps.2009.09.008.
30. Egan CA, Gerwels JW. Surgical pearl: use of a sponge bolster instead of a tie-over bolster as a less invasive method of securing full-thickness skin grafts. *J Am Acad Dermatol*. 1998;39(6):1000–1001. doi:10.1016/S0190-9622(98)70276-2.
31. De Gado F, Chiummariello S, Monarca C, et al. Skin grafting: comparative evaluation of two dressing techniques in selected body areas. *Vivo Athens Greece*. 2008;22(4):503–508.
32. Nakamura M, Ito E, Kato H, Watanabe S, Morita A. A multilayered polyurethane foam technique for skin graft immobilization. *Dermatol Surg*. 2012;38(2):224–229. doi:10.1111/j.1524-4725.2011.02179.x.
33. Hussain W, Hafiji J, Salmon P. Optimizing adherence of full-thickness skin grafts to the wound bed of the nasal ala with the ‘sandwich suture.’ *Br J Dermatol*. 2012;167(2):447–448. doi:10.1111/j.1365-2133.2012.10879.x.
34. Tan E, Mortimer N, Salmon P. Full-thickness skin grafts for surgical defects of the nasal ala—a comprehensive review, approach and outcomes of 186 cases over 9 years. *Br J Dermatol*. 2014;170(5):1106–1113. doi:10.1111/bjd.12792.
35. Vargas-Diez E. The racket graft. *Dermatol Surg*. 2013;39(11):1714–1717. doi:10.1111/dsu.12323.
36. Patterson I, Wong TE. Quilting and chloromycetin ointment: an easier way to manage full-thickness skin grafts. *Plast Reconstr Surg*. 2006;118(7):1551–1556. doi:10.1097/01.prs.0000240809.75586.be.
37. Nassab RS, Sinha M, Rayatt S, Vijh V. Quilting of full thickness skin grafts: An alternative technique. *J Plast Reconstr Aesthet Surg*. 2006;59(11):1256. doi:10.1016/j.bjps.2005.12.023.
38. Adnot J, Salasche SJ. Visualized basting sutures in the application of full-thickness skin grafts. *J Dermatol Surg Oncol*. 1987;13(11):1236–1241. doi:10.1111/j.1524-4725.1987.tb02435.x.
39. Šmahel J. The healing of skin grafts. *Clin Plast Surg*. 1977;4(3):409–424. doi:10.1016/S0094-1298(20)30547-2.
40. Nijhawan RI, Smith LA, Mariwalla K. Mohs surgeons’ use of topical emollients in postoperative wound care. *Dermatol Surg*. 2013;39(8):1260–1263. doi:10.1111/dsu.12245.
41. Park SS, Khalid AN, Graber NJ, Fedok FG. Current trends in facial resurfacing: a survey of American Academy of Facial Plastic and Reconstructive Surgery members. *Arch Facial Plast Surg*. 2010;12(1):65–67. doi:10.1001/archfacial.2009.97.
42. Warshaw EM, Belsito DV, Taylor JS, et al. North American Contact Dermatitis Group patch test results: 2009 to 2010. *Dermatol Contact Atopic Occup Drug*. 2013;24(2):50–59. doi:10.1097/DER.0b013e3182819c51.
43. Warshaw EM, Maibach HI, Taylor JS, et al. North American Contact Dermatitis Group patch test results: 2011–2012. *Dermatitis*. 2015;26(1):49–59. doi:10.1097/DER.0000000000000097.
44. Fransen M, Overgaard LEK, Johansen JD, Thyssen JP. Contact allergy to lanolin: Temporal changes in prevalence and association with atopic dermatitis. *Contact Derm*. 2018;78(1):70–75. doi:10.1111/cod.12872.
45. Morales-Burgos A, Loosemore MP, Goldberg LH. Postoperative wound care after dermatologic procedures: A comparison of 2 commonly used petrolatum-based ointments. *J Drugs Dermatol*. 2013;12(2):163–164.