Since January 2020 Elsevier has created a COVID-19 resource centre with free information in English and Mandarin on the novel coronavirus COVID-19. The COVID-19 resource centre is hosted on Elsevier Connect, the company's public news and information website.

Elsevier hereby grants permission to make all its COVID-19-related research that is available on the COVID-19 resource centre - including this research content - immediately available in PubMed Central and other publicly funded repositories, such as the WHO COVID database with rights for unrestricted research re-use and analyses in any form or by any means with acknowledgement of the original source. These permissions are granted for free by Elsevier for as long as the COVID-19 resource centre remains active.



COVID-19 associated myocarditis: A systematic review

William Haussner, Antonio P. DeRosa, Danielle Haussner, Jacqueline Tran, Jane Torres-Lavoro, Jonathan Kamler, Kaushal Shah

PII: S0735-6757(21)00835-4

DOI: <https://doi.org/10.1016/j.ajem.2021.10.001>

Reference: YAJEM 160452

To appear in: *American Journal of Emergency Medicine*

Received date: 5 August 2021

Revised date: 28 September 2021

Accepted date: 2 October 2021

Please cite this article as: W. Haussner, A.P. DeRosa, D. Haussner, et al., COVID-19 associated myocarditis: A systematic review, *American Journal of Emergency Medicine* (2021), <https://doi.org/10.1016/j.ajem.2021.10.001>

This is a PDF file of an article that has undergone enhancements after acceptance, such as the addition of a cover page and metadata, and formatting for readability, but it is not yet the definitive version of record. This version will undergo additional copyediting, typesetting and review before it is published in its final form, but we are providing this version to give early visibility of the article. Please note that, during the production process, errors may be discovered which could affect the content, and all legal disclaimers that apply to the journal pertain.

COVID-19 associated myocarditis: a systematic review

William Haussner, MD¹ william.haussner@gmail.com, Antonio P. DeRosa, MS, AHIP² apd2004@med.cornell.edu, Danielle Haussner, MD¹ dbm9003@nyp.org, Jacqueline Tran³ Jtl4001@med.cornell.edu, Jane Torres-Lavoro, MPH^{4,*} Jat2033@med.cornell.edu, Jonathan Kamler, MD¹ Jjk7003@nyp.org, Kaushal Shah, MD, FACEP¹ Kas3002@med.cornell.edu

¹New York Presbyterian-Weill Cornell Medicine, 525 East 68th Street, New York, NY, 10065, USA

²Samuel J. Wood Library & C.V. Starr Biomedical Information Center, 1305 York Ave., New York, NY, 10065, USA

³Weill Cornell Medicine, Weill Cornell Medical College, 1300 York Ave. New York, NY, 10065, USA

⁴Weill Cornell Medicine, Emergency Medicine, 525 East 68th Street, Box 179, New York, NY, USA 10065

Abstract**Background**

Most COVID-19 infections result in a viral syndrome characterized by fever, cough, shortness of breath, and myalgias. A small but significant proportion of patients develop severe COVID-19 resulting in respiratory failure. Many of these patients also develop multi-organ dysfunction as a byproduct of their critical illness. Although heart failure can be a part of this, there also appears to be a subset of patients who have primary cardiac collapse from COVID-19.

Objective

Conduct a systematic review of COVID-19-associated myocarditis, including clinical presentation, risk factors, and prognosis

Discussion

Our review demonstrates two distinct etiologies of primary acute heart failure in surprisingly equal incidence in patients with COVID-19: viral myocarditis and Takotsubo cardiomyopathy. COVID myocarditis, Takotsubo cardiomyopathy, and severe COVID-19 can be clinically indistinguishable. All can present with dyspnea and evidence of cardiac injury, although in myocarditis and Takotsubo this is due to primary cardiac dysfunction as compared to respiratory failure in severe COVID-19.

Conclusion

COVID-19-associated myocarditis differs from COVID-19 respiratory failure by an early shock state. However, not all heart failure from COVID-19 is from direct viral infection; some patients develop takotsubo cardiomyopathy. Regardless of etiology, steroids may be a beneficial treatment, similar to other critically ill COVID-19 patients. Evidence of cardiac injury in the form of ECG changes or elevated troponin in patients with COVID-19 should prompt providers to consider concurrent myocarditis.

Keywords

COVID-19, Myocarditis, Systematic Review, Takotsubo cardiomyopathy, heart failure, primary cardiac collapse

This research did not receive any specific grant from funding agencies in the public, commercial, or not-for-profit sectors.

Introduction

The spread of COVID-19 began in late 2019, and by March of 2020 it was officially declared a pandemic by the World Health Organization (WHO). COVID-19 is the viral syndrome caused by SARS-CoV-2, a novel zoonotic RNA coronavirus.¹ The most common symptoms of COVID-19 are those of most viral syndromes and include fever, cough, shortness of breath, fatigue, and myalgia. Severe cases of COVID-19 manifest as multifocal pneumonia and acute respiratory distress syndrome (ARDS), with cardiovascular complications developing in many.^{1,2}

The cardiovascular complications of COVID-19 include myocardial injury, thrombotic events, and heart failure.² These are believed to be secondary to severe pulmonary disease, the result of inflammatory cytokines, or due to thrombotic occlusion of the cardiopulmonary vasculature, including pulmonary embolism and myocardial infarction.² Emerging in the literature, however, is a subset of patients with COVID-19 who appear to have primary cardiac dysfunction consistent with myocarditis.

In order to better understand COVID-19-associated myocarditis, including clinical presentation, risk factors, and prognosis, we performed a systematic review of the medical literature. Here we discuss the details of the reported cases of COVID-19-associated myocarditis.

Methods

Search Strategy

This systematic review was conducted according to the PRISMA (Preferred Reporting Items for Systematic Reviews and Meta-Analyses) guidelines.³ Search terms were designed by a medical librarian after discussion of study aims with the authors. The search was run on the following databases: MEDLINE (via PubMed), Embase, The Cochrane Library, and Web of Science. The initial search was run on June 3, 2020 and repeated on November 13, 2020 to ensure that no relevant studies were missed in the intervening time frame. Controlled vocabularies and text words were used in the development of the search strategies in PubMed, Embase, and Cochrane. Web of Science does not employ a controlled vocabulary, so it was searched using only keywords. Search results were combined in a bibliographic management tool (EndNote), and duplicates were eliminated both electronically and through manual review. Search results were then imported into the systematic review support tool, Covidence, for further reference management and screening.

Search Terms

The search terminology included two major components; both concepts were linked together with the AND operator: 1) COVID-19, including SARS-CoV-2, novel coronavirus, and variations of the disease name; 2) myocarditis, including cardiomyopathy, inflammation of the heart, and variations of cardiac inflammation terms. For a complete list of MeSH and keyword terms used, please refer to the MEDLINE search strategy accompanying this paper. To investigate the grey literature perspective of this systematic review topic, publication types from Embase and Web

of Science such as conference proceedings, research and other reports, and theses/dissertations were screened.

Inclusion and Exclusion Criteria

We included case reports, retrospective studies, and prospective studies involving living patients diagnosed with COVID-19-associated myocarditis. Non-English articles that could not be found in translation, post-mortem diagnoses of myocarditis, and animal studies were excluded.

Selection Protocol

Covidence Systematic Review software (Veritas Health Innovation, Melbourne, Australia) was used to organize the search strategy and reporting of data. 2 reviewers (WH, JK) screened 330 non-duplicate article abstracts with 146 articles assessed via full-text review for eligibility. A 3rd reviewer (KS) served as a tie-breaker in the event of discrepancy. A PRISMA flow diagram detailing the selection of relevant studies is shown in Figure 1.

Assessment of Case Series

The Joanna Briggs Institute Quality Assessment Tool for Case Studies was used to evaluate the quality of evidence.

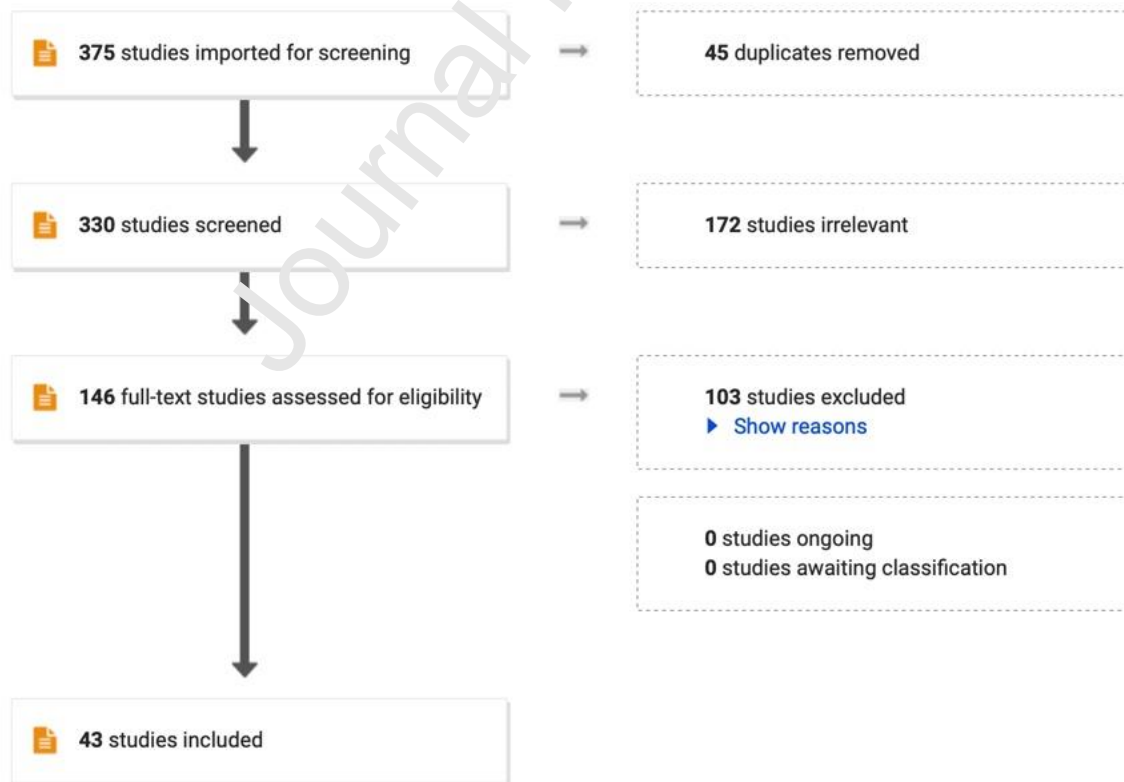

Figure 1. Preferred Reporting Items for Systematic Reviews and Meta- Analyses (PRISMA) diagram demonstrating excluded and relevant studies.

Results

There was 90% agreement among the reviewers for the selected studies in the systematic review. The remaining 10% required a third reviewer to resolve the discrepancy. A total of 43 articles were included in the final analysis, and 51 patients were identified with COVID-19-associated myocarditis based on clinical diagnosis, some with confirmatory testing. Cases were reported from 19 countries with the vast majority from the United States.

Details of the included articles are described in Table A-1. An assessment of the quality of the individual articles is detailed in Table A-2.

Among the 51 cases of COVID-19-associated myocarditis in the literature as of November 13, 2020, the average age was 56.3 years (median 58.5). The most common reported clinical signs and symptoms were tachycardia (76.4%), dyspnea (74.5%), shock (52.9%), and fever (37.3%). The patients' comorbidities included hypertension (41.1%), diabetes (17.6%), obesity (9.8%), and asthma/COPD (4%), with no comorbidities reported in 12%. All patients had signs of cardiac damage determined by ECG changes or elevation of troponin. Confirmatory diagnoses were performed by echocardiography alone (47.1%), MRI (23.5%), cardiac catheterization (15.7%), and myocardial biopsy (9.8%). The average length of stay was 14.9 days (median 14). Nearly half of the patients (43.1%) were ultimately diagnosed with Takotsubo cardiomyopathy.

Among the 22 patients with Takotsubo cardiomyopathy, the average age was 58.9 years. The average age was 53.8 years in the remaining 29 patients. No comorbidities were reported in only 29.2% of the patients with Takotsubo cardiomyopathy. Whereas 66.7% of patients without Takotsubo cardiomyopathy had no medical problems. One patient with Takotsubo cardiomyopathy, though clinically was diagnosed with COVID-19, was COVID negative on PCR swab and myocardial biopsy.

Selected treatments for COVID-19-associated myocarditis were variable, but the most common approach was supportive treatment alone (43.1%). Supportive therapy included intravenous/oral hydration, beta-blockers, or diuretics. Additional interventions were vasopressor or inotropic support (31.3%), steroids (19.6%), and antivirals (7.8%). The overall mortality rate was 13.7, with a mortality rate of 27.3 in the Takotsubo group and 3.4 in the remaining patients without Takotsubo cardiomyopathy. Of the seven patients who died, three (42.9%) were treated with vasopressors only, two (28.6%) were treated with antivirals, one (14.3%) received steroids and vasopressors, and one (14.3%) received supportive care only. In the patients with Takotsubo cardiomyopathy, 64% presented with shock, compared to 41% of the remaining patients presenting with shock.

Table A-1. Summary of Patient Characteristics from included articles

Discussion

The symptomatology of viral myocarditis and severe COVID-19 are almost indistinguishable. Both present with dyspnea and fever though the underlying pathophysiology is quite different. Myocarditis produces acute cardiac dysfunction, sometimes with reduced ejection fraction and infrequently, cardiogenic shock. The dyspnea associated with severe COVID-19, however, is usually secondary to a multifocal pneumonia and ARDS. Here we discuss from the current literature, a subset of patients diagnosed with COVID-19-associated myocarditis.

The incidence of critical illness in patients with COVID-19 has been estimated at 5% overall and 22% in those requiring hospitalization.⁴ All reported patients with COVID-19-associated myocarditis required hospitalization, and 54% were critically ill, making it a morbid disease entity. The mortality of all patients with COVID-19 has been estimated to be between 0.8% to 3.0%, with a significant rise in mortality in those with severe COVID-19 to an estimated 17.4%.^{5,6} COVID-19-associated myocarditis appears to carry a similarly high mortality rate: among the reported cases in this review, the mortality rate was 14.0%.

Patients with COVID-19-associated myocarditis had similar risk factors to those with severe COVID-19. Critical illness and mortality in patients with COVID-19 have been associated with older age and comorbidities, including diabetes, cardiovascular disease and respiratory disease.⁶ About 50% of patients with severe COVID-19 had at least one of these risk factors.⁴ Similarly, 58% of patients with COVID-19-associated myocarditis had at least one of the following comorbidities: hypertension, diabetes, obesity, and asthma/COPD.

Patient-reported or measured fever is present in approximately 85% of all COVID-19 cases.⁷ While only 36% of patients in this cohort had fever at presentation, a large predominance reported fever prior to hospital admission. Therefore, fever is not a distinguishing factor. Dyspnea was present in 76.0% of patients in this case series, compared to only 16.4% in all patients with COVID-19 and 53.7% of patients with severe COVID-19 (those necessitating intensive care).⁶ COVID-19-associated myocarditis is more likely to cause respiratory distress compared to other forms of COVID-19. This falls in line with prior data on myocarditis, where mild dyspnea is frequently seen due to acute heart failure.^{8,9}

COVID-19-associated myocarditis may be differentiated from other forms of severe COVID-19 by an early shock state. The true incidence of shock in severe COVID-19 is unclear, with studies reporting vastly different rates, ranging from 35-94%.¹⁰ In patients with severe COVID-19, shock tends to develop secondary to respiratory failure and occurs days to weeks after the initial presentation to the hospital.¹⁰ This is in contrast to the 52% of patients with COVID-19 myocarditis who were in shock on presentation, hence, an early shock state.

The diagnosis of myocarditis was made most commonly by echocardiogram (48%). Findings suggestive of myocarditis were decreased ejection fraction or dilated cardiomyopathy.¹¹ In some cases, MRI was used adjunctively (24%) to determine a presence of enhancement within the myocardium. This finding indicates cardiac hyperemia and increased capillary permeability, which suggest an acute inflammatory pathology.¹² In 8 cases (16%), clinicians felt inclined to utilize cardiac catheterization to exclude occlusive myocardial infarct as a cause of symptoms.

Only rarely was a myocardial biopsy performed (10%) to determine that SARS-CoV-2 had directly infected the myocardium.^{11,12}

Curiously, this review has uncovered two distinct etiologies of acute heart failure in patients with COVID-19: viral myocarditis and Takotsubo cardiomyopathy. Takotsubo cardiomyopathy was diagnosed in 48.0% of patients in this series. Takotsubo cardiomyopathy (also called stress cardiomyopathy) is characterized by a reversible cardiomyopathy with pathognomonic ballooning of the apical left ventricle.¹³ Sympathetic response is cited as the primary driver of its pathophysiology.¹³ In our patients, Takotsubo cardiomyopathy was diagnosed by echocardiography showing apical left ventricular ballooning and MRI demonstrating lack of enhancement of the myocardium (thus excluding viral myocarditis). It is notable that the mortality of patients with Takotsubo was higher than those with viral myocarditis (27.3 vs 3.4%); however the significance of this is unclear in this small sample.

Notable within this data set is a low utilization of specific treatment for COVID-19 (44% received supportive treatment only). Only seven patients (14%) received steroids, an established therapy for patients with COVID-19 requiring supplemental oxygen.¹⁴ Of the seven patients who received steroids, six survived (85.7%), demonstrating a potential utility of corticosteroids in the treatment of COVID-19-associated myocarditis. The success of supportive treatment (survival) may be attributed to a reduction in sympathetic drive, especially in patients with Takotsubo cardiomyopathy. However, more research is needed in this realm to make conclusive statements.

Limitations

COVID-19-associated myocarditis is a relatively new diagnostic entity for clinicians. Our knowledge is limited by the number of cases reported in the literature to date, and thus the conclusions we can extrapolate from this review are also limited. Hopefully there will be observational studies and randomized trials reported in the future.

Conclusion

COVID-19-associated myocarditis is a distinct clinical entity that differs from COVID-19 respiratory failure by an early shock state. The risk factors and presenting signs and symptoms are similar to those of patients with severe COVID-19, with dyspnea being more prevalent in those with COVID-19-associated myocarditis. Steroids seem to be beneficial in this subset as well, similar to critically ill COVID-19 patients. Evidence of cardiac injury in the form of ECG changes or elevated troponin in patients with COVID-19 should urge providers to consider concurrent myocarditis. Echocardiography is usually sufficient for diagnosis, but more advanced methods can be used if available. Finally, Takotsubo cardiomyopathy produces a clinical picture similar to viral myocarditis and should be simultaneously considered in COVID-19 patients with acute cardiac dysfunction.

Declaration of Competing Interests

The authors declare that they have no known competing financial interests or personal relationships that could have appeared to influence the work reported in this paper.

Appendix

Paper	Age	Comorbidities	Fever	Tachycardia	Dyspnea	Shock	Treatment	Diagnostic Modality	Mortality	Length	Location	Takotsubo
Aupaum a 2020	66	DM, HTN, HFD	Yes	Yes	Yes	Yes	Vasopressors	US/MRI	No	19	USA	No
Bhattach	32	Pregnant	No	No	Yes	No	Supportiv	US	No	7	India	Yes
Boback	80	HTN,	Yes	Yes	Yes	Yes	Vasopres	US	No	15	USA	Yes
Bonnet	27	None	No	Yes	Yes	No	Supportiv	US	No	9	USA	No
Cizgici	78	HTN	No	Yes	Yes	No	Supportiv	Catherization/	No	-	Turkey	No
Dalen	55	None	No	Yes	Yes	No	Supportiv	US/MRI	No	17	Norwa	No
De Vita	25	Pregnant	No	yes	Yes	No	Vasopres	US/MRI	No	4	Italy	Yes
Doyen	69	HTN	No	Yes	Yes	No	Supportiv	US / MRI	No	21	France	No
Faquihi	40	none	No	Yes	No	Yes	Steroids	US	No	17	Saudi	Yes
Hedge	71	DM,	No	Yes	No	Yes	Vasopres	US	Yes	2	USA	Yes
	78	DM,	Yes	Yes	No	Yes	Vasopres	US	No	16	USA	Yes
	70	DM,	No	No	Yes	Yes	Vasopres	US	No	25	USA	Yes

	78	DM,	Ye	Yes	Yes	No	Supportiv	US	Yes	12	USA	Yes
	88	DM,	No	Yes	Yes	Yes	Vasopres	US	Yes	8	USA	Yes
	58	HLD	No	Yes	Yes	Yes	Vasopres	US	No	44	USA	Yes
	56	HTN,	Ye	Yes	Yes	Yes	Vasopres	US	Yes	17	USA	Yes
Hu 2020	37	None	No	Yes	Yes	Yes	Steroids	US	No	21	China	No
Hua	47	Myocardi	No	Yes	Yes	Yes	Vasopres	US	No		UK	No -
Huyut	59	HTN,	Ye	Yes	No	Yes	Steroids,	US	No	15	Turkey	No
Inciardi	53	None	Ye	Yes	No	Yes	Pressors,	US/MRI	No	21	Italy	No
Irabian-	59	HTN/TB	Ye	Yes	No	Yes	Steroids,	US	No	12	Spain	No
Fried	64	HTN,	No	Yes	Yes	Yes	Vasopres	US/Cath	No	10	USA	Yes
	38	DMII	No	Yes	Yes	Yes	Vasopres	US	No	19	USA	No
Juusela	45	Pregnant	No	Yes	No	No	Steroids	US	No	12	USA	No
	26	Pregnant	No	Yes	Yes	No	Supportiv	US	No	7	USA	No
Kim	21	None	Ye	No	Yes	No	Supportiv	US/MRI	No	-	Korea	No
Legrand	39	None	No	Yes	Yes	No	Supportiv	US/MRI	No	10	France	No
Luetkens	79	Asthma	Ye	Yes	Yes	Yes	Supportiv	US/MRI	No		Germa	No
Meyer	83	HTN	No	No	Yes	No	Supportiv	US	No	10	Switzer	Yes
Nanishv	44	None	Ye	Yes	No	Yes	Steroids,	US	No	41	UK	Yes
Newton-	44	None	No	Yes	Yes	Yes	Vasopres	US	No	14	USA	No
Nguyen	71	HTN,	No	No	Yes	No	Catheteri	US/Cath	No	4	Belgiu	Yes
Oyarzab	82	HTN,	Ye	Yes	No	No	Supportiv	US/Cath	No	10	Spain	Yes

Paul	35	Obesity	No	Yes	No	No	Supportiv	US/MRI	No	21	France	No
Pavon	64	Sarcoido	Ye	Yes	Yes	Yes	Vasopres	US/MRI	No	12	Canad	No
Purohit	82	HTN,	No	Yes	Yes	No	Supportiv	US	No	7	USA	No -
Rivers	71	None	No	No	No	No	Supportiv	US/Cath	No	-	Austral	Yes
Sala	42	None	Ye	No	Yes	No	Supportiv	US/MRI/Biops	No	13	Italy	No
Siddarth	59	HTN,	No	No	Yes	Yes	Vasopres	US	Yes	9	USA	Yes
Solando-	50	None	No	No	Yes	No	Supportiv	US/Cath	No	10	Spain	Yes
Spano	49	None	No	No	Yes	No	Supportiv	US/Cath/MRI	No	-	Switzer	No
Tavazzi	69	None	No	Yes	Yes	Yes	Vasopres	US/Cath/Biop	No	5	Italy	No
Taza	52	Schizoph	No	Yes	Yes	Yes	Steroids	Catherization/	No	6	USA	Yes
Tsao	59	Obesity	Ye	Yes	Yes	Yes	Vasopres	US/Cath	No	25	USA	Yes
Warchol	74	AF, HTN,	No	Yes	No	Yes	Supportiv	MRI	No	17	Poland	No
Wenzel	39	Obesity,	Ye	Yes	Yes	No	Supportiv	US/MRI/Biops	No	15	Germa	No
	36	HTN,	Ye	Yes	Yes	No	Supportiv	US/MRI/Biops	No	15	Germa	No
Yan	44	Obesity	Ye	Yes	Yes	No	Antiviral	US/Autopsy	Yes	6	USA	Yes
Yokoo 2020	81	None	No	No	Yes	No	Steroids	US/MRI	No	21	Brazil	No
Yuan 2020	33	None	Ye s	Yes	No	Yes	Supportiv e	US/MRI	No	17	China	No
Zeng 2020	63	COPD	Ye s	Yes	Yes	Yes	Antiviral	US	Yes	33	China	No

Paper / Authors	1. Were patient's demographic characteristics clearly described?	2. Was the patient's history clearly described and presented as a timeline?	3. Was the current condition of the patient present clearly described?	4. Were diagnostic tests or assessment methods and results clearly described?	5. Was the intervention(s) or treatment procedure(s) clearly described?	6. Was the post-intervention clinical condition clearly described?	7. Were adverse events (harms) or unanticipated events identified and described?	8. Does the case report provide a way lessons?	Overall appraisal: Include/Exclude/Seek Further Info	Comments
Anupama 2020	Yes	Yes	Yes	Yes	Yes	Yes	Yes	Yes	Include	
Bhattacharyya 2020	No	Yes	Yes	Yes	No	No	No	Yes	Include	
Bobeck 2020	Yes	Yes	Yes	Yes	Yes	Yes	Yes	Yes	Include	
Bonnet 2020	No	No	No	Yes	No	Yes	No	No	Include	
Cizgici 2020	No	Yes	Yes	Yes	No	No	Yes	Yes	Include	
Dalen 2020	Yes	Yes	Yes	Yes	Yes	Yes	Yes	Yes	Include	
Dave 2020	Yes	Yes	Yes	Yes	Yes	Yes	Yes	Yes	Include	
DeVita 2020	Yes	Yes	Yes	Yes	Yes	Yes	Yes	Yes	Include	
Doyen 2020	Yes	Yes	Yes	Yes	Yes	Yes	Yes	Yes	Include	
Faqihi 2020	Yes	Yes	Yes	Yes	Yes	Yes	Yes	Yes	Include	
Fried 2020	Yes	Yes	Yes	Yes	Yes	Yes	Yes	Yes	Include	
Hegde 2020	Yes	No	Yes	Yes	Yes	No	Yes	Yes	Include	
Hua 2020	Yes	Yes	Yes	Yes	No	Yes	Yes	Yes	Include	
Huyut 2020	Yes	Yes	Yes	Yes	Yes	Yes	Yes	Yes	Include	
Inciardi 2020	Yes	Yes	Yes	Yes	Yes	Yes	Yes	Yes	Include	
Irabien-Ortiz 2020	Yes	Yes	Yes	Yes	Yes	No	Yes	Yes	Include	
Juusela 2020	Yes	Yes	Yes	Yes	Yes	Yes	Yes	Yes	Include	
Kim 2020	No	Yes	Yes	Yes	No	No	No	No	Include	
Legrand 2020	No	Yes	Yes	Yes	Yes	Yes	Yes	Yes	Include	
Luetkens 2020	Yes	Yes	Yes	Yes	No	No	No	Yes	Include	
Meyer 2020	Yes	Yes	Yes	Yes	No	No	Yes	Yes	Include	

2020										
Naneshvili 2020	Yes	Yes	Yes	Yes	Yes	Yes	Yes	Yes	Yes	Include
Newton-Cheh 2020	Yes	Yes	Yes	Yes	Yes	Yes	Yes	Yes	Yes	Include
Nguyen 2020	Yes	No	Yes	Yes	No	No	No	Yes	Yes	Include
Oyarzabal 2020	Yes	No	No	Yes	No	No	No	No	No	Include
Paul 2020	Yes	No	No	Yes	Yes	Yes	No	Yes	Yes	Include
Pavon 2020	Yes	Yes	Yes	Yes	No	Yes	Yes	Yes	Yes	Include
Purohit 2020	No	No	Yes	No	Yes	No	No	No	No	Include
Rivers 2020	No	Yes	Yes	Yes	No	No	No	Yes	Yes	Include
Sala 2020	Yes	Yes	Yes	Yes	Yes	Yes	Yes	No	No	Include
Solano-Lopez 2020	Yes	Yes	Yes	Yes	No	Yes	No	No	No	Include
Spano 2020	Yes	No	Yes	Yes	No	No	No	No	No	Include
Tavazzi 2020	No	Yes	Yes	Yes	Yes	Yes	Yes	Yes	Yes	Include
Taza 2020	Yes	Yes	Yes	Yes	Yes	Yes	Yes	Yes	Yes	Include
Tsao 2020	Yes	Yes	Yes	Yes	No	Yes	Yes	Yes	Yes	Include
Warchol 2020	Yes	Yes	Yes	Yes	Yes	Yes	Yes	Yes	Yes	Include
Wenzel 2020	Yes	Yes	Yes	Yes	No	Yes	Yes	Yes	Yes	Include
Yan 2020	Yes	Yes	Yes	Yes	Yes	Yes	Yes	Yes	Yes	Include
Yokoo 2020	Yes	Yes	Yes	Yes	Yes	Yes	Yes	Yes	Yes	Include
Yuan 2020	No	Yes	Yes	Yes	No	Yes	Yes	Yes	Yes	Include
Zeng 2020	Yes	Yes	Yes	Yes	Yes	Yes	Yes	Yes	Yes	Include

Paper / Authors	1. Were patient's demographic characteristics clearly described?	2. Was the patient's history clearly described and presented?	3. Was the current condition of the patient present clearly described?	4. Were diagnostic tests or assessment methods and results clearly described?	5. Was the intervention(s) or treatment procedure(s) clearly described?	6. Was the post-intervention clinical condition clearly described?	7. Were adverse events (harm) or unanticipated events identified and described?	8. Does the case report provide the way lessons?	Overall appraisal: Include/Exclude/Seek Further Info	Comments
-----------------	--	---	--	---	---	--	---	--	--	----------

		as a timelin e?	ed?	ed?					
Anupama 2020	Yes	Yes	Yes	Yes	Yes	Yes	Yes	Yes	Include
Bhattach aryya 2020	No	Yes	Yes	Yes	No	No	No	Yes	Include
Bobeck 2020	Yes	Yes	Yes	Yes	Yes	Yes	Yes	Yes	Include
Bonnet 2020	No	No	No	Yes	No	Yes	No	No	Include
Cizgici 2020	No	Yes	Yes	Yes	No	No	Yes	Yes	Include
Dalen 2020	Yes	Yes	Yes	Yes	Yes	Yes	Yes	Yes	Include
Dave 2020	Yes	Yes	Yes	Yes	Yes	Yes	Yes	Yes	Include
DeVita 2020	Yes	Yes	Yes	Yes	Yes	Yes	Yes	Yes	Include
Doyen 2020	Yes	Yes	Yes	Yes	Yes	Yes	Yes	Yes	Include
Faqihi 2020	Yes	Yes	Yes	Yes	Yes	Yes	Yes	Yes	Include
Fried 2020	Yes	Yes	Yes	Yes	Yes	Yes	Yes	Yes	Include
Hegde 2020	Yes	No	Yes	Yes	Yes	No	Yes	Yes	Include
Hua 2020	Yes	Yes	Yes	Yes	No	Yes	Yes	Yes	Include
Huyut 2020	Yes	Yes	Yes	Yes	Yes	Yes	Yes	Yes	Include
Inciardi 2020	Yes	Yes	Yes	Yes	Yes	Yes	Yes	Yes	Include
Irabien- Ortiz 2020	Yes	Yes	Yes	Yes	Yes	No	Yes	Yes	Include
Juusela 2020	Yes	Yes	Yes	Yes	Yes	Yes	Yes	Yes	Include
Kim 2020	No	Yes	Yes	Yes	No	No	No	No	Include
Legrand 2020	No	Yes	Yes	Yes	Yes	Yes	Yes	Yes	Include
Luetkens 2020	Yes	Yes	Yes	Yes	No	No	No	Yes	Include
Meyer 2020	Yes	Yes	Yes	Yes	No	No	Yes	Yes	Include
Naneshvi li 2020	Yes	Yes	Yes	Yes	Yes	Yes	Yes	Yes	Include
Newton- Cheh 2020	Yes	Yes	Yes	Yes	Yes	Yes	Yes	Yes	Include
Nguyen 2020	Yes	No	Yes	Yes	No	No	No	Yes	Include
Oyarzaba l 2020	Yes	No	No	Yes	No	No	No	No	Include
Paul	Yes	No	No	Yes	Yes	Yes	No	Yes	Include

2020									
Pavon	Yes	Yes	Yes	Yes	No	Yes	Yes	Yes	Include
2020									
Purohit	No	No	Yes	No	Yes	No	No	No	Include
2020									
Rivers	No	Yes	Yes	Yes	No	No	No	Yes	Include
2020									
Sala	Yes	Yes	Yes	Yes	Yes	Yes	Yes	No	Include
2020									
Solano-	Yes	Yes	Yes	Yes	No	Yes	No	No	Include
Lopez									
2020									
Spano	Yes	No	Yes	Yes	No	No	No	No	Include
2020									
Tavazzi	No	Yes	Yes	Yes	Yes	Yes	Yes	Yes	Include
2020									
Taza	Yes	Yes	Yes	Yes	Yes	Yes	Yes	Yes	Include
2020									
Tsao	Yes	Yes	Yes	Yes	No	Yes	Yes	Yes	Include
2020									
Warchol	Yes	Yes	Yes	Yes	Yes	Yes	Yes	Yes	Include
2020									
Wenzel	Yes	Yes	Yes	Yes	No	Yes	Yes	Yes	Include
2020									
Yan 2020	Yes	Yes	Yes	Yes	Yes	Yes	Yes	Yes	Include
Yokoo	Yes	Yes	Yes	Yes	Yes	Yes	Yes	Yes	Include
2020									
Yuan	No	Yes	Yes	Yes	No	Yes	Yes	Yes	Include
2020									
Zeng	Yes	Yes	Yes	Yes	Yes	Yes	Yes	Yes	Include
2020									

References

- [1] Cevik M, Bamford CGC, Ho A. COVID-19 pandemic-a focused review for clinicians. Clin Microbiol Infect. 2020 Jul;26(7):842-847. doi: 10.1016/j.cmi.2020.04.023. Epub 2020 Apr 25. PMID: 32344166; PMCID: PMC7182753.
- [2] Long B, Brady WJ, Koyfman A, Gottlieb M. Cardiovascular complications in COVID-19. Am J Emerg Med. 2020 Jul;38(7):1504-1507. doi: 10.1016/j.ajem.2020.04.048. Epub 2020 Apr 18. PMID: 32317203; PMCID: PMC7165109.
- [3] Moher D, Liberati A, Tetzlaff J, Altman DG; PRISMA Group. Preferred reporting items for systematic reviews and meta-analyses: the PRISMA statement. PLoS Med. 2009 Jul 21;6(7):e1000097. doi: 10.1371/journal.pmed.1000097. Epub 2009 Jul 21. PMID: 19621072; PMCID: PMC2707599.
- [4] Gao Y. COVID-19: Risk factors for critical illness. Eclinicalmedicine. 2020 Aug;25:100507. doi: 10.1016/j.eclinm.2020.100507. Epub 2020 Aug 19. PMID: 32835189; PMCID: PMC7434618.

- [5] Acuti Martellucci C, Flacco ME, Cappadona R, Bravi F, Mantovani L, Manzoli L. SARS-CoV-2 pandemic: An overview. *Adv Biol Regul.* 2020 Aug;77:100736. doi: 10.1016/j.jbior.2020.100736. Epub 2020 Jun 17. PMID: 32773099; PMCID: PMC7832554.
- [6] Zheng Z, Peng F, Xu B, Zhao J, Liu H, Peng J, Li Q, Jiang C, Zhou Y, Liu S, Ye C, Zhang P, Xing Y, Guo H, Tang W. Risk factors of critical & mortal COVID-19 cases: A systematic literature review and meta-analysis. *J Infect.* 2020 Aug;81(2):e16-e25. doi: 10.1016/j.jinf.2020.04.021. Epub 2020 Apr 23. PMID: 32335169; PMCID: PMC7177098.
- [7] Carpenter CR, Mudd PA, West CP, Wilber E, Wilber ST. Diagnosing COVID-19 in the Emergency Department: A Scoping Review of Clinical Examinations, Laboratory Tests, Imaging Accuracy, and Biases. *Acad Emerg Med.* 2020 Aug;27(8):653-670. doi: 10.1111/acem.14048. Epub 2020 Jul 26. PMID: 32542934; PMCID: PMC7323136.
- [8] Zeng JH, Liu YX, Yuan J, Wang FX, Wu WB, Li JX, Wang LF, Gao H, Wang Y, Dong CF, Li YJ, Xie XJ, Feng C, Liu L. First case of COVID-19 complicated with fulminant myocarditis: a case report and insights. *Infection.* 2020 Oct;48(5):773-777. doi: 10.1007/s15010-020-01424-5. Epub 2020 Apr 10. PMID: 32277408; PMCID: PMC7146272.
- [9] Cooper LT Jr. Myocarditis. *N Engl J Med.* 2009 Apr 9;360(15):1526-38. doi: 10.1056/NEJMra0800028. PMID: 19357408; PMCID: PMC5814110.
- [10] Michard F, Vieillard-Baron A. Critically ill patients with COVID-19: are they hemodynamically unstable and do we know why? *Intensive Care Med.* 2021 Feb;47(2):254-255. doi: 10.1007/s00134-020-06238-5. Epub 2020 Sep 10. PMID: 32910203; PMCID: PMC7482382
- [11] Sagar S, Liu PP, Cooper LT Jr. Myocarditis. *Lancet.* 2012 Feb 25;379(9817):738-47. doi: 10.1016/S0140-6736(11)60648-X. Epub 2011 Dec 18. PMID: 22185868; PMCID: PMC5814111.
- [12] Olimulder MA, van Es J, Gajee MA. The importance of cardiac MRI as a diagnostic tool in viral myocarditis-induced cardiomyopathy. *Neth Heart J.* 2009 Dec;17(12):481-6. doi: 10.1007/BF03086208. PMID: 20087452; PMCID: PMC2804081.
- [13] Amin HZ, Amin IZ, Pradipta A. Takotsubo Cardiomyopathy: A Brief Review. *J Med Life.* 2020 Jan-Mar;13(1):3-7. doi: 10.25122/jml-2018-0067. PMID: 32341693; PMCID: PMC7175432.
- [14] Linsell L, Staplin N, Brightling C, Ustianowski A, Elmahi E, Prudon B, Green C, Felton T, Chadwick D, Rege K, Fegan C, Chappell LC, Faust SN, Jaki T, Jeffery K, Montgomery A, Rowan K, Juszczak E, Baillie JK, Haynes R, Landray MJ. Dexamethasone in Hospitalized Patients with Covid-19. *N Engl J Med.* 2021 Feb 25;384(8):693-704. doi: 10.1056/NEJMoa2021436. Epub 2020 Jul 17. PMID: 32678530; PMCID: PMC7383595.
- Hu H, Ma F, Wei X, Fang Y. Coronavirus fulminant myocarditis saved with glucocorticoid and human immunoglobulin. *Eur Heart J* 2020 Mar
- <https://doi.org/10.1093/eurheartj/ehaa190> [Epub ahead of print].

Mehta N, Mazer-Amirshahi M, Alkindi N, Pourmand A. Pharmacotherapy in COVID-19; A narrative review for emergency providers. *Am J Emerg Med.* 2020 Jul;38(7):1488-1493. doi: 10.1016/j.ajem.2020.04.035. Epub 2020 Apr 15. PMID: 32336586; PMCID: PMC7158837.

Oyarzabal, L., Gómez-Hospital, J. A., & Comin-Colet, J. (2020). Tako-tsubo syndrome associated with COVID-19. *Revista espanola de cardiologia (English ed.)*, 73(10), 846. <https://doi.org/10.1016/j.rec.2020.06.022>

Anupama BK, Thapa SS, Amzuta, I. Transient Cardiomyopathy in a Patient With Coronavirus Disease-2019. *Journal of investigative medicine high impact case reports* 2020;8():2324709620947577

Bhattacharyya, P. J.; Attri, P. K.; Farooqui, W. Takotsubo cardiomyopathy in early term pregnancy: a rare cardiac complication of SARS-CoV-2 infection. *BMJ case reports* 2020;13(9):

Boback, K. A.; Holtzclaw, A. W.; Brown, T. E.; Clark, P. A. Effective Use of Angiotensin II in Coronavirus Disease 19-Associated Mixed Shock State: A Case Report. *A and A Practice* 2020;(e01221):

Çınar, T.; Hayiroğlu, M.; Çiçek, V.; Uzun, M.; Özkan, A. L. COVID-19 and acute myocarditis: current literature review and diagnostic challenges. *Revista da Associacao Medica Brasileira* 2020;66Suppl 2(Suppl 2):48-54

Dalen, H.; Holte, E.; Guldal, A. U.; Hegvik, S. A.; Stensaeth, K. H.; Braaten, A. T.; Mjølstad, O. C.; Rossvoll, O.; Wiseth, R. Acute perimyocarditis with cardiac tamponade in COVID-19 infection without respiratory disease. *BMJ case reports* 2020;13(8):

Dave, S.; Thibodeau, J. T.; Styrmok, K.; Bhatt, S. H. Takotsubo Cardiomyopathy in a Coronavirus Disease-2019-Positive Patient: A Case Report. *A&A practice* 2020;14(11):e01304.

De Vita, S.; Ippolito, S.; Caracciolo, M. M.; Barosi, A. Peripartum cardiomyopathy in a COVID-19-infected woman: differential diagnosis with acute myocarditis-A case report from a Hub Institution during the COVID-19 outbreak. *Echocardiography* 2020;37(10):1673-1677

Doyen, D.; Moceri, P.; Ducreux, D.; Dellamonica, J. Myocarditis in a patient with COVID-19: a cause of raised troponin and ECG changes. *Lancet* 2020;395(10235):1516

Faqihi, F.; Alharthy, A.; Alshaya, R.; Papanikolaou, J.; Kutsogiannis, D. J.; Brindley, P. G.; Karakitsos, D. Reverse takotsubo cardiomyopathy in fulminant COVID-19 associated with cytokine release syndrome and resolution following therapeutic plasma exchange: a case-report. *BMC cardiovascular disorders* 2020;20(1):389

Hegde, S.; Khan, R.; Zordok, M.; Maysky, M. Characteristics and outcome of patients with COVID-19 complicated by Takotsubo cardiomyopathy: case series with literature review. *Open heart* 2020;7(2). Select study 372

- Hua, A.; O'Gallagher, K.; Sado, D.; Byrne, J.. Life-threatening cardiac tamponade complicating myo-pericarditis in COVID-19. *European heart journal* 2020;41(22):2130
- Huyut, M. A. Novel Coronavirus Pneumonia and Cardiomyopathy: A Case Report. *Arquivos brasileiros de cardiologia* 2020;114(5):843-845.
- Imamura, T. Detailed hemodynamics of fulminant myocarditis caused by COVID-19. *Infection*. 2020.
- Inciardi, R. M.; Lupi, L.; Zaccone, G.; Italia, L.; Raffo, M.; Tomasoni, D.; Cani, D. S.; Cerini, M.; Farina, D.; Gavazzi, E.; Maroldi, R.; Adamo, M.; Ammirati, E.; Sinagra, G.; Lombardi, C. M.; Metra, M.. Cardiac Involvement in a Patient with Coronavirus Disease 2019 (COVID-19). *JAMA Cardiology*. 2020
- Irabien-Ortiz, A.; Carreras-Mora, J.; Sionis, A.; Pamies, J.; Montiel, J.; Tauron, M. Fulminant myocarditis due to COVID-19. *Revista Espanola de Cardiologia*. 2020.
- Juusela, A.; Nazir, M.; Gimovsky, M. Two cases of coronavirus 2019-related cardiomyopathy in pregnancy. *American Journal of Obstetrics and Gynecology MFM* 2020;(no pagination)(100113).
- Kim, I. C.; Kim, J. Y.; Kim, H. A.; Han, S. COVID-19 related myocarditis in a 21-year-old female patient. *European heart journal* 2020;41(19):1855
- Legrand, F.; Chong-Nguyen, C.; Ghaneim, M. Myopericarditis, Rhabdomyolysis, and Acute Hepatic Injury: Sole Expression of a SARS-CoV-2 Infection. *Circulation. Cardiovascular imaging* 2020;13(7):e010907.
- Luetkens, J. A.; Isaak, A.; Zimmer, S.; Mattern, J.; Sprinkart, A. M.; Boesecke, C.; Rieke, G. J.; Zachoval, C.; Heine, A.; Velten, M.; Duerr, G. D.. Diffuse Myocardial Inflammation in COVID-19 Associated Myocarditis Detected by Multiparametric Cardiac Magnetic Resonance Imaging. *Circulation. Cardiovascular imaging* 2020;13(5):e010897.
- Meyer, P.; Degrauwe, S.; Van Delden, C.; Ghadri, J. R.; Templin, C. Typical takotsubo syndrome triggered by SARS-CoV-2 infection. *European heart journal* 2020;41(19):1860
- Naneishvili, T.; Khalil, A.; O'Leary, R.; Prasad, N. Fulminant myocarditis as an early presentation of SARS-CoV-2. *BMJ case reports* 2020;13(9).
- Newton-Cheh, C.; Zlotoff, D. A.; Hung, J.; Rupasov, A.; Crowley, J. C.; Funamoto, M.. Case 24-2020: A 44-Year-Old Woman with Chest Pain, Dyspnea, and Shock. *The New England journal of medicine* 2020;383(5):475-484.
- Nguyen, D.; Nguyen, T.; De Bels, D.; Castro Rodriguez, J. A case of Takotsubo cardiomyopathy with COVID 19. *European heart journal cardiovascular Imaging*. 2020;12().
- Oyarzabal, L.; Gómez-Hospital, J. A.; Comin-Colet, J.. Tako-tsubo syndrome associated with COVID-19. *Revista espanola de cardiologia (English ed.)* 2020;73(10):846.

- Paul, J. F.; Charles, P.; Richaud, C.; Caussin, C.; Diakov, C. Myocarditis revealing COVID-19 infection in a young patient. *European heart journal cardiovascular Imaging*. 2020;27.
- Pavon, A. G.; Meier, D.; Samim, D.; Rotzinger, D. C.; Fournier, S.; Marquis, P.; Monney, P.; Muller, O.; Schwitter, J.. First Documentation of Persistent SARS-Cov-2 Infection Presenting With Late Acute Severe Myocarditis. *The Canadian journal of cardiology* 2020;36(8):1326.e5-1326.e7.
- Purohit, R.; Kanwal, A.; Pandit, A.; Patel, B. M.; Meininger, G. R.; Brown, J. J.; Kaliyadan, A. G.; Saini, A. Acute Myopericarditis with Pericardial Effusion and Cardiac Tamponade in a Patient with COVID-19. *The American journal of case reports* 2020;21():e925554.
- Rivers, J.; Ihle, J. F. COVID-19 social isolation-induced takotsubo cardiomyopathy. *The Medical journal of Australia* 2020;213(7):336-336.e1.
- Sala, S.; Peretto, G.; Gramegna, M.; Palmisano, A.; Villatoro, A.; Vignale, D.; De Cobelli, F.; Tresoldi, M.; Cappelletti, A. M.; Basso, C.; Godino, C.; Erposito, A. Acute myocarditis presenting as a reverse Tako-Tsubo syndrome in a patient with SARS-CoV-2 respiratory infection. *European heart journal* 2020;41(19):1861-1862.
- Solano-Lopez, J.; Sanchez-Recalde, A.; Zamorano, J. L. SARS-CoV-2, a novel virus with an unusual cardiac feature: inverted takotsubo syndrome. *European heart journal*. 2020;11().
- Spano, G.; Fischer, K.; Maillat, C.; Vicario, C.; Huber, A. T.; Gräni, C. Delayed isolated perimyocarditis in a Covid-19 patient with respiratory symptoms but without lung involvement. *The international journal of cardiovascular imaging* 2020;36(11):2279-
- Tavazzi, G.; Pellegrini, C.; Maurelli, M.; Belliato, M.; Sciutti, F.; Bottazzi, A.; Sepe, P. A.; Resasco, T.; Camporotondo, R.; Bruno, R.; Baldanti, F.; Paolucci, S.; Pelenghi, S.; Iotti, G. A.; Mojoli, F.; Arbustini, E. Myocardial localization of coronavirus in COVID-19 cardiogenic shock. *European Journal of Heart Failure*. 2020;():
- Taza, F.; Zulty, M.; Kanwal, A.; Grove, D. Takotsubo cardiomyopathy triggered by SARS-CoV-2 infection in a critically ill patient. *BMJ case reports* 2020;13(6).
- Tsao, C. W.; Strom, J. J.; Chang, J. D.; Manning, W. J.. COVID-19-Associated Stress (Takotsubo) Cardiomyopathy. *Circulation. Cardiovascular imaging* 2020;13(7):e011222.
- Warchol, I.; Debska-Kozłowska, A.; Karcz-Socha, I.; Ksiazczyk, M.; Szymanska, K.; Lubinski, A.. Terra incognita: clinically suspected myocarditis in a SARS-CoV-2 positive patient. *Polish archives of internal medicine*. 2020;24().
- Wenzel, P.; Kopp, S.; Göbel, S.; Jansen, T.; Geyer, M.; Hahn, F.; Kreitner, K. F.; Escher, F.; Schultheiss, H. P.; Münzel, T. Evidence of SARS-CoV-2 mRNA in endomyocardial biopsies of patients with clinically suspected myocarditis tested negative for COVID-19 in nasopharyngeal swab. *Cardiovascular research* 2020;116(10):1661-1663.
- Yan, L.; Mir, M.; Sanchez, P.; Beg, M.; Peters, J.; Enriquez, O.; Gilbert, A. COVID-19 in a Hispanic Woman. *Archives of pathology & laboratory medicine* 2020;144(9):1041-1047.

Yokoo, P.; Fonseca, Ekun; Sasdelli Neto, R.; Ishikawa, W. Y.; Silva, M. M. A.; Yanata, E.; Chate, R. C.; Nunes Filho, A. C. B.; Bettega, M.; Fernandes, J. R. C.; Tarasoutchi, F.; Szarf, G. COVID-19 myocarditis: a case report. *Einstein (Sao Paulo, Brazil)* 2020;18():eRC5876.

Yuan, W. F.; Tang, X.; Zhao, X. X.. An 'asymptomatic' driver with COVID-19: atypical suspected myocarditis by SARS-CoV-2. *Cardiovascular Diagnosis and Therapy* 2020;10(2):242-243.

Zeng, J. H.; Liu, Y. X.; Yuan, J.; Wang, F. X.; Wu, W. B.; Li, J. X.; Wang, L. F.; Gao, H.; Wang, Y.; Dong, C. F.; Li, Y. J.; Xie, X. J.; Feng, C.; Liu, L. First case of COVID-19 complicated with fulminant myocarditis: a case report and insights *Infection*. 2020.

Highlights

- COVID-19 complications can include myocardial injury, thrombotic events and heart failure.
- Patients with COVID-19-associated myocarditis had similar risk factors to those with severe COVID-19.
- Evidence of cardiac injury in the form of ECG changes or elevated troponin in patients with COVID-19 should urge providers to consider concurrent myocarditis.