

[ PICTURES IN CLINICAL MEDICINE ]

## Massive Bronchorrhea

Yu Kurahara

**Key words:** bronchorrhea, invasive mucinous adenocarcinoma, pulmonary tuberculosis

(Intern Med 60: 2155-2156, 2021)

(DOI: 10.2169/internalmedicine.6602-20)



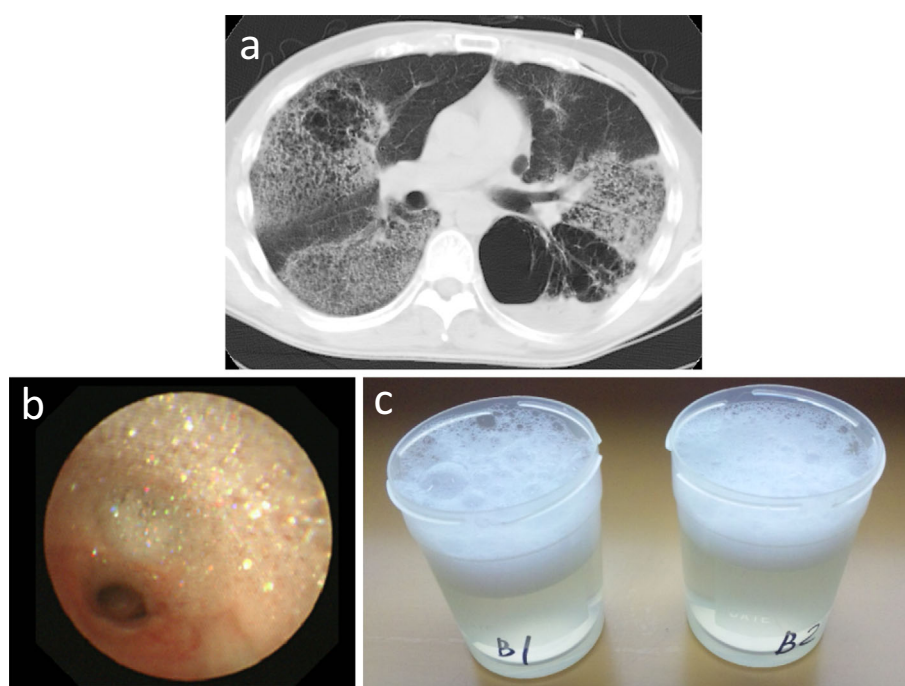

**Picture.**

A 46-year-old man with advanced non-small-cell lung cancer was admitted to our hospital due to severe productive cough. He daily expectorated a large amount of watery sputum (about 150-200 mL). Chest computed tomography showed bilateral ground glass opacity and a cystic lesion with niveau formation in the left lung (Picture a). Bronchoscopy showed massive bronchorrhea, and 500 mL was collected (Picture b, c). Bronchial fluid cytology was positive for malignancy, and a smear and culture confirmed concurrent pulmonary tuberculosis. Eight days after admission, he died of respiratory failure.

Generally, invasive mucinous adenocarcinoma is associated with significant mucosecretion (1, 2). Hypersecretion by bronchial gland cells can occur in response to inflammatory stimuli and infection. In this case, concurrent pulmo-

nary tuberculosis may have caused detrimental effects of excessive inflammation, which consequently induced massive bronchorrhea (3). Physicians should pay attention to bronchorrhea, which may provide an important clue about concurrent pulmonary infection.

**The author states that he has no Conflict of Interest (COI).**

### References

1. Popat N, Raghavan N, McIvor RA. Severe bronchorrhea in a patient with bronchioloalveolar carcinoma. *Chest* **141**: 513-514, 2012.
2. Psathakis K, Bostantzoglou K, Sambaziotis D, et al. Bronchorrhea in bronchioloalveolar carcinoma. *Respiration* **82**: 54-55, 2011.
3. So S, Lam W, Sham M. Bronchorrhea. A presenting feature of ac-

Department of Internal Medicine, National Hospital Organization Kinki-Chuo Chest Medical Center, Japan

Received: October 27, 2020; Accepted: December 17, 2020; Advance Publication by J-STAGE: February 8, 2021

Correspondence to Dr. Yu Kurahara, krawelts@yahoo.co.jp

tive endobronchial tuberculosis. Chest **84**: 635-636, 198.

The Internal Medicine is an Open Access journal distributed under the Creative

Commons Attribution-NonCommercial-NoDerivatives 4.0 International License. To view the details of this license, please visit (<https://creativecommons.org/licenses/by-nc-nd/4.0/>).

---

© 2021 The Japanese Society of Internal Medicine  
*Intern Med 60: 2155-2156, 2021*