



Photo Quiz: A Bag of Marbles in the Nose

Claudel Catinot Noubam Tchatat,^a Catherine Godfraind,^{b,c} Laura Montrieul,^d Nicolas Saroul,^d Elisa Creuzet,^a Maxime Moniot,^a Laurent Gilain,^d Philippe Poirier,^{a,e} Céline Nourrisson^{a,e}

^aService de Parasitologie-Mycologie, CHU Clermont-Ferrand, 3IHP, Clermont-Ferrand, France

^bService d'Anatomo-pathologie, CHU Clermont-Ferrand, Clermont-Ferrand, France

^cUniversité Clermont Auvergne, Unité M2iSH "Microbes, Intestin, Inflammation et Susceptibilité de l'Hôte," INSERM, USC INRA, Clermont-Ferrand, France

^dService d'Oto-Rhino-Laryngologie et Chirurgie de la Face et du Cou, CHU Clermont-Ferrand, Clermont-Ferrand, France

^eUniversité Clermont Auvergne, Laboratoire Microorganismes: Génome et Environnement, CNRS, Clermont-Ferrand, France

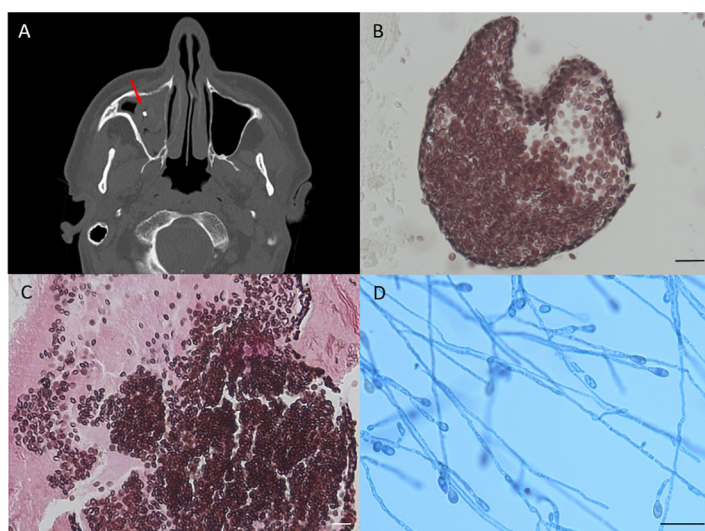

FIG 1 (A) Axial section of a cranial CT scan highlighting a fungus ball (red arrow) in the right maxillary sinus with inflammatory reaction at the periphery. (B and C) Histological examination of intraoperative specimen without staining (B) and after Fontana-Masson staining (C). (D) Lactophenol cotton blue staining performed on the culture showed septate hyaline hyphae (2 to 4 μ m in diameter) from which solitary annelloconidia emerged. Bars, 20 μ m.

A 51-year-old man presented with nasal congestion, pharyngeal discomfort, and chronic cough which had appeared several months previously. He was immunocompetent, and the only significant history was a moderate factor V deficiency. The patient had no fever, headache, cacosmia, or nasal obstruction. A cranial CT scan showed right maxillary sinusitis potentially associated with a suspected fungus ball surrounded by an inflammatory reaction (Fig. 1A). The nasofibroscope did not find any particular abnormality. The patient underwent right endoscopic maxillary antrostomy with extraction of the fungus ball. Intraoperative specimens were sent for microbiological and histopathological investigations.

Histological examinations without staining (Fig. 1B) and then hematoxylin-eosin-saffron (HES) and Fontana-Masson staining (Fig. 1C) were performed. Samples were also cultured on Sabouraud medium at 37°C. Cottony and woolly colonies, white at first and then brownish black, grew after 3 days. Lactophenol cotton blue staining performed on the culture showed hyaline septate hyphae ending in truncated conidia (Fig. 1D).

Citation Noubam Tchatat CC, Godfraind C, Montrieul L, Saroul N, Creuzet E, Moniot M, Gilain L, Poirier P, Nourrisson C. 2021. Photo Quiz: A bag of marbles in the nose. *J Clin Microbiol* 59:e02768-20. <https://doi.org/10.1128/JCM.02768-20>.

Editor Erik Munson, Marquette University

Copyright © 2021 American Society for Microbiology. All Rights Reserved.

Address correspondence to Céline Nourrisson, c_nourrisson@chu-clermontferrand.fr.

For answer and discussion, see <https://doi.org/10.1128/JCM.02770-20> in this issue.

Published 19 July 2021