

DR. REINE MERHY (Orcid ID : 0000-0003-0312-2129)

Article type : Letter to Editor

Title Page

Title: Pityriasis rosea as a leading manifestation of COVID-19 infection.

Authors: R. Merhy- MD¹, A.S Sarkis- MD¹, F. Stephan-MD¹.

¹ Department of dermatology, Hotel Dieu de France Hospital, Faculty of Medicine, Saint-Joseph University, Beirut, Lebanon.

Corresponding author:

Reine Merhy, MD. **Address:** Department of dermatology, Faculty of Medicine Saint-Joseph University, Beirut, Lebanon. **Telephone number:** 0096170668172.

E-mail address: reine.merhy@net.usj.edu.lb, reine.merhy@hotmail.com

Funding source: none

Conflicts of interest: Dr. Merhy, Dr Sarkis, Dr Stephan, have nothing to disclose.

Manuscript word count: 192

References: 5

Figures: 1

This article has been accepted for publication and undergone full peer review but has not been through the copyediting, typesetting, pagination and proofreading process, which may lead to differences between this version and the [Version of Record](#). Please cite this article as [doi: 10.1111/JDV.17052](#)

This article is protected by copyright. All rights reserved

Supplementary figures: 0

Tables: 0

Supplementary tables: 0

Attachments: 0

Keywords: COVID-19, Cutaneous manifestations, pityriasis rosea

Pityriasis rosea as a leading manifestation of COVID-19 infection

R. Merhy¹- MD, A.S. Sarkis¹- MD, F. Stephan¹- MD

¹ Department of dermatology, Hotel Dieu de France Hospital, Faculty of Medicine, Saint-Joseph University, Beirut, Lebanon

To the Editor: Reported cutaneous manifestations incidence during COVID-19 infection varied between countries, a recent review showed a worldwide mean incidence of 1.7%.¹ These manifestations are polymorphic, and vary dependently on the disease severity.² Few pityriasis rosea (PR) and PR-like eruptions have been reported during COVID-19 infection.^{3,4}

Herein, we report a case of PR like eruption as a leading manifestation of COVID-19.

A 26-year-old woman with no previous medical history, presented to our dermatology clinic for 1 week history of erythematous scaly annular and oval papules over the trunk in a “Christmas tree” like pattern (Fig. 1a). The eruption was preceded with a herald annular plaque with a peripheral scaling collaret on her right thigh (Fig. 1b). The patient developed fever, cough and myalgia 48 hours later. She underwent a PCR test for COVID-19, which came back positive.

In this case, PR may be directly linked to COVID-19 infection, or to viral reactivation (e.g. HHV6, HHV7 and EBV) as previously reported⁵.

To our knowledge, reports on cutaneous manifestations that precede respiratory symptoms in COVID 19 are scarce. Dermatologists should be aware that cutaneous manifestations can be the presenting complaint of COVID-19 patients.

Figure. 1(a,b) (a) Erythematous and scaly papules over the trunk, (b) typical herald patch with the peripheral scaling collaret.

Acknowledgment: The patient in this manuscript has given written informed consent to publication of her case details

References:

1. Matar S, Oulès B, Sohier P, et al. Cutaneous manifestations in SARS-CoV-2 infection (COVID-19): a French experience and a systematic review of the literature. *J Eur Acad Dermatol Venereol JEADV*. Published online June 26, 2020. doi:10.1111/jdv.16775
2. Freeman EE, McMahon DE, Lipoff JB, et al. The spectrum of COVID-19-associated dermatologic manifestations: An international registry of 716 patients from 31 countries. *J Am Acad Dermatol*. 2020;83(4):1118-1129. doi:10.1016/j.jaad.2020.06.1016
3. Martín Enguix D, Salazar Nieves MDC, Martín Romero DT. Pityriasis rosea Gibert type rash in an asymptomatic patient that tested positive for COVID-19. *Med Clin Engl Ed*. 2020;155(6):273. doi:10.1016/j.medcle.2020.05.017

4. Ehsani AH, Nasimi M, Bigdelo Z. Pityriasis rosea as a cutaneous manifestation of COVID-19 infection. *J Eur Acad Dermatol Venereol JEADV*. Published online May 2, 2020. doi:10.1111/jdv.16579

5. Drago F, Ciccarese G, Rebora A, Parodi A. Human herpesvirus-6, -7, and Epstein-Barr virus reactivation in pityriasis rosea during COVID-19. *J Med Virol*. Published online September 24, 2020. doi:10.1002/jmv.26549



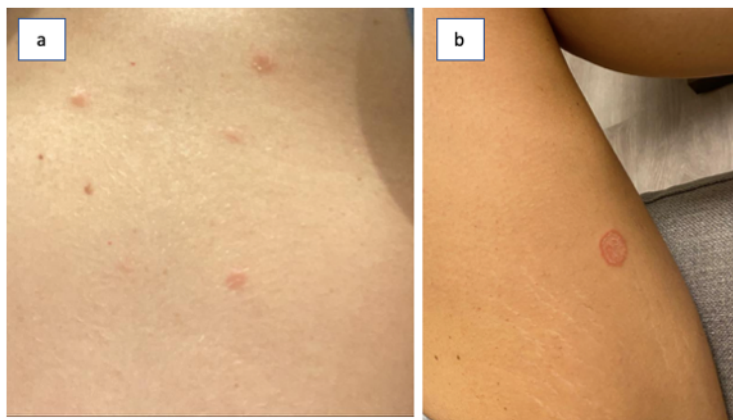

jd_v_17052_f1.png