

# **The Retinal Toxicity Profile towards Assemblies of Amyloid- $\beta$ Indicate the Predominant Pathophysiological Activity of Oligomeric Species**

Efrat Naaman <sup>1§</sup>, Sarah Ya'ari <sup>2§</sup>, Chen Itzkovich <sup>3</sup>, Shadi Safuri <sup>1,3</sup>, Flora Macsi <sup>1</sup>, Lior Kellerman <sup>4</sup>, Michael Mimouni <sup>1,4</sup>, Irit Mann <sup>4</sup>, Ehud Gazit <sup>5</sup>, Lihi Adler-Abramovich <sup>2\*</sup>, Shiri Zayit-Soudry <sup>1,3,4\*</sup>

- (1) Department of Ophthalmology, Rambam Health Care Campus, Haifa 3109601, Israel
- (2) Department of Oral Biology, The Goldschleger School of Dental Medicine, Sackler Faculty of Medicine, Tel Aviv University, Tel Aviv 69978, Israel
- (3) Clinical Research Institute at Rambam, Rambam Health Care Campus, Haifa 3109601, Israel
- (4) Ruth and Bruce Faculty of Medicine, Technion Israel Institute of Technology, Haifa, Israel
- (5) School of Molecular Cell Biology and Biotechnology, Tel Aviv University, Tel Aviv 69978, Israel

Corresponding Authors

\*E-mail: [s\\_soudry@rambam.health.gov.il](mailto:s_soudry@rambam.health.gov.il)

\*E-mail: [lihia@tauex.tau.ac.il](mailto:lihia@tauex.tau.ac.il)

§ Authors contributed equally

All authors have declared no conflict of interest.

Grant Support:

Israel Science Foundation, Physician-Scientist Grant Program 2346/16 (SZS)

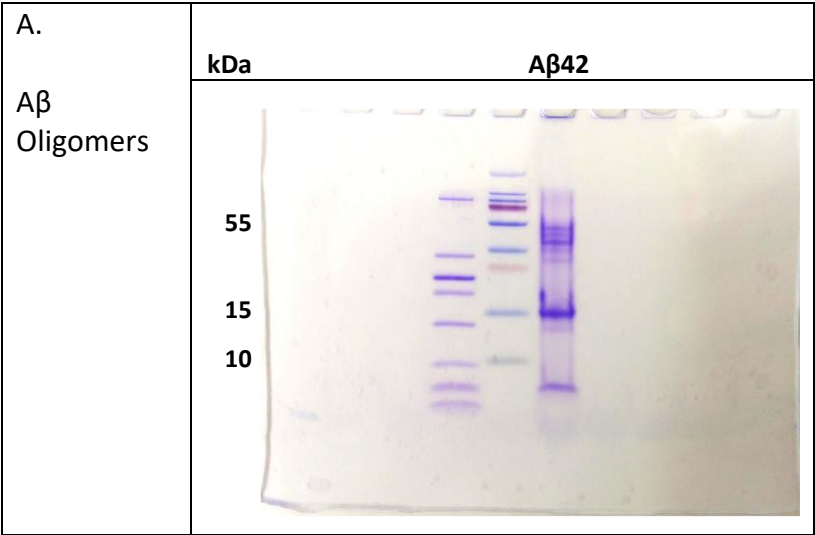

**Figure S1.** Full-length Gel electrophoresis for (A) oligomeric A $\beta$ 42, (B) fibrillar A $\beta$ 40 and A $\beta$ 42, and (C) oligomeric and fibrillar FITC-A $\beta$ 42 assemblies.





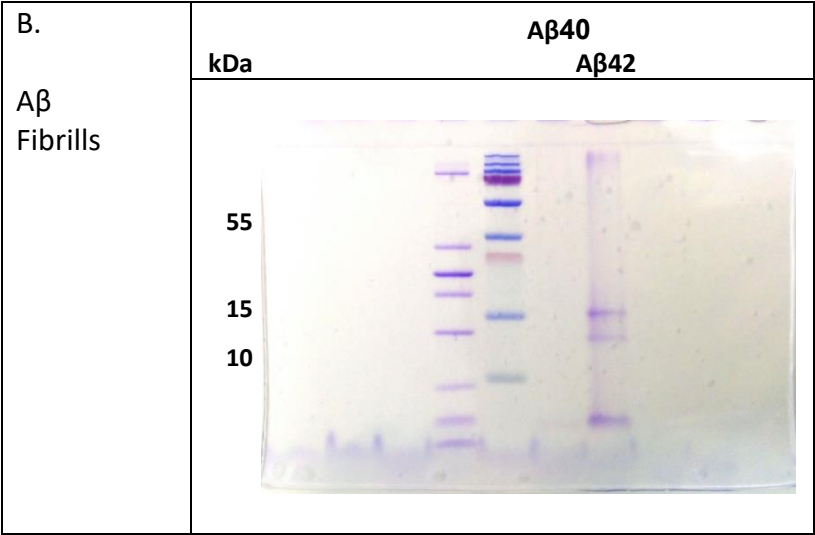

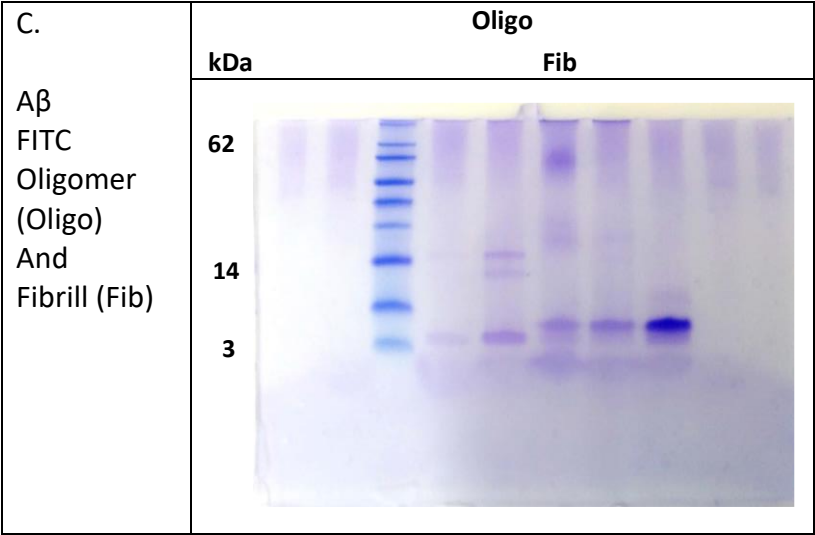

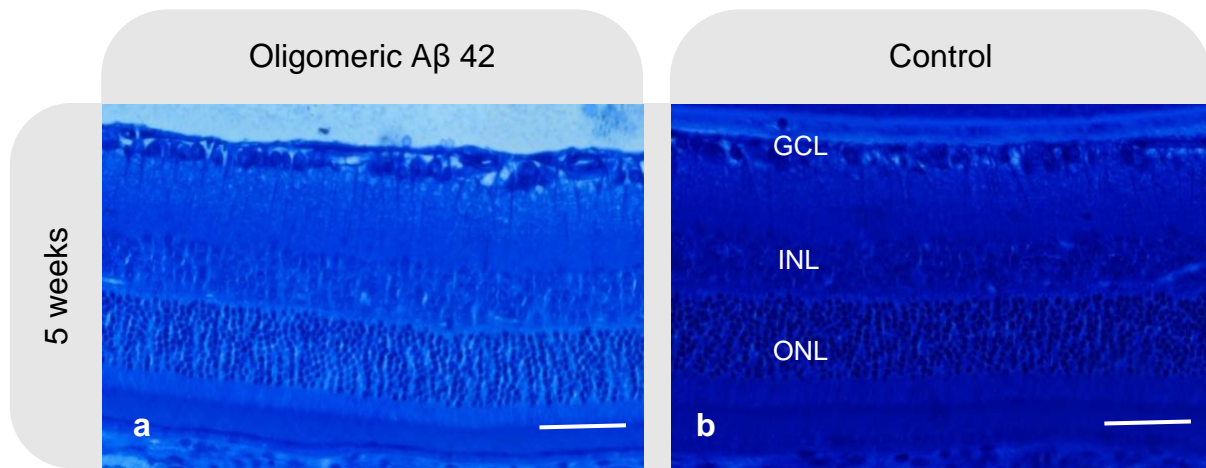

**Figure S2. Histology of retina from a rat treated with intravitreal oligomeric A $\beta$ 42.** Light photomicrographs of central retina stained with Methylene blue showing no differences in retinal layers' thickness between study (a) and control (b) eyes 5 weeks after intravitreal injection. Results were replicated in four rats in each subgroup. Scale bars: 50  $\mu$ m.



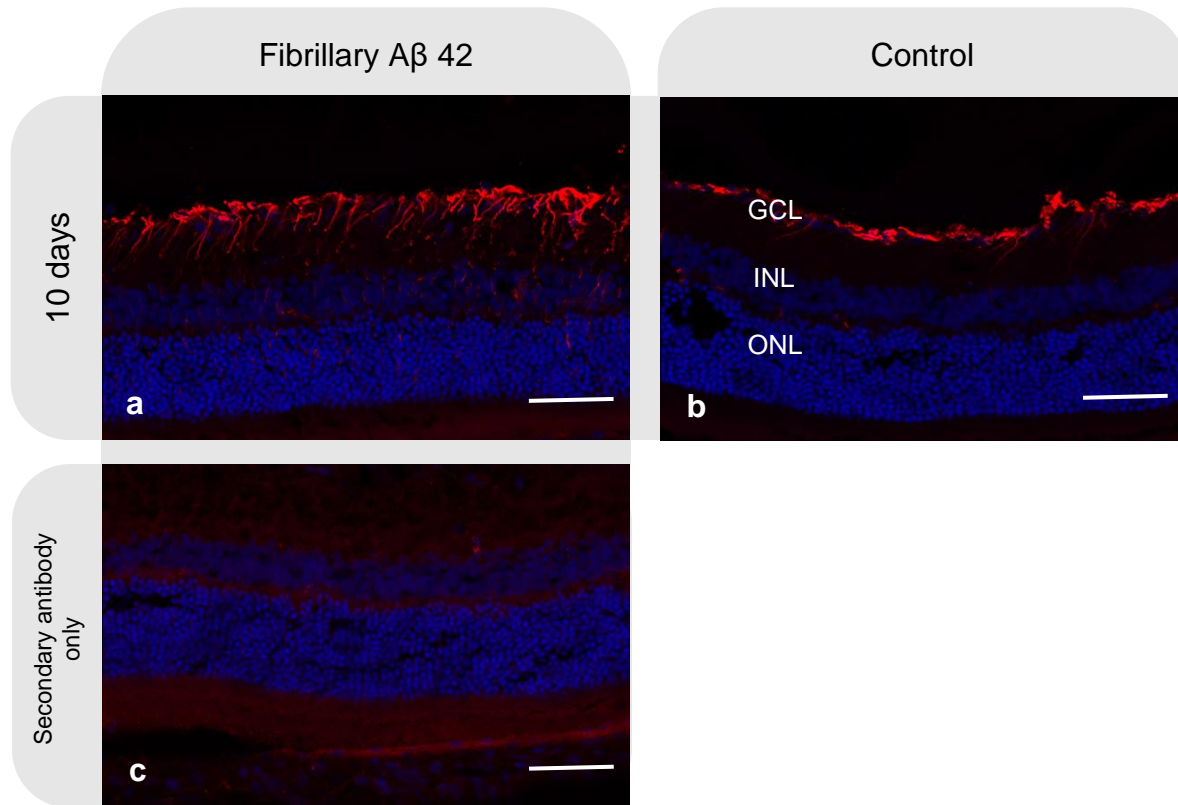

**Figure S3. Immunostaining for glial fibrillary acidic protein (GFAP) in retinas of a rat treated with intravitreal fibrillary Aβ42.** Retinal sections from the peripheral retina in the experimental eye (a) show significant GFAP staining of cells with a typical morphology for Müller cells. (b) Peripheral retinal areas from the control eye demonstrate no labelling of Müller cells. (Red- GFAP, Blue- DAPI staining of all nuclei). (c) As a control, sections from experimental eyes were stained with secondary antibody only. To obtain this data 16-μm tissue sections at five different tissue planes (100 μm apart) were prepared and stained. Results were replicated in four rats in each subgroup. Scale bars: 50 μm.