Supplementary Figure 3.

Lateral view DSA of the right common carotid artery, showing the absence of the ICA (A). CT-scan of the skull base demonstrating the atresia of the carotid canal (arrow) (B).



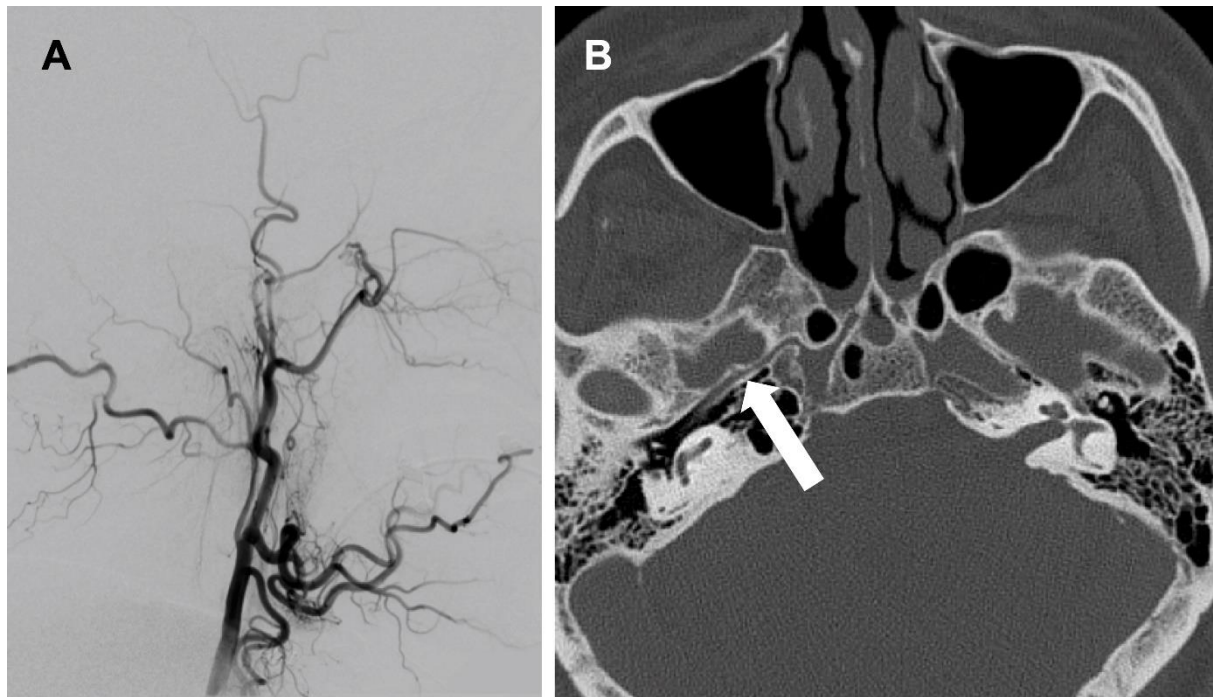

Supplementary figure 4. ADC map at the level of the mesencephalon demonstrating reduced signal in the infarcted area (arrowhead) (A and B). Sagittal FLAIR image showing the infarcted territory around the aneurysm (arrow) (C).

