



Since January 2020 Elsevier has created a COVID-19 resource centre with free information in English and Mandarin on the novel coronavirus COVID-19. The COVID-19 resource centre is hosted on Elsevier Connect, the company's public news and information website.

Elsevier hereby grants permission to make all its COVID-19-related research that is available on the COVID-19 resource centre - including this research content - immediately available in PubMed Central and other publicly funded repositories, such as the WHO COVID database with rights for unrestricted research re-use and analyses in any form or by any means with acknowledgement of the original source. These permissions are granted for free by Elsevier for as long as the COVID-19 resource centre remains active.

COVID-19-Related Aortic Thrombosis: A Report of Four Cases

Diego Gomez-Arbelaez, Gabriela Ibarra-Sanchez, Ania Garcia-Gutierrez,
Alejandra Comanges-Yeboles, Marina Ansuategui-Vicente, and
Jose Antonio Gonzalez-Fajardo, Madrid, Spain

COVID-19 may predispose patients to an increased risk of thrombotic complications through various pathophysiological mechanisms. Most of the reports on a high incidence of thrombotic complications are in relation to deep vein thrombosis and pulmonary embolism, while the evidence about arterial thrombosis in patients with COVID-19 is limited. We describe 4 cases of aortic thrombosis and associated ischemic complications in patients with severe SARS-CoV-2 infection.

INTRODUCTION

Coronavirus disease 2019 (COVID-19) is a viral respiratory illness caused by the severe acute respiratory syndrome coronavirus 2 (SARS-CoV-2), which was first described in Wuhan, China, and later declared by the World Health Organization as pandemic.¹ Acute respiratory distress syndrome is the main complication in patients with severe disease, but other complications, including thromboembolic events, have been also described.^{2,3} COVID-19 may predispose patients to an increased risk of thrombotic complications through various pathophysiological mechanisms, such as inflammation, immobilization, endothelial dysfunction, and a hypercoagulable state.³

Among the large number of patients treated in our hospital with COVID-19 in the last months,

we describe 4 cases that have presented a severe form of thrombotic event with aortic involvement.

CASE SERIES

Characteristics of the 4 patients (3 men and 1 woman) are summarized in Table I. The mean age of patients was 65.5 years (range, 50–76 years) and their medical history was consistent for hypertension (case 1), and hypertension, dyslipidemia, and psoriasis (case 3), the other 2 patients (cases 2 and 4) were otherwise healthy. All the patients were admitted to our hospital by respiratory symptoms compatible with COVID-19 (i.e., fever, cough, and dyspnea) during March and April 2020, and the diagnosis of SARS-CoV-2 infection was confirmed by reverse transcriptase polymerase chain reaction testing in all cases. During the hospital stay, all patients received empirical antibiotic and antiviral treatment, supportive therapies, and antithrombotic prophylaxis with low-molecular-weight heparins (LMWHs).

Despite the antithrombotic prophylaxis, the patients developed aortic thrombosis (Fig. 1) and subsequent diverse ischemic events. The mean time from disease onset to thrombotic event was 14.7 days (range, 12–17 days). Case 1 presented pain, coldness, and paleness of sudden onset in both legs suggesting acute limb ischemia (ALI), and the computed tomographic angiography (CTA) confirmed an aortoiliac thrombosis. Case 2 also presented aortoiliac thrombosis and ALI, and

Authors' contributions: All authors contributed substantially to the article.

Declarations of interest: none.

Financial support: none.

Division of Vascular Surgery, Hospital Universitario 12 de Octubre, Madrid, Spain.

Correspondence to: Jose Antonio Gonzalez-Fajardo, Division of Vascular Surgery, Hospital Universitario 12 de Octubre, Av de Córdoba s/n, 28041, Madrid, Spain; E-mail: gonzalezfajardoja@gmail.com

Ann Vasc Surg 2020; 67: 10–13

<https://doi.org/10.1016/j.avsg.2020.05.031>

© 2020 Elsevier Inc. All rights reserved.

Manuscript received: May 15, 2020; manuscript accepted: May 16, 2020; published online: 29 May 2020

Table I. Demographic and clinical characteristics, and laboratory findings at the time of the thrombotic event

Characteristics	Case 1	Case 2	Case 3	Case 4
Demographic characteristics				
Age (years)	67	50	76	69
Sex	Male	Male	Female	Male
Medical history	Hypertension	None	Hypertension, dyslipidemia, psoriasis	None
Clinical characteristics				
Aortic thrombosis	Occlusion	Occlusion	Floating thrombus	Floating thrombus
Clinical event	ALI, AMI	ALI, DVT, Stroke	Stroke	PE
Days from disease onset to thrombotic event	17	12	15	15
Anticoagulation before thrombotic event	Prophylactic	Prophylactic	Prophylactic	Prophylactic
Surgery (Thrombectomy)	Yes	Yes	No	No
Outcome	Dead	Discharged	Discharged	Discharged
Days of hospital stay	11	22	24	20
Laboratory findings				
Hemoglobin (g/dL)	15.3	16.1	14.3	14.7
Hematocrit (%)	47.1	46.3	41	43
Platelet count (/μL)	209,000	401,000	481,000	241,000
White-cell count (/μL)	12,500	17,000	9,000	10,600
Differential count (/μL)				
Total neutrophils	11,900	15,800	8,000	10,000
Total lymphocytes	200	400	500	300
Total monocytes	400	700	300	200
Creatinine (mg/dL)	1.36	0.97	0.84	0.97
EGFR (ml/min/1.73 m ²)	53	>90	68	79
Creatine kinase (U/L)	1,565	3,866	44	42
Albumin (g/dL)	3	3.5	3.5	2.9
Alanine aminotransferase (U/L)	54	150	30	63
Aspartate aminotransferase (U/L)	49	95	34	30
Lactate dehydrogenase (U/L)	893	823	391	510
Prothrombin time (sec)	14.3	13.1	14.8	14.3
Activated partial-thromboplastin time (sec)	25	21	29	23
Fibrinogen (mg/dL)	624	513	903	509
D-dimer (ng/mL)	7,756	19,289	1,077	31,336
Serum ferritin (ng/mL)	8,203	1,585	568	1,700
Interleukin-6 (pg/mL)	657	507	176	1,138
hs-C-reactive protein (mg/dL)	8.1	3.8	28.6	3.4
Antiphospholipid antibodies ^a	ND	Normal	Normal	ND

^aAnticardiolipin IgG and IgM, anti-b2-glycoprotein I IgA, IgG, and IgM. EGFR, estimated glomerular filtration rate (CKD-EPI); ALI, acute limb ischemia; AMI, acute mesenteric ischemia; DVT, deep vein thrombosis; PE, pulmonary embolism; ND, not determined.

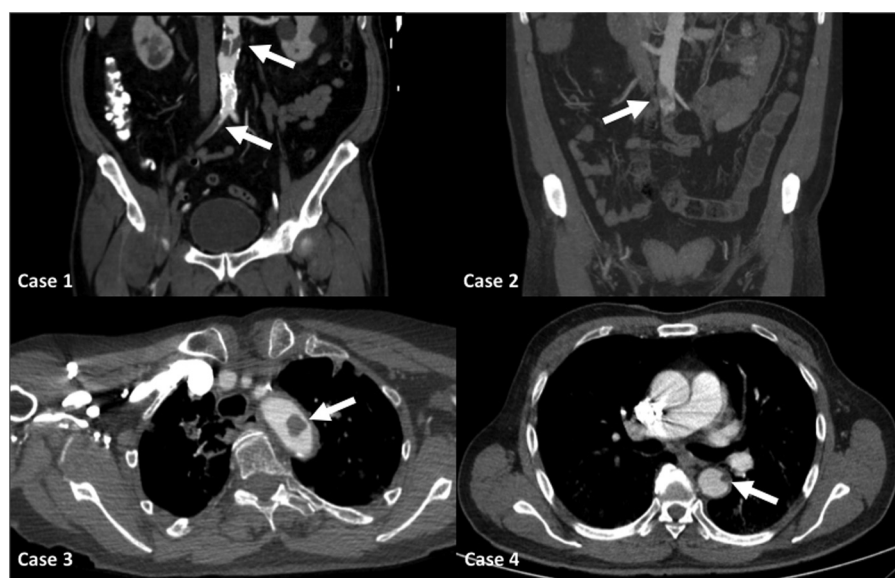

Fig. 1. Computed tomographic image of aortic thrombosis in the four reported cases.

concomitantly, the CTA revealed femoropopliteal deep vein thrombosis (DVT) of the left lower limb. Later, this patient presented a confusional state and the brain computed tomography demonstrated an infarction in the left cerebellar hemisphere. Case 2 presented mixed dysphasia and on clinical suspicion of stroke neurovascular imaging studies were performed. The brain computed tomography revealed an acute infarct in the left frontal lobe, and the CTA of the supra-aortic trunks demonstrated a free-floating thrombus in the aortic arch and left common carotid. Case 3 developed sudden shortness of breath and hypoxia, and the pulmonary CTA confirmed acute pulmonary embolism (PE). Moreover, concomitant small filling defects were identified in the descending thoracic aorta. An echocardiography ruled out the presence of structural cardiac abnormalities, and this dismissed the possibility of paradoxical embolisms.

At the time of the thrombotic event, all patients had normal prothrombin time, activated partial-thromboplastin time, and platelets count. Conversely, fibrinogen (mean 637.2 mg/dL; range 509–903 mg/dL), D-dimer (mean 14,864.5 ng/mL, range 1,077–31,336 ng/mL), serum ferritin (mean 3,014 ng/mL, range 568–8,203 ng/mL), and interleukin-6 (mean 619.5, range 176–1,138 pg/mL) were significantly increased in all patients (Table I).

A bilateral retrograde transfemoral thrombectomy was performed in cases 1 and 2 with acute lower limb ischemia. Posteriorly, case 1 presented

episodes of rethrombosis, requiring a major limb amputation due to persistent critical ischemia and died 5 days later from acute mesenteric ischemia and multiorgan failure. Case 2 evolved uneventful for the leg ischemia, but with neurological deficit by the stroke. Case 3 evolved with neurological deficit and the thrombus was washed with the heparin. Case 4 was also treated conservatively with full anticoagulation and evolved uneventful.

DISCUSSION

COVID-19 is associated with an increased risk of thromboembolic events and numerous mechanisms may be involved in the pathogenesis of these complications.^{3–5} Most of the reports on a high incidence of thrombotic complications are in relation to DVT and PE,⁶ while the evidence about arterial thrombosis in patients with COVID-19 is limited.⁷ An acute thrombosis of an aortic prosthetic graft in a patient with COVID-19 has been also described.⁸ We reported 4 cases of aortic thrombosis and associated ischemic complications in patients with severe SARS-CoV-2 infection.

In our series, thrombotic events were more common in men than in women (3:1). The cases described in the present article were otherwise healthy patients, except for hypertension and dyslipidemia in 2 cases, and had no history of known prothrombotic disease or atrial fibrillation. All thrombotic events occurred despite the use of

antithrombotic prophylaxis, and even episodes of rethrombosis occurred despite full anticoagulation (e.g., case 1). Therefore, it seems reasonable to attribute these thrombotic complications to a severe hypercoagulable state associated with COVID-19. To note, all of our patients had a severe presentation of the SARS-CoV-2 infection and required admission to the intensive care unit (ICU). The 2 cases of aortoiliac thrombosis and ALI underwent surgery, and given the limitations caused by infection, we opted for the simplest option to restore blood flow (thrombectomy). The other 2 cases with free-floating thrombus evolved satisfactorily with full anticoagulation.

Although, there are several factors that may favor the COVID-19-related thrombotic complications, the pathogenesis of hypercoagulability in this disease has yet to be fully elucidated. SARS-CoV-2 infection can produce endothelial dysfunction due to direct invasion of endothelial cells by the virus or mediated by the presence of cytokines (e.g., interleukin-6) and other acute phase reactants.⁹ Various changes in circulating prothrombotic factors have been reported in patients with severe COVID-19,^{3–5} such as elevated D-dimer and fibrinogen as in our series. It is noteworthy that D-dimer was elevated in all of our patients, but it does not seem to be directly related with the severity of the event (e.g., case 1). Antiphospholipid antibodies may also be related to the increased thrombotic risk,¹⁰ but, in the 2 patients in our series who underwent this determination, the result was normal. Furthermore, hypoxia and immobilization can cause an increase in blood viscosity and stasis, respectively, and have an important role in hospitalized and critically ill patients, such as those reported in this work.

CONCLUSIONS

COVID-19 is associated with an increased thrombotic risk, and those events in the venous system are the most frequent. Although aortic thrombosis is a rare event, its possible appearance underscores the need to initiate complete anticoagulation in patients at risk (i.e., ICU, high levels of D-dimer and interleukin-6) and to maintain it over time.

According to our experience, we suggest maintaining full anticoagulation for at least 1-2 months after hospital discharge with LMWHs due to its anti-inflammatory effect and to facilitate the ambulatory control. After normalization of the analytical parameters, particularly D-dimer, the long-term treatment must be individualized. Nonetheless, further research is required to better understand the potential mechanisms by which the infection of SARS-CoV-2 is associated with a prothrombotic state, and also to establish the best strategy for the prevention and treatment of the thrombotic complications.

REFERENCES

1. World Health Organization. Coronavirus disease (COVID-19) pandemic. Available at: <https://www.who.int/emergencies/diseases/novel-coronavirus-2019>. Accessed May 15, 2020.
2. Wang D, Hu B, Hu C, et al. Clinical characteristics of 138 hospitalized patients with 2019 novel coronavirus-infected pneumonia in Wuhan, China. *JAMA* 2020;323:1061–9.
3. Bikdeli B, Madhavan MV, Jimenez D, et al. COVID-19 and thrombotic or thromboembolic disease: implications for prevention, antithrombotic therapy, and follow-up. *J Am Coll Cardiol* 2020;75:2950–73.
4. Spiezia L, Boscolo A, Poletto F, et al. COVID-19-Related severe hypercoagulability in patients admitted to intensive care unit for acute respiratory failure. *Thromb Haemost* 2020;120:998–1000.
5. Tang N, Li D, Wang X, et al. Abnormal coagulation parameters are associated with poor prognosis in patients with novel coronavirus pneumonia. *J Thromb Haemost* 2020;18:844–7.
6. Middeldorp S, Coppens M, van Haaps TF, et al. Incidence of venous thromboembolism in hospitalized patients with COVID-19. *J Thromb Haemost* 2020. [Online ahead of print].
7. Le Berre A, Marteau V, Emmerich J, et al. Concomitant acute aortic thrombosis and pulmonary embolism complicating COVID-19 pneumonia. *Diagn Interv Imaging* 2020;101:321–2.
8. Giacomelli E, Dorigo W, Fargion A, et al. Acute thrombosis of an aortic prosthetic graft in a patient with severe COVID-19 related pneumonia. *Ann Vasc Surg* 2020. [Online ahead of print].
9. Tang N, Bai H, Chen X, et al. Anticoagulant treatment is associated with decreased mortality in severe coronavirus disease 2019 patients with coagulopathy. *J Thromb Haemost* 2020;18:1094–9.
10. Zhang Y, Xiao M, Zhang S, et al. Coagulopathy and antiphospholipid antibodies in patients with Covid-19. *N Engl J Med* 2020;382:e38.