

THE LANCET Infectious Diseases

Supplementary webappendix

This webappendix formed part of the original submission and has been peer reviewed.
We post it as supplied by the authors.

Supplement to: Pan X, Chen D, Xia Y, et al. Asymptomatic cases in a family cluster with SARS-CoV-2 infection. *Lancet Infect Dis* 2020; published online Feb 19.
[https://doi.org/10.1016/S1473-3099\(20\)30114-6](https://doi.org/10.1016/S1473-3099(20)30114-6).

Figure 1 Chest CT images of Patient 1

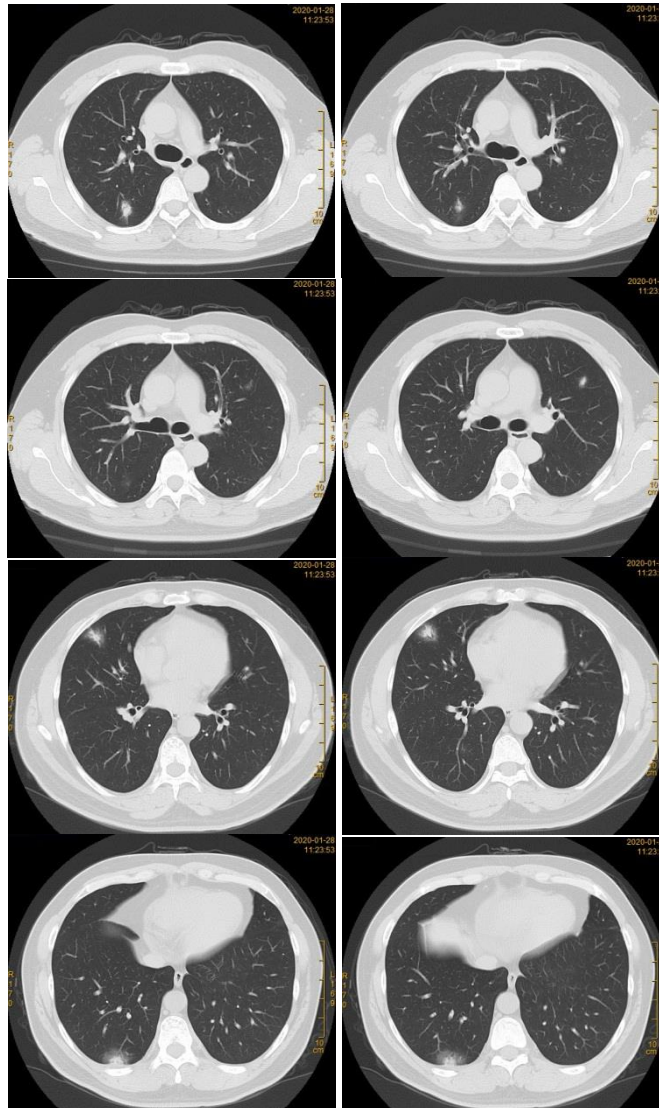

Fig. 1 Chest CT showed bilateral multiple lobular and subsegmental areas of small patch, pale sample, ground-glass opacity and consolidation two days after symptom onset.

Table 1 Laboratory results of the three patients infected with 2019-nCoV on admission to hospital

	Patient 1	Patient 2	Patient 3
White blood cell count, $\times 10^9/L$	6.84(3.5-9.5)	7.61(3.5-9.5)	7.05(5.0-12.0)
Neutrophil count, $\times 10^9/L$	5.18(1.8-6.3)	5.5(1.8-6.3)	2.35(1.8-6.3)
Neutrophil percent, %	75.8(40-75)	72.3(37-80)	33.4(40-75)
Lymphocyte count, $\times 10^9/L$	1.24(1.1-3.2)	1.76(1.1-3.2)	4.08(1.1-3.2)
Lymphocyte percent, %	18.1(20-50)	23.1(20-50)	57.9(20-50)
Platelet count, $\times 10^9/L$	326(125-350)	192(125-350)	275(125-350)
Haemoglobin, g/L	144(130-175)	130(115-150)	131(120-140)
C-response protein, mg/L	5.63(0-10)	<0.5(0-10)	0.52(0-10)