



Since January 2020 Elsevier has created a COVID-19 resource centre with free information in English and Mandarin on the novel coronavirus COVID-19. The COVID-19 resource centre is hosted on Elsevier Connect, the company's public news and information website.

Elsevier hereby grants permission to make all its COVID-19-related research that is available on the COVID-19 resource centre - including this research content - immediately available in PubMed Central and other publicly funded repositories, such as the WHO COVID database with rights for unrestricted research re-use and analyses in any form or by any means with acknowledgement of the original source. These permissions are granted for free by Elsevier for as long as the COVID-19 resource centre remains active.



Contents lists available at ScienceDirect

Journal of Traditional Chinese Medical Sciences

journal homepage: [www.elsevier.com/locate/jtcms](http://www.elsevier.com/locate/jtcms)

# Positive SARS-Cov-2 test in a woman with COVID-19 at 22 days after hospital discharge: A case report

Anming Luo

Xinzhou Traditional Chinese Medicine Hospital, Wuhan, 430400, China

## ARTICLE INFO

### Article history:

Received 29 March 2020

Received in revised form

5 April 2020

Accepted 5 April 2020

Available online 7 April 2020

### Keywords:

Coronavirus

Pneumonia

COVID-19

Nucleic acid test

Throat swab

## ABSTRACT

**Background:** In a few discharged patients with coronavirus disease 2019 (COVID-19), the nucleic acid test shows positive results again. Whether this is due to relapse of the disease, reinfection by the virus, or a false-positive result at hospital discharge is worth exploring.

**Case presentation:** A woman with COVID-19 was discharged from the hospital after integrative treatment with traditional Chinese and Western medicine because she met the discharge standards. However, she obtained positive results on a nucleic acid test 22 days later.

**Conclusion:** Based on this positive test result in a discharged patient with COVID-19, anal tests and coronavirus antibody tests should be combined with throat swab tests to further develop the diagnosis and discharge standards for patients with COVID-19.

© 2020 Beijing University of Chinese Medicine. Production and hosting by Elsevier B.V. This is an open access article under the CC BY-NC-ND license (<http://creativecommons.org/licenses/by-nc-nd/4.0/>).

## Introduction

Coronavirus disease 2019 (COVID-19) is currently spreading throughout the world. During this battle against COVID-19, China has adopted the method of integrative traditional Chinese and Western medicine and has effectively controlled the epidemic situation in China.<sup>1,2</sup> Patients with COVID-19 who were discharged from the hospital were asked to collect nasopharyngeal/throat swabs for nucleic acid testing again after a certain time, and a few of them obtained positive test results.<sup>3,4</sup> This is a problem worthy of attention, and it is also a hot research topic in the prevention and treatment of COVID-19. The present report describes a woman with COVID-19 who was discharged from the hospital after treatment because she met the discharge standards but obtained positive results on a nucleic acid test 22 days later.

## Case presentation

A 58-year woman living on Wangji Street, Xinzhou District, Wuhan City (China) had a history of close contact with patients with confirmed COVID-19. Since 25 January 2020, she had experienced a fever (38 °C), a cough with production of thick white

sputum and chest pain, fatigue, dizziness, and a poor appetite; however, she had no dyspnea, hemoptysis, or vomiting. On 31 January, she underwent a chest computed tomography (CT) scan at the Xinzhou People's Hospital (Wuhan, China), which showed bilateral patchy lung shadows (Fig. 1). Additionally, a nucleic acid test performed on a throat swab specimen showed a positive result (the throat swab specimen was sent to Wuhan Huada Medical Laboratory (Wuhan, China) for testing in a biosafety transport box; sampling code 20S6721844). She was diagnosed with COVID-19 and admitted to our hospital (Xinzhou Traditional Chinese Medicine Hospital) on 1 February 2020. Upon admission, laboratory examination showed a platelet count of  $402 \times 10^9/L$  (reference range,  $100\text{--}300 \times 10^9/L$ ), erythrocyte sedimentation rate of 34 mm/h ( $0\text{--}15$  mm/h), uric acid concentration of  $414.50 \mu\text{mol/L}$  ( $142\text{--}339 \mu\text{mol/L}$ ), procalcitonin concentration of  $<0.02$  ( $0.00\text{--}0.05$  ng/mL), alanine aminotransferase concentration of 15 U/L ( $0\text{--}38$  U/L), aspartate aminotransferase concentration of 18.2 U/L ( $0\text{--}38$  U/L), total protein concentration of 57.9 g/L ( $62\text{--}85$  g/L), and globulin concentration of 21.2 g/L ( $25\text{--}45$  g/L). The patient's husband had died of COVID-19 on 26 January 2020. Her daughter had developed COVID-19 while caring for her and her husband but subsequently recovered. The patient lived together with her son, daughter-in-law, grandson, and granddaughter; none of them had symptoms such as cough or fever, and their nucleic acid tests showed negative results. She had undergone thyroid cancer resection in February 2018 and had since taken levothyroxine

E-mail address: [3108494998@qq.com](mailto:3108494998@qq.com).

Peer review under responsibility of Beijing University of Chinese Medicine.



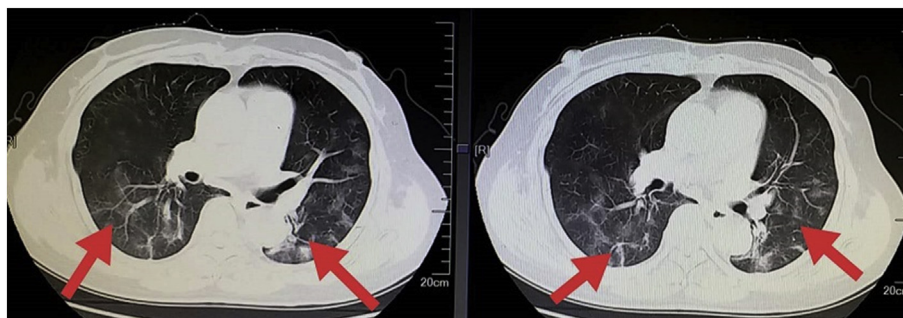

**Fig. 1.** Chest computed tomography scan of the patient on 31 January 2020. The red arrows indicate bilateral ground-glass opacities and patchy lung shadows accompanied with partial consolidation.

tablets intermittently.

After admission to our hospital, the patient was treated with integrative traditional Chinese and Western medicine for the first 5 days; she was mainly treated with traditional Chinese medicine (TCM) thereafter. Based on her symptoms, including fever, cough, white sticky sputum, chest pain, fatigue, dry and bitter mouth with the desire for hot drinks, and dark red tongue with a thin, yellow, and greasy coating (her pulse was not evaluated because of the need to wear multiple layers of gloves), she was diagnosed with deficiency of qi and yin and dampness and phlegm obstructed in the middle. Thus, she was prescribed: Dang Shen (*Codonopsis pilosula* (Franch.) Nannf.) 15 g, Xing Ren (*Prunus armeniaca* L. var *ansu* Maxim.) 9 g, Su Zi (*Perilla frutescens* (L.) Britt.) 9 g, Yu Zhu (*Polygonatum odoratum* (Mill.) Druce) 9 g, Tian Hua Fen (*Trichosanthes kirilowii* Maxim.) 9 g, Bai He (*Lilium lancifolium* Thunb.) 15 g, Chen Pi (*Citrus reticulata* Blanco) 9 g, Qing Ban Xia (*Pinellia ternata* (Thunb.) Breit.) 9 g, Huang Lian (*Coptis chinensis* Franch.) 3 g, Huang Qin (*Scutellaria baicalensis* Georgi) 9 g, Pao Jiang (*Zingiber officinalis* (Willd.) Rosc.) 9 g, Zhi Gan Cao (*Glycyrrhiza uralensis* Fisch.) 9 g, Wu Mei (*Prunus mume* (Sieb.) Sieb. & Zucc.) 9 g, Hei Dou (*Glycine max* (L.) Merr.) 15 g, Du Zhong (*Eucommia ulmoides* Oliv.) 15 g, Xu Duan (*Dipsacus asperoides* C.Y. Cheng & T.M. Ai) 15 g, Dan Shen (*Salvia miltiorrhiza* Bge.) 15 g, San Qi (*Panax notoginseng* (Burk.) F.H. Chen) 6 g, and Wu Wei Zi (*Schisandra chinensis* (Turcz.) Baill.) 9 g. These ingredients were boiled in water to 400 mL and taken after a meal each morning and evening throughout the whole hospitalization. Additionally, she took Lianhua Qingwen capsules (two capsules three times a day after meals for 4 days), Bailing capsules (four capsules three times a day after meals throughout the whole hospitalization), and oseltamivir phosphate tablets (75 mg twice daily for 5 days).

On 8 February, her symptoms were significantly improved, and she had no fever, cough, chest pain, or fatigue. Compared with the most recent chest CT scan on 4 February (Fig. 2), the chest CT scan performed on 8 February showed further absorption of the multiple lung lesions (Fig. 3). On 11 and 13 February, she underwent two nucleic acid tests by throat swabs and obtained negative results for both. A blood analysis on 13 February showed a white blood cell count of  $5.58 \times 10^9/L$ , red blood cell count of  $3.88 \times 10^{12}/L$ , hemoglobin concentration of 117.00 g/L, lymphocyte absolute count of  $1.67 \times 10^9/L$ , and erythrocyte sedimentation rate of 10 mm/h. Having reached the discharge standards set by the Diagnosis and Treatment Protocol for COVID-19 (Trial version 5),<sup>5</sup> the patient was discharged from our hospital on 15 February and was required to be quarantined at home for 2 weeks, separated with her son, who was also at home. She was prescribed two boxes of Bailing capsules.

#### Follow-up after hospital discharge

On 28 February at Wangji's centralized quarantine site, the

patient's throat swab tested negative for nucleic acid. On 8 March, she was asked to visit the hospital to recheck the nucleic acid test, and a positive result was obtained. Therefore, she was readmitted to our hospital. Her son was asked to undergo a nucleic acid test and chest CT scan on 9 March; the test showed a negative result, no abnormality was detected in the lungs, and he had no symptoms such as fever, cough, or fatigue.

On 10 March, the patient's chest CT scan indicated almost complete absorption of the ground-glass opacities (Fig. 4). On 11 March, blood was collected from the patient's finger for a coronavirus antibody test (detection kit provided by PerGrande, Beijing, China), and the result was positive. The nucleic acid test on the throat swab also showed a positive result. Consecutive nucleic acid tests on throat swabs on 13 and 15 March were negative. She exhibited only throat itching and a mild cough with no other symptoms. To restore the normal medical order of designated hospitals as soon as possible, several patients, including our patient, were transferred to Huoshenshan Hospital (Wuhan, China) on 16 March. This was a specialized hospital for the centralized treatment of COVID-19.

The patient's condition was tracked via WeChat and telephone with her attending doctor at Huoshenshan Hospital (Wuhan); the patient had almost no symptoms of discomfort. On 17 March, a nucleic acid test on a throat swab showed a positive result (same sampling code and testing unit as previously mentioned). The new coronavirus antibody immunoglobulin (Ig)M level was 91.29 (reference value, <10), and the IgG level was 203.85 (reference value, <10). A modified Yupingfeng powder was prescribed: Bai Zhu (*Atractylodes macrocephala* Koidz.) 10 g, Fang Feng (*Saposhnikovia divaricata* (Turcz.) Schischk.) 10 g, Jin Yin Hua (*Lonicera japonica* Thunb.) 10 g, Huo Xiang (*Pogostemon cablin* (Blanco) Benth.) 10 g, Pei Lan (*Eupatorium fortunei* Turcz.) 10 g, Chen Pi (*C. reticulata* Blanco) 10 g, Huang Qi (*Astragalus membranaceus* (Fisch.) Bge. var. *mongholicus* (Bge.) Hsiao) 10 g, and Cang Zhu (*Atractylodes lancea* (Thunb.) DC) 10 g twice daily for 6 days. Additionally, two arbidol hydrochloride tablets (0.2 g) were prescribed three times a day for 5 days. During treatment, a nucleic acid test on a throat swab showed a positive result on 20 March. On 24 March, she was transfused with 400 mL of plasma from a patient who had recovered from COVID-19. On 27 March, the new coronavirus IgM level was 56.47 (reference value, <10) and the IgG level was 79.42 (reference value, <10).

#### Discussion

In this patient with COVID-19, a positive nucleic acid test result on a throat swab was obtained 22 days after discharge from the hospital. Whether this occurred because of recurrence of the disease, re-infection by the virus, or a false-positive result at discharge is worth further discussion.



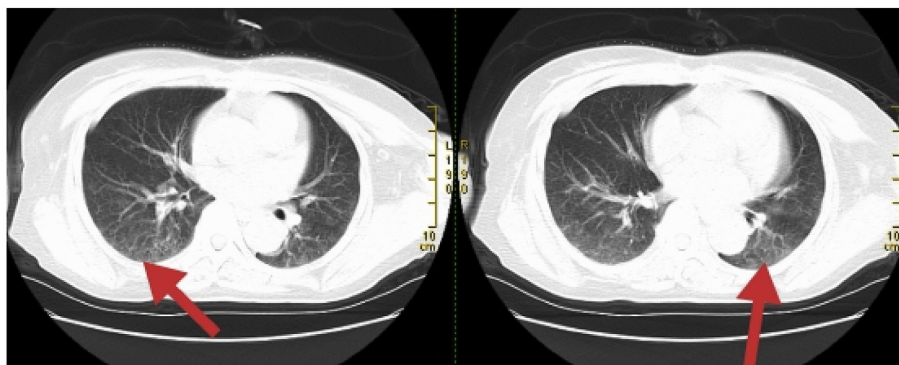

**Fig. 2.** Chest computed tomography scan of the patient on 4 February 2020. The red arrows indicate ground-glass opacities in the bilateral lower lung fields.



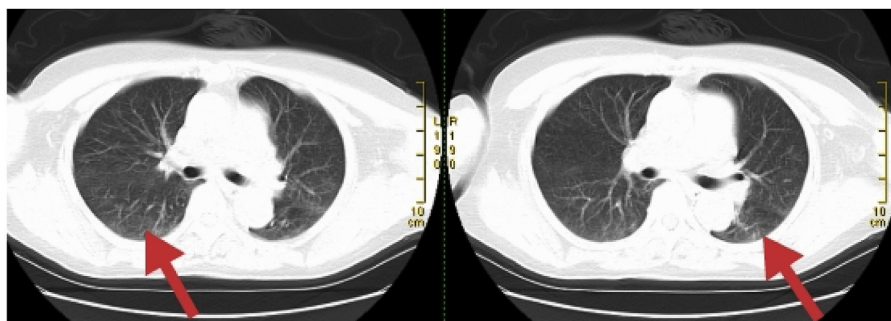

**Fig. 3.** Chest computed tomography scan of the patient on 8 February. The red arrows indicate absorption of the ground-glass opacities in the bilateral lower lung fields.



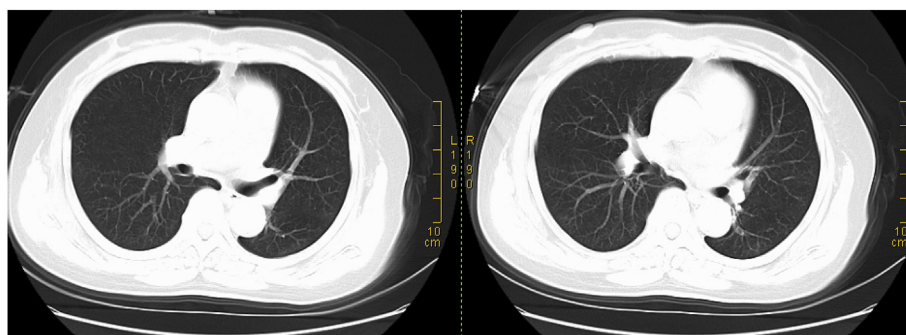

**Fig. 4.** Chest computed tomography of patient on March 10 with almost complete absorption of ground-glass opacities.

After readmission, the patient had no discomfort except for throat itching and a cough; however, these symptoms were milder than before her first discharge from the hospital. The CT scan showed improvement as evidenced by absorption of the lung opacities. Additionally, the blood tests results were normal. These findings indicate that the patient's positive nucleic acid test result after hospital discharge was not likely due to relapse; instead, it was more likely due to incomplete clearance of the virus. The nucleic acid test results on the patient's throat swabs were alternately negative and positive, which may be related to factors such as the sensitivity of nucleic acid testing or insufficient virus collection in throat swabs.

The patient's nucleic acid test result on her throat swab was still positive more than 1 month (17 March) after her first discharge from the hospital (15 February), which may have been related to her thyroid cancer surgery in February 2018 and intermittent

treatment with levothyroxine tablets. The virus was likely more slowly removed because of her impaired autoimmunity. Additionally, whether the use of levothyroxine can cause false-positive results is unclear.

COVID-19 obviously injures the patient's lung, and in TCM, the throat is the portal to the lungs. Therefore, throughout the entire respiratory tract with the exception of the lungs, coronavirus accumulates primarily in the throat; this is why many patients with COVID-19 in clinical practice have been found to have coughs caused by throat itching. However, a simple chest radiograph or throat swab nucleic acid test is not enough to determine whether the virus has been completely removed. The throat swab test results cannot truly reflect the amount of virus present in the throat and the lungs. During treatment, the virus may be controlled and significantly reduced or removed from the upper respiratory tract; however, this does not mean that the virus in the lower respiratory



**Table 1**

List of tests performed over time.

Testing time	Tested content	Sampling site	Testing organization	Positive/negative
31 January, 2020	Nucleic acid test from throat swab	Xinzhou People's Hospital	Wuhan Huada Medical Laboratory	Positive
11 February, 2020	Nucleic acid test from throat swab	Xinzhou Traditional Chinese Medicine Hospital	Wuhan Huada Medical Laboratory	Negative
13 February, 2020	Nucleic acid test from throat swab	Xinzhou Traditional Chinese Medicine Hospital	Wuhan Huada Medical Laboratory	Negative
28 February, 2020	Nucleic acid test from throat swab	Wang Ji's centralized quarantine site	Wuhan Huada Medical Laboratory	Negative
8 March, 2020	Nucleic acid test from throat swab	Xinzhou Traditional Chinese Medicine Hospital	Wuhan Huada Medical Laboratory	Positive
11 March, 2020	Coronavirus antibody test from fingertip blood	Xinzhou Traditional Chinese Medicine Hospital	Clinical laboratory, Xinzhou Traditional Chinese Medicine Hospital	Positive
11 March, 2020	Nucleic acid test from throat swab	Xinzhou Traditional Chinese Medicine Hospital	Wuhan Huada Medical Laboratory	Positive
13 March, 2020	Nucleic acid test from throat swab	Xinzhou Traditional Chinese Medicine Hospital	Wuhan Huada Medical Laboratory	Negative
15 March, 2020	Nucleic acid test from throat swab	Xinzhou Traditional Chinese Medicine Hospital	Wuhan Huada Medical Laboratory	Negative
17 March, 2020	Nucleic acid test from throat swab	Huoshenshan Hospital	Wuhan Huada Medical Laboratory	Positive
17 March, 2020	Coronavirus antibody test from venous blood	Huoshenshan Hospital	Clinical laboratory, Huoshenshan Hospital	Positive (IgG: 203.85; IgM: 91.29)
20 March, 2020	Nucleic acid test from throat swab	Huoshenshan Hospital	Wuhan Huada Medical Laboratory	Positive
27 March, 2020	Coronavirus antibody test from venous blood	Huoshenshan Hospital	Clinical laboratory, Huoshenshan Hospital	Positive (IgG: 79.42; IgM: 56.47)

**Abbreviations:** IgG: immunoglobulin G; IgM: immunoglobulin M.

tract has also been completely removed, but only that it cannot be detected through throat swab tests. Similarly, the coronavirus may affect the heart, liver, spleen, and kidney.<sup>6–10</sup> If underlying diseases affecting any of these five viscera are present, virus removal will be more difficult.

Judging the condition of the lungs from the throat swab is in accordance with the TCM theory that the throat is the portal to the lungs. Similarly, because the lung corresponds to the large intestine in TCM theory, it seems that an anal test should also be added to the diagnostic and cure criteria for COVID-19.

To avoid false-negative and false-positive results, coronavirus antibody tests should also be performed. Antibodies can be used to determine whether coronavirus IgM and IgG antibodies are present in the body. IgG is a protective antibody that is produced 2 weeks after infection with the virus. Its production continues for a long time, and the antibody may be carried for life; its presence indicates infection with the virus. A higher IgG value indicates a higher amount of antibodies in the patient and stronger resistance to the virus. When both IgM and IgG are negative, no infection is present or no antibodies have been produced; when both are positive, the patient has recently been infected and viruses are present in the body. When IgM is negative and IgG is positive, the patient has produced antibodies, is within the rehabilitation period, and is very safe.

When our patient was first discharged from the hospital, the negative nucleic acid test result might have been false-negative. The virus might have been controlled at a low level, making it difficult to collect from the throat. Before the protective antibodies were produced, the discontinuation of treatment may have contributed to a comeback of the virus. The positive result of the nucleic acid test on the throat swab on 8 March basically ruled out the false-positive result, as assisted by the results of two nucleic acid tests from throat swabs on 17 and 20 March and viral antibody tests on 17 March (Table 1). Instead of resurgence, the virus was in fact still present. According to the explanation of positive test results in recovered patients with COVID-19 by academician Lanjuan Li in an interview, a small amount of residual virus remained in the

deep regions of the lung, suggesting that TCM care such as Chinese herbal decoction, acupuncture and moxibustion, and Chinese Tuina massage during the rehabilitation period is also important.

Our patient was first discharged from the hospital according to the discharge standards at that time; these standards were based on consecutive negative nucleic acid test results together with remarkable alleviation of respiratory symptoms, a decrease in body temperature, and improvement of chest CT results. The throat swab test is convenient and therefore very common. However, an anal test and virus antibody test should be considered in future because such tests may help to rule out positive cases among discharged patients. In particular, if IgM is negative and IgG is positive in a discharged patient with COVID-19, then protective antibodies have been produced and centralized isolation is not needed; this may greatly reduce medical costs.

## Funding

This report did not receive any specific grant from funding agencies in the public, commercial, or not-for-profit sectors.

## Declaration of competing interest

None declared.

## CRediT authorship contribution statement

**Anming Luo:** Conceptualization, data curation, formal analysis, investigation, and writing – original draft.

## Acknowledgment

I am grateful to attending physician Guoheng Zhang (Huoshenshan Hospital, Wuhan, China) for his contribution, and associate chief physician Xianwu Jiang (Xinzhou People's Hospital, Wuhan, China) for providing his patient's diagnostic data on 31 January, 2020. The patient gave consent for publication of her text messages.

## References

1. World Health Organization. Coronavirus disease 2019 (COVID-19) situation report-50. [https://www.who.int/docs/default-source/coronaviruse/situation-reports/20200310-sitrep-50-covid-19.pdf?sfvrsn=55e904fb\\_2](https://www.who.int/docs/default-source/coronaviruse/situation-reports/20200310-sitrep-50-covid-19.pdf?sfvrsn=55e904fb_2). Accessed on March 11, 2020.
2. The State Council Information Office. The State Council Information Office held a press conference on the progress of the prevention and treatment of the COVID-19. [http://www.gov.cn/xinwen/2020-03/06/content\\_5488021.htm](http://www.gov.cn/xinwen/2020-03/06/content_5488021.htm). Accessed on March 6, 2020 [Chinese].
3. Zhou L, Liu K, Liu GH. Analysis and treatment strategies of “relapse” in patients with COVID-19 after discharge. *Chin J Tuberc Respir Dis*. 2020. <https://doi.org/10.3760/cma.j.cn112147-20200229-00219> [Chinese].
4. Lan L, Xu D, Ye GM, et al. Positive RT-PCR test results in patients recovered from COVID-19. *J Am Med Assoc*. 2020. <https://doi.org/10.1001/jama.2020.2783>.
5. The General Office of National Health Commission, and Office of National Administration of Traditional Chinese Medicine. The diagnosis and treatment Protocol for COVID-19 (trial five, revision). [http://www.gov.cn/zhengce/zhengceku/2020-02/09/content\\_5476407.htm](http://www.gov.cn/zhengce/zhengceku/2020-02/09/content_5476407.htm). Accessed on March 27, 2020 [Chinese].
6. Shi HS, Han XY, Jiang NC, et al. Radiological findings from 81 patients with COVID-19 pneumonia in Wuhan, China: a descriptive study. *Lancet Infect Dis*. 2020;20(4):425–434.
7. Zhang C, Shi L, Wang FS. Liver injury in COVID-19: management and challenges. *Lancet Gastroenterol Hepatol*. 2020. [https://doi.org/10.1016/S2468-1253\(20\)30057-1](https://doi.org/10.1016/S2468-1253(20)30057-1).
8. Fan ZY, Chen LP, Li J, et al. Clinical features of COVID-19 related liver damage. <https://dx.doi.org/10.1101/2020.02.26.20026971>; 2020.
9. Zheng YY, Ma YT, Zhang JY, Xie X. COVID-19 and the cardiovascular system. *Nat Rev Cardiol*. 2020. <https://doi.org/10.1038/s41569-020-0360-5>.
10. Wang TB, Du Z, Zhu FX, et al. Comorbidities and multi-organ injuries in the treatment of COVID-19. *Lancet*. 2020;395(10228):e52.