supplementary material:

Histopathological examination was performed on tissue sections from immunized rats. The shown below are part pictures of tissue sections from rats immunized with Ad-S_N subcutaneously (s.c. group) or intranasally (i.n. group).



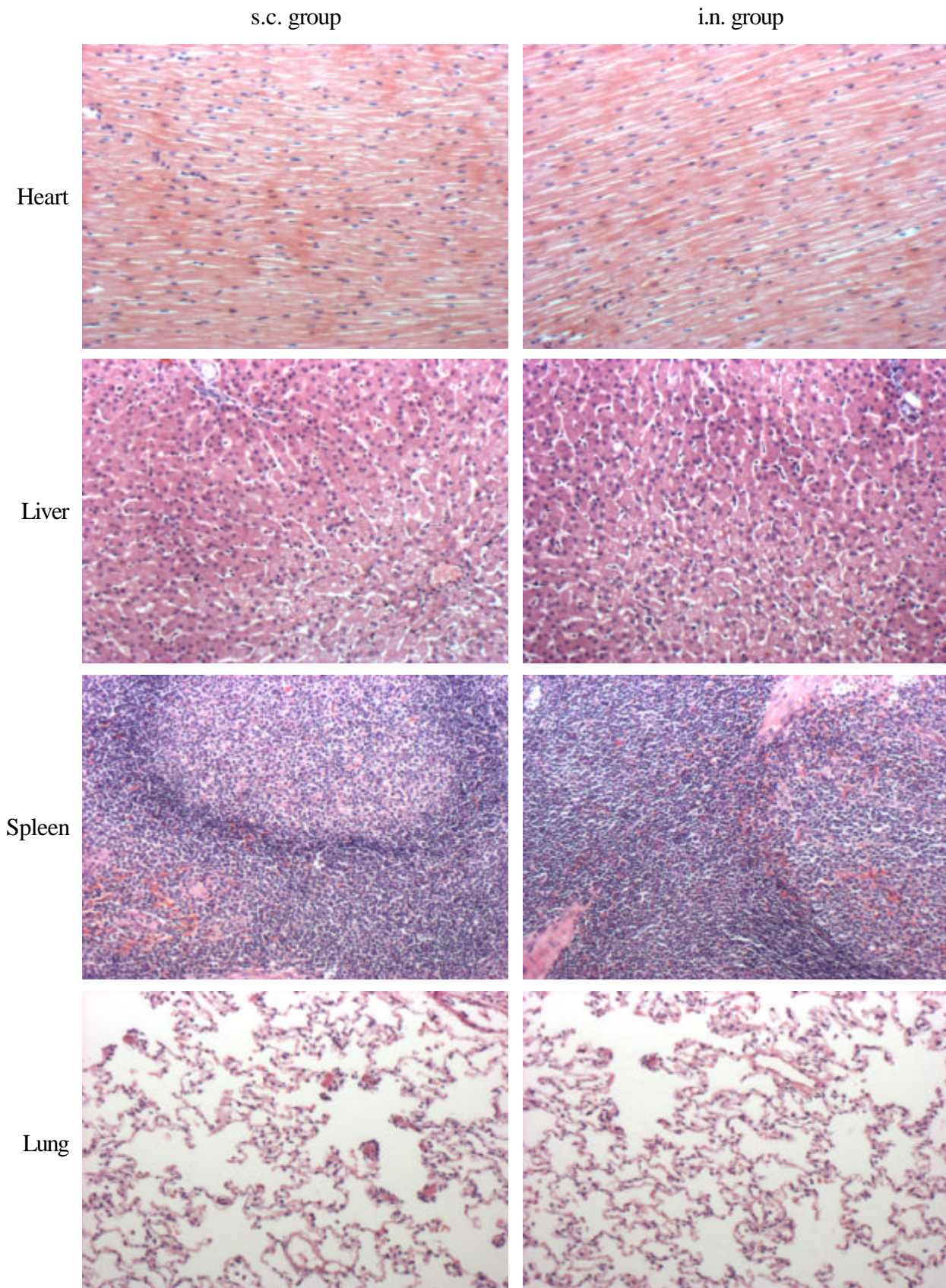

s.c. group

i.n. group

Kidney



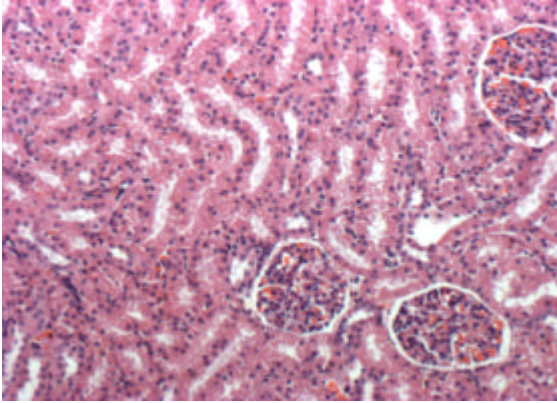

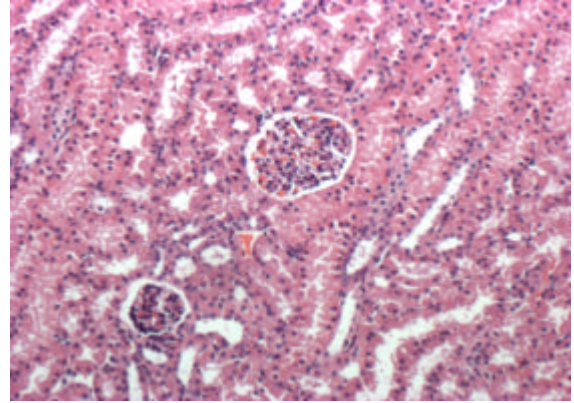

Brain



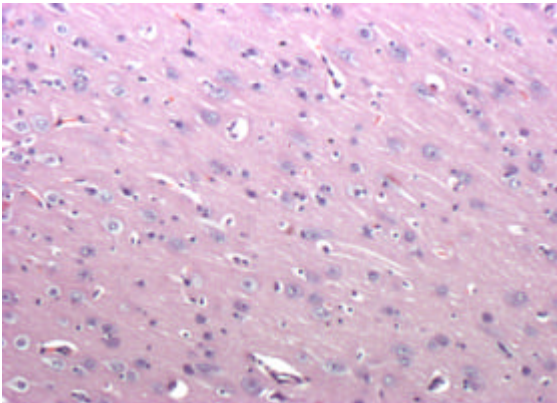

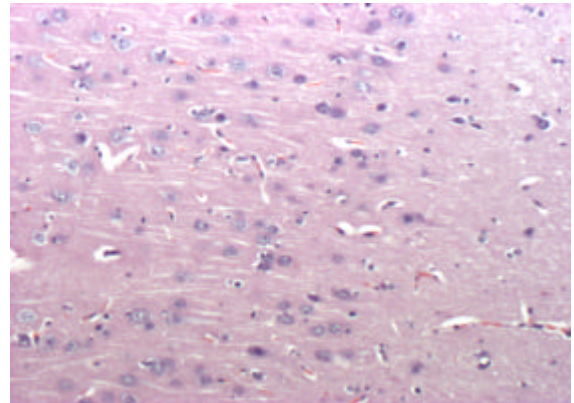

Colon



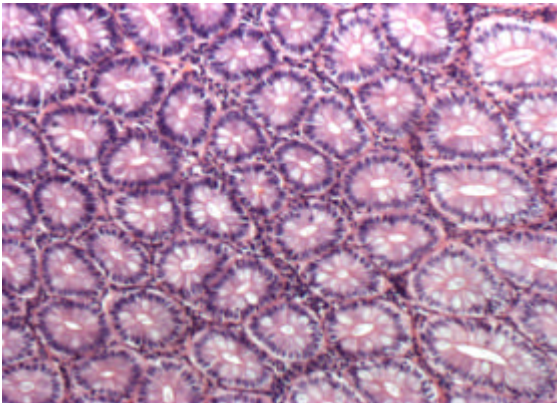

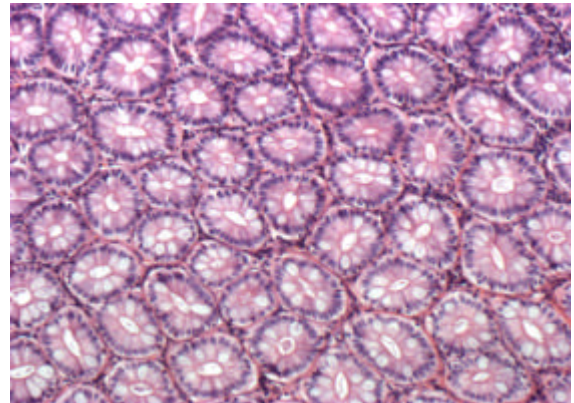

Stomach

