

Clinical and Radiological Aspects of Cough-induced Rib Fractures: A Case Report

Lucas S. Bezerra ¹, Gabrielle S. Barbosa da Silva ², Marcelo Antônio O. Santos-Veloso ³, Mairton Amora Pinheiro Bosford ⁴, Ana Rita Marinho Ribeiro Carvalho ⁵

1. Miscellaneous, Maurício de Nassau University, Recife, BRA 2. Internal Medicine, Hospital Dos Servidores Do Estado De Pernambuco, Recife, BRA 3. Internal Medicine, Hospital dos Servidores do Estado, Recife, BRA 4. Internal Medicine Residency, Hospital dos Servidores do Estado, Recife, BRA 5. Radiology, Hospital Da Restauração, Recife, BRA

Corresponding author: Ana Rita Marinho Ribeiro Carvalho, anaritamrcarvalho@gmail.com

Abstract

Cough-induced rib fracture is a very rare condition, with a few cases described in the medical literature. This case report describes the case of a 77-year-old male patient with a history of chronic obstructive pulmonary disease (COPD) who presented with left eighth and ninth rib fractures after severe cough secondary to upper respiratory tract infection. The patient had a good clinical outcome, followed by conservative management. Conservative treatment is the first-choice approach in cases of daily activities limiting symptoms or complications. Cough-induced rib fracture should be remembered as a possible diagnosis, as diagnostic delays increase the risk of complications.

Categories: Cardiac/Thoracic/Vascular Surgery, Internal Medicine, Radiology

Keywords: cough, rib fracture, spontaneous fracture

Introduction

Cough is a physiological defense mechanism that protects the respiratory tract by clearing bronchial secretions and from foreign bodies. Nevertheless, cough has already been described to be associated with conditions such as urinary incontinence, syncope, pneumothorax, hernia, and rib fractures [1]. The most common etiology of costal fracture is blunt thoracic injury, whereas cough is an unusual cause [2-3].

This paper aims to report a case of a 77-year-old male presenting with left eighth and ninth rib fractures due to intense cough.

Case Presentation

A 77-year-old male presented to an ED complaining of productive cough, respiratory discomfort, and flu-like symptom for two weeks. A diagnosis of acute viral respiratory tract infection was done, and he was discharged with a prescription for nonsteroidal anti-inflammatory and decongestant.

The patient returned, one week after, complaining of the same symptoms and a new-onset severe abdominal pain. The pain was constant, intense (10/10), nonspecific, localized in the right upper quadrant, and not relieved with analgesic use. Moreover, there was no fever, rash, vomiting, or diarrhea. The patient was obese and had a history of arterial hypertension and chronic obstructive pulmonary disease (COPD). He denied any recent trauma.

Received 10/17/2019

Review began 12/10/2019

Review ended 01/31/2020

Published 02/01/2020

© Copyright 2020

Bezerra et al. This is an open access article distributed under the terms of the Creative Commons Attribution License CC-BY 3.0., which permits unrestricted use, distribution, and reproduction in any medium, provided the original author and source are credited.

How to cite this article

Bezerra L S, Barbosa Da Silva G S, Santos-Veloso M O, et al. (February 01, 2020) Clinical and Radiological Aspects of Cough-induced Rib Fractures: A Case Report. Cureus 12(2): e6840. DOI 10.7759/cureus.6840

His clinical examination revealed reduced air entry at the left lung base, an abnormal swelling on the left hypochondriac region, and a hard, painful, palpable mass lying immediately under, which was more prominent during inspiration.

Laboratory studies revealed a mild leukocytosis (11.8×10^3 leukocytes/mm³) without left shift. The chest X-ray posteroanterior view showed an oval well-defined hypodensity in the left lower zone (Figure 1).

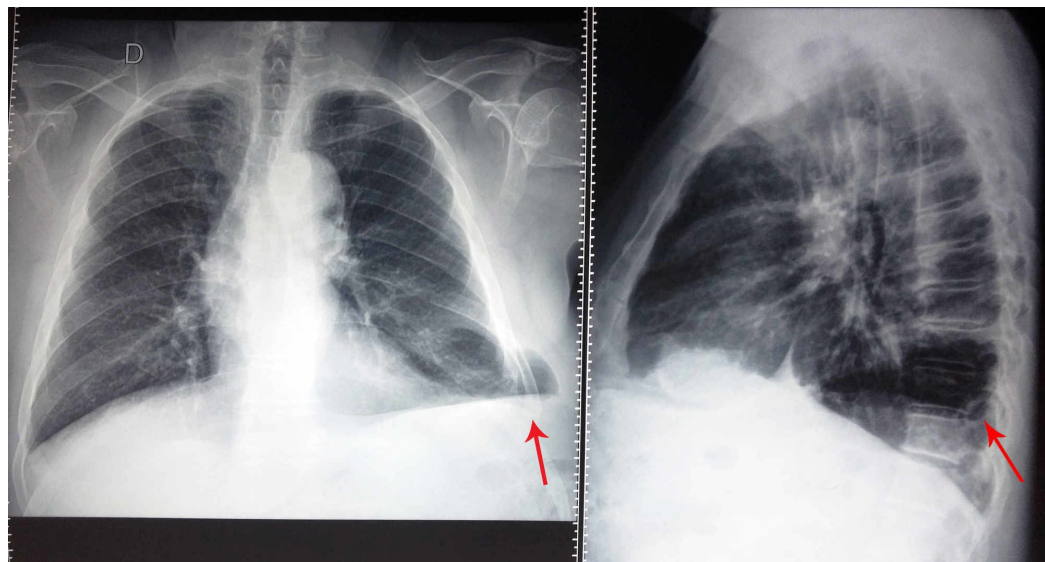

FIGURE 1: Chest X-ray posteroanterior (A) and lateral (B) view.

The red arrow points an oval well-defined hypodensity in the left lower zone.

Due to the physical examination and X-ray findings, a thorax CT scan was performed and it revealed left eighth and ninth rib fractures, minimal pleural effusion on left hemithorax, ground-glass opacities, and atelectasis opacities in the lower left lobe (Figure 2).

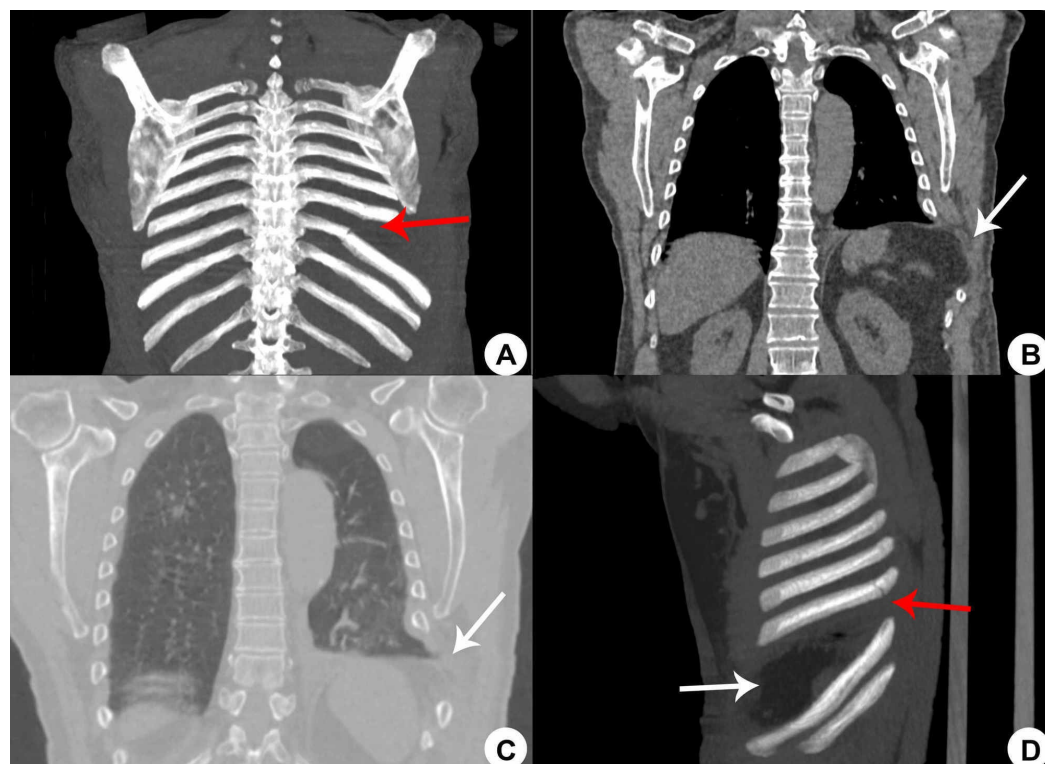

FIGURE 2: Computed axial tomographical image of the thorax.

(A) Coronal reconstruction image showing ninth arch fracture and inferior rib dislocation. (B and C) Coronal view showing eighth intercostal space enlargement, herniation of abdominal fat into the chest wall. (D) Sagittal reconstruction showing eighth arch fracture (red arrow), inferior rib dislocation and eighth intercostal space enlargement (white arrow).

Blood calcium measurements, serum protein electrophoresis, and other relevant studies performed to rule out secondary etiologies of pathological rib fracture were unchanged. Our thoracic surgical team adopted conservative treatment and the patient was discharged after pain control and supportive measures.

Discussion

Cough-induced rib fracture usually is related to recurrent mechanical stress to the ribs, when the cough force is greater than the elastic limits of the ribs, which causes a fracture over the most vulnerable location [1].

Some conditions have been described as risk factors for cough-induced rib fractures, such as COPD, osteoporosis, rheumatic arthritis, and chronic corticosteroids use [2, 4-5]. In the case series reported by Mary Parks et al., 66.7% of the patients had also a history of COPD and all of them had smoking history [4-5].

In most patients, the fracture is solitary (64.3%), and Sano et al. described the right side as the most common location (57%), especially the right tenth rib (42.8%). In our case, both fractured ribs were on the left side [4].

Manual workers whose jobs involved lifting heavy weight seem to be at more risk for costal arch fracture [5]. Our patient was a retired policeman without history of weightlifting.

Conservative treatment is the first-choice approach. In cases of daily activities limiting symptoms (e.g. pain, dyspnea) or complications, such as pulmonary herniation, pneumothorax or diaphragmatic laceration, the surgical approach should be considered, as thromboembolic events are the post-operative main complication [1-2, 5].

Conclusions

Costal arch fractures in patients without trauma history or associated bone-disease may be missed at physical examination and plain radiography. Diagnostic delays increase the risk of complications, such as refractory pain, herniation, and organ rupture. Cough-induced rib fracture should be remembered as a possible diagnosis in patients with persistent cough and new-onset thoracic pain.

Additional Information

Disclosures

Human subjects: Consent was obtained by all participants in this study. **Conflicts of interest:** In compliance with the ICMJE uniform disclosure form, all authors declare the following:

Payment/services info: All authors have declared that no financial support was received from any organization for the submitted work. **Financial relationships:** All authors have declared that they have no financial relationships at present or within the previous three years with any organizations that might have an interest in the submitted work. **Other relationships:** All authors have declared that there are no other relationships or activities that could appear to have influenced the submitted work.

Acknowledgements

We would like to thank the Chief of Staff Professor Maria das Neves Dantas da Silveira Barros (M.D., Ph.D.), and all the Hospital dos Servidores' Internal Medicine Staff, who contribute to the case elucidation and clinical conduction.

References

1. Sünnetçioğlu A, Baturb A: Cough-induced rib fracture: a case report . *Eastern J Med*. 2015, 20:254-255.
2. Katrancıoğlu O, Akkas Y, Arslan S, Sahin E: Spontaneous rib fractures . *Asian Cardiovasc Thorac Ann*. 2015, 23:701-703. [10.1177/0218492315586485](https://doi.org/10.1177/0218492315586485)
3. De Maeseneer M, De Mey J, Debaere C, Meysman M, Osteaux M: Rib fractures induced by coughing: an unusual cause of acute chest pain. *Am J Emerg Med*. 2000, 18:194-197. [10.1016/s0735-6757\(00\)90019-6](https://doi.org/10.1016/s0735-6757(00)90019-6)
4. Sano A, Tashiro K, Fukuda T: Cough-induced rib fractures . *Asian Cardiovasc Thorac Ann*. 2015, 23:958-960. [10.1177/0218492315596893](https://doi.org/10.1177/0218492315596893)
5. Mary Parks R, Jadoon M, Duffy J: Nontraumatic rupture of the costal margin: a single-center experience. *Asian Cardiovasc Thorac Ann*. 2019, 27:105-109. [10.1177/0218492318823367](https://doi.org/10.1177/0218492318823367)