

Cilium incarnatum externum



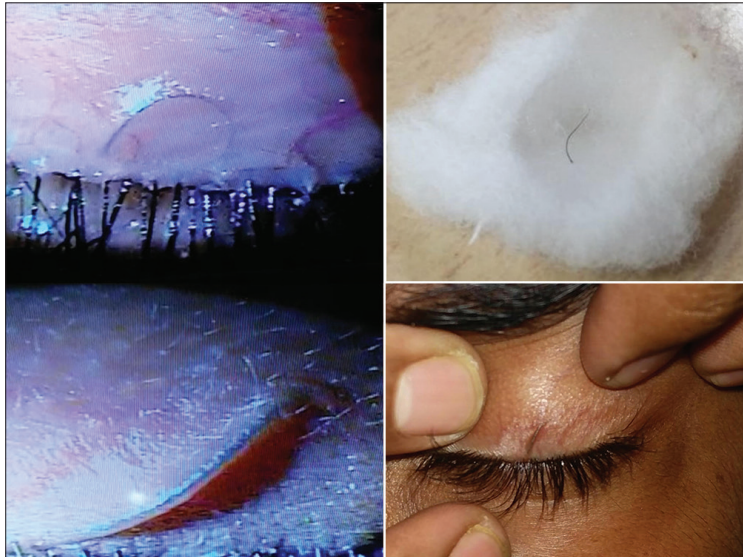

Figure 1: Upper row depicting the slit-lamp image of the condition, the other image is of the removed cilium. Lower row depicts slit-lamp and torch-light examination of another patient

Two patients presented with a complaint of cosmetic blemish over their left eyelid. On slit lamp, we found a completely subcutaneously erupting and coursing eyelash. As per the request of a patient, it was removed. The other patient was lost to follow up [Fig. 1].

The lash can grow either subconjunctivally (cilium incarnatum internum) or subcutaneously (cilium incarnatum externum)^[1] Etiological factors include local pathologies,^[2-4] heredity, and frequent rubbing of the eyelids.

It may be mistaken for a nodule or a comedo.^[3] Another complaint can be pricking on rubbing eyelids. Hardly any reports have been there after the one in 2017.^[5]

Declaration of patient consent

The authors certify that they have obtained all appropriate patient consent forms. In the form, the patients have given their consent for the images and other clinical information to be reported in the journal. The patients understand that their names and initials will not be published and due efforts will be made to conceal their identity, but anonymity cannot be guaranteed.

Financial support and sponsorship

Nil.

Conflicts of interest

There are no conflicts of interest.

Sushrut S Dongargaonkar, Surendra P Wadgaonkar, Preeti A Patil, Suhas V Dongargaonkar¹, Vasudha S Dongargaonkar¹, Sanjay Waghmare

Department of Ophthalmology, ACPM Medical College, Dhule, Maharashtra, ¹Sakar Eye Hospital, Manmad, District Nasik, Maharashtra, India

Correspondence to: Dr. Sushrut S Dongargaonkar, Sakar Eye Hospital, Opposite Gurudwara, Datta Mandir Road, Manmad - 423 104, District Nasik, Maharashtra, India. E-mail: sushrutdongargaonkar@gmail.com

References

1. Duke-Elder S, editor. System of Ophthalmology. Vol. 13. St Louis: Mosby; 1974. p. 386.
2. Agarwala HS. Cilium inversum. Am J Ophthalmol 1963;55:648-9.
3. Bloch FJ. Minor anomalies in position of the eyelashes. Arch Ophthalmol 1947;37:772-4.
4. Herzog H. Pathologie der Cilien. Z Augenheilkd 1904;12:256.
5. Dewan T, Sharma C, Chawla H, Singhania R, Chatterjee A Digit J Ophthalmol. 2017 Feb 13;23:16-17.

This is an open access journal, and articles are distributed under the terms of the Creative Commons Attribution-NonCommercial-ShareAlike 4.0 License, which allows others to remix, tweak, and build upon the work non-commercially, as long as appropriate credit is given and the new creations are licensed under the identical terms.

Access this article online

Quick Response Code:



Website:

www.ijo.in

DOI:

10.4103/ijo.IJO_1437_19

Cite this article as: Dongargaonkar SS, Wadgaonkar SP, Patil PA, Dongargaonkar SV, Dongargaonkar VS, Waghmare S. Cilium incarnatum externum. Indian J Ophthalmol 2020;68:204.