

# Electrical Cardioversion for Wide Complex Tachycardia

Abhishek Roka <sup>1</sup>, Tej G. Stead <sup>2</sup>, Sidhartha R. Ramlatchan <sup>3</sup>, Jose A. Rubero <sup>1</sup>, Latha Ganti <sup>4</sup>

1. Emergency Medicine, University of Central Florida College of Medicine, Orlando, USA 2. Emergency Medicine, Brown University, Providence, USA 3. Emergency Medicine, Osceola Regional Medical Center, Ellicott City, USA 4. Emergency Medicine, Envision Physician Services, Orlando, USA

✉ **Corresponding author:** Tej G. Stead, tej\_stead@brown.edu

Disclosures can be found in Additional Information at the end of the article

---

## Abstract

We present a case of electrical cardioversion used to treat a hemodynamically unstable wide complex tachycardia (WCT). The patient returned to normal sinus rhythm after being cardioverted with 100 joules (J) on the first attempt. He was admitted to the hospital for cardiac evaluation and ultimately discharged home on flecainide and nebivolol after a negative cardiac workup.

---

**Categories:** Cardiology, Emergency Medicine

**Keywords:** cardioversion, electrical cardioversion, tachycardia, wide complex tachycardia

## Introduction

Cardioversion is a process used to restore an irregular heartbeat to its normal rhythm [1]. This can be done through electric shock (electrical cardioversion) or through drugs (pharmacologic cardioversion). Electrical cardioversion requires the use of a defibrillator, to deliver electricity to a patient's heart. Electrodes are connected to the machine and are placed on the chest of the patient [2-3]. This can be done either via adhesive patches placed on the anterior and either the lateral or posterior chest wall, or via physical paddles. The advantage of paddles is that additional physical force can be applied by the operator to deliver a more effective shock. The electric shock delivered by the defibrillator temporarily stops all electrical activity in the heart, allowing the organ to regain a normal rhythm moments later. The electricity can be delivered in either a monophasic or biphasic manner. Biphasic energy is preferable to monophasic because it can defibrillate more effectively at lower energy levels [4].

Electrical cardioversion can be either synchronized with the peak of the QRS complex (the highest point of the R-wave) or unsynchronized. Synchronized electrical cardioversion is used to treat hemodynamically unstable ventricular and supraventricular rhythms in patients who have a pulse, while unsynchronized cardioversion (defibrillation) is used to treat ventricular tachycardia or ventricular fibrillation without a pulse [5]. Hemodynamic instability is defined as having any of the following signs or symptoms: hypotension, altered mental status, acute congestive heart failure, chest pain, dyspnea, diaphoresis, and/or myocardial ischemia [3].

## Case Presentation

A 55-year-old male with a past medical history of paroxysmal atrial fibrillation, hypertension, hyperlipidemia, and gastritis, presented to our emergency department via ambulance with a chief complaint of lightheadedness, associated with nausea and vomiting. The patient reported feeling lightheaded two hours prior to arrival, along with nausea and three episodes of non-

Received 06/04/2019

Review began 06/21/2019

Review ended 07/06/2019

Published 07/19/2019

© Copyright 2019

Roka et al. This is an open access article distributed under the terms of the Creative Commons Attribution License CC-BY 3.0., which permits unrestricted use, distribution, and reproduction in any medium, provided the original author and source are credited.

### How to cite this article

Roka A, Stead T G, Ramlatchan S R, et al. (July 19, 2019) Electrical Cardioversion for Wide Complex Tachycardia. Cureus 11(7): e5174. DOI 10.7759/cureus.5174

bloody emesis. The patient underwent cardiac ablation one month prior for his paroxysmal atrial fibrillation. He denied chest pain, shortness of breath, abdominal pain, syncope, weakness, numbness, or tingling. He received 324 mg of aspirin en route. On physical exam, his heart rate was significantly elevated at 191 beats per minute, and he was hypotensive with a blood pressure of 61/57 mmHg. His pulse oximetry was 98% on room air, and he was afebrile.

The patient's electrocardiogram (EKG) showed wide complex tachycardia (WCT) (Figure 1). Since the patient was hypotensive, and therefore hemodynamically unstable, the decision was made to cardiovert the patient with informed consent. The patient was successfully cardioverted with 100 joules (J) of electricity on a biphasic device.



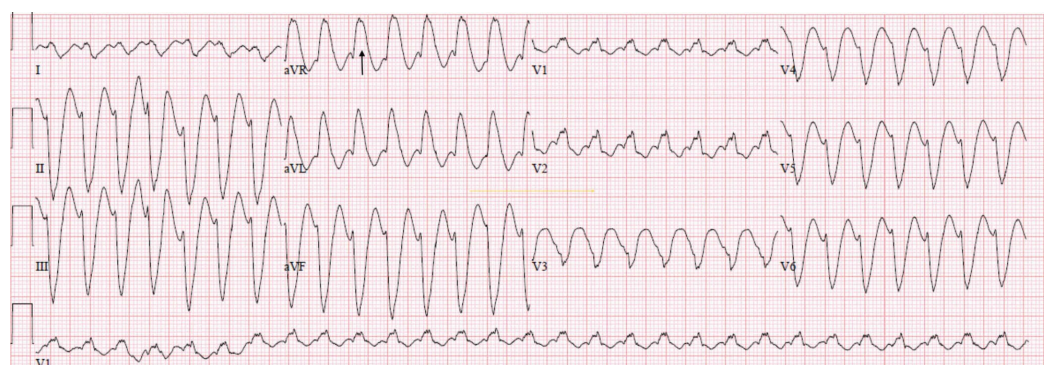

**FIGURE 1: Wide complex tachycardia prior to cardioversion; arrow shows wide QRS complex**

The patient's heart rate improved to 89 beats per minute following the cardioversion, and his blood pressure normalized (Figure 2). The patient was no longer lightheaded and nauseated. The patient's troponin came back at 0.01 ng/mL (normal), he did not have any electrolyte abnormalities or anemia. His thyroid-stimulating hormone level was also normal.



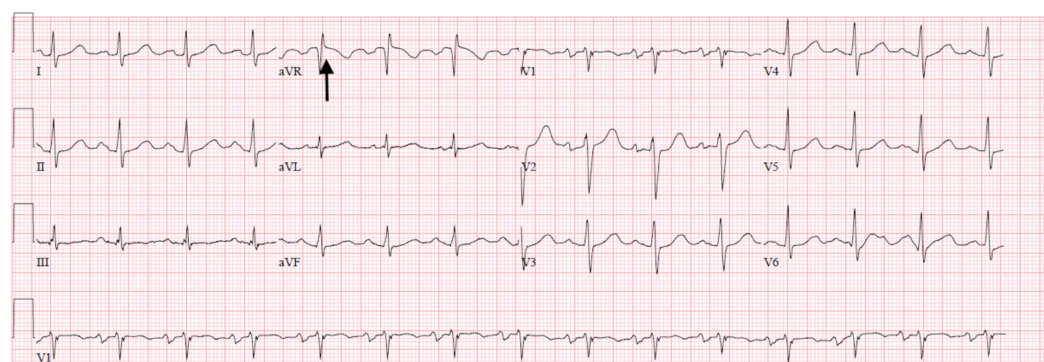

**FIGURE 2: Normal sinus rhythm after cardioversion; arrow shows narrow QRS complex**

The patient was admitted for cardiac workup, and started on flecainide and nebivolol (a beta1 selective blocker) by the cardiologist then discharged home. The patient remained in normal sinus rhythm throughout his hospital stay.

Discussion

Our patient presented with a WCT. Eighty percent of WCTs are due to ventricular tachycardia (VT) [5]. The second most common cause is supraventricular tachycardia (SVT) with abnormal atrioventricular conduction which accounts for 15%-20% of WCT cases. The abnormal atrioventricular conduction is due to SVT with aberrant conduction, seen as a widening of the QRS complex. SVT incorporates several rhythms including inappropriate sinus tachycardia, focal and multifocal atrial tachycardia, atrial flutter, junctional tachycardia, atrio-ventricular (AV) nodal reentrant tachycardia, and various other accessory pathway-mediated reentrant tachycardias. SVT with aberrancy refers to SVT in the presence of a bundle branch block (BBB), with right BBB being more common than left BBB.

It is often difficult to distinguish ventricular tachycardia from SVT with aberrancy [6]. Many algorithms exist for distinguishing these rhythms, based on the patient’s age, cardiac history, and the morphology of the QRS complexes. However, when the rhythm diagnosis is in question, resuscitative therapy should be directed toward ventricular tachycardia, as this is the more life-threatening rhythm [6].

Electrical cardioversion can be used to treat many types of tachyarrhythmias. Table 1 summarizes the American Heart Association recommendations for energy levels for each type of arrhythmia.

Arrhythmia	Energy on monophasic devices	Energy on biphasic devices
Atrial fibrillation	200 J	120-200 J
Atrial flutter	100 J	50-100 J
VT with a pulse	200 J	100 J
Ventricular fibrillation or pulseless VT	360 J	120-200 J

TABLE 1: American Heart Association recommendations for energy levels for each type of arrhythmia

VT= ventricular tachycardia, J=joules.

Cardioversion is successful in 95% of cases of ventricular tachycardia, regardless of the pathogenesis of the arrhythmia [7]. Though uncommon, cardioversion has possible complications. For example, some patients who require cardioversion have blood clots in their hearts, and electrical cardioversion has the ability to move these clots to other parts of the body [8]. Also, patients may experience additional heart rate irregularities after cardioversion [9]. Other rare complications include allergic reactions to drugs used for procedural sedation and burns or bruises from electrodes [10].

Conclusions

Cardioversion is a life-saving procedure that can restore an irregular heart rhythm causing hemodynamic instability back to a stable cardiac rhythm. Recognizing these cardiac arrhythmias and any associated hemodynamic instability is thus of paramount importance to ensure proper blood flow to the heart.

## Additional Information

### Disclosures

**Human subjects:** Consent was obtained by all participants in this study. **Conflicts of interest:**

In compliance with the ICMJE uniform disclosure form, all authors declare the following:

**Payment/services info:** All authors have declared that no financial support was received from any organization for the submitted work. **Financial relationships:** All authors have declared

that they have no financial relationships at present or within the previous three years with any organizations that might have an interest in the submitted work. **Other relationships:** All authors have declared that there are no other relationships or activities that could appear to have influenced the submitted work.

### Acknowledgements

This research was supported (in whole or in part) by HCA Healthcare and/or an HCA Healthcare affiliated entity. The views expressed in this publication represent those of the author(s) and do not necessarily represent the official views of HCA Healthcare or any of its affiliated entities.

## References

1. Synchronized electrical cardioversion. (2019). Accessed: June 13, 2019: <https://www.statpearls.com/kb/viewarticle/29803/>.
2. Link MS, Atkins DL, Passman RS, et al.: Electrical therapies: automated external defibrillators, defibrillation, cardioversion, and pacing. *Circulation*. 2010, 122:S706-S719. [10.1161/CIRCULATIONAHA.110.970954](https://doi.org/10.1161/CIRCULATIONAHA.110.970954)
3. Sucu M, Davutoglu V, Ozer O: Electrical cardioversion. *Ann Saudi Med*. 2009, 29:201-206.
4. van Alem AP, Chapman FW, Lank P, Hart AAM, Koster RW: A prospective, randomised and blinded comparison of first shock success of monophasic and biphasic waveforms in out-of-hospital cardiac arrest. *Resuscitation*. 2003, 58:17-24. [10.1016/S0300-9572\(03\)00106-0](https://doi.org/10.1016/S0300-9572(03)00106-0)
5. Trohman RG, Parrillo JE: Direct current cardioversion: indications, techniques, and recent advances. *Crit Care Med*. 2000, 28:170-173.
6. Brady WJ, Skiles J: Wide QRS complex tachycardia: ECG differential diagnosis. *Am J Emerg Med*. 1999, 17:376-381. [10.1016/S0735-6757\(99\)90091-8](https://doi.org/10.1016/S0735-6757(99)90091-8)
7. Verecke A: Current algorithms for the diagnosis of wide QRS complex tachycardias. *Curr Cardiol Rev*. 2014, 10:262-276. [10.2174/1573403X10666140514103309](https://doi.org/10.2174/1573403X10666140514103309)
8. Lown B: Defibrillation and cardioversion. *Cardiovasc Res*. 2002, 55:220-224. [10.1016/S0008-6363\(02\)00416-9](https://doi.org/10.1016/S0008-6363(02)00416-9)
9. Grönberg T, Nuotio I, Nikkinen M, Ylitalo A, Vasankari T, Hartikainen JEK, Airaksinen KEJ: Arrhythmic complications after electrical cardioversion of acute atrial fibrillation: the FinCV study. *EP Europace*. 2013, 15:1432-1435. [10.1093/europace/eut106](https://doi.org/10.1093/europace/eut106)
10. Ambler JJS, Sado DM, Zideman DA, Deakin CD: The incidence and severity of cutaneous burns following external DC cardioversion. *Resuscitation*. 2004, 61:281 - 288. [10.1016/j.resuscitation.2004.01.017](https://doi.org/10.1016/j.resuscitation.2004.01.017)