

Pyoderma gangrenosum – a guide to diagnosis and management

Authors: Christina George,^A Florence Deroide^B and Malcolm Rustin^C

ABSTRACT

Pyoderma gangrenosum (PG) is a reactive non-infectious inflammatory dermatosis falling under the spectrum of the neutrophilic dermatoses. There are several subtypes, with 'classical PG' as the most common form in approximately 85% cases. This presents as an extremely painful erythematous lesion which rapidly progresses to a blistered or necrotic ulcer. There is often a ragged undermined edge with a violaceous/erythematous border. The lower legs are most frequently affected although PG can present at any body site. Other subtypes include bullous, vegetative, pustular, peristomal and superficial granulomatous variants. The differential diagnosis includes all other causes of cutaneous ulceration as there are no definitive laboratory or histopathological criteria for PG. Underlying systemic conditions are found in up to 50% of cases and thus clinicians should investigate thoroughly for such conditions once a diagnosis of PG has been made. Treatment of PG remains largely anecdotal, with no national or international guidelines, and is selected according to severity and rate of progression. Despite being a well-recognised condition, there is often a failure to make an early diagnosis of PG. This diagnosis should be actively considered when assessing ulcers, as prompt treatment may avoid the complications of prolonged systemic therapy, delayed wound healing and scarring.

KEYWORDS: Dermatology, pyoderma gangrenosum, neutrophilic dermatosis, ulcer

Pyoderma gangrenosum

Pyoderma gangrenosum (PG) is a reactive non-infectious inflammatory dermatosis falling under the spectrum of the neutrophilic dermatoses, which includes Sweet's syndrome and Behcet's syndrome. The incidence is thought to be approximately 0.63 per 100,000 with the median age at presentation of 59 years.¹ The sex incidence ranges from being equal,² to females being predominantly affected in up to 76% of cases.³ There appears to be a genetic component with cases of PG clustering in families and siblings.⁴

Clinical features

Classical PG presents most commonly as an extremely painful erythematous lesion which rapidly progresses to a blistered or necrotic ulcer. There is often a ragged undermined edge with a violaceous/erythematous border.¹ The lower legs are most frequently affected although PG can present at any body site. The lesion may be precipitated by minor trauma, a phenomenon known as 'pathergy'.⁶ Indeed PG lesions are all too often misdiagnosed as simple non-healing ulcers and patients undergo debridement which can result in catastrophic deterioration of the condition through this pathergic response. The condition predominantly affects adults but childhood cases are rarely reported.⁷ Although there may be some families with PG and inherited syndromes in which PG is a feature, the majority of patients do not have a family history of the condition.

Most cases of PG are of the classic ulcerative type (approximately 85%), but other subtypes include bullous, vegetative, pustular, peristomal and superficial granulomatous variants, with subtypes of PG sometimes transitioning from one form to another.⁹ The differential diagnosis has to include all other causes of cutaneous ulceration as there are no definitive laboratory or histopathological criteria for PG. PG may also involve extracutaneous sites affecting the eyes (scleritis, corneal ulceration,) lungs (aseptic pulmonary nodules) and the spleen.

Classical PG

The most common form of PG presents as a rapidly progressive painful ulcer with a violaceous undermined edge (Fig 1).

Bullous PG

This form presents with rapidly evolving painful superficial vesicles and bullae arising in waves, often coalescing together most commonly on the arms. Histologically this shares similarities with Sweet's syndrome. A haematological malignancy should be sought as these are identified in up to 70% cases.¹⁰

Pustular PG

This form is most commonly seen in the context of flaring inflammatory bowel disease and presents with painful pustules on a background of erythema, often on the extensor surfaces.¹¹

Granulomatous superficial PG

Otherwise known as vegetative PG, this subtype usually progresses more slowly and presents with verrucous and ulcerative lesions.

Authors: ^Adermatology registrar, Royal Free Hospital, London, UK;

^Bconsultant in histopathology, Royal Free Hospital, London, UK;

^Cprofessor of dermatology, Royal Free Hospital, London, UK



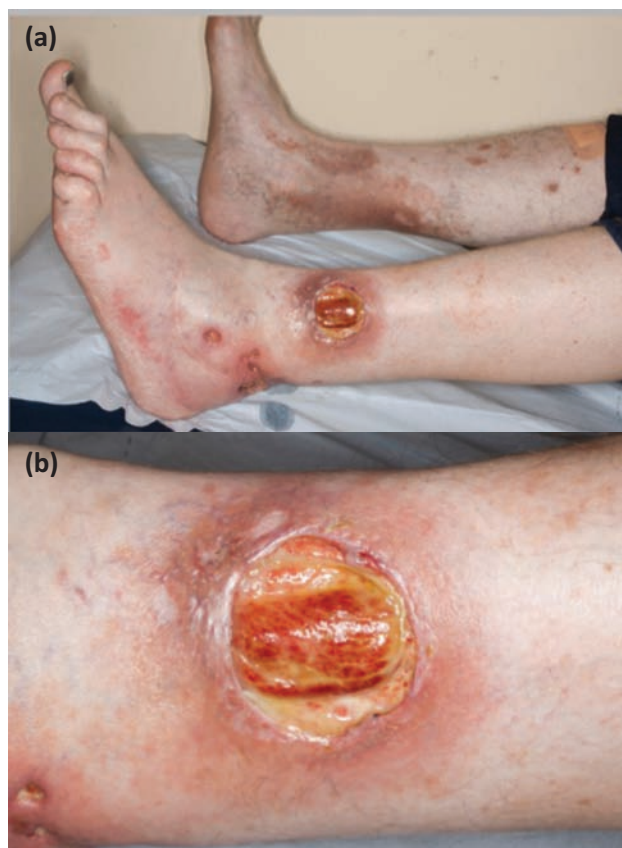

Fig 1. Rapidly progressive painful ulcer

These patients are less likely to have an underlying systemic condition and do not usually require systemic treatment.¹²

Peristomal PG

This variant probably results from a pathergic response to trauma from faecal irritation or secondary to appliances on the skin and is most frequently seen in the context of stomas in patients with inflammatory bowel disease.¹³

Malignant pyoderma

This is an important but rare clinical variant that presents with destructive ulceration typically affecting the upper torso, head and neck. Lesions do not display the violaceous edge seen in classical PG and the condition is not associated with systemic disease.¹⁵

Aetiology

Underlying systemic conditions are found in up to 50% of cases and so it is imperative to try and identify such conditions once a diagnosis of PG has been made.¹⁴ Most frequently associated conditions include inflammatory bowel disease in up to 30% of cases, rheumatoid arthritis and seronegative arthritides in up to 10% of cases, haematological malignancies or monoclonal gammopathies (in particular immunoglobulin A gammopathy) in 5% of cases and other malignancies in 5%. Other systemic conditions have also more rarely been associated with PG, including those of chronic infection and inflammation.^{1,16} Drugs such as propylthiouracil, tyrosine kinase inhibitors, TNF α inhibitors and granulocyte-colony stimulating

factor have been implicated but the underlying disease for which the medication has been prescribed may be the triggering factor.¹⁷

PG associated syndromes have been described and these include PG with cystic acne and hidradenitis suppurativa (PASH),¹⁸ PG with pyogenic arthritis and acne (PAPA),¹⁹ and PG with pyogenic arthritis, acne and hidradenitis suppurativa (PAPASH).²⁰

Pathophysiology

The pathogenesis of PG remains unclear however it is recognised that neutrophils play a key role in the disease process.¹⁸

Upregulation of a number of key proinflammatory and neutrophil chemotactic factors within lesional skin have been identified and these include IL-1 β , IL-17, TNF α , IL-8, IL-6, IL-17 and IL-23. IL-8 has been demonstrated to produce PG in animal models,²² it is also induced in fibroblasts of PG ulcers²³ and its associated ligands are over-expressed in PG.²⁴ There is also increased matrix metalloproteinase (MMP) expression, in particular MMP 9 and 10 which could contribute to poor healing²⁵ together with clonal expansion of T-cells being identified in the skin and serum of patients with PG.²⁶ However, the exact role of lymphocytes in the pathogenesis of PG has yet to be elucidated.

A genetic basis for PG has so far been documented in the syndromic presentations with mutations in the *PSTPI1/CD2BP1* gene in PAPA and PASH syndromes. Normally pyrin inhibits inflammasome activation but the *PSTPI1* mutant inhibits the anti-inflammatory effect of pyrin and this results in the release of pro-inflammatory cytokines.²⁷ The results of more sophisticated exome sequencing and next generation sequencing in other patients with PG are awaited.

Histological Findings

PG remains a clinical and sometimes challenging diagnosis and although histology of skin biopsies can be supportive, the main value of the skin biopsy is to exclude other causes of cutaneous ulceration and to allow specimens to be sent for bacterial, mycobacterial and fungal cultures. The biopsy should include the active border of the ulcer and penetrate deep to subcutaneous tissues. Patients should be warned that such a surgical procedure will invariably cause an enlargement of the ulcer, as well as potentially inducing a pathergic immunological response to trauma.

The histological findings can be variable and depend on the site of the biopsy and age of the lesion. In classic ulcerative PG there may be ulceration of the epidermis and dermis associated with an intense neutrophilic infiltrate, neutrophilic pustules and abscess formation (Fig 2).²⁸ Different histological findings will be seen depending on the clinical variant. Vasculitis is sometimes identified histologically but this may be secondary to the ulceration. If identified, causes of true vasculitis and infection should be investigated.²⁹

Diagnosis

Thus far there are no validated, established diagnostic clinical or pathological criteria to diagnose PG. Su *et al* have proposed a diagnostic tool requiring two major and two minor criteria (see Table 1), maintaining PG as a diagnosis of exclusion.³⁰ More recently, Maverakis *et al* have proposed new criteria based on a consensus of international experts, requiring one major and four minor criteria (see Table 2).³¹ This is yet to be widely adopted, but no longer renders PG as a diagnosis of exclusion which may thus provide an improved diagnostic tool.

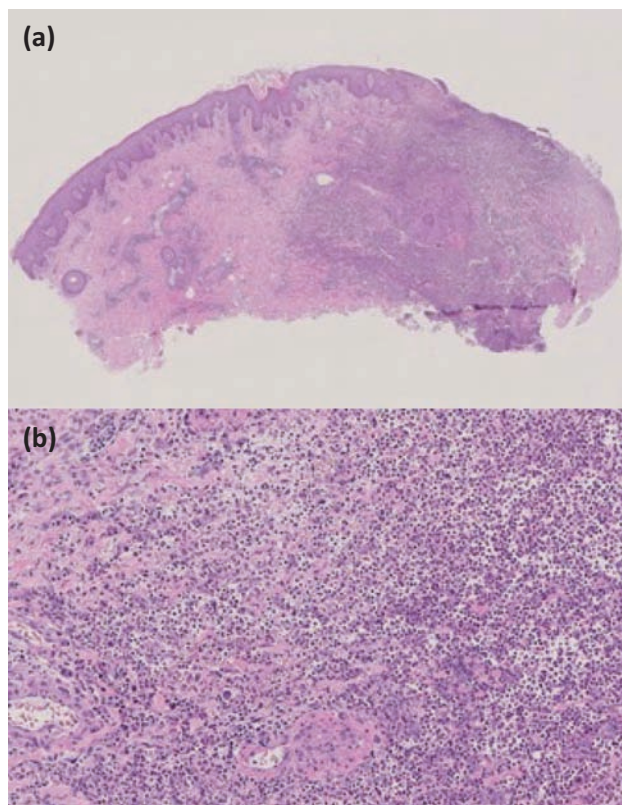

Fig 2. Histological findings with an intense neutrophilic infiltrate, neutrophilic pustules and abscess formation

Differential diagnosis

Other causes of cutaneous ulcers should be considered. These include arterial and venous disease, haematological causes (sickle cell disease, cryoglobulinaemia, anti-phospholipid syndrome), vascular occlusion, vasculitis, infections, calciphylaxis, drug-induced ulceration, primary or metastatic tumours, hypertension (Martorell ulcer) and other inflammatory disorders including cutaneous Crohn's disease.

How to approach the patient

A thorough history is key with specific enquiry regarding possible pathergic response to minor or major trauma, as well as a history

Table 1. Diagnostic tool for pyoderma gangrenosum

Major criteria

Rapid progression of a painful necrolytic cutaneous ulcer with an irregular, violaceous and undermined border
Other causes of cutaneous ulceration excluded

Minor criteria

History of pathergy or cribriform scarring clinically
Associated systemic disease (inflammatory bowel disease, arthritis, IgA gammopathy or underlying malignancy)
Classic histopathological findings
Treatment response (rapid response to systemic steroid treatment – 50% improvement in 1 month)

Table 2. Improved diagnostic tool for pyoderma gangrenosum

Major criteria

Biopsy of ulcer edge demonstrating neutrophilic infiltrate

Minor criteria

Exclusion of infection
Pathergy
History of inflammatory bowel disease or inflammatory arthritis
History of papule, pustule or vesicle ulcerating within 4 days of appearing
Peripheral erythema, undermining border, and tenderness at ulceration site
Multiple ulcerations, at least one on anterior lower leg
Cribriform or 'wrinkled paper' scar(s) at healed ulcer sites
Decreased ulcer size within 1 month of initiating immunosuppressive medication(s)

of pain, rapid progression, symptoms suggestive of infection or systemic disease and a detailed drug history. Clinical examination of the ulcer as well as a full body examination is essential and a skin biopsy as suggested above.

Laboratory investigations should include a full blood count, erythrocyte sediment rate, C-reactive protein, liver and renal function tests, protein electrophoresis, urinary Bence Jones protein, a full hepatitis screen, a vasculitic screen, cryoglobulins if the history is suggestive and a coagulation screen to investigate for thrombotic causes of ulceration. A faecal calprotectin is advised if there is a clinical suspicion of inflammatory bowel disease. A chest x-ray is also indicated as a baseline screen prior to systemic therapy and computed tomography (CT) if there is a suspicion of underlying malignancy.

Treatment

Treatment of PG remains largely anecdotal with only two randomised controlled trials (RCT), and is therefore based largely

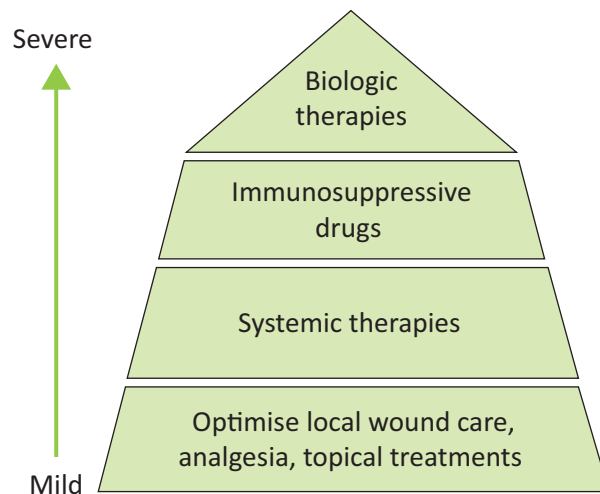

Fig 3. Treatment choice based on the severity and extent of pyoderma gangrenosum

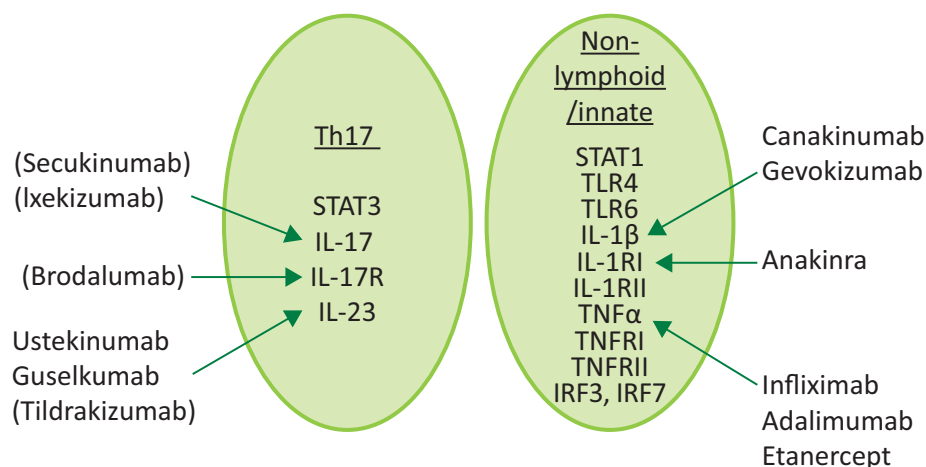

Fig 4. Biologic therapy as a treatment of pyoderma gangrenosum targeting a number of cytokines

on case series and poorly evidenced publications.^{32,33} With no national or international guidelines, management is therefore challenging, and treatment choice is based on the severity and extent of the PG (Fig 3).³⁴

First-line treatment is aimed at optimising local wound care, particularly important in cases of PG arising on the leg, where wound healing can be delayed by vascular disease. Supportive therapy with appropriate dressings, compression (if arterial insufficiency has been excluded) and adequate analgesia are all essential to optimise healing. Potent topical corticosteroids and tacrolimus ointment applied to the ulcer surface are useful and intralesional injections of corticosteroid into the erythematous active border may be considered.³⁵

In more severe disease, systemic therapy is required. Oral corticosteroids (0.5–1 mg/kg/day) are the mainstay of treatment and are used to gain rapid control. Ciclosporin can be used either alone or in combination with corticosteroids as a steroid-sparing agent, in cases where prolonged treatment is required.³⁶ In a multicentre RCT of 121 patients, prednisolone 0.75 mg/kg/day (maximum dose 75 mg) was compared to ciclosporin 4 mg/kg/day (maximum dose 400 mg) and only 50% of patients achieved remission at 6 months and there was no significant difference between the two monotherapies.³² Other systemic treatments utilised with varying success include colchicine, sulphasalazine, dapsone, minocycline, apremilast and thalidomide. Pulsed intravenous methylprednisolone can be useful in initiating a rapid response given together with immunosuppressive drugs such as methotrexate, mycophenolate mofetil, cyclophosphamide, azathioprine and high dose intravenous immunoglobulin.

There is now a growing body of evidence to support biologic therapy as a treatment of PG³⁷ targeting a number of cytokines but there is no consensus as to whether these treatments should be administered only when other treatments have failed or as first line therapies in severe PG (Fig 4).

Thus far infliximab has the largest body of evidence to support its early use in PG. In a RCT investigating the use of infliximab (5 mg/kg intravenous) versus placebo, 69% of patients demonstrated clinical improvement at week six after just one infusion.³⁸ A retrospective observational study has shown faster wound healing in a significant proportion of patients treated with infliximab and adalimumab versus oral corticosteroids alone,³⁹ further supporting the argument that biologic therapy should be considered as an

early treatment strategy. Adalimumab has shown efficacy in achieving wound healing in recalcitrant cases⁴⁰ and there are case reports demonstrating success with etanercept,⁴¹ ustekinumab,⁴³ anakinra⁴³ and canakinumab.⁴⁴

Summary

Despite being a well-recognised condition there is often a failure to make an early diagnosis of PG. It is important for all clinicians to be aware of this condition and to actively consider PG when assessing patients with ulcers, as appropriate and prompt treatment at an early stage of the disease may avoid the complications of prolonged systemic treatment, delayed wound healing and scarring. ■

References

- 1 Langan SM, Groves RW, Card TR, Gulliford MC. Incidence, mortality, and disease associations of pyoderma gangrenosum in the United Kingdom: a retrospective cohort study. *J Invest Dermatol* 2012;132:2166–70.
- 2 Ahronowitz I, Harp J, Shinkai K. Etiology and management of pyoderma gangrenosum: a comprehensive review. *Am J Clin Dermatol* 2012;13:191–211.
- 3 Binus AM, Qureshi AA, Li VW, Winterfield LS. Pyoderma gangrenosum: a retrospective review of patient characteristics, comorbidities and therapy in 103 patients. *Br J Dermatol* 2011;165:1244–50.
- 4 Alberts JH, Sams HH, Miller JL *et al*. Familial ulcerative pyoderma gangrenosum: a report of 2 kindred. *Cutis* 2002;69:427–30.
- 5 Schwaegerle SM, Bergfeld WF, Senitzer D *et al*. Pyoderma gangrenosum: A review. *J Am Acad Dermatol* 1988;18:559–68.
- 6 Sassolas B, Le Ru Y, Plantin P *et al*. Pyoderma gangrenosum with pathergic phenomenon in pregnancy. *Br J Dermatol* 2000;142:827–8.
- 7 Graham JA, Hansen KK, Rabinowitz LG *et al*. Pyoderma gangrenosum in infants and children. *Pediatr Dermatol* 1994;11:10–7.
- 8 Sakiyama M, Kobayashi T, Nagata Y *et al*. Bullous pyoderma gangrenosum: A case report and review of the published work. *J Dermatol* 2012;39:1010–5.
- 9 Weenig RH, Davis MD, Dahl PR *et al*. Skin ulcers misdiagnosed as pyoderma gangrenosum. *N Engl J Med* 2002;347:1412–8.
- 10 Perry HO, Winkelmann RK. Bullous pyoderma gangrenosum and leukemia. *Arch Dermatol* 1972;106:901–5.
- 11 Shankar S, Sterling JC, Rytina E. Pustular pyoderma gangrenosum. *Clin Exp Dermatol* 2003;28:600–3.

- 12 Wilson-Jones E, Winkelmann RK. Superficial granulomatous pyoderma: a localized vegetative form of pyoderma gangrenosum. *J Am Acad Dermatol* 1988;18:511–21.
- 13 Wu XR, Mukewar S, Kiran RP *et al*. Risk factors for peristomal pyoderma gangrenosum complicating inflammatory bowel disease. *J Crohns Colitis* 2013;7:e171–7.
- 14 Bennett ML, Jackson JM, Jorizzo JL *et al*. Pyoderma gangrenosum. A comparison of typical and atypical forms with an emphasis on time to remission. Case review of 86 patients from two institutions. *Medicine (Baltimore)* 2000;79:37–46.
- 15 Erdi H, Anadolu R, Pişkin G *et al*. Malignant pyoderma: A clinical variant of pyoderma gangrenosum. *Int J Dermatol* 1996;35:811–3.
- 16 Callen JP, Jackson JM. Pyoderma gangrenosum: an update. *Rheum Dis Clin North Am* 2007;33:787–802.
- 17 Wang JY, French LE, Shear NH, Amiri A, Alavi A. Drug-induced pyoderma gangrenosum: a review. *Am J Clin Dermatol* 2017;19:67–77.
- 18 Braun-Falco M, Kovnerystyy O, Lohse P, Ruzicka T. Pyoderma gangrenosum, acne, and suppurative hidradenitis (PASH) – a new autoinflammatory syndrome distinct from PAPA syndrome. *J Am Acad Dermatol* 2012;66:409–15.
- 19 Lindor NM, Arsenaault TM, Solomon H, Seidman CE, McEvoy MT. A new autosomal dominant disorder of pyogenic sterile arthritis, pyoderma gangrenosum, and acne: PAPA syndrome. *Mayo Clinic Proc* 1997;72:611–5.
- 20 Marzano AV, Trevisan V, Gattorno M *et al*. Pyogenic arthritis, pyoderma gangrenosum, acne, and hidradenitis suppurativa (PAPASH): a new autoinflammatory syndrome associated with a novel mutation of the *PSTPIP1* gene. *JAMA Dermatol* 2013;149:762–4.
- 21 Magro CM, Kiani B, Li J *et al*. Clonality in the setting of Sweet's syndrome and pyoderma gangrenosum is not limited to underlying myeloproliferative disease. *J Cutan Pathol* 2007;34:526–34.
- 22 Oka M, Berking C, Nesbit M *et al*. Interleukin–8 overexpression is present in pyoderma gangrenosum ulcers and leads to ulcer formation in human skin xenografts. *Lab Invest* 2000;80:595–604.
- 23 Oka M. Pyoderma gangrenosum and interleukin 8. *Br J Dermatol* 2007;157:1279–81.
- 24 Marzano AV, Fanoni D, Antiga E *et al*. Expression of cytokines, chemokines and other effector molecules in two prototypic autoinflammatory skin diseases, pyoderma gangrenosum and Sweet's syndrome. *Clin Exp Immunol* 2014;178:48–56.
- 25 Bister V, Makitalo L, Jeskanen L *et al*. Expression of MMP–9, MMP–10 and TNF–alpha and lack of epithelial MMP–1 and MMP–26 characterize pyoderma gangrenosum. *J Cutan Pathol* 2007;34:889–98.
- 26 Brooklyn TN, Williams AM, Dunnill MG *et al*. T–cell receptor repertoire in pyoderma gangrenosum: evidence for clonal expansions and trafficking. *Br J Dermatol* 2007;157:960–6.
- 27 Tallon B, Corkill M. Peculiarities of PAPA syndrome. *Rheumatology (Oxford)* 2006;45:1140–3.
- 28 Weedon D. *Weedon's Skin pathology*, 3rd ed. Elsevier, 2010:195–244.
- 29 Weenig RH, Davis MD, Dahl PR *et al*. Skin ulcers misdiagnosed as pyoderma gangrenosum. *N Engl J Med* 2002;347:1412–8.
- 30 Su WP, Davis MD, Weenig RH, Powell FC, Perry HO. Pyoderma gangrenosum: clinicopathologic correlation and proposed diagnostic criteria. *Int J Dermatol* 2004;43:790–800.
- 31 Maverakis E, Ma C, Shinkai K *et al*. Diagnostic criteria of ulcerative pyoderma gangrenosum. A Delphi consensus of international experts. *JAMA Dermatol* 2018;154:461–6.
- 32 Ormerod AD, Thomas KS, Craig FE *et al*. Comparison of the two most commonly used treatments for pyoderma gangrenosum: results of the STOP GAP randomised controlled trial. *BMJ* 2015;350:h2958.
- 33 Brooklyn TN, Dunnill MG, Shetty A *et al*. Infliximab for the treatment of pyoderma gangrenosum: a randomised, double blind, placebo controlled trial. *Gut* 2006;55:505–9.
- 34 Miller J, Yentzer BA, Clark A, Jorizzo JL, Feldman SR. Pyoderma gangrenosum: a review and update on new therapies. *J Am Acad Dermatol* 2010;62:646–54.
- 35 Wenzel J, Gerdson R, Philipp–Dormston W, Bieber T, Uerlich M. Topical treatment of pyoderma gangrenosum. *Dermatology* 2002;205:221–3.
- 36 Reichrath J, Bens G, Bonowitz A, Tilgen W. Treatment recommendations for pyoderma gangrenosum: an evidence–based review of the literature based on more than 350 patients. *J Am Acad Dermatol* 2005;53:273–83.
- 37 Agarwal A, Andrews JM. Systematic review: IBD–associated pyoderma gangrenosum in the biologic era, the response to therapy. *Aliment Pharmacol Ther* 2013;38:563–72.
- 38 Brooklyn TN, Dunnill MG, Shetty A *et al*. Infliximab for the treatment of pyoderma gangrenosum: a randomised, double blind, placebo–controlled trial. *Gut* 2006;55:505–9.
- 39 Arguelles-Arias F, Castro-Laria L, Lobaton T *et al*. Characteristics and treatment of pyoderma gangrenosum in inflammatory bowel disease. *Dig Dis Sci* 2013;58:2949–54.
- 40 Fonder MA, Cummins DL, Ehst BD, Anhalt GJ, Meyerle JH. Adalimumab therapy for recalcitrant pyoderma gangrenosum. *J Burns Wounds* 2006;5:e8.
- 41 Charles CA, Leon A, Banta MR, Kirsner RS. Etanercept for the treatment of refractory pyoderma gangrenosum: a brief series. *Int J Dermatol* 2007;46:1095–9.
- 42 Fahmy M, Ramamoorthy S, Hata T, Sandborn WJ. Ustekinumab for peristomal pyoderma gangrenosum. *Am J Gastroenterol* 2012;107:794–5.
- 43 Brenner M, Ruzicka T, Plewig G, Thomas P, Herzer P. Targeted treatment of pyoderma gangrenosum in PAPA (pyogenic arthritis, pyoderma gangrenosum and acne) syndrome with the recombinant human interleukin–1 receptor antagonist anakinra. *Br J Dermatol* 2009;161:1199–201.
- 44 Geusau A, Mothes–Luksch N, Nahavandi H *et al*. Identification of a homozygous *PSTPIP1* mutation in a patient with a PAPA–like syndrome responding to canakinumab treatment. *JAMA Dermatol* 2013;149:209–15.

Address for correspondence: Dr Christina George, Royal Free Hospital, Pond St, Hampstead, London NW3 2QG, UK.
Email: cgeorge2@nhs.net