

Huntington's Disease Revealed by Familial Cervical Dystonia

Daniela Andriuta, MD,* Méliissa Tir, MD, PhD, Olivier Godefroy, MD, PhD, Pierre Krystkowiak, MD, PhD

Mrs. M (a 45-year-old woman) had progressively developed isolated cervical dystonia (CD) over a 12-month period. She had no history of long-term treatment with medications in general or antipsychotics in particular. With the exception of CD, the results of a neurological examination (including psychiatric and cognitive status) were completely normal. Mrs. M did not report a family history of neurological disorders at the time of our initial interview but had said that she was no longer in touch with family members as a result of a dispute, raising the possibility that her knowledge of her family's medical history might have been inaccurate or biased. However, Mrs. M was

then lost to follow-up. Five years later, she consulted for memory problems (although CD was still the predominant clinical sign). A neuropsychological assessment revealed mild cognitive impairment (memory impairment, constructional apraxia, and cognitive dysexecutive syndrome), and a clinical assessment evidenced mild, generalized chorea. In the time since her first consultation, Mrs. M had re-established a relationship with her family and now reported a family history of movement disorders (suggesting the inheritance of an autosomal-dominant condition) (Fig. 1). Taken as a whole, these data prompted us to diagnose Huntington's disease (HD), which was subsequently

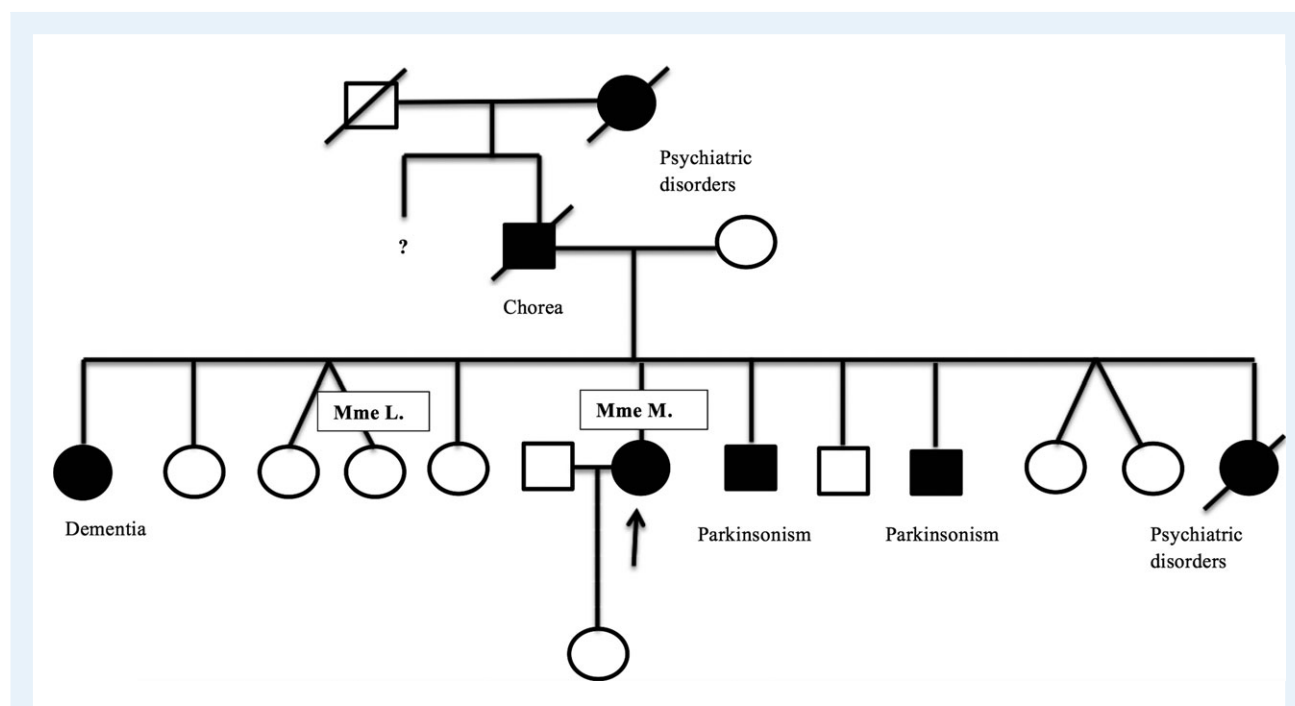

Figure 1 Mrs M's family tree.

Department of Neurology, Amiens University Hospital, Amiens, France

***Correspondence to:** Dr. Daniela Andriuta, Department of Neurology, Amiens University Hospital, F-80054 Amiens, France; E-mail: andriuta.daniela@chu-amiens.fr

Keywords: familial cervical dystonia, Huntington's disease.

Supporting information may be found in the online version of this article.

Relevant disclosures and conflicts of interest are listed at the end of this article.

Received 14 August 2015; revised 23 October 2015; accepted 8 November 2015.

Published online 18 January 2016 in Wiley InterScience (www.interscience.wiley.com). DOI:10.1002/mdc3.12311

confirmed by a positive cytosine-adenine-guanine (CAG) expansion test (n=45 repeats) for the huntingtin gene (*HTT*) allele.

Two years later, Mrs. L (a 49-year-old woman) was admitted for recent, mild postural instability; in fact, her most prominent clinical feature was CD. There was no evidence of cognitive decline, psychiatric disorders, or chorea. The CD had started 7 years earlier and had remained an isolated disorder until the appearance of postural instability. Given the absence of significant disability, the patient had not previously consulted a neurologist. Furthermore, she reported that a sister of hers also suffered from CD. We then realized that our first patient (Mrs. M) was Mrs. L's sister. Mrs. L also tested positive for *HTT* CAG expansion (n = 44). Currently, CD is still the main clinical feature in both sisters (Fig. 2. Video 1; see online supporting information).

CD is an abnormal, involuntary movement disorder that occurs in about 14% of patients with HD.¹ Although CD is often 1 of the initial symptoms of juvenile HD,² it is considered to be atypical in the early stages of adult-onset HD.³ The first case of adult-onset HD revealed by CD was reported by Ashizawa and Jankovic⁴ but has since been subject to debate; Lang⁵ reported a case of isolated CD in a patient with a documented familial history of HD but normal genetic test results and dismissed Ashizawa's association as a coincidence (because CD is

the most common form of adult-onset focal dystonia). In the 2 present cases, CD was the first manifestation of adult-onset HD, and both sisters displayed a very similar clinical picture.

Here, we reported on the first cases of isolated familial focal CD revealing HD. One could argue that CD in the 2 sisters might be due to coincidental dystonia 7 (DYT7), DYT1, DYT6, or DYT25 primary torsion dystonia; however, this is very unlikely because focal dystonia (and especially focal CD) has hardly ever been reported in the context of DYT1 or DYT6; and, to our knowledge, the association between DYT7 or DYT25 and HD has not been reported.^{6,7}

In conclusion, HD should be considered as a potential cause of isolated familial CD.

Author Roles

1. Research Project: A. Conception, B. Organization, C. Execution; 2. Statistical Analysis: A. Design, B. Execution, C. Review and Critique; 3. Manuscript Preparation: A. Writing the First Draft, B. Review and Critique.

D.A.: 3A

M.T.:3B

O.G.: 3B

P.K.: 3B

Disclosures

Funding Sources and Conflicts of Interest: The authors report no sources of funding and no conflicts of interest.

Financial Disclosures for the previous 12 months: The authors report no sources of funding and no conflicts of interest.

References

- Louis ED, Lee P, Quinn L, Marder K. Dystonia in Huntington's disease: prevalence and clinical characteristics. *Mov Disord* 1999;14:95–101.
- Quarrell OW, Nance MA, Nopoulos P, Paulsen JS, Smith JA, Squitieri F. Managing juvenile Huntington's disease [serial online]. *Neurodegener Dis Manag* 2013;3:3.
- Squitieri F, Berardelli A, Nargi E, et al. Atypical movement disorders in the early stages of Huntington's disease: clinical and genetic analysis. *Clin Genet* 2000;58:50–56.
- Ashizawa T, Jankovic J. Cervical dystonia as the initial presentation of Huntington's disease. *Mov Disord* 1996;11:457–459.
- Lang AE. Cervical dystonia: the initial presentation of Huntington's disease? *Mov Disord* 1997;12:472–474.
- Charlesworth G, Bhatia KP, Wood NW. The genetics of dystonia: new twists in an old tale. *Brain* 2013;136:2017–2037.
- Moghim N, Jabbari B, Szekely AM. Primary dystonias and genetic disorders with dystonia as clinical feature of the disease. *Eur J Paediatr Neurol* 2014;18:79–105.

Supporting Information

A video accompanying this article is available in the supporting information here.

Video 1: Mme M. The cervical dystonia is still the predominant clinical problem, whereas the choreic movements and the cognitive disorders are still very mild.



Figure 2 Mrs L. The cervical dystonia predominates; there are no choreic movements.