

Original Article

Can an 8th grade student learn point of care ultrasound?

Alexander S. Kwon¹, Shadi Lahham², John C. Fox²

¹ Sage Hill School, 20402 Newport Coast Drive, Newport Coast, California 92657, USA

² Department of Emergency Medicine, UC Irvine Medical Center; UC Irvine School of Medicine, Irvine, Orange, California 92668, USA

Corresponding Author: Alexander S. Kwon, Email: alexkwon2002@gmail.com

BACKGROUND: Point-of-care ultrasound has gained widespread use in developing countries due to decreased cost and improved telemedicine capabilities. Ultrasound training, specifically image acquisition skills, is occurring with more frequency in non-medical personnel with varying educational levels in these underdeveloped areas. This study evaluates if students without a high school education can be trained to acquire useful FAST images, and to determine if an 8th grade student can teach peers these skills.

METHODS: The 8th grade students at a small middle school were divided into two groups. One group received training by a certified medical sonographer, while the other group received training by a peer 8th grade student trainer who had previously received training by the sonographer. After training, each student was independently tested by scanning the four FAST locations. A blinded ultrasound expert evaluated these images and deemed each image adequate or inadequate for clinical use.

RESULTS: Eighty video image clips were obtained. The overall image adequacy rate was 74%. The splenorenal window had the highest rate at 95%, followed by retrovesical at 90%, hepatorenal at 75%, and subxiphoid cardiac at 35%. The adequacy rate of the sonographer-trained group was 78%, while the adequacy rate of the student-trained group was 70%. The difference in image adequacy rate between the two groups was not significant (*P*-value 0.459).

CONCLUSION: The majority of 8th graders obtained clinically adequate FAST images after minimal training. Additionally, the student-trained group performed as well as the sonographer-trained group.

KEY WORDS: Point of care ultrasound; FAST; Image acquisition; Training

World J Emerg Med 2019;10(2):109–113

DOI: 10.5847/wjem.j.1920–8642.2019.02.007

INTRODUCTION

Point-of-care ultrasound (POCUS) has become a well-established diagnostic tool in the emergency and outpatient settings. Previous studies have documented its ease of use with minimal training. The teaching of POCUS to healthcare providers is well described and ultrasound training begins as early as the first year of medical school in the United States.^[1] In recent years, POCUS has gained widespread use in developing countries due to decreased equipment costs and improved telemedicine capabilities of transmittable digital images.^[2,3] Many of these resource-limited areas lack personnel with medical background or experience. Thus ultrasound training, and specifically image acquisition skills, is occurring with

more frequency in non-medical personnel.^[4]

Currently, few published studies exist exploring ultrasound use in non-medical personnel. NASA reported successful use of ultrasound by an astronaut aboard the International Space Station using verbal remote guidance from the ground.^[5] Undergraduate college students in the United States participated in a POCUS course with good self-reported learning,^[6] while another study showed good diagnostic accuracy at the bedside in college student users after a one-hour training session on musculoskeletal ultrasound.^[7]

It is unclear how effectively ultrasound skills can be taught to laypersons of varying educational levels. According to the United Nations Educational, Scientific,

and Cultural Organization Institute for Statistics (UIS), the average adult in the United States has 13 years of formal education. By comparison, UIS reports 40 countries where the typical adult averages less than 9 years of schooling, including Brazil and Mexico.^[8] When considering starting a basic POCUS training program in non-medical personnel in one of these 40 countries, we realize that the average learner will not have a high school education. Given this dilemma, we sought to evaluate if American 8th grade students can be trained to acquire ultrasound images that would be considered clinically useful by a physician ultrasound expert. A second objective was to determine if an 8th grade student can teach peers these skills.

METHODS

This was a prospective, observational study of the entire 8th-grade class at a small private school in Orange County, California, USA in January 2016. The study was reviewed and approved by the site review board and school administrators. Prior to enrollment in the study, all subjects and their parents were required to complete assent and consent forms, respectively. Enrollment in the study was voluntary and participants were not reimbursed for their participation.

A certified medical sonographer presented a didactic 19-slide Powerpoint lecture introducing the Focused Assessment with Sonography for Trauma (FAST) to the entire class. This lecture highlighted basic anatomy and the four conventional image windows of the FAST exam (hepatorenal, splenorenal, subxiphoid cardiac, and retrovesical). Following the presentation, the class was divided into two groups for hands-on training to assess for image acquisition capabilities for each window of the FAST. Group A consisted of female students and used an adult female model, while Group B consisted of male students and used an adult male model. Group A received hands-on training by a certified medical sonographer, and Group B received hands-on training by a peer 8th-grade student trainer who had previously received two hours of individual hands-on training by the same medical sonographer. The total amount of didactic and hands-on training was 2 hours for each group.

Following this training period, all students were evaluated and tested individually. Students needed to independently demonstrate proficiency by obtaining adequate images of the four windows of the FAST scan. A total of four video clips of 15 seconds each were recorded and stored in the machine's hard drive. All images were obtained using two SonoSite

Edge ultrasound machines with phased array probes (FUJIFILM SonoSite Inc, Bothell, WA). Instruction or guidance was not provided during this testing period. A blinded ultrasound expert reviewer later evaluated each of these images and deemed each image adequate or inadequate for clinical use. The data was statistically analyzed using chi-square testing.

RESULTS

A total of 20 participants were enrolled in the study, with an average age of 14.1 years. Group A had 9 female students with the average age of 13.9 years, while group B had 11 male students with an average age of 14.3 years.

A total of 80 video images were obtained. The overall image adequacy rate was 74% (59/80 images). The splenorenal window had the highest rate at 95% (19/20), followed by retrovesical at 90% (18/20), hepatorenal at 75% (15/20), and subxiphoid cardiac at 35% (7/20) (Figure 1). If cardiac images are excluded, the image adequacy rate of the other three windows combined was 87% (52/60). The total image adequacy rate of group A (sonographer-trained) was 78% (28/36), while the total image adequacy rate of group B (peer student-trained) was 70% (31/44) (Figure 2). The difference in

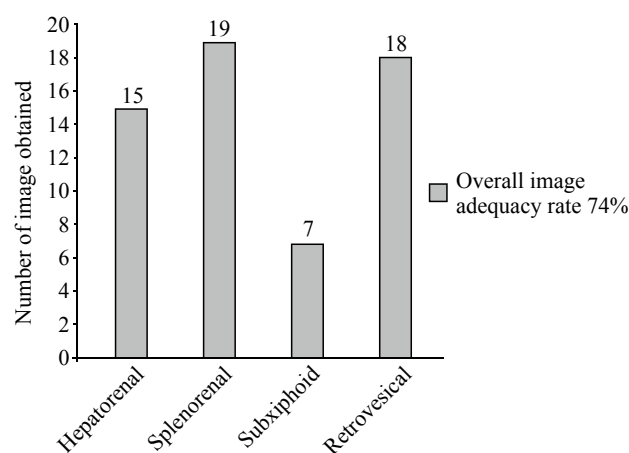

Figure 1. Clinically adequate FAST image.

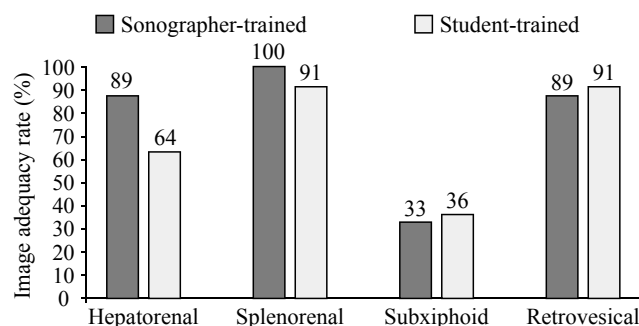

Figure 2. FAST image adequacy rate (%).

image adequacy rate between Groups A and B was not statistically significant (P -value 0.459, chi-square).

DISCUSSION

Our data suggests that an 8th grade student has the mental and technical abilities to obtain clinically adequate FAST images in all but the subxiphoid view after a minimal amount of training. These students exhibited adequacy to obtain abdominal windows of the FAST exam. The FAST examination is one of the most common applications of POCUS, with one survey in developing countries reporting it as the second most common ultrasound application behind obstetrical use.^[9] Accuracy and ease of training of FAST among physicians worldwide have been well documented,^[10-12] with one Peruvian study reporting increased confidence in FAST scanning abilities in physicians after just 2.5 hours of ultrasound training.^[13] While our overall image adequacy rate of 74% after two hours of training appears impressive, it is difficult to compare as other studies on POCUS applications among non-physicians are lacking. A non-physician astronaut aboard the International Space Station successfully completed a FAST exam in 5.5 minutes with only brief training and voice assistance by a ground-based ultrasound expert.^[5] A study from Spain by Garcia-Casasola et al^[14] reported that 4th year medical students with over 15 hours of hands-on training correctly imaged and identified the liver, spleen, and kidneys over 95% of the time, while the heart via the subxiphoid view had the lowest rate at 55%. In another study, after a three-day college POCUS course in the United States, premedical college students self-rated performing bladder ultrasound as their strongest area (4.86 on Likert scale), while obtaining the subxiphoid view their weakest area (4.40).^[6] These findings are consistent with our study, in which we found the bladder window to be the second easiest image to capture, while the cardiac window was the most difficult.

The higher POCUS image acquisition success rates in the Spanish study discussed above is expected given the advanced education of medical students compared to the 8th graders in our study. Additionally, that study also had more hands-on training of over 15 hours, compared to just 2 hours in our study. Unfortunately, our hands-on training time was limited due to the nature of a typical 8th grade school day and time limitations placed by school administrators. While we can assume that increasing hands-on training will increase image acquisition success in these young users, we are unsure as to how much a

lack of physical maturation or higher education would act as a barrier to that success. Further studies involving non-medically trained adults of varying educational levels may help impact the design of ultrasound training for these groups going forward. Special attention in future studies should be given to better teaching in acquiring the subxiphoid view in FAST.

POCUS continues to gain widespread use in developing countries and resource-limited settings. Financial constraints can frequently be overcome by industry or corporate donations.^[2,15] The most common barrier cited for POCUS use in these areas is lack of expert training and continuing education at the local level.^[2,9] Due to this lack of local ultrasound physician expertise, some have utilized non-medical personnel with little or no ultrasound training. A review in low and middle income countries showed that the vast majority of persons performing ultrasound do not meet the World Health Organization ultrasound training criteria, and that many ultrasound users are non-medical personnel with little to no formal training.^[4] Previous studies suggest that task-shifting and training non-physicians may be the only way to sustain ultrasound use in these areas.^[4,16] Peer teaching and “training the trainer” education programs may be another way to expand and maintain ultrasound skills.

Peer-assisted learning is a proven and cost-effective method to train adult students across many industries and learning environments. An evidence-based review suggests that peer teaching in medical school programs is comparable to conventional faculty-based teaching when utilized in selected contexts.^[17] Specific to ultrasound training, medical student-teachers have proven that they can be just as effective as faculty teachers when training peers in abdominal and musculoskeletal ultrasound as well as sonographic anatomy.^[14,18,19] Our study showed no difference in scanning ability between the group trained by the professional sonographer and the group trained by the student trainer. Although there was only one student trainer in this study, our results suggest that peer-assisted learning for POCUS can be employed effectively in students without any prior medical education or experience. The medical adage “see one, do one, teach one” may apply to ultrasound image acquisition in novice users, and peer teaching may lead to program sustainability in these underdeveloped areas.

It is important to note that in our study, although one group received hands-on training by a peer 8th grade student trainer, both groups received didactic instruction from a professional medical sonographer only. In a

resource-poor setting where the goal is to have peer-to-peer teaching, didactic training by a professional expert may not be practical or possible. However, in areas that may be employing non-medical personnel to acquire images to send digitally, it can be assumed that computers with Internet access will be a minimal standard. Online video lectures by remote experts could substitute for minimally interactive lecture material provided by live credentialed teachers, while peer-assisted interactive hands-on training will take place on-site. Thus, we don't feel that having the sonographer give both groups a didactic lecture was a study design flaw, as it can be reproduced in a real world setting.

Lastly, ultrasound and telemedicine merit discussion. With increased capabilities to transmit digital images worldwide for remote interpretation, there is increasing interest in developing ultrasound programs in low and middle income countries. The NASA study cited earlier is an extreme example of effective teleultrasonography from outer space. First responders in the prehospital setting have also shown an impressive diagnostic accuracy of 88% with FAST studies using real-time remote review by an emergency physician.^[20] These studies illustrate the power of telemedicine and importance of training proper image acquisitions skills at the local level. With smaller and more affordable hand-held ultrasound devices being brought to market, the popularity of POCUS and demand for ultrasound training will continue to rise in underdeveloped areas.

Limitations

There are several limitations to this study. The main limitation is the single school and geographic site, thus it is unclear if our findings will be generalizable to other regions and ages. The demographics of 8th grade students vary widely in other parts of the country and world. The two groups of learners were also divided based on gender, which may have produced a selection bias. Future studies will need to be obtained to determine if gender plays a role in the ability to acquire ultrasound images. Lastly, the study sample size was small and thus not powered to detect small but potentially relevant differences in outcomes between the two trainee groups. Future, large-scale studies are needed to determine if there are any differences in image acquisition and confirm whether peer-to-peer teaching is possible at this stage.

CONCLUSIONS

Our data indicates that an 8th grade student can

obtain clinically adequate FAST images in all but the subxiphoid view after minimal training. Additionally, there was no difference found between the student-trained group and the instructor-trained group. This data is promising, however, larger studies must be performed to determine the optimal amount of training for proficiency in novice or non-traditional ultrasound users.

Funding: None.

Ethical approval: The study was reviewed and approved by the site review board and school administrators.

Conflicts of interest: All authors have no financial or other conflicts of interest related to the submitted article.

Contributors: ASK led the design of the study and data collection, and drafted the manuscript. All authors contributed to the interpretation of the results and the critical revision of the manuscript.

REFERENCES

- 1 Dinh VA, Fu JY, Lu S, Chiem A, Fox JC, Blaivas M. Integration of ultrasound in medical education at United States medical schools. *Journal of Ultrasound in Medicine*. 2016;35(2):413-9.
- 2 Henwood PC, Mackenzie DC, Rempell JS, Murray AF, Leo MM, Dean AJ, et al. A practical guide to self-sustaining point-of-care ultrasound education programs in resource-limited settings. *Ann Emerg Med*. 2014;64(3):277-285.e2.
- 3 Denny SP, Minter WB, Fenning RTH, Aggarwal S, Lee DH, Raja SK, et al. Ultrasound curriculum taught by first-year medical students: A four-year experience in Tanzania. *World J Emerg Med*. 2018;9(1):33-40.
- 4 LaGrone LN, Sadasivam V, Kushner AL, Groen RS. A review of training opportunities for ultrasonography in low and middle income countries. *Trop Med Int Health*. 2012;17(7):808-19.
- 5 Sargsyan AE, Hamilton DR, Jones JA, Melton S, Whitson PA, Kirkpatrick AW, et al. FAST at MACH 20: clinical ultrasound aboard the International Space Station. *J Trauma*. 2005;58(1):35-9.
- 6 Smalley CM, Browne V, Kaplan B, Russ B, Wilson J, Lewiss RE. Early innovative immersion: a course for pre-medical professions students using point-of-care ultrasound. *J Ultrasound Med*. 2016;35(12):2681-6.
- 7 Lahham S, Becker B, Chiem A, Joseph LM, Anderson CL, Wilson SP, et al. Pilot study to determine accuracy of posterior approach ultrasound for shoulder dislocation by novice sonographers. *West J Emerg Med*. 2016;17(3):377-82.
- 8 United Nations Educational, Scientific, and Cultural Organization Institute for Statistics. Mean years of schooling (ISCED 1 or higher), population 25+ years, <http://uis.unesco.org/indicator/edu-attain-mys-mys>. (accessed 30 August 2017).
- 9 Shah S, Bellows BA, Adedipe AA, Totten JE, Backlund BH, Sajed D. Perceived barriers in the use of ultrasound in developing countries. *Crit Ultrasound J*. 2015;7(1): 28.
- 10 Kumar S, Bansal VK, Muduly DK, Sharma P, Misra MC, Chumber S, et al. Accuracy of focused assessment with sonography for trauma (FAST) in blunt trauma abdomen-a

- prospective study. *Indian J Surg*. 2015;77(Suppl 2):393-7.
- 11 Fleming S, Bird R, Ratnasingham K, Sarker SJ, Walsh M, Patel B. Accuracy of FAST scan in blunt abdominal trauma in a major London trauma centre. *Int J Surg*. 2012;10(9):470-4.
 - 12 Hsu SD, Chen CJ, Chan DC, Yu JC. Senior general surgery residents can be trained to perform focused assessment with sonography for trauma patients accurately. *Surg Today*. 2017;47(12):1443-9.
 - 13 Crouch AK, Dawson M, Long D, Allred D, Madsen T. Perceived confidence in the FAST exam before and after an educational intervention in a developing country. *Int J Emerg Med*. 2010;3(1):49-52.
 - 14 Garcia-Casasola G, Sánchez FJ, Luordo D, Zapata DF, Frías MC, Garrido VV, et al. Basic abdominal point-of-care ultrasound training in the undergraduate: students as mentors. *J Ultrasound Med*. 2016;35(11):2483-9.
 - 15 Harris RD, Cho JY, Deneen DR. Compact ultrasound donations to medical facilities in low-resource countries: a survey-based assessment of the current status and trends. *J Ultrasound Med*. 2012;31(8):1255-9.
 - 16 Stolz LA, Muruganandan KM, Bisanzo MC, Sebikali MJ, Dreifuss BA, Hammerstedt HS, et al. Point-of-care ultrasound education for non-physician clinicians in a resource-limited emergency department. *Trop Med Int Health*. 2015;20(8):1067-72.
 - 17 Yu TC, Wilson NC, Singh PP, Lemanu DP, Hawken SJ, Hill AG. Medical students-as-teachers: a systematic review of peer-assisted teaching during medical school. *Adv Med Educ Pract*. 2011;2:157-72.
 - 18 Knobe M, Munker R, Sellei RM, Holschen M, Mooij SC, Schmidt-Rohlfing B, et al. Peer teaching: a randomised controlled trial using student-teachers to teach musculoskeletal ultrasound. *Med Educ*. 2010;44(2):148-55.
 - 19 Celebi N, Zwirner K, Lischner U, Bauder M, Dittthard K, Schürger S, et al. Student tutors are able to teach basic sonographic anatomy effectively - a prospective randomized controlled trial. *Ultraschall Med*. 2012;33(2):141-5.
 - 20 Song KJ, Shin SD, Hong KJ, Cheon KW, Shin I, Song SW, et al. Clinical applicability of real-time, prehospital image transmission for FAST (Focused Assessment with Sonography for Trauma). *J Telemed Telecare*. 2013;19(8):450-5.

Received August 25, 2018

Accepted after revision December 15, 2018