

[PICTURES IN CLINICAL MEDICINE]

Photophobia in a Patient with Hashimoto's Thyroiditis

Yoshito Nishimura and Fumio Otsuka

Key words: Adie's tonic pupil, goiter, Hashimoto's thyroiditis and photophobia

(Intern Med 57: 2919-2920, 2018)

(DOI: 10.2169/internalmedicine.0178-17)



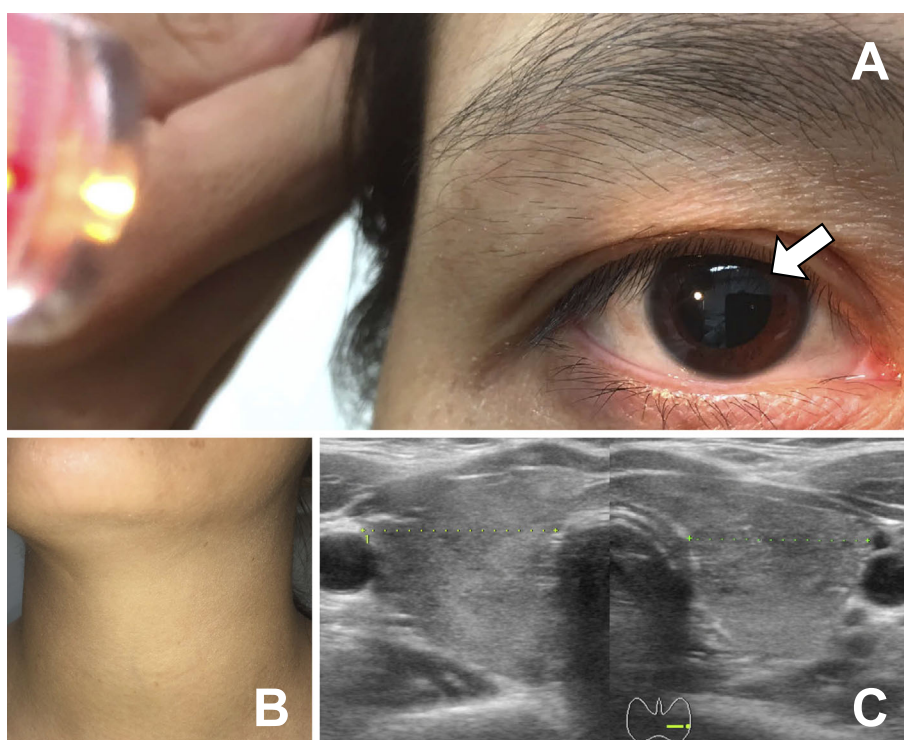

Picture.

A 31-year-old Vietnamese woman presented to our hospital for photophobia. On an examination, right-sided mydriasis with a poor reaction to light (Picture A, arrow) and non-tender goiter (Picture B) were noted. No dyshidrosis or areflexia was observed. Positive anti-thyroid peroxidase and thyroglobulin antibodies and diffusely enlarged thyroid goiter that exhibited a heterogenous pattern of the parenchyma by ultrasound (Picture C) led to the diagnosis of Hashimoto thyroiditis with Adie's tonic pupil. Her photophobia gradually resolved with pilocarpine eye-drops. Adie's tonic pupil is an autonomic nervous system disorder characterized by mydriasis with a poor light response. It is 3 times more common in women than in men and is unilateral in 80% of

cases. Patients may have areflexia. Infection, malignancy, trauma and granulomatous diseases, such as sarcoidosis, have been suggested to cause the syndrome. Coincidence of Adie's tonic pupil with autoimmune hepatitis, celiac diseases and scleroderma has been reported (1, 2). However, there have been no reports regarding autoimmune thyroid disorders and Adie's tonic pupil. Therefore, when encountering a case of photophobia of unknown etiology, the thyroid should be routinely checked.

The authors state that they have no Conflict of Interest (COI).

Department of General Medicine, Okayama University Graduate School of Medicine, Dentistry and Pharmaceutical Sciences, Japan

Received: September 6, 2017; Accepted: February 20, 2018; Advance Publication by J-STAGE: April 27, 2018

Correspondence to Dr. Fumio Otsuka, fumiotu@md.okayama-u.ac.jp

References

1. Laxer RM, Miller S, Pope E. Adie Tonic pupil as the Initial Presentation of Localized En Coup de Sabre Scleroderma. *J Rheumatol* **44**: 1096-1097, 2017.
2. Csak T, Folhoffer A, Horvath A, et al. Holmes-Adie syndrome,

autoimmune hepatitis and celiac disease: a case report. *World J Gastroenterol* **12**: 1485-1487, 2006.

The Internal Medicine is an Open Access article distributed under the Creative Commons Attribution-NonCommercial-NoDerivatives 4.0 International License. To view the details of this license, please visit (<https://creativecommons.org/licenses/by-nc-nd/4.0/>).

© 2018 The Japanese Society of Internal Medicine
Intern Med 57: 2919-2920, 2018