

Netherton Syndrome: A Case Report and Review of Literature

Hafiz M. Kashif Saleem¹, Muhammad Faizan Shahid², Amir Shahbaz³, Atif Sohail⁴, Muhammad Arslan Shahid⁵, Issac Sachmechi³

1. Internal Medicine, Allama Iqbal Medical College, Lahore, PAK 2. Internal Medicine, Jinnah Hospital/Allama Iqbal Medical College, Lahore, PAK 3. Internal Medicine, Icahn School of Medicine at Mount Sinai Queens Hospital Center, New York, USA 4. Internal Medicine, Rochester General Hospital, Rochester, USA 5. Medicine, Nishtar Medical College & Hospital, Multan, PAK

✉ **Corresponding author:** Amir Shahbaz, amirshahbaz89@gmail.com

Disclosures can be found in Additional Information at the end of the article

Abstract

Netherton syndrome (NS) is a rare autosomal recessive disorder characterized by a triad of congenital ichthyosiform erythroderma (CIE) or ichthyosis linearis circumflexa (ILC), hair shaft abnormalities, and atopic diathesis (elevated serum IgE). We report a case of a two-year-old boy presented with intractable pruritus, scaling, dry skin and generalized eczematous lesions resistant to atopic dermatitis therapy. Netherton syndrome misdiagnosed as atopic dermatitis due to the presence of eczematous skin lesions and allergic problems. The family counseled about the diagnosis and need of genetic testing for confirmation, but they refused for genetic testing. The patient got treatment with topical corticosteroids and skin moisturizers. There is no cure or satisfactory treatment currently available for NS. Further understanding of the underlying pathophysiology of integumentary changes will lead to more effective treatment. Netherton syndrome should be in the differential diagnosis when characteristic skin manifestation of CIE or ILC, and elevated serum IgE present.

Categories: Dermatology, Genetics, Pediatrics

Keywords: trichorrhexis invaginata, ichthyosiform erythroderma, atopic dermatitis, netherton syndrome

Introduction

Netherton syndrome (NS, MIM 256500) is a rare autosomal recessive disorder described by Comel (1949) and Netherton (1958). Congenital ichthyosiform erythroderma (CIE) or ichthyosis linearis circumflexa (ILC), hair shaft abnormalities, and atopic diathesis (elevated serum IgE) characterize it [1,2]. Netherton syndrome is usually misdiagnosed as atopic dermatitis due to the presence of eczematous skin lesions and allergic problems. We present a case of NS with intractable skin manifestations, multiple food allergies, initially treated as atopic dermatitis.

Case Presentation

A two-year-old boy referred to our clinic with intractable pruritus, scaling, dry skin and generalized eczematous lesions resistant to atopic dermatitis therapy. Review of his medical record showed he was born at the 37th week of gestation after an uneventful pregnancy to healthy unrelated parents. Shortly after birth, he got treatment for desquamative skin lesions. During the following seven months the desquamation resolved, but ultimately the patient developed generalized, pruritic, erythematous lesions. He got treatment with emollients, topical steroids and tacrolimus creams for severe atopic dermatitis during the next

Received 07/18/2018

Review began 07/21/2018

Review ended 07/26/2018

Published 07/30/2018

© Copyright 2018

Saleem et al. This is an open access article distributed under the terms of the Creative Commons Attribution License CC-BY 3.0., which permits unrestricted use, distribution, and reproduction in any medium, provided the original author and source are credited.

How to cite this article

Saleem H, Shahid M, Shahbaz A, et al. (July 30, 2018) Netherton Syndrome: A Case Report and Review of Literature. Cureus 10(7): e3070. DOI 10.7759/cureus.3070

one year. At one year of age, serum IgE levels were 486 IU/ml and 530 IU/ml, respectively. He had no family history of skin disorders. He was allergic to eggs and cow's milk. On physical examination, his skin was dry, and there were erythematous scaly patches on the abdomen, face, and extremities (Figures 1-3).



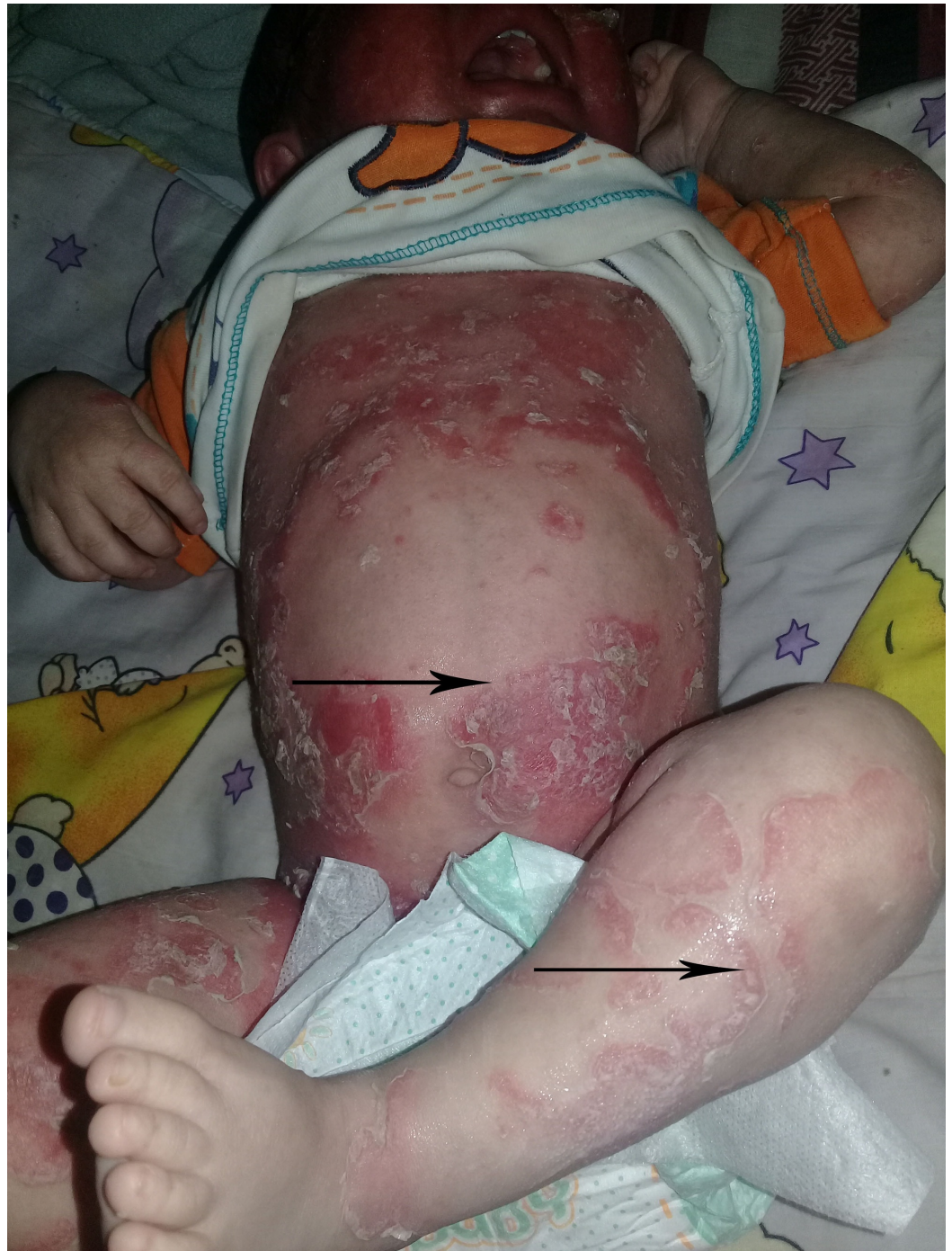

FIGURE 1: Ichthyosis linearis circumflexa.

Erythematous, serpiginous and migratory plaques that have a characteristic of double-edged scale at the margin of the erythema.



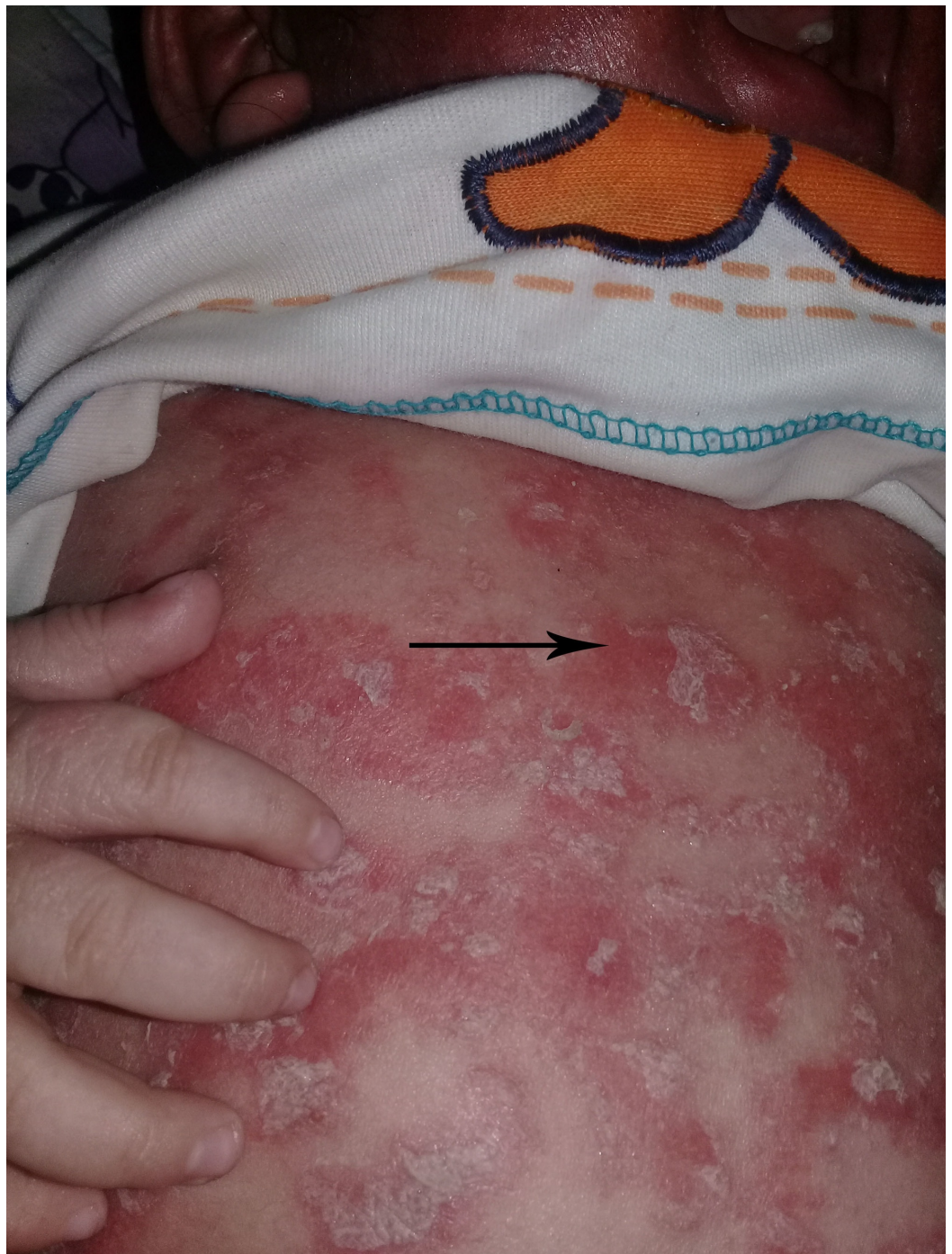

FIGURE 2: Erythroderma.

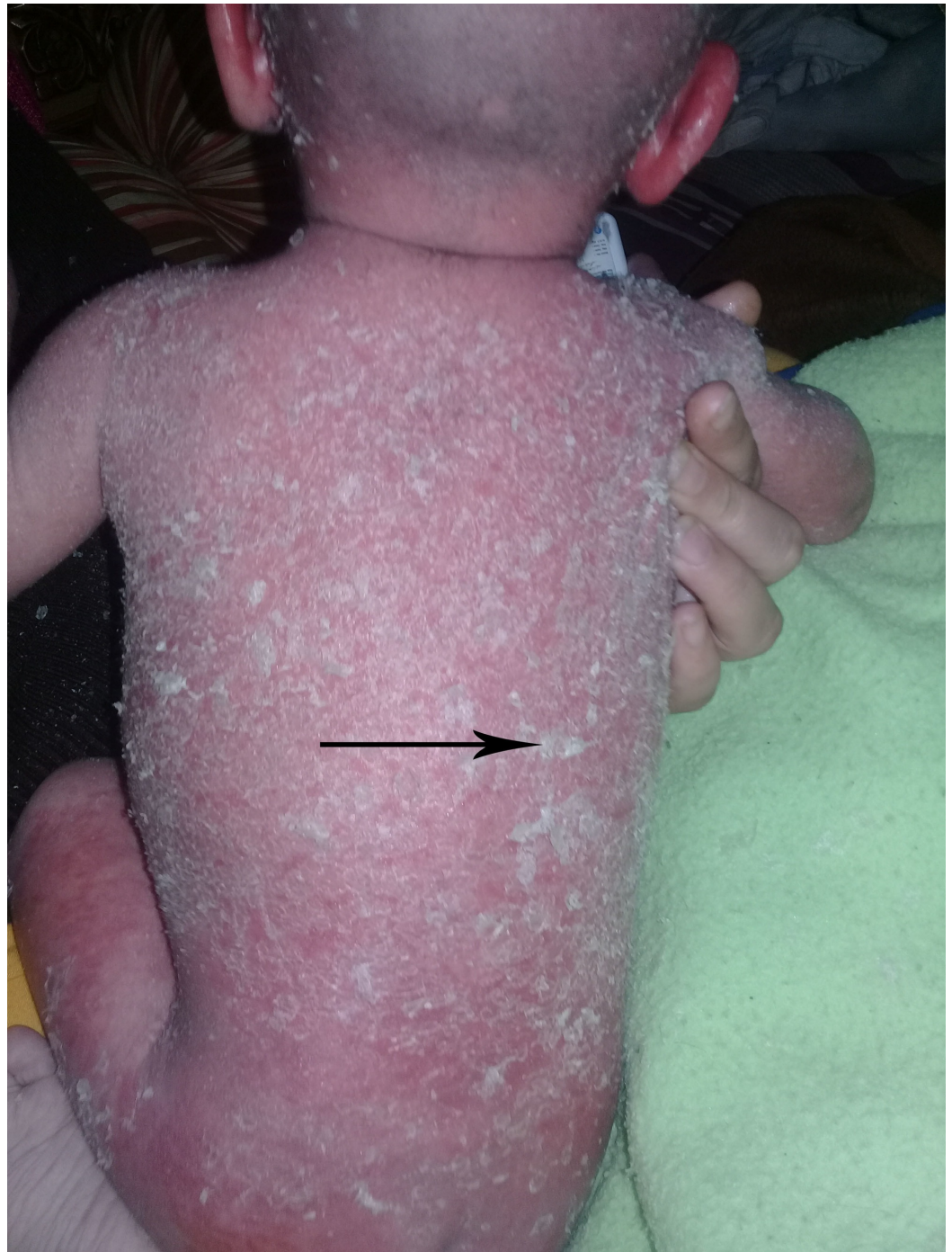

FIGURE 3: Ichthyosiform erythroderma.

Generalized erythroderma and greasy, yellow-to-white scale on back and extremities.

The eczematous lesions were not typical of atopic dermatitis. The height and weight were normal. Biochemical tests and serum folate, iron, vitamin B12 and zinc levels were normal. He had dry and short scalp hair. The eyebrows and eyelashes were sparse, nails, palms and mucosal surfaces were intact.

Urinary amino acid analysis, immunoglobulins (IgA, IgG, IgM, and IgG), complements (C3, C4) and lymphocyte subset counts (CD3, CD4, CD8, CD14, CD19, CD56) were normal. Serum anti-

gliadin IgA and IgG, anti-endomysium IgA, antinuclear antibody (ANA), anti-dsDNA and anti-HIV tests were negative. Thyroid hormone and thyroid autoantibodies were within the normal reference range. The patients had serum eosinophilia and high serum total IgE levels (530 IU/ml). The erythroderma, Ichthyosis linearis circumflexa, elevated IgE along atopic reactions suggest the diagnosis of NS. The patient got treatment with topical corticosteroids and skin moisturizers. The family was counseled about the diagnosis and need of genetic testing for confirmation, but they refused for genetic testing. At six-month follow-up visit, his skin lesion improved but not completely resolved. We keep a close follow-up of the patient.

Discussion

Netherton syndrome is a rare congenital skin disorder. It is a triad of congenital ichthyosiform erythroderma, trichorrhexis invaginata (TI), and an atopic diathesis [1]. It is characterized as premature desquamation of the stratum corneum and impairment of the skin barrier. Mutations in the serine protease inhibitor (SPINK5) gene located on chromosome 5q31-32 result in increased activity of epidermal proteases which cause desquamation. This condition affects one in 100,000 to 200,000 live births [2]. Congenital ichthyosiform erythroderma is the generalized erythroderma and desquamation present at birth. It evolves into a migratory, serpiginous, erythematous, patches with double-edged scales at the periphery. This Ichthyosis linearis circumflexa waxes and wanes throughout the patient's life and is accompanied by pruritus [3]. The hair shaft abnormality (Trichorrhexis invaginata) due to invagination of the distal portion of the hair shaft into the proximal portion is pathognomonic. The hairs are typically lusterless, dry, sparse, brittle, and are best observed under trichoscopy or trichogram [4]. In our patient, we did not find TI. Though TI is highly specific, its absence does not exclude the diagnosis of Netherton syndrome [5]. During the neonatal period, hypernatremic dehydration and failure to thrive are common complications. NS is inconsistently associated with delayed growth, mental retardation, aminoaciduria, hypoalbuminemia, immune abnormalities, and enteropathy [6]. Because of the defective skin barrier, recurrent bacterial skin infections are common. Atopic manifestations include atopic dermatitis, urticaria, angioedema and elevated serum IgE [7]. NS is misdiagnosed as atopic dermatitis because of atopic skin involvement and mildly elevated IgE levels [6]. Misdiagnosis happens when specific features, such as the shaft hair abnormality, are not evident. In the presence of positive family history and characteristic cutaneous finding, the diagnosis is straightforward. On the other hand, when the clinical features are atypical, the diagnosis delayed or missed.

The diagnosis is supported by the identification of a germline SPINK5 mutation by DNA sequencing. However, the cost of performing DNA sequencing analysis limits its use in diagnosis [8]. NS is diagnosed upon the presence of allergic manifestations, and one or more of the following: scaling erythroderma, hair shaft abnormalities, history of NS in a sibling, identification of a germline SPINK5 mutation by DNA sequencing. In some patients, the diagnosis of NS relies upon clinical suspicion and findings [9]. Our patient initially got treatment for atopic dermatitis. Eczema resistant to atopic dermatitis therapy, atopic features, and ichthyosiform erythroderma leads us to consider the diagnosis of NS. The elevated IgE and eczema are also present in Wiskott–Aldrich syndrome, but normal platelet count and immune system rule out this diagnosis. The normal level of Zinc, T and B lymphocytes and the absence of opportunistic infections rule out other possible causes of erythroderma including the inborn errors of metabolism and congenital immunodeficiencies.

There is no cure or satisfactory treatment currently available for Netherton syndrome. Topical corticosteroids, topical calcineurin inhibitors, topical retinoids, narrowband ultraviolet B phototherapy, psoralen and ultraviolet irradiation, and oral acitretin are treatment options with varying success. Intravenous immunoglobulin and anti-TNF- α are therapeutic options for severe illness [10-13]. Further understanding of the underlying pathophysiology of skin

changes will lead to more effective therapeutic modalities including a possible gene therapy [14].

Conclusions

Netherton syndrome should be in the differential diagnosis when a child presents with generalized erythema, intractable eczematous lesions, and elevated levels of IgE. Despite the lack of genetic testing, diagnosis can be made when characteristic skin manifestation of CIE or ILC, and elevated serum IgE present.

Additional Information

Disclosures

Human subjects: Consent was obtained by all participants in this study. **Conflicts of interest:** In compliance with the ICMJE uniform disclosure form, all authors declare the following: **Payment/services info:** All authors have declared that no financial support was received from any organization for the submitted work. **Financial relationships:** All authors have declared that they have no financial relationships at present or within the previous three years with any organizations that might have an interest in the submitted work. **Other relationships:** All authors have declared that there are no other relationships or activities that could appear to have influenced the submitted work.

References

1. Bitoun E, Chavanas S, Irvine AD, et al.: Netherton syndrome: disease expression and spectrum of SPINK5 mutations in 21 families. *J Invest Dermatol*. 2002, 118:352-361. [10.1046/j.1523-1747.2002.01603.x](#)
2. Wilkinson RD, Curtis GH, Hawk WA: Netherton's disease: trichorrhexis invaginata (bamboo hair), congenital ichthyosiform erythroderma and the atopic diathesis. A histopathologic study. *Arch Dermatol*. 1964, 89:46-54. [10.1001/archderm.1964.01590250052010](#)
3. Hovnanian A: Netherton syndrome: skin inflammation and allergy by loss of protease inhibition. *Cell Tissue Res*. 2013, 351:289-300. [10.1007/s00441-013-1558-1](#)
4. Bittencourt Mde J, Moure ER, Pies OT, Mendes AD, Deprá MM, Mello AL: Trichoscopy as a diagnostic tool in trichorrhexis invaginata and Netherton syndrome. *An Bras Dermatol*. 2015, 90:114-116. [10.1590/abd1806-4841.20153011](#)
5. Torchia D, Schachner LA: Picture of the month: Comèl-Netherton syndrome without bamboo hair. *Arch Pediatr Adolesc Med*. 2011, 165:763. [10.1001/archpediatrics.2011.120-a](#)
6. Kilic G, Guler N, Ones U, Tamay Z, Guzel P: Netherton syndrome: report of identical twins presenting with severe atopic dermatitis. *Eur J Pediatr*. 2006, 165:594-597. [10.1007/s00431-006-0141-0](#)
7. Hannula-Jouppi K, Laasanen SL, Heikkilä H, et al.: IgE allergen component-based profiling and atopic manifestations in patients with Netherton syndrome. *J Allergy Clin Immunol*. 2014, 134:985-988. [10.1016/j.jaci.2014.07.008](#)
8. Leung AKC, Barankin B, Leong KF: An 8-year old child with delayed diagnosis of Netherton syndrome. *Case Rep Pediatr*. 2018, 2018:4. [10.1155/2018/9434916](#)
9. Netherton syndrome. (2018). Accessed: July 7, 2018: <https://www.uptodate.com/contents/netherton-syndrome>.
10. Lazaridou E, Apalla Z, Patsatsi A, Trigoni A, Ioannides D: Netherton's syndrome: successful treatment with isotretinoin. *J Eur Acad Dermatol Venereol*. 2009, 23:210-212. [10.1111/j.1468-3083.2008.02795.x](#)
11. Maatouk I, Moutran R, Tomb R: Narrowband ultraviolet B phototherapy associated with improvement in Netherton syndrome. *Clin Exp Dermatol*. 2012, 37:364-366. [10.1111/j.1365-2230.2011.04231.x](#)
12. Small AM, Cordoro KM: Netherton syndrome mimicking pustular psoriasis clinical implications and response to intravenous immunoglobulin. *Pediatr Dermatol*. 2016, 33:222-223. [10.1111/pde.12856](#)

13. Roda Â, Mendonça-Sanches M, Travassos AR, Soares-de-Almeida L, Metze D: Infliximab therapy for Netherton syndrome: a case report. *JAAD Case Rep.* 2017, 3:550-552. [10.1016/j.jdcr.2017.07.019](https://doi.org/10.1016/j.jdcr.2017.07.019)
14. Di WL, Mellerio JE, Bernadis C, et al.: Phase I study protocol for ex vivo lentiviral gene therapy for the inherited skin disease, Netherton syndrome. *Hum Gene Ther Clin Dev.* 2013, 24:182-190. [10.1089/humc.2013.195](https://doi.org/10.1089/humc.2013.195)