

Histomorphometrical changes of oviduct during the long-term exposure of breeder hens to extra thyroxine

Saemi, F.¹; Zare Shahneh, A.^{2*}; Zhandi, M.²; Akhlaghi, A.³; Khaksar, Z.⁴ and Dadpasand, M.³

¹Graduated from College of Agriculture and Natural Resources, University of Tehran, Karaj, Iran; ²Department of Animal Science, College of Agriculture and Natural Resources, University of Tehran, Karaj, Iran; ³Department of Animal Science, College of Agriculture, Shiraz University, Shiraz, Iran; ⁴Department of Basic Sciences, School of Veterinary Medicine, Shiraz University, Shiraz, Iran

*Correspondence: A. Zare Shahneh, Department of Animal Science, College of Agriculture and Natural Resources, University of Tehran, Karaj, Iran. E-mail: azareh@ut.ac.ir

(Received 7 Oct 2017; revised version 17 Jan 2018; accepted 17 Feb 2018)

Summary

In this research a 100 day long treatment period was considered to unmask the probable adverse effects of long-term induced hyperthyroidism on histomorphometrical attributes of the oviduct in broiler breeder hens. A total of seventy 47-week-old Cobb 500 breeder hens were randomly allotted to two treatment groups (5 replicates of 7 hens each). Thyroxine (T₄) was orally administered to the hyperthyroid group (0.3 mg/bird/d) for 100 consecutive days; whereas the control group received drinking water only throughout the trial. At 64 weeks of age, 2 birds per replicate were killed by cervical dislocation and their oviducts were removed. For histomorphometrical observations, segments were taken from five different regions. After tissue preparation and staining with haematoxylin and eosin, histological layers were evaluated using light microscopy. The assessment of histomorphometrical characteristics of oviduct showed the height of mucosal folds in the magnum, thickness of mucosal folds of the magnum and uterus, thickness of tunica muscularis in the magnum and vagina, epithelial thickness of the isthmus and vagina, and uterine tubular glands percentage were decreased in the hyperthyroid birds compared with the control counterparts. The results showed long-term induced hyperthyroidism was associated with a decrease in a number of histomorphometrical traits in different regions of the oviduct. Some studies should be done to clarify to what extent the long-term maternal hyperthyroidism might affect the egg production, fertility rate, duration of fertility, and sperm penetration rate to make a final decision on exploitation of this preventative treatment to diminish the ascites incidence in progeny chicks.

Key words: Ascites, Breeder hen, Hyperthyroidism, Oviduct morphometry

Introduction

The oviduct in a mature hen is composed of five morphologically different portions including infundibulum, magnum, isthmus, uterus and vagina that each segment consists of tunica mucosa, tunica muscularis, and tunica serosa (Bakst, 1998). The epithelium of tunica mucosa has two types of cells, namely ciliated cells and non-ciliated cells (Mohammadpour *et al.*, 2012). Some ciliated cells have secretory granules in their cytoplasm. The non-ciliated cells are known as goblet cells which are the secretory cells. The oviductal mucosa is responsible for reproductive achievement, such as gamete transport, fertilization, and early embryonic development (Yániz *et al.*, 2000). The tunica mucosa consists of primary and secondary folds (Mohammadpour *et al.*, 2012). The tunica muscularis is a smooth muscle consisting of two separate layers, inner circular and outer longitudinal muscles. The oviductal smooth muscle has multiple roles such as sperm transport to fertilization site and egg expulsion (Mohammadpour and Keshtmandi, 2008). The tunica serosa is consisted of a thin layer of connective tissue which is covered by mesothelium (Mohammadpour and Keshtmandi, 2008).

Infundibulum is divided to three sections which are morphologically different. The fimbriated region, which helps the passage of the ovulated ovum into the ostium; the funnel region, which is the first place that sperm meet the ovum. The chalaziferous region which has tubular glands which secrete material around the ovum (Mohammadpour and Keshtmandi, 2008; Kimaro, 2015). The longest region of the oviduct is magnum constituting 50% of the total oviductal length in domestic fowls (Kimaro *et al.*, 2013). Shell membrane and hard shell of the egg are respectively produced by isthmus and uterus (Sharaf *et al.*, 2013). The vagina provides a route to cloaca and produces the cuticle covering the egg before the oviposition (Sharaf *et al.*, 2013). The hormonal factors influence the oviduct development. Several researchers reported that gonadal hormones such as estrogen affect the development of the oviduct (Yigit and Daglioglu, 2010).

Ascites syndrome is a metabolic disturbance, increasing the mortality rate and decreasing the weight gain (Julian, 1993). Among different approaches to decrease ascites incidence, Akhlaghi *et al.* (2012) showed an association between a 4-week-long maternal hyperthyroidism and decreased cold-induced ascites incidence in their progeny chicks. Furthermore, the same

treatment did not adversely affect the immune responses (Akhlaghi *et al.*, 2013a) as well as growth performance and intestinal morphology (Akhlaghi *et al.*, 2013b) in their broiler chickens. However, other plausible effects of induced hyperthyroidism on reproductive traits including the oviduct morphology in the breeder hens should be dealt with prior to making any practical recommendations. To our knowledge, the effects of induced hyperthyroidism on the morphology of oviduct in broiler breeder hens have not been reported previously. Therefore, the present study was aimed at studying the probable adverse effects of extra thyroxine (T_4) on the selected oviduct characteristics of breeder hens.

Materials and Methods

All procedures in the present work were approved by the Animal Care and Welfare Committee of Department of Animal Science, College of Agriculture, Shiraz University, Shiraz, Iran. A total of seventy 47-week-old Cobb 500 breeder hens were randomly allotted to two treatment groups (5 replicates of 7 hens each), including control and hyperthyroid. Thyroxine (Iran Hormone Pharmaceutical Company, Tehran) was orally administered by gavage to the hyperthyroid group (0.3 mg/bird/d) for 100 days; whereas the control group received the drinking water only throughout the trial. The birds were maintained under the same management fed a pelleted diet (NRC, 1994; Table 1). At 64 weeks of age, two birds per replicate were killed by cervical dislocation. After removing the oviduct, total weight of oviduct was recorded. The tissues were collected immediately after slaughter; the collected samples were washed in normal saline. For histomorphometrical observations, segments of ~2.5 cm were taken from five different regions (infundibulum, isthmus, uterus, magnum, and vagina). The segments were then gently flushed with ice-cold normal saline to remove the remaining contents and fixed in 10% buffered formalin for 48 h. After fixation, the tissue blocks were dehydrated by graded series of alcohol. The segments were then embedded in paraffin, sectioned at 5 μ m and processed for standard histological techniques. After tissue preparation and staining with haematoxylin and eosin (H&E), histological layers such as serosa, tunica mucosa, and muscularis were recognized using light microscopy (Olympus 01BX51) at 40 magnification and primary and secondary folds of tunica mucosa were measured using micrometry method. Olympus 01BX51 light microscope with OLYSIA software installed was used to collect the images. The density of uterine glandular tissue was determined by quantifying the glandular area in a uterine mucosal fold and relating it to the total area of the fold. Five folds were quantified in each specimen using by graticule (Berg *et al.*, 2001).

Statistical analysis

The experiment was carried out as a completely randomized design. The data were tested for normality

and subjected to the PROC GLM (SAS, 2003). The means were compared by the least squares procedure and the level of significance was set at $P \leq 0.05$.

Table 1: Ingredients and the chemical composition of experimental diets fed to breeder hens (DM basis)

Ingredient (%)	Value
Corn grain	36.60
Wheat grain	25.00
Barley grain	13.40
Soybean meal (44%)	15.76
Oyster shell	7.06
Vitamin premix ¹	0.10
Mineral premix ²	0.10
Sodium chloride	0.18
Sodium bicarbonate	0.16
DL-Methionine	0.095
Dicalcium phosphate	1.48
L-Thr	0.025
L-Lys	0.04
Composition	
ME (kcal/kg)	2700
CP (%)	14.00
Ca (%)	2.99
P (%)	0.36

¹ Supplied per kg diet: vitamin A, 14,000 IU; vitamin D3, 3000 IU; niacin, 50 mg; vitamin E, 35 mg; calcium pantothenate, 20 mg; vitamin K₃, 4 mg; riboflavin, 7.0 mg; pyridoxine, 5.7 mg; vitamin B₁₂, 25 μ g, and biotin, 50 μ g. ² Supplied per kg diet: Fe (FeSO₄·H₂O), 85 mg; Mn (MnSO₄·H₂O), 90 mg; Zn (ZnO), 67.3 mg; Cu (CuSO₄·5H₂O), 11.1 mg, and Se (Na₂SeO₃), 0.19 mg

Results

The results of this study showed the oviductal weight was not different between the control (96.3 ± 6.98 g) and hyperthyroid hens (93.2 ± 9.01 g). Table 2 presents the morphometric values for the different traits of infundibulum and magnum, where higher primary folds (4075.00 ± 215.05 μ m) and thicker secondary folds (970.00 ± 106.38 μ m) in the magnum were found for the control group. The effect of hyperthyroidism on the thickness of tunica muscularis was significant for magnum ($P < 0.05$). Hyperthyroidism was associated with a decreased thickness of muscularis in the magnum. The thickness of tunica serosa in the magnum was decreased in the hyperthyroid hens ($P < 0.05$); whereas, the height of secondary folds, the thickness of primary folds, and the thickness of epithelium in the infundibulum and magnum did not differ significantly ($P > 0.05$). Histology of magnum in Cobb breeder hens is illustrated in Figs. 1A-B. The thickness of primary folds and serosa in the uterus of the control birds were greater than that of the hyperthyroid counterparts ($P < 0.05$; Table 3). Moreover, the epithelial thickness of isthmus in the hyperthyroid group was smaller than that of the control group, although other traits of isthmus and uterus were not affected by T_4 administration (Table 3). The effect of induced hyperthyroidism on the thickness of tunica muscularis in the vagina was significant ($P < 0.05$), where the higher thickness of vaginal tunica muscularis was recorded for the control group (522.91 ± 15.01 μ m). The effect of treatment on the tunica serosa and the epithelial

thickness were significant in vagina ($P<0.05$; Tables 4); however, the height of primary and secondary folds and the thickness of primary and secondary folds in vagina

were not affected by long-term hyperthyroidism. In this study a higher mean value of epithelial thickness was seen for vagina in the control group ($29.50 \pm 1.97 \mu\text{m}$);

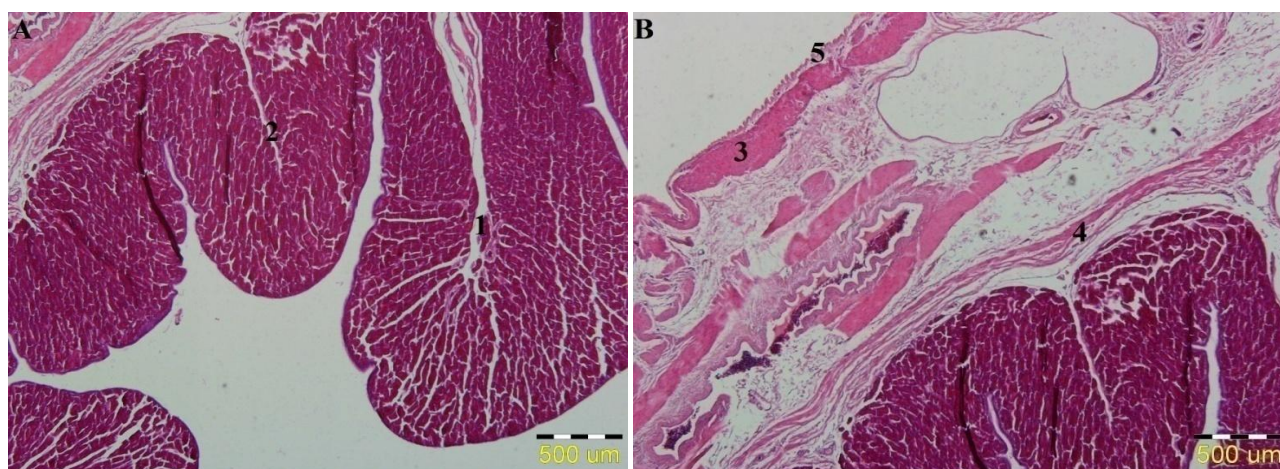

Fig. 1: Light micrograph of magnum (A): primary fold (1), and secondary fold (2). (B): Tunica muscularis: outer longitudinal muscle (3), inner circular muscle (4), and tunica serosa (5) (H&E, $\times 100$). Thyroxine was orally administered to the hyperthyroid group (0.3 mg/bird) for 100 successive days and the control group received the drinking water only

Table 2: Mean (\pm SE) morphometric values for different traits of infundibulum and magnum in breeder hens ¹

Trait (μm)	Infundibulum		P-value	Magnum		P-value
	Control	Hyperthyroid		Control	Hyperthyroid	
Height of primary folds	2012.5 \pm 371.85	1581.2 \pm 371.85	NS	4075.0 \pm 215.05 ^a	3200.0 \pm 215.05 ^b	0.0206
Height of secondary folds	500.0 \pm 146.19	506.2 \pm 146.19	NS	1560.0 \pm 206.62	1465.0 \pm 06.62	NS
Thickness of primary folds	590.0 \pm 45.46	550.0 \pm 58.68	NS	1425.0 \pm 119.29	1162.5 \pm 133.37	NS
Thickness of secondary folds	305.0 \pm 69.14	341.6 \pm 89.26	NS	970.0 \pm 106.38 ^a	462.5 \pm 118.94 ^b	0.0155
Thickness of tunica muscularis	43.6 \pm 3.76	35.5 \pm 3.76	NS	69.1 \pm 1.89 ^a	57.5 \pm 1.89 ^b	0.0024
Thickness of serosa	168.7 \pm 13.26	125.0 \pm 13.26	NS	220.0 \pm 19.73 ^a	137.5 \pm 22.05 ^b	0.0270
Thickness of epithelium	22.0 \pm 3.42	15.6 \pm 3.82	NS	22.5 \pm 3.45	23.75 \pm 3.86	NS

^{a, b} Within rows and for each region, values with different superscripts differ significantly ($P\leq 0.05$). ¹ Thyroxine was orally administered to the hyperthyroid group (0.3 mg/bird/day) for 100 days and the control group received the drinking water only during 47 to 64 weeks of age. The tissues were collected after slaughter for histological observations at 64 weeks of age

Table 3: Mean (\pm SE) morphometric values for different traits of isthmus and uterus in breeder hens ¹

Trait (μm)	Isthmus		P-value	Uterus		P-value
	Control	Hyperthyroid		Control	Hyperthyroid	
Height of primary folds	2950.0 \pm 295.93	3070.0 \pm 295.93	NS	2325.0 \pm 226.28	2765.0 \pm 226.28	NS
Height of secondary folds	1335.0 \pm 102.80	1215.0 \pm 102.80	NS	620.0 \pm 137.81	695.0 \pm 137.81	NS
Thickness of primary folds	825.0 \pm 49.37	750.0 \pm 49.37	NS	706.2 \pm 81.25 ^a	393.7 \pm 81.25 ^b	0.034
Thickness of secondary folds	480.0 \pm 35.79	460.0 \pm 35.79	NS	415.0 \pm 74.70	233.3 \pm 96.44	NS
Thickness of tunica muscularis	67.1 \pm 1.02	66.1 \pm 1.02	NS	109.0 \pm 13.29	99.6 \pm 13.29	NS
Thickness of serosa	145.0 \pm 22.81	103.3 \pm 22.81	NS	135.0 \pm 9.01 ^a	100.0 \pm 9.01 ^b	0.0252
Thickness of epithelium	25.0 \pm 1.64 ^a	16.0 \pm 1.64 ^b	0.0047	26.0 \pm 3.33	18.7 \pm 3.72	NS

^{a, b} Within rows and for each region, values with different superscripts differ significantly ($P\leq 0.05$). ¹ Thyroxine was orally administered to the hyperthyroid group (0.3 mg/bird) for 100 days and the control group received the drinking water only during 47 to 64 weeks of age. The tissues were collected after slaughter for histological observations at 64 weeks of age

Table 4: Mean (\pm SE) morphometric values for different traits of vagina in breeder hens ¹

Parameter (μm)	Control	Hyperthyroid	P-value
Height of primary folds	2295.0 \pm 164.19	2437.5 \pm 183.57	NS
Height of secondary folds	805.0 \pm 96.12	841.6 \pm 124.08	NS
Thickness of primary folds	275.0 \pm 18.39	212.5 \pm 18.39	NS
Thickness of secondary folds	225.0 \pm 26.39	181.2 \pm 26.39	NS
Thickness of tunica muscularis	522.9 \pm 15.01 ^a	458.3 \pm 16.78 ^b	0.0241
Thickness of serosa	134.0 \pm 8.80 ^a	97.0 \pm 8.80 ^b	0.0178
Thickness of epithelium	29.5 \pm 1.97 ^a	20.0 \pm 1.97 ^b	0.0092

^{a, b} Within rows and for each region, values with different superscripts differ significantly ($P\leq 0.05$). ¹ Thyroxine was orally administered to the hyperthyroid group (0.3 mg/bird) for 100 days and the control group received the drinking water only during 47 to 64 weeks of age. The tissues were collected after slaughter for histological observations at 64 weeks of age

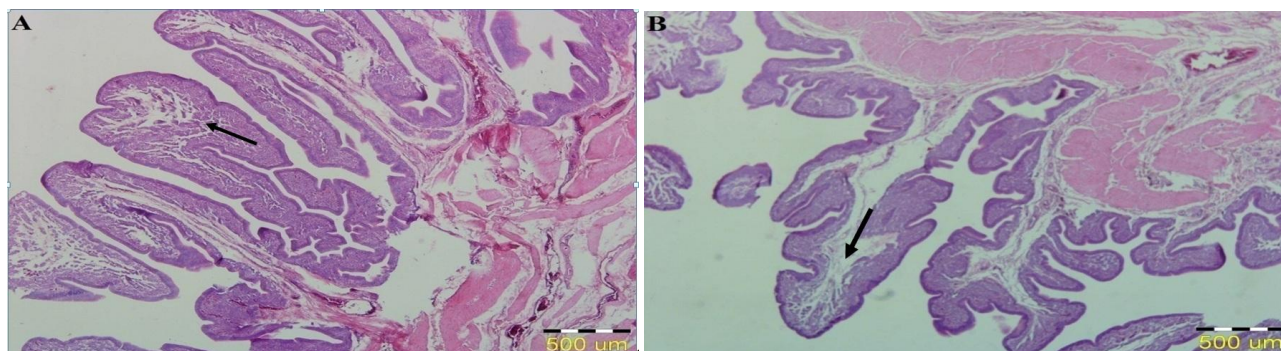

Fig. 2: Light micrograph of uterine glands in control (A) and hyperthyroid (B) hens. Arrow: uterine glands (H&E, $\times 40$). Thyroxine was orally administered to the hyperthyroid group (0.3 mg/bird) for 100 successive days and the control group received the drinking water only

whereas the lower record was observed for epithelial thickness in the infundibulum of hyperthyroid hens ($15.62 \pm 3.82 \mu\text{m}$). The effect of long-term induced hyperthyroidism on the uterine glandular density was significant ($P < 0.05$). Uterine glandular density was $86.00 \pm 5.5\%$ for the control groups which was reduced to $46.40 \pm 5.53\%$ in the hyperthyroid group. Histology of uterus and the uterus glands in Cobb breeder hens have shown in Figs. 2A-B.

Discussion

In an effort by Akhlaghi *et al.* (2012) a 4-week-long maternal administration of T_4 in the drinking water caused ascites incidence to diminish in cold-induced progeny chicks, which lead to current study to determine how long-term hyperthyroidism for 100 days, recommended for reducing ascites in the progeny, can affect on breeder hens reproductive traits such as histomorphometrical changes of different regions of the oviduct. It seemed that this research is the first study to determine these effects in breeder hens.

The infundibulum has secretory function and secretes the egg coat, the chalazae to set the embryo in proper position. The neck of the infundibulum is the reservoir for the spermatozoa (Mohammadpour and Keshtmandi, 2008). Therefore, infundibulum function can be affected by any various changes influencing on fertility; however, in this experiment, none of the morphometrical traits in the infundibulum was different in hyperthyroid state.

The present study showed the height and the thickness of the mucosal folds in the magnum decreased in hyperthyroid hens. The magnum epithelial cells have an essential role in egg formation, if any deformities occur in these cells, the quality of egg white will be affected adversely (Kimaro *et al.*, 2013; Saemi *et al.*, 2018). Palmiter and Gutman (1972), reported the formation of ovalbumin, conalbumin, ovomucoid and lysozyme take place in chick oviduct magnum. The firmness of albumen is an important factor that affects on egg quality (Kimaro *et al.*, 2013). Besides, Silversides and Scott (2001) indicated albumen height determined Haugh units, which is an indicator of egg quality. In this study long-term hyperthyroidism decreased height and the thickness of the mucosal folds in the magnum and

these morphological changes might adversely affect the egg quality. Although in this research the effect of long-term hyperthyroidism on egg quality was not evaluated.

The results of this morphometric study showed the decrease in the epithelial thickness of isthmus, the thickness of primary folds and the serosa in the uterus, and the uterine tubular glands percentage in the hyperthyroid hens. It is well known that the shell membrane and egg shell are produced by the isthmus and shell gland (uterus), respectively (Sharaf *et al.*, 2013; Qi *et al.*, 2016). Both alkaline phosphatase and carbonic anhydrase activities in isthmus and uterus are thought to affect on egg shell calcification mechanism (Rodríguez-Navarro *et al.*, 2015). The association was found between the egg production and egg shell thickness of the hens with the alkaline phosphatase activity in their blood plasma (Gutowska *et al.*, 1943). Therefore, any malformation in the isthmus and uterus structure can affect on egg production and egg shell thickness adversely. Although in this experiment the effect of thyroxine administration on egg production and egg shell thickness were not assessed.

Overall, in this experiment the long-term induced hyperthyroidism caused a decrease in the height of the mucosal folds in the magnum, the thickness of mucosal folds of the magnum and the uterus, the thickness of tunica muscularis in the vagina, the epithelial thickness of the isthmus and the vagina, and uterine tubular glands percentage. These structural histomorphometrical changes in oviduct can be ascribed to thyroid hormones by affecting on steroid hormones. The effect of gonadal steroids on the development of the oviduct associated with thyroid hormones was investigated by Klandorf *et al.* (1992) who injected thyroid hormone (intramuscularly) to broiler breeder pullets for assessing the histological changes of the shell gland. They observed the height of the epithelial cells and the uterine tubular glands were reduced in hyperthyroidism state. Also, they reported thyroid hormones decreased the concentration of plasma estradiol. Estrogen has an essential role for differentiation and development of the epithelial cells and tubular glands in the oviduct (Kohler *et al.*, 1969; Yigit and Daglioglu, 2010). As mentioned before, the influence of thyroid hormones on clearance of gonadal steroids, the diminishing of some histomorphometrical

traits in hyperthyroid breeder hens can be ascribed to reduced concentration of plasma estradiol, however the estradiol concentration was not determined in this study.

Overall, in this research the long-term T₄ treatment reduced some histomorphometrical traits in breeder hens' oviduct. The effects of structural malformations in oviduct of breeder hens at long-term hyperthyroidism state on fertility, duration of fertility, sperm penetration rate, egg quality, hatchability, and chick quality remain to be elucidated to make commercial recommendations for diminishing the incidence of ascites in progeny chicks.

Thyroid hormones affect on oviduct development and histomorphometrical and histological changes. In this research some histomorphometrical traits were reduced by long-term induced hyperthyroidism and might affect adversely on reproductive traits. Providing hyperthyroidism as an application for reducing ascites in the chicks produced from hyperthyroid breeder hens might have plausible effects on another reproductive performance, therefore further studies are needed to recommend this treatment.

Acknowledgements

The authors wish to express their appreciation to the Research Council of University and the academic members of the Animal Science Department for their technical assistance.

Conflict of interest

The authors declare that there is no conflict of interest.

References

- Akhlaghi, A; Zamiri, MJ; Jafari Ahangari, Y; Atashi, H; Ansari Pirsaraei, Z; Deldar, H; Eghbalian, AN; Akhlaghi, AA; Navidshad, B; Yussefi Kelarikolaei, K and Hashemi, SR (2013a). Oral exposure of broiler breeder hens to extra thyroxine modulates early adaptive immune responses in progeny chicks. *Poult. Sci.*, 92: 1040-1049.
- Akhlaghi, A; Zamiri, MJ; Jafari Ahangari, Y; Mollasalehi, MR; Shojaie, H; Atashi, H; Navidshad, B; Akhlaghi, AA and Dadpasand, M (2013b). Growth performance and intestinal morphology in broiler chickens produced from hyperthyroid breeder hens. *Anim. Prod. Sci.*, 53: 1046-1051.
- Akhlaghi, A; Zamiri, MJ; Jafari Ahangari, Y; Nejati Javaremi, A; Rahimi Mianji, G; Mollasalehi, MR; Shojaie, H; Akhlaghi, AA; Deldar, H; Atashi, H; Ansari Pirsaraei, Z and Zhandi, M (2012). Maternal hyperthyroidism is associated with a decreased incidence of cold-induced ascites in broiler chickens. *Poult. Sci.*, 91: 1165-1172.
- Bakst, M (1998). Structure of the avian oviduct with emphasis on sperm storage in poultry. *J. Exp. Zool.*, 282: 618-626.
- Berg, C; Holm, L; Brandt, I and Brunstrom, B (2001). Anatomical and histological changes in the oviducts of Japanese quail, *Coturnixcoturnix japonica*, after embryonic exposure to ethynyloestradiol. *Reproduction*. 121: 155-165.
- Gutowska, MS; Parkhurst, RT; Parrott, EM and Verburg, RM (1943). Alkaline phosphatase and egg formation. *Poult. Sci.*, 22: 195-204.
- Julian, RJ (1993). Ascites in poultry. *Avian Pathol.*, 22: 419-454.
- Kimaro, WH (2015). Effect of carbendazim® in the infundibulum of the Japanese quail: morphometrical and ultrastructural studies. *Toxicol. Environ. Health Sci.*, 7: 58-64.
- Kimaro, WH; Madekurozwa, MC and Groenewald, HB (2013). Histomorphometrical and ultrastructural study of the effects of carbendazim on the magnum of the Japanese quail (*Coturnixcoturnix japonica*). *Onderstepoort J. Vet.*, 80: 1-17.
- Klandorf, HB; Iauwikel, R; Qin, X and Russell, RW (1992). Characterization of a sustained-release estrogen implant on oviduct development and plasma Ca concentrations in broiler breeder chicks: modulation by feed restriction and thyroid state. *Gen. Comp. Endocr.*, 86: 469-482.
- Kohler, PO; Grimley, PM and O'Malley, BW (1969). Estrogen-induced cytodifferentiation of the ovalbumin-secreting glands of the chick oviduct. *J. Cell Biol.*, 40: 8-27.
- Mohammadpour, AA and Keshtmandi, M (2008). Histomorphometrical study of infundibulum and magnum in turkey and pigeon. *World J. Zool.*, 3: 47-50.
- Mohammadpour, AA; Zamanimoghadam, A and Heidari, M (2012). Comparative histomorphometrical study of genital tract in adult laying hen and duck. *Vet. Res. Forum*. 3: 27-30.
- NRC (1994). Nutrient requirements for poultry. National Research Council: New York.
- Palmiter, RD and Gutman, GA (1972). Fluorescent antibody localization of ovalbumin, conalbumin, ovomucoid and lysozyme in chick oviduct magnum. *J. Biol. Chem.*, 247: 6459-6461.
- Qi, X; Tan, D; Wu, C; Tang, C; Li, T; Han, X; Wang, J; Liu, C; Li, R and Wang, J (2016). Deterioration of eggshell quality in laying hens experimentally infected with H9N2 avian influenza virus. *Vet. Res.*, 47: 35.
- Rodríguez-Navarro, AB; Marie, P; Nys, Y; Hincke, MT and Gautron, J (2015). Amorphous calcium carbonate controls avian eggshell mineralization: a new paradigm for understanding rapid eggshell calcification. *J. Struct. Biol.*, 190: 291-303.
- Saemi, F; Shahneh, AZ; Zhandi, M; Akhlaghi, A; Khaksar, Z and Dadpasand, M (2018). Long-term effects of thyroxine-induced hyperthyroidism on the histological attributes of the oviduct in broiler breeder hens. *Comp. Clin. Pathol.*, 27: 605-609.
- SAS (2003). *User's Guide: Statistics*. Version 9.1 Edn., Inst., Inc., Cary, NC.
- Sharaf, A; Eid, W and Abuel-Atta, AA (2013). Age-related morphology of the ostrich oviduct (isthmus, uterus and vagina). *Bulg. J. Vet. Med.*, 16: 145-158.
- Silversides, FG and Scott, TA (2001). Effect of storage and layer age on quality of eggs from two lines of hens. *Poult. Sci.*, 80: 1240-1245.
- Yániz, JL; Lopez-Gatius, F; Santolaria, P and Mullins, KJ (2000). Study of the functional anatomy of bovine oviductal mucosa. *Anat. Rec.*, 260: 268-278.
- Yigit, F and Daglioglu, S (2010). Histological changes in the uterus of the hens after embryonic exposure to bisphenol A and diethylstilbestrol. *Protoplasma*. 247: 57-63.