

# The Role of Postoperative Imaging after Orbital Floor Fracture Repair

David Carpenter, BA<sup>1</sup> Ronnie Shammass, BS<sup>2</sup> Adam Honeybrook, MB, BS<sup>1</sup> C. Scott Brown, MD<sup>1</sup>  
Nikita Chapurin, MHS<sup>1</sup> Charles R. Woodard, MD<sup>1</sup>

<sup>1</sup>Division of Head and Neck Surgery and Communication Sciences, Duke University Medical Center, Durham, North Carolina

<sup>2</sup>Division of Plastic Surgery, Duke University Medical Center, Durham, North Carolina

**Address for correspondence** Charles R. Woodard, MD, Division of Head and Neck Surgery and Communication Sciences, Duke University Medical Center, Box 3805, Durham, NC 27710 (e-mail: charles.woodard@duke.edu).

Craniofacial Trauma Reconstruction 2018;11:96–101

## Abstract

Obtaining postoperative images of maxillofacial fractures does not affect the clinical management of asymptomatic patients; however, few studies have evaluated the role of postoperative imaging in the context of orbital floor fractures. In this study, we evaluate current practice techniques and the role of postoperative imaging in the management of orbital floor fractures in isolation and with concomitant facial fractures. Retrospective review of patients who underwent open reduction and internal fixation of orbital floor fractures between 2005 and 2015 at a single medical institution. Operative and perioperative records were reviewed to characterize postoperative imaging as routine or as indicated by concerning clinical symptoms, and to correlate clinical outcomes to postoperative imaging patterns across all identified orbital floor fractures. A total of 139 patients underwent open reduction and internal fixation of orbital floor fractures. Of these, 75 (54%) had zygomaticomaxillary (ZMC) involvement. The remaining 64 (46%) were isolated orbital floor fractures. Overall, 54 (39%) patients underwent postoperative imaging. Of these, 38 (70%) had postoperative imaging in the absence of concerning clinical symptoms. There was no observed difference in complication rates in those who underwent postoperative imaging, and those who did not. Patients with orbital + ZMC fractures underwent a significantly higher number of postoperative imaging studies ( $p < 0.001$ ); however, there was no observed difference in complications between isolated orbital and orbital + ZMC fractures. Routine postoperative imaging is not warranted in the absence of persistent clinical symptoms following open reduction and internal fixation of orbital floor fractures.

## Keywords

- postoperative imaging
- orbital floor fracture
- postoperative complications
- craniofacial trauma
- trauma

Postoperative imaging is routinely performed in the absence of clinical symptoms for maxillofacial fractures despite evidence that this practice does not affect the clinical management of asymptomatic patients.<sup>1–7</sup> Reports of postoperative imaging in the context of zygomatic fractures,<sup>3,6</sup> mandibular fractures,<sup>4</sup> and all maxillofacial fractures<sup>1,2,5,7</sup> have uniformly demonstrated that postoperative imaging unaccompanied by concerning clinical symptoms does not influence whether revision surgery is performed. To date, no studies have examined the

clinical utility of postoperative imaging in the context of orbital floor fractures with or without zygomaticomaxillary (ZMC) complex involvement. A lack of high-quality studies, combined with the absence of standardized guidelines to direct the management of orbital floor fractures has led to highly varied practice patterns across institutions and providers.<sup>8–10</sup> This study sought to evaluate current practice techniques and the role of postoperative imaging in the management of orbital floor fractures. It is hypothesized that, as demonstrated for

received

April 22, 2017

accepted after revision

September 4, 2017

published online

February 5, 2018

Copyright © 2018 by Thieme Medical Publishers, Inc., 333 Seventh Avenue, New York, NY 10001, USA.  
Tel: +1(212) 584-4662.

DOI <https://doi.org/10.1055/s-0038-1625949>.  
ISSN 1943-3875.

other maxillofacial fractures, postoperative imaging is not warranted in the absence of concerning clinical symptoms for orbital floor fractures.

## Methods

After receiving Institutional Review Board approval (Pro00066190), records were reviewed for patients seen at a single medical institution from 2005 to 2015 who underwent operative management of orbital floor fractures. Patients who experienced involvement of the ZMC were also included in this study. Patients were excluded if they either experienced concurrent craniomaxillofacial trauma beyond orbital floor and ZMC involvement, or underwent nonoperative management.

Variables of interest included patient demographic data, mechanism of injury, days from initial presentation to fracture repair, surgical specialty of the attending provider, pre- and postoperative imaging data, operative and postoperative complications, and revision surgery rates within 30 days of the initial operation. Imaging studies included in the analysis were limited to those that involved the maxillofacial bones. No definitive clinical protocol exists at this institution for obtaining postoperative imaging following the repair of orbital floor fractures. Thus, to determine if postoperative imaging was routine versus symptomatically indicated, operative records were reviewed and the reasoning behind the request for postoperative imaging was assessed. Time from initial presentation to fracture repair was categorized as  $\leq 2$ ,  $>2$  to  $\leq 14$ , or  $>14$  days, as per orbital fracture management guidelines that address indications for surgery prior to resolution of local edema.<sup>11</sup> All intra- and postoperative complications were compared across the presence and absence of postoperative imaging. Concerning postoperative complications included blurred vision, persistent diplopia, enophthalmos, eye pain, limited ocular motility, fever, and mental status change. In the

absence of a defined institutional protocol, the decision whether to obtain postoperative imaging and/or revision surgery was made by the attending surgeon (**► Fig. 1**).

## Statistical Analysis

Orbital floor fracture cases were separated into two pairs of cohorts based on fracture type (i.e., isolated orbital floor and ZMC involvement) and the presence and absence of postoperative imaging. Both cohorts were analyzed with respect to the following factors: patient demographics, mechanism of injury, time from presentation to operation, specialty of the attending surgeon, and number of preoperative images obtained. Continuous factors were analyzed between cohorts using logistic regression, and categorical factors using chi-squared analysis with Fisher's exact test at  $\alpha = 0.05$ .

## Results

A total of 139 patients met inclusion criteria. Of these, 64 patients (46%) presented with isolated orbital floor fractures, and 75 patients (54%) presented with orbital floor fractures with ZMC involvement. Overall, patients were predominately male (67%), with a mean age of 38 years (range, 5–82). Racial demographics are shown in **► Table 1**. On average, each patient underwent 1.8 (range, 1–3) preoperative imaging studies of the facial skeleton. The majority of cases with multiple preoperative images of the facial skeleton consisted of facial computed tomography (CT) scans ordered in addition to an initial trauma work-up that included a head CT scan. Motor vehicle collision (MVC) and assault were the two most common mechanisms of injury, comprising 80% of all orbital floor fractures. Regarding the timing of surgical repair following the injury, 67 (48%) patients underwent surgical repair of their injury within 2 days of their initial presentation, 64 (46%) had surgery 3 to 14 days after presentation, and 8 (6%) received surgery more than 2 weeks after presentation.



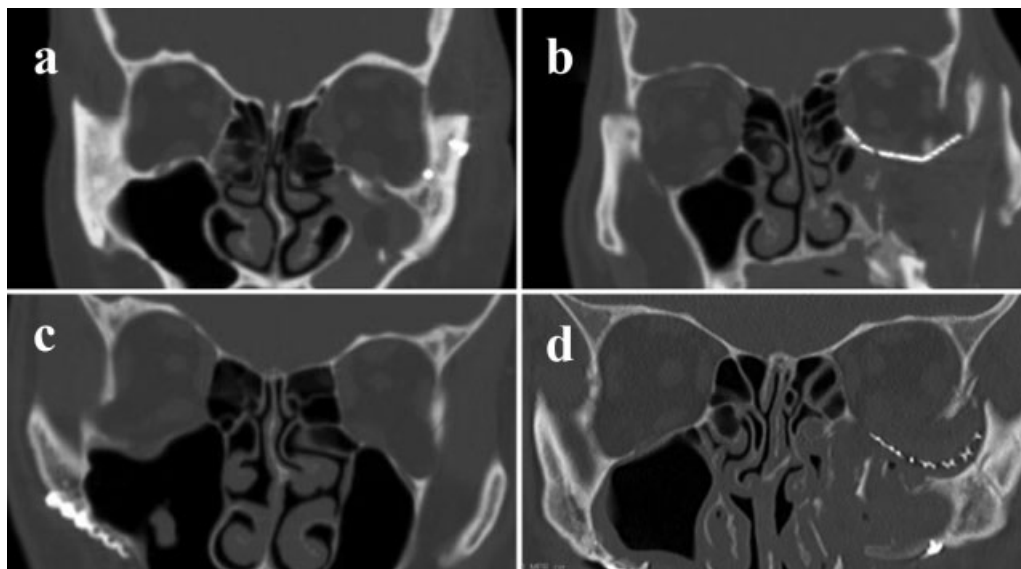

**Fig. 1** Coronal views of postoperative computed tomography facial scans are shown for patients without (a, b) and with (c, d) postoperative complications.

**Table 1** Comparison of patient demographics in cases that did and did not use postoperative imaging

Postoperative imaging	Ordered (n = 54)		Not ordered (n = 85)		p-Value
	n	%	n	%	
Age					
Mean	42	–	36	–	0.06
SD	15	–	16	–	
Gender					
Male	36	67	57	67	0.96
Female	18	33	28	33	
Race					
White	28	52	41	48	0.67
African American	19	35	28	33	
Asian	0	–	2	2	
Hispanic	0	–	7	8	
Other/declined	7	13	7	8	
Fracture type					
Isolated orbital floor	12	22	52	61	<0.001 <sup>a</sup>
Orbital + ZMC	42	78	33	39	
Mechanism of injury					
MVC	26	48	37	44	0.61
Assault	17	31	31	36	
Fall	6	11	14	16	
GSW	4	2	0	–	
Sports related	0	–	3	3	
Other	1	7	0	–	
Time from injury to operation					
≤ 2 d	21	39	46	54	0.84
> 2 d	33	61	39	46	
Surgical specialty					
Plastic surgery	45	83	55	65	0.01 <sup>a</sup>
H&N surgery	9	17	30	35	

Abbreviations: GSW, gunshot wound; H&N, head and neck; MVC, motor vehicle collision; SD, standard deviation; ZMC, zygomaticomaxillary.

Postoperative imaging was ordered for 54 (39%) patients. The most common postoperative imaging study ordered was facial CT ( $n = 42$ ), followed by brain CT ( $n = 15$ ), skull X-ray ( $n = 7$ ), magnetic resonance imaging (MRI) of the orbit ( $n = 1$ ), and orthopantomogram imaging ( $n = 1$ ). The single case of postoperative MRI orbital imaging was obtained to visualize the soft tissues of the orbital cavity in the context of limited ocular motility concerning for entrapment. Postoperative imaging was obtained secondary to concerning clinical symptoms in 16 of 54 (30%) cases. As shown in ►Table 2, concerning clinical symptoms included oculomotor dysfunction ( $n = 6$ ), persistent edema (including

**Table 2** Reasons for obtaining postoperative imaging ( $n = 54$ )

Indication	n	%
Routine imaging per protocol	38	70
Postoperative clinical exam		
Oculomotor deficit	6	11
Persistent edema	3	6
Altered mental status	3	6
Visual field deficits	2	4
Lagophthalmos or ptosis	2	4
Persistent pain with ocular motion	1	2
Malocclusion	1	2

Note: Postoperative imaging was ordered for more than one indication for two patients.

**Table 3** Comparison of imaging practices and outcomes in cases that did and did not use postoperative imaging

Postoperative imaging	Ordered (n = 54)		Not ordered (n = 85)		p-Value
	n	%	n	%	
Preoperative imaging studies					
1	10	19	24	28	0.17
2	40	74	57	67	
3	4	7	4	5	
Postoperative complications					
Yes	17	31	8	9	0.001 <sup>a</sup>
No	37	69	77	91	
Intraoperative complications					
Yes	0	–	1	1	
No	54	100	84	99	
Revision surgery					
Yes	4	7	0	–	
No	50	93	85	100	

enophthalmos;  $n = 3$ ), altered mental status ( $n = 3$ ), visual field deficits ( $n = 2$ ), lagophthalmos ( $n = 2$ ), persistent pain with ocular motion ( $n = 1$ ), and malocclusion in the setting of ZMC involvement ( $n = 1$ ). The remaining 38 (70%) cases that received postoperative imaging did so with no clear clinical indication. Two of these 38 (5%) cases revealed concerning findings in the absence of postoperative symptoms: one previously undetected left zygomatic arch fracture and one instance concerning for interval increase of intra-orbital hematoma. Neither case resulted in a second surgery. The decision to obtain postoperative imaging was not significantly associated with age, gender, race, mechanism of injury, time from presentation to operative, or the number of preoperative imaging studies obtained (►Tables 1 and 3).

Out of 54 patients who underwent postoperative imaging, 4 (7%) patients underwent subsequent surgical revision within 30 days of the initial operation (►Table 3). In the first case, postoperative enophthalmos and visual field deficits prompted CT imaging that revealed herniation of the inferior rectus muscle into the left maxillary sinus. Open reduction was subsequently performed and the orbital floor was reconstructed using an iliac crest bone graft. In the second case, postoperative enophthalmos and lagophthalmos prompted CT imaging that revealed no entrapment but showed lateral displacement of the ZMC attributed to significant edema during the original operation. Revision open reduction and internal fixation of the orbital floor fracture and ZMC complex fracture were performed. The third case involved postoperative medial rectus dysfunction on clinical exam with subsequent CT imaging that showed impingement of the left medial and inferior rectus muscles by the medial flange of the orbital implant. Re-exploration of the orbital floor fracture with repositioning of the implant was performed, with postrevision positioning confirmed by a low-dose CT orbit scan. The fourth case involved postoperative ocular pain with severely limited ocular range of motion. A CT scan demonstrated transection of the inferior rectus muscle by the orbital plate, which was removed during a revision orbitotomy procedure that included inferior rectus muscle repair.

Postoperative imaging was more commonly obtained for orbital floor fractures involving the ZMC than isolated fractures ( $p < 0.001$ ) (►Table 3). Despite the significantly higher number of postoperative imaging studies obtained for orbital + ZMC fractures ( $p < 0.001$ ), there were no observed differences in postoperative complications or patient demographics between isolated orbital floor and orbital + ZMC fractures (►Tables 4 and 5). Isolated orbital floor fractures were more often secondary to assault, whereas ZMC involvement was more commonly associated with MVC ( $p = 0.009$ ) (►Table 4).

When examining differences in practice patterns by specialty, postoperative imaging was more frequently obtained by plastic surgeons, as compared with head and neck surgeons ( $p < 0.01$ ). Plastic surgeons performed 100 orbital fracture repairs compared with 39 by head and neck surgeons. From plastic surgery, 20 (20%) cases developed postoperative complications. Of these, 13 (65%) had imaging obtained. Comparatively, head and neck surgeons noted postoperative complications in five (13%) cases, and three (60%) had postoperative imaging.

Of the 67 (48%) patients who underwent surgical repair within 2 days of their initial presentation, 10 of 67 (15%) experienced postoperative complications with 2 patients requiring revision surgery. Postoperative imaging was ordered in 21 of 67 (31%) patients. Comparatively, postoperative complications were present in 15 of 64 (23%) of patients who underwent surgical repair 3 to 14 days after presentation with 1 patient requiring revision surgery. Postoperative imaging was ordered in 30 of 64 (47%) patients. None of the eight patients who underwent surgery more than 14 days following initial presentation experienced postoperative complications or revision surgery. Postoperative imaging was ordered in three of eight (38%) patients.

**Table 4** Comparison of patient demographics across isolated and complex orbital fractures

	Isolated orbital		Orbital + ZMC		p-Value
	N	%	n	%	
Age					
Mean	36	–	40	–	0.15
SD	17	–	15	–	
Gender					
Male	41	64	52	69	0.51
Female	23	36	23	31	
Race					
White	27	42	42	56	0.1
African American	29	45	18	24	
Asian	6	9	1	1	
Hispanic	2	3	0	0	
Other/declined	0	0	14	19	
Mechanism of injury					
MVC	21	33	42	56	0.009 <sup>a</sup>
Assault	30	47	18	24	
Fall	9	14	11	15	
GSW	0	–	4	5	
Sports related	3	5	0	–	
Other	1	2	0	–	
Time from injury to operation					
≤ 2 d	27	40	40	53	0.84
> 2 d	37	60	35	47	
Surgical specialty					
Plastic surgery	37	60	63	84	<0.001 <sup>a</sup>
H&N surgery	27	40	12	16	

Abbreviations: GSW, gunshot wound; H&N, head and neck; MVC, motor vehicle collision; SD, standard deviation; ZMC, zygomaticomaxillary.

## Discussion

Postoperative imaging of maxillofacial fractures has been shown to offer no additional benefits in the clinical management of asymptomatic patients. However, the clinical utility of postoperative imaging has never been evaluated in the context of orbital floor fractures. This study found that postoperative imaging does not affect the clinical management of asymptomatic patients following orbital floor fracture repair.

The study shows that postoperative imaging was most commonly ordered in the absence of concerning clinical symptoms such as oculomotor dysfunction or persistent edema. Furthermore, of those patients who underwent postoperative imaging, there were no subsequent surgical revisions or changes in clinical management as a result of the imaging obtained. The majority of patients who underwent orbital floor fracture repair were asymptomatic after surgery. By limiting

**Table 5** Comparison of imaging practices and outcomes across isolated and complex orbital fractures

	Isolated orbital		Orbital + ZMC		p-Value
	n	%	n	%	
Preoperative imaging studies					
1	17	27	17	23	0.74
2	43	67	54	72	
3	4	6	4	5	
Postoperative CT imaging					
Routine	6	10	32	43	<0.001*
Per symptoms	6	10	10	13	
None	52	81	33	44	
Postoperative complications					
Yes	10	16	15	20	0.5
No	54	84	60	80	
Intraoperative complications					
Yes	1	2	0	–	
No	63	98	75	100	
Revision surgery					
Yes	1	2	3	5	
No	63	98	72	95	

Abbreviations: CT, computed tomography; ZMC, zygomaticomaxillary.

postoperative imaging to patients who demonstrate concerning clinical symptoms, providers may help reduce patient costs, better allocate health care resources, and prevent unnecessary exposure to radiation.<sup>12</sup> In the context of symptomatic patients, the discretion of the surgeon should continue to guide the decision to pursue orbital fracture repair.

The potential overuse of postoperative imaging should also be addressed for orbital floor fractures with ZMC involvement, which represents the largest group of complex orbital fractures.<sup>13</sup> The larger proportion of postoperative imaging observed in the orbital + ZMC cohort may be explained by a greater concern to evaluate plate placement in complex orbital floor fractures. However, it should be noted that the increased incidence of postoperative imaging in the orbital + ZMC cohort did not correspond to an increase in complications or surgical revisions. Previous studies have shown that complex mandibular fractures with ZMC involvement demonstrate similar rates of postoperative complications to isolated mandibular fractures, and that the decision to pursue postoperative surgical revision is not influenced by postoperative imaging in the absence of clinical symptoms. Uniformly, these studies recommend against routine postoperative imaging in asymptomatic patients.<sup>2–4</sup> As isolated and complex orbital floor fractures have been shown to demonstrate similar outcomes, the findings of this study—and previous studies—suggest that in both settings, a restricted approach be taken to postoperative imaging of the asymptomatic patient.<sup>2–4,7</sup>

Current guidelines for the management of orbital floor fractures do not address postoperative imaging.<sup>14,15</sup> However, differences in the management (i.e., operative thresholds) of orbital floor fractures among surgical specialties have been addressed.<sup>16,17</sup> Plastic surgeons and head and neck surgeons have demonstrated similar diagnostic accuracy when assessing CT scans for maxillofacial trauma,<sup>18</sup> further supporting the feasibility of standardizing postoperative imaging guidelines for orbital floor fractures across surgical specialties.

A review of intraoperative imaging practices demonstrated intraoperative revision reduction rates for orbital and ZMC fractures of 9 and 18%, respectively,<sup>19</sup> with a recent report showing a 44% intraoperative revision rate for orbital fractures.<sup>20</sup> Reported intraoperative reduction rates are higher than the revision surgery rates in reports of postoperative imaging following facial fracture repair,<sup>1–7</sup> which are consistent with the revision surgery rate of the current report (3%). Postoperative imaging findings in asymptomatic patients did not account for this discrepancy.

Preoperative imaging practices may represent an additional area where unnecessary imaging can be mitigated, as multiple preoperative imaging studies of the maxillofacial bones including radiographs and MRI are likely redundant. When obtained without concurrent facial CTs, head CTs have a 90% sensitivity and 95% specificity when screening trauma patients for maxillofacial fractures,<sup>21</sup> and are the preferred method of imaging for providers managing orbital floor fractures.<sup>10,22,23</sup> Head CTs and facial CTs are commonly obtained together per institutional trauma protocols that recommend whole-body CT (WBCT) imaging at specified trauma levels.<sup>24</sup> In meta-analysis, WBCT imaging reduced all-cause mortality (pooled odds ratio, 0.66) and duration of emergency room stay (mean difference, 28 minutes) as compared with selective CT imaging;<sup>25</sup> however, whether WBCT was directly responsible for this difference in mortality remains debated. Predictive factors for the presence of maxillofacial fractures have been determined in the setting of WBCT for trauma.<sup>26</sup> Identifying predictive factors for orbital fracture types may prove similarly useful. Further studies of the significant associations of isolated orbital floor fractures to assault, and orbital + ZMC fractures to MVCs, may help maintain accurate pretest probabilities for orbital fracture types in the absence of multiple preoperative imaging studies of the maxillofacial bones.

### Limitations

This study has limitations, many of which are inherent to its retrospective design. Providers who routinely order postoperative imaging might have done so in the presence of concerning clinical symptoms without denoting specific indications in the imaging orders. To limit this potential source of error, all perioperative records were reviewed to search for concerning symptoms noted elsewhere. Postoperative assessment of structural (e.g., enophthalmos) and direct visual (diplopia, blurred vision, etc.) can be subjective as a means to assess the anatomic correctness of orbital fracture repair. In addition, these data were obtained at a single institution where ophthalmic surgeons do not routinely manage orbital floor fractures, limiting the generalizability of these findings to such settings. This series



spans a 10-year period and may be prone to evolving patterns in patient selection and clinical practice not captured herein. Regarding the statistical analysis, this study is not adequately powered for stratification across patient cohorts, and institutional bias may be present. This analysis primarily showed where “positive” CT scans changed postoperative clinical management. The clinical utility of postoperative imaging may be understated because the degree to which “negative” CT scans might have prevented revision surgery cannot be retrospectively determined. Moreover, the educational benefits and clinical indications beyond orbital floor fractures that might influence a provider’s decision to obtain postoperative imaging were beyond the scope of this study.

## Conclusion

Postoperative imaging is likely indicated in the presence of concerning clinical symptoms. In the absence of concerning postoperative symptoms, however, imaging alone does not appear to influence the postoperative clinical management of orbital floor fractures.

### Disclosure

Research reported in this article was supported by the National Institutes of Health under Award Numbers 5T32 DC013018-03 and UL1TR001117. The content is solely the responsibility of the authors and does not necessarily represent the official views of the National Institutes of Health. Portions of this work were presented at the American Academy of Otolaryngology–Head and Neck Surgery Annual Meeting (September 18–21, 2016).

### Note

We have no competing interests.

## References

- Bali N, Lopes V. An audit of the effectiveness of postoperative radiographs—do they make a difference? *Br J Oral Maxillofac Surg* 2004;42(04):331–334
- Chandramohan J, McLoughlin PM. Fractures of the mandible and zygomatic complex: postoperative radiographs are not necessary. *Br J Oral Maxillofac Surg* 2007;45(01):90
- Crighton LA, Koppel DA. The value of postoperative radiographs in the management of zygomatic fractures: prospective study. *Br J Oral Maxillofac Surg* 2007;45(01):51–53
- Durham JA, Paterson AW, Pierse D, et al. Postoperative radiographs after open reduction and internal fixation of the mandible: are they useful? *Br J Oral Maxillofac Surg* 2006;44(04):279–282
- Jain MK, Alexander M. The need of postoperative radiographs in maxillofacial fractures—a prospective multicentric study. *Br J Oral Maxillofac Surg* 2009;47(07):525–529
- Ogden GR, Cowpe JG, Adi M. Are post-operative radiographs necessary in the management of simple fractures of the zygomatic complex? *Br J Oral Maxillofac Surg* 1988;26(04):292–296
- van den Bergh B, Goey Y, Forouzanfar T. Postoperative radiographs after maxillofacial trauma: sense or nonsense? *Int J Oral Maxillofac Surg* 2011;40(12):1373–1376
- Aldekhayel S, Aljaaly H, Fouda-Neel O, Shararah AW, Zaid WS, Gilardino M. Evolving trends in the management of orbital floor fractures. *J Craniofac Surg* 2014;25(01):258–261
- Sloan BH. Orbital floor blow-out fractures. *Clin Experiment Ophthalmol* 2004;32(01):3–4
- Christensen BJ, Zaid W. Inaugural survey on practice patterns of orbital floor fractures for American Oral and Maxillofacial Surgeons. *J Oral Maxillofac Surg* 2016;74(01):105–122
- Jordan DR, Allen LH, White J, Harvey J, Pashby R, Esmaeli B. Intervention within days for some orbital floor fractures: the white-eyed blowout. *Ophthal Plast Reconstr Surg* 1998;14(06):379–390
- Council NR. Health Risks from Exposure to Low Levels of Ionizing Radiation: BEIR VII Phase 2. Vol 7. Washington, DC: National Academies Press; 2006
- Hwang K, You SH, Sohn IA. Analysis of orbital bone fractures: a 12-year study of 391 patients. *J Craniofac Surg* 2009;20(04):1218–1223
- Gart MS, Gosain AK. Evidence-based medicine: orbital floor fractures. *Plast Reconstr Surg* 2014;134(06):1345–1355
- Burnstine MA. Clinical recommendations for repair of isolated orbital floor fractures: an evidence-based analysis. *Ophthalmology* 2002;109(07):1207–1210, discussion 1210–1211, quiz 1212–1213
- Lelli GJ Jr, Milite J, Maher E. Orbital floor fractures: evaluation, indications, approach, and pearls from an ophthalmologist’s perspective. *Facial Plast Surg* 2007;23(03):190–199
- Anderson OA, Lee V, Singh R, Ford RL, Rose GE, Thuau H. Orbital fractures: ophthalmic or maxillofacial? *Br J Oral Maxillofac Surg* 2007;45(01):90–91
- Jarrah R, Vo V, Goenjian HA, et al. Diagnostic accuracy of maxillofacial trauma two-dimensional and three-dimensional computed tomographic scans: comparison of oral surgeons, head and neck surgeons, plastic surgeons, and neuroradiologists. *Plast Reconstr Surg* 2011;127(06):2432–2440
- van Hout WM, Van Cann EM, Muradin MS, Frank MH, Koole R. Intraoperative imaging for the repair of zygomaticomaxillary complex fractures: a comprehensive review of the literature. *J Craniomaxillofac Surg* 2014;42(08):1918–1923
- Borad V, Lacey MS, Hamlar DD, Dresner HS, Yadava GK, Schubert W. Intraoperative imaging changes management in orbital fracture repair. *J Oral Maxillofac Surg* 2017;75(09):1932–1940
- Marinero J, Crandall CS, Doezeema D. Computed tomography of the head as a screening examination for facial fractures. *Am J Emerg Med* 2007;25(06):616–619
- Exadaktylos AK, Sclabas GM, Smolka K, et al. The value of computed tomographic scanning in the diagnosis and management of orbital fractures associated with head trauma: a prospective, consecutive study at a level I trauma center. *J Trauma* 2005;58(02):336–341
- Nguyen PN, Sullivan P. Advances in the management of orbital fractures. *Clin Plast Surg* 1992;19(01):87–98
- Tillou A, Gupta M, Baraff LJ, et al. Is the use of pan-computed tomography for blunt trauma justified? A prospective evaluation. *J Trauma* 2009;67(04):779–787
- Jiang L, Ma Y, Jiang S, et al. Comparison of whole-body computed tomography vs selective radiological imaging on outcomes in major trauma patients: a meta-analysis. *Scand J Trauma Resusc Emerg Med* 2014;22:54
- Whitesell RT, Steenburg SD, Shen C, Lin H. Facial fracture in the setting of whole-body CT for trauma: incidence and clinical predictors. *AJR Am J Roentgenol* 2015;205(01):W4–10