

# Partial Ear Defects

Brent B. Pickrell, MD<sup>1</sup> Christopher D. Hughes, MD, MPH<sup>1</sup> Renata S. Maricevich, MD<sup>2</sup>

<sup>1</sup>Division of Plastic Surgery, Harvard Medical School, Boston, Massachusetts

<sup>2</sup>Division of Plastic Surgery, Michael E. DeBakey Department of Surgery, Baylor College of Medicine, Houston, Texas

Address for correspondence Renata S. Maricevich, MD, Division of Plastic Surgery, Michael E. DeBakey Department of Surgery, Baylor College of Medicine, 6701 Fannin St, CC 610.00, Houston, TX 77030 (e-mail: Renata.Maricevich@bcm.edu).

Semin Plast Surg 2017;31:134–140.

## Abstract

### Keywords

- auricular reconstruction
- ear reconstruction
- partial ear defects

Reconstruction of partial ear defects represents one of the most challenging areas within reconstructive surgery of the head and neck. Each case of auricular reconstruction is unique and warrants a systematic approach that accounts for defect size and location, the quality of the surrounding skin, patient preference, and operator experience. In this article, the authors outline different reconstructive approaches for defects of the upper-, middle-, and lower-third of the auricle. The relevant anatomy is discussed in detail. Successful outcomes in auricular reconstruction rely on the surgeon's careful analysis of the defect as well as knowledge of the different reconstructive options available.

Reconstruction of partial ear defects represents one of the most formidable challenges in reconstructive surgery of the head and neck. The exposed position of the auricle makes it a frequent site of neoplastic and traumatic injury that can result in deformity and tissue loss. A deformity or partial defect of the auricle can detract from facial aesthetics and cause significant psychological morbidity for the patient.<sup>1</sup> Indeed, the psychosocial benefit of reconstruction, whether congenital or acquired, is well-documented.<sup>1,2</sup>

Acquired deformities of the ear are most frequently caused by bite injuries (35–72%)<sup>3–5</sup> and less commonly by blunt trauma, tumors, thermal injury, and complications after otoplasty. In children, dog bites are the most common bite injuries with infection the most common overall complication.<sup>6,7</sup> In cases of blunt trauma, hematoma is the most common complication and requires prompt evacuation with bolster dressing application to prevent the dreaded cauliflower deformity.<sup>8</sup> Thermal injuries include both frostbite and burns, with an estimated 90% of facial burns involving the external ear.<sup>9</sup> Chondritis is the most common early complication after a burn of the auricle and can be severe enough to destroy the cartilage completely.<sup>10</sup>

Approximately 5 to 8% of skin cancers occur on the external ear,<sup>11</sup> with squamous and basal cell carcinomas being most common.<sup>12</sup> In comparison, auricular melanoma is relatively rare and represents only 1% of all cutaneous

melanomas.<sup>13</sup> Approximately 45 to 55% of auricular skin cancers are located on the helical rim.<sup>14</sup> They are most often seen in men due to hairstyles and vocations that leave the external ear exposed to ultraviolet radiation.

Each case of auricular reconstruction is unique and warrants a systematic approach that accounts for not only the defect size and location, but also the quality of the surrounding skin, patient preference, and surgeon experience. The various convexities and concavities of the external ear coupled with concomitant differences in rigidity and elasticity account for the wide variety of partial defects observed. In this article, we present an overview of the reconstructive options for partial auricular defects that are most commonly performed.

## Embryology of the External Ear

The external ear is formed by six mesenchymal hillocks on the first (mandibular) and second (hyoid) branchial arches (► **Fig. 1**).<sup>15</sup> The tragus, root of the helix, and superior helix arise from the first branchial arch. The antihelix, antitragus, and lobule arise from the second branchial arch. These hillocks fuse by the twelfth week of gestation and development is complete by the twentieth week. As fusion of the hillocks is complicated, developmental anomalies of the auricle are common and are frequently associated with other



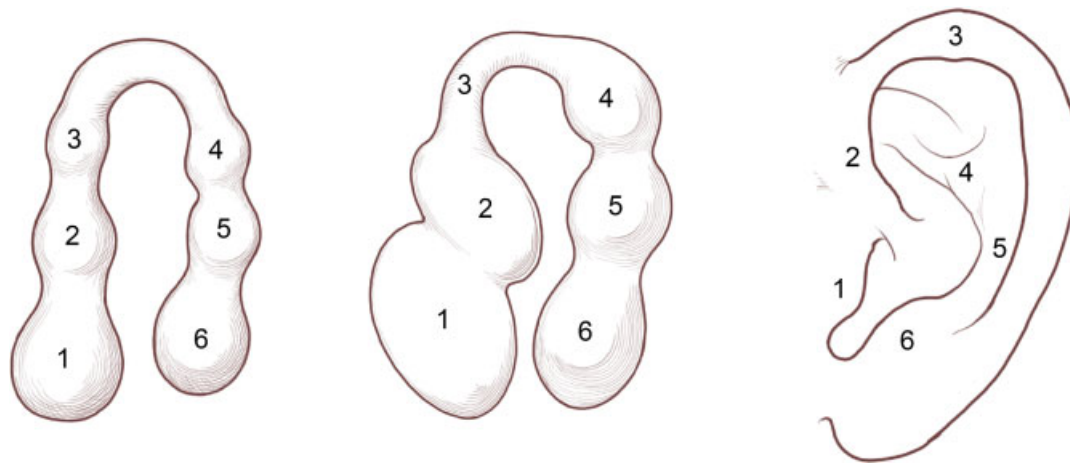

**Fig. 1** Embryology of the external ear. (Reprinted with permission from Texas Children's Hospital.)

congenital abnormalities. The external auditory meatus is derived from the first branchial cleft and is separated from the tympanic cavity by the tympanic membrane.<sup>15</sup>

The auricle is initially located in the lower neck region of the embryo. As the mandible and maxilla develop, the auricular areas are displaced dorsolaterally. It reaches its adult location by week 20.<sup>15,16</sup>

## Anatomy of the External Ear

The skeletal structure of the external ear is composed of fibrocartilage that provides mechanical support and allows for elasticity and shape retention. Cartilage is present in only the upper two-thirds of the ear with the lobule composed of fibrofatty tissue.<sup>11</sup>

The cutaneous coverage of the anterolateral surface of the auricle differs from the posteromedial surface. The anterolateral skin lacks subcutaneous tissue and is tightly adherent to the underlying perichondrium.<sup>17</sup> In contrast, the posteromedial aspect of the auricle has a thick layer of adipose tissue between the skin and perichondrium, allowing the skin to be less adherent in this area. As such, the medial auricular skin can more readily be used for skin grafts and flaps.

The superficial temporal (STAs) and posterior auricular arteries (PAAs) are the major blood supply of the auricle, and both arise from the external carotid artery.<sup>17</sup> The PAA makes a more prominent contribution to the auricle and supplies both of its anterior and posterior surfaces.<sup>18</sup> Between 3 to 7 posterior artery perforators<sup>19</sup> enter the ear at the medial aspect of the triangular fossa, cymba conchae, cavum conchae, helical root, and earlobe.<sup>20</sup> Zilinsky et al<sup>19</sup> noted that a row of constant perforators emerged together in a longitudinal line 1-cm posterior to the tragus. In approximately 7% of the population, the occipital artery supplies the posterior auricular skin.<sup>21</sup>

The STA gives off three auricular branches (upper, middle, and lower) and supplies the lateral surface of the auricle (► **Fig. 2**).<sup>17,20</sup> Recent anatomical studies suggest that the helical rim is supplied primarily by an arterial arcade formed by the upper and lower branches of the STA.<sup>22</sup> The multiple anastomoses between the STA and PAA provide the anat-

omical basis for the surplus of different auricular flaps used in reconstruction and account for auricular survival after sustaining posttraumatic defects.<sup>19</sup>

The innervation of the external ear is derived from several sources (► **Fig. 3**). The great auricular nerve (C2–3) supplies the lower lateral portion (i.e., lobule) and inferior cranial surface. The McKinney point, 6.5 cm inferior to the external auditory canal, has been described as a landmark for great auricular nerve identification.<sup>23</sup> There is a classically described bifurcating (anterior, posterior) branching pattern, but a lobular branch has been identified, frequently originating as a trifurcation.<sup>24</sup>

The auriculotemporal nerve, a branch of the third division of the trigeminal nerve (CN V<sub>3</sub>), provides sensation to the tragus and anterior portion of the auricle, along with the posterior portion of the temple.<sup>17,25</sup> It can often divide into more than one branch as it moves over the posterior portion of the zygomatic arch and travels cranially within the layers of temporoparietal fascia.<sup>25</sup> In up to one-third of patients, the auriculotemporal nerve may cross or be intertwined with the STA.<sup>25</sup>



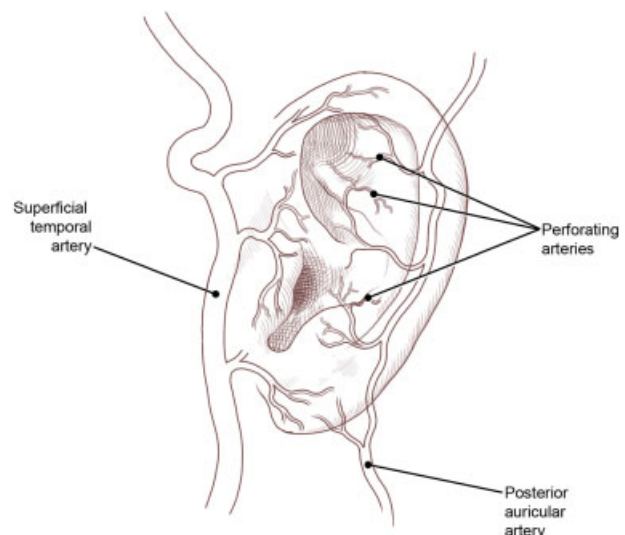

**Fig. 2** Blood supply of the external ear. (Reprinted with permission from Texas Children's Hospital.)



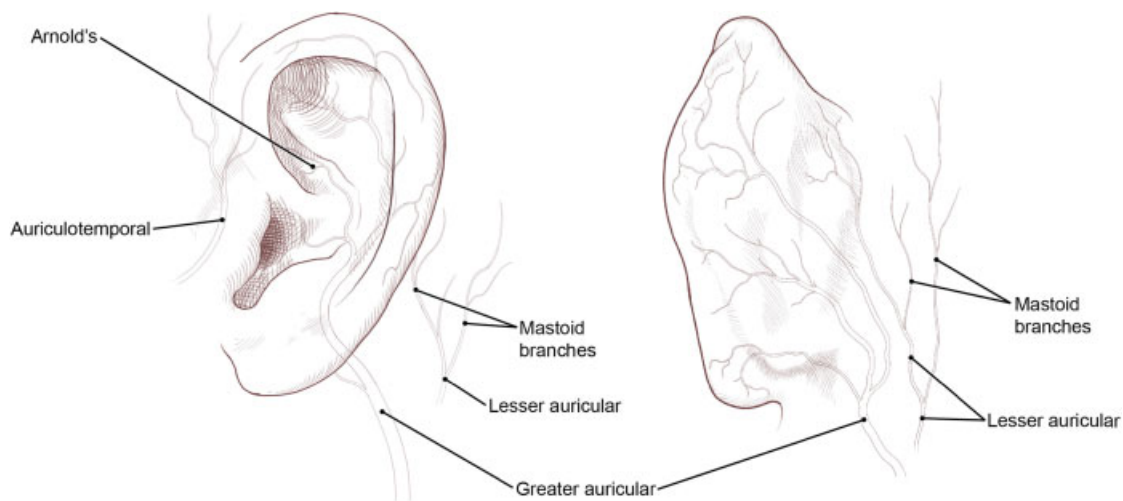

**Fig. 3** Innervation of the external ear. (Reprinted with permission from Texas Children's Hospital.)

The lesser occipital nerve supplies the superior cranial surface of the ear and arises from the lateral branch of the dorsal rami of C2–3.<sup>17</sup> Anatomical studies have traced its emergence at approximately 60 to 70 mm from the midline and 40 to 60 mm inferior to a line drawn between the lowest points of the external auditory canals.<sup>26</sup>

Arnold's nerve, also called the auricular branch of the vagus nerve (CN X), supplies the posterior inferior external auditory canal and meatus, and inferior conchal bowl.<sup>17</sup> Clinically, this nerve is not anesthetized with the typical auricular ring blockade and requires direct infiltration.<sup>27</sup>

The lymphatic drainage of the external ear correlates with its embryological development. The concha and meatus drain to the parotid and infraclavicular nodes, and the external canal and cranial surface of the auricle drain to the mastoid and infra-auricular cervical nodes.<sup>28</sup>

### Normal Auricular Architecture

Achieving proper orientation and positioning of the reconstructed ear is critical for a successful outcome. Understanding anthropometric data and normal aesthetic relationships can assist in preoperative planning and assessment, particularly if both ears are injured.

The average adult ear is 55 to 65 mm long and has a width approximately 55% of its length (→ **Fig. 4**).<sup>29</sup> The superior level of the ear should match the level of the superior tarsal crease, and the most inferior point of the lobule should align with the subnasale.<sup>30,31</sup> Up to 10% of the population has evidence of asymmetry of the ear level, but this is often too subtle to detect visually.<sup>32</sup> The helical rim protrudes 1 to 2 cm from the scalp<sup>33</sup> with the angle of protrusion averaging 21 to 25 degrees.<sup>34</sup> The degree of protrusion can vary up to 5 degrees in 25% of people.<sup>35</sup> Lastly, the long axis of the ear is tilted posteriorly at an angle of approximately 20 degrees from the vertical.

### General Reconstructive Principles

The fundamental goals of partial auricular reconstruction are to achieve symmetry with the contralateral ear and establish a

stable construct to support eyewear and certain hearing devices. Successful repair requires both careful analyses of the defect and surrounding tissue and a systematic approach to the reconstruction.<sup>36</sup> The location, size, and vascularity of the defect will significantly influence the operative plan and reconstructive options. Three-dimensional considerations must also be accounted for to reconstruct an ear that matches the unaffected contralateral ear in size, shape, and orientation.

Prior to reconstruction, patient-specific factors should be identified and addressed. The surgeon should elicit the patient's expectations and any comorbidities that may preclude lengthy or multistaged operations. Some patients, particularly the elderly or critically ill, may be best treated conservatively out of necessity or patient preference. Levin et al<sup>37</sup> evaluated secondary intention healing of full-thickness auricular defects after Mohs surgery and found all wounds to heal within 10 weeks and reported that exposed cartilage was not a contraindication to healing by secondary intention.

Although classification systems for microtia are well-described, partial traumatic auricular defects are less well-categorized.<sup>38</sup> Some authors divide traumatic injuries into defects of cutaneous coverage, with or without intact cartilage, and full-thickness defects.<sup>30</sup> The most popular classification for full-thickness traumatic ear defects is anatomical.<sup>39</sup>



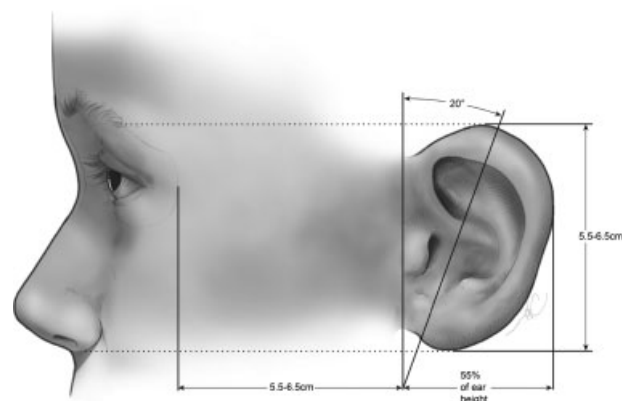

**Fig. 4** Anthropometric measure of the external ear. (Reprinted with permission from Texas Children's Hospital.)



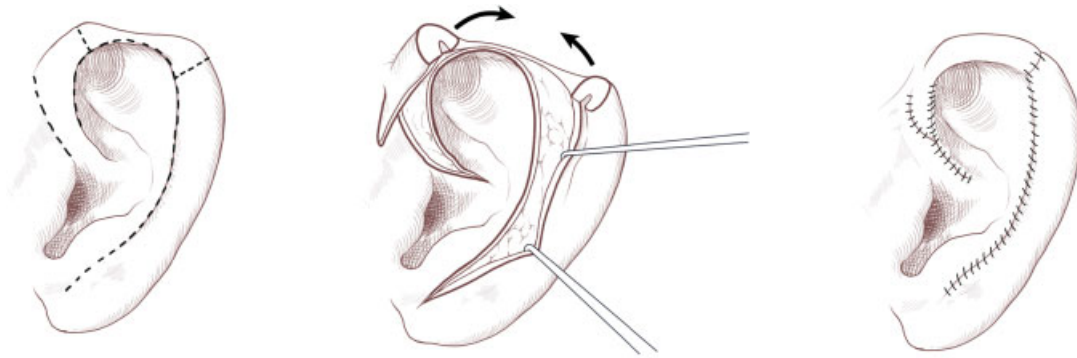

**Fig. 5** Antia-Buch procedure. (Reprinted with permission from Texas Children's Hospital.)

## Upper-Third Defects

Anatomically, the upper third of the auricle is delineated by the line drawn parallel to the Frankfort horizontal line through the superior edge of the concha cyma. The visibility of the superior third of the ear makes it a particularly noticeable area for both marginal and nonmarginal defects. For patients that wear eyeglasses, the structural integrity of the superior portion of the ear is critical to be re-established. The specific technique chosen in each case depends on the size and depth of the defect and how much local skin remains for the reconstruction.

Small full-thickness defects (< 1.5 cm) of the helix and antihelix in this area can be repaired by conversion to a wedge-shaped resection followed by primary layered closure. The wedge excision is best suited for rim defects less than 15% of the auricular height.<sup>40</sup> Burow's triangles of skin and cartilage on either side of the wedge may need to be excised to permit closure without subsequent ear distortion. Although wedge excision does decrease the vertical height of the ear, the difference is often inconspicuous.<sup>30</sup> The unilateral or bilateral Antia-Buch chondrocutaneous advancement flap<sup>41</sup> is also particularly well-suited for small helical rim upper-third defects (►Fig. 5).<sup>42</sup> In this single-stage technique, flaps are created by mobilizing the helix from the scapha through an incision in the helical sulcus that extends through the anterior skin and cartilage. The posterior auricular skin superficial to the perichondrium is undermined until the entire helix is hanging as a chondrocutaneous flap on the posterior skin. The flap is perfused via the posterior arterial

network. Benefits of the Antia-Buch technique include superior cosmesis, technical simplicity, preserved auricular anatomical landmarks, and a low risk of flap necrosis.<sup>43</sup>

For reconstruction of defects up to 2.5 cm, crescentic or star excisions can be used to allow for distribution of tension throughout the auricle (►Fig. 6).<sup>8</sup> To further avoid ear distortion, the apex of the wedge resection may be extended into the concha and point to the root of the helix, if possible. Composite grafts from the contralateral ear are another option for helical rim defects of this size. A full-thickness wedge of skin and cartilage is harvested from the contralateral ear and is sewn into the defect by reapproximating all three layers. To minimize the risk of graft necrosis, the harvested wedge should be one-half the size of the defect and should not be larger than 1.5 cm. This technique allows reduction of the contralateral ear to maintain some symmetry.<sup>11</sup> The Antia-Buch chondrocutaneous advancement flap may also be utilized for medium-sized helical rim defects, with the additional advancement of the flaps achieved by using a V-Y island advancement of the root of the helix.<sup>30</sup> Although initially described for helical rim defects up to 2 cm, one study reported good results in defects up to 2.8 cm with the Antia-Buch technique.<sup>43</sup> Several additional modifications of the Antia-Buch method have been described.<sup>11,44–49</sup> When the defect extends from the helical rim into the hollow of the scapha, the Antia-Buch technique can be combined with crescent-shaped chondrocutaneous excisions on either side of the defect, preserving posterior perichondrium and skin,<sup>48</sup> or with a postauricular pull-through flap.<sup>49,50</sup>



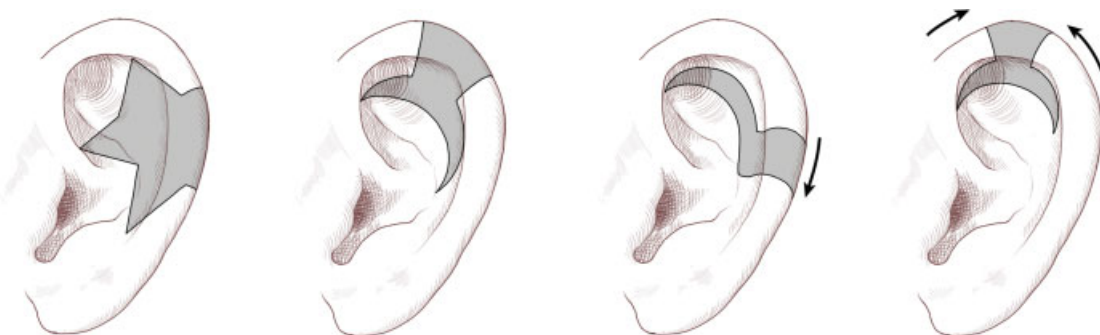

**Fig. 6** Varied techniques for crescentic and star excision depending on the exact helical defect location. (Reprinted with permission from Texas Children's Hospital.)



For defects > 2.5 cm and confined to the helical rim, multi-staged pre- or postauricular tubed flaps can be considered. In the first (delay) stage, a tube is created from either pre- or postauricular skin and remains attached to the superior and inferior poles for approximately 3 weeks. In the second stage, there is a division of either the superior or inferior pedicle with attachment to one end of the helical defect. In the third stage, there is a division of the remaining pedicle and flap inset with the opening of the tube. In situations where there is a skin deficit, composite pedicled flaps can be used such as those described by Davis<sup>51</sup> and Orticochea.<sup>52</sup> The Davis flap is based at the root of the helix and is transposed to the marginal defect. The anterior skin and cartilage of the conchal bowl are dissected away from the posterior skin, and the rotated superiorly. A full-thickness postauricular skin graft is required to fill the donor site. In comparison, the Orticochea flap is based on the caudal part of the helix. Yotsuyanagi et al devised an alternative reconstructive technique that uses a combination of several flaps.<sup>53</sup> A chondrocutaneous flap is raised from the conchal bowl and is advanced into the defect to provide cartilage support and anterior skin coverage. A postauricular flap is transposed to provide posterior skin coverage of the wound. A full-thickness skin graft is then used to cover the postauricular defect.

Major losses in the superior third will require a new cartilaginous framework and utilize many of the principles applied in microtia reconstruction. Donor cartilage can be obtained from the contralateral conchal bowl, nasal septum, or rib.<sup>11</sup> After the autologous cartilage has been shaped, temporoparietal fascia (TPF) can be harvested from the ipsilateral scalp, tunneled into the superior auricular sulcus, and then draped over the cartilage framework.<sup>11</sup> Alternatively, the TPF can be harvested from the contralateral scalp and transferred as a free flap. The TPF is thin, pliable, and highly vascular; it is most frequently based on the posterior branch of the STA.<sup>11</sup> A split- or full-thickness skin graft is then applied over the fascia to complete the reconstruction.

### Middle-Third Defects

Reconstruction of middle-third defects relies on similar principles to those of the upper third. The structural support of the middle third is not as functionally critical for eyeglass support; thus, reconstructive options are often fewer and more straightforward. Smaller defects (< 1.5 cm) can be managed with wedge excision and direct closure. Some authors have advo-

cated for the inclusion of accessory triangle excisions in the scaphoid fossa and cavum conchae to prevent subsequent contour deformity following reconstruction.

Middle-third defects too large (2.0–2.5 cm) to be amenable to wedge excision and direct closure can be addressed via chondrocutaneous advancement flaps similar to those employed in upper-ear defects.<sup>41</sup> Alternatively, large middle-third defects can be reconstructed with a two-stage posteriorly based retroauricular flap and autologous cartilage graft (►Fig. 7). The comparatively thinner and more pliable postauricular skin in the middle third of the ear allows for greater applicability in retroauricular flap coverage. In the first stage, a cutaneous advancement flap is created from the posterior scalp and advanced over the lateral aspect of the defect.<sup>30</sup> Septal or conchal cartilage is implanted beneath the advancement flap during this initial procedure. During the second stage, the flap is divided from the scalp and then folded to cover the medial aspect of the cartilage graft.<sup>30</sup> If unable to be closed primarily, a skin graft is used to cover the postauricular donor site.

### Inferior-Third Defects

The lobule comprises the lower third of the auricle and is uniquely devoid of a cartilage framework. The lobule constitutes an important aesthetic landmark and, as in other ear defects, defect size often dictates the most appropriate method of reconstruction. Lobular defects can arise from trauma, neoplasms, congenital deformities, keloids, burns, or gauge defects, and are most frequently seen among patients who wear earrings (►Fig. 8).

The relative soft tissue mobility and redundancy of the lower ear can often allow for direct closure of small, soft tissue only defects in this region. Defects comprising nearly 50% of the lobule may be closed directly with minimal resultant deformity.<sup>30</sup> Most lobule defects can be comfortably performed under local anesthesia in the office setting or emergency department.

A special note should be made regarding split earlobe defects resulting from earring trauma. Although this represents a small defect in the overall scheme of auricular reconstruction, it is one of the most common referrals to the otolaryngologist or plastic surgeon.<sup>54</sup> Partial tears in the body of the lobule itself can often be excised and closed directly. Others advocate for conversion to a complete tear to avoid a pointed lobule after repair. Complete tears through the lobular border can be repaired in a variety of ways,



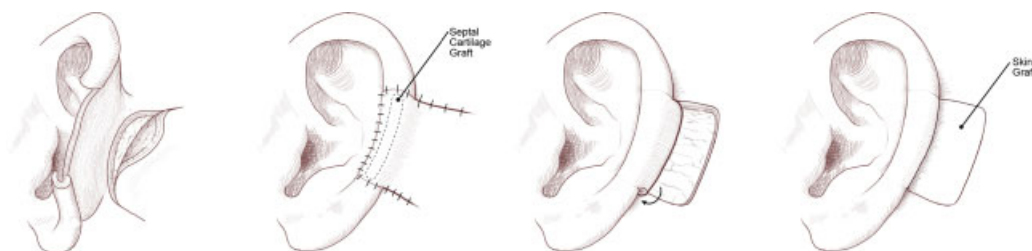

**Fig. 7** Staged postauricular and autologous cartilage graft reconstruction for large middle-third defects. (Reprinted with permission from Texas Children's Hospital.)



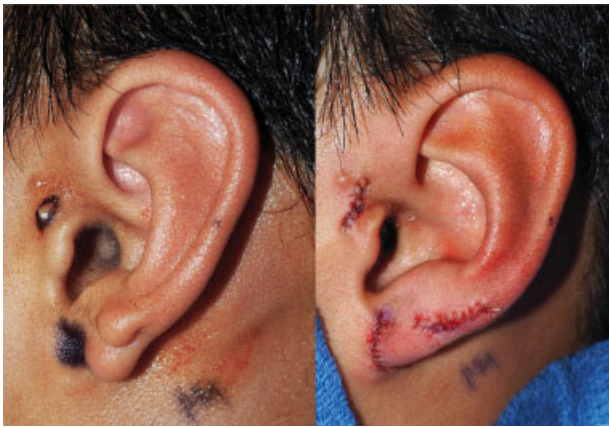

**Fig. 8** Congenital earlobe deformity.

including z-, l-, or v-plasty with wedge resection.<sup>55,56</sup> Typically, de-epithelialization of the cleft border and primary approximation will provide a durable and cosmetically acceptable repair without lobular distortion.

For larger or total lobular defects, many authors recommend staged reconstruction with autologous cartilage grafting using either conchal or septal cartilage. Cartilage helps to resist wound contracture and prevent contour deformity of the reconstructed lobule.<sup>44</sup> Using a 2-stage approach, a shaped piece of cartilage is first buried in a subcutaneous pocket below the auricle. About 6 weeks later, the segment is then typically elevated with its overlying skin as a composite graft and advanced into the lobule location. The posterior side of the graft is then skin grafted.

Fat grafting for lobular augmentation is very useful for volume asymmetry.

## Conclusion

Reconstruction of partial ear defects remains a challenging, but rewarding aspect of facial reconstructive surgery. Consideration must be given not only to the defect size and location, but also to the quality and availability of the surrounding tissues. The principles of microtia reconstruction should be applied in situations of significant auricular loss. Successful outcomes in partial auricular reconstruction rely on an appreciation for the uniqueness of each defect and thorough knowledge of the anatomy of reconstructive options.

## References

- 1 Horlock N, Vögelin E, Bradbury ET, Grobbelaar AO, Gault DT. Psychosocial outcome of patients after ear reconstruction: a retrospective study of 62 patients. *Ann Plast Surg* 2005;54(05):517–524
- 2 Steffen A, Klaiber S, Katzbach R, Nitsch S, König IR, Frenzel H. The psychosocial consequences of reconstruction of severe ear defects or third-degree microtia with rib cartilage. *Aesthet Surg J* 2008;28(04):404–411
- 3 Harris PA, Ladhani K, Das-Gupta R, Gault DT. Reconstruction of acquired sub-total ear defects with autologous costal cartilage. *Br J Plast Surg* 1999;52(04):268–275

- 4 Steffen A, Katzbach R, Klaiber S. A comparison of ear reattachment methods: a review of 25 years since Pennington. *Plast Reconstr Surg* 2006;118(06):1358–1364
- 5 Pearl RA, Sabbagh W. Reconstruction following traumatic partial amputation of the ear. *Plast Reconstr Surg* 2011;127(02):621–629
- 6 Elsayh NI. Acquired ear defects. *Clin Plast Surg* 2002;29(02):175–186, v–vi
- 7 Talan DA, Citron DM, Abrahamian FM, Moran CJ, Goldstein EJ; Emergency Medicine Animal Bite Infection Study Group. Bacteriologic analysis of infected dog and cat bites. *N Engl J Med* 1999;340(02):85–92
- 8 Janis JE. *Essentials of Plastic Surgery*. 2nd ed. Boca Raton, FL: CRC Press; 2014
- 9 Anniko M, Bernal-Sprekelsen M, Bonkowsky V, Bradley PJ, Iurato S. *Otorhinolaryngology, Head and Neck Surgery*. Heidelberg, Germany: Springer; 2010
- 10 Crumley RL, Abemayor E. Burn of the auricle. *Head Neck* 1992;14(03):243–246
- 11 Shonka DC Jr, Park SS. Ear defects. *Facial Plast Surg Clin North Am* 2009;17(03):429–443
- 12 Sand M, Sand D, Brors D, Altmeyer P, Mann B, Bechara FG. Cutaneous lesions of the external ear. *Head Face Med* 2008;4:2
- 13 Hudson DA, Krige JE, Strover RM, King HS. Malignant melanoma of the external ear. *Br J Plast Surg* 1990;43(05):608–611
- 14 Blake GB, Wilson JS. Malignant tumours of the ear and their treatment. I. Tumours of the auricle. *Br J Plast Surg* 1974;27(01):67–76
- 15 Sadler TW. *Langman's Medical Embryology*. 12th ed. Philadelphia, PA: Lippincott Williams & Wilkins; 2012
- 16 Kelley PE, Scholes MA. Microtia and congenital aural atresia. *Otolaryngol Clin North Am* 2007;40(01):61–80, vi v i
- 17 Netter FH. *Atlas of Human Anatomy*. 6th ed. Philadelphia, PA: Saunders; 2014
- 18 Imanishi N, Nakajima H, Aiso S. Arterial anatomy of the ear. *Okajimas Folia Anat Jpn* 1997;73(06):313–323
- 19 Zilinsky I, Erdmann D, Weissman O, et al. Reevaluation of the arterial blood supply of the auricle. *J Anat* 2017;230(02):315–324
- 20 Park C, Roh TS. Anatomy and embryology of the external ear and their clinical correlation. *Clin Plast Surg* 2002;29(02):155–174, v
- 21 Park C, Lineaweaver WC, Rumly TO, Buncke HJ. Arterial supply of the anterior ear. *Plast Reconstr Surg* 1992;90(01):38–44
- 22 Zilinsky I, Cotofana S, Hammer N, et al. The arterial blood supply of the helical rim and the earlobe-based advancement flap (ELBAF): a new strategy for reconstructions of helical rim defects. *J Plast Reconstr Aesthet Surg* 2015;68(01):56–62
- 23 McKinney P, Katrana DJ. Prevention of injury to the great auricular nerve during rhytidectomy. *Plast Reconstr Surg* 1980;66(05):675–679
- 24 Sharma VS, Stephens RE, Wright BW, Surek CC. What is the lobular branch of the great auricular nerve? Anatomical description and significance in rhytidectomy. *Plast Reconstr Surg* 2017;139(02):371e–378e
- 25 Janis JE, Hatfeg DA, Ducic I, et al. Anatomy of the auriculotemporal nerve: variations in its relationship to the superficial temporal artery and implications for the treatment of migraine headaches. *Plast Reconstr Surg* 2010;125(05):1422–1428
- 26 Tubbs RS, Salter EG, Wellons JC, Blount JP, Oakes WJ. Landmarks for the identification of the cutaneous nerves of the occiput and nuchal regions. *Clin Anat* 2007;20(03):235–238
- 27 Bumsted RM, Ceilley RI. Local anesthesia of the auricle. *J Dermatol Surg Oncol* 1979;5(06):448–449
- 28 Brent B. Reconstruction of the auricle. In: McCarthy JG, ed. *Plastic Surgery*. Vol 3. Philadelphia, PA: WB Saunders; 1990:2094–2152
- 29 Farkas LG. Anthropometry of the normal and defective ear. *Clin Plast Surg* 1990;17(02):213–221
- 30 Cheney ML, Hadlock TA, Quatela VC. Reconstruction of the auricle. In: Baker SR, ed. *Local Flaps in Facial Reconstruction*. Edinburgh: Elsevier Mosby; 2007:581–624

- 31 Posnick JC, al-Qattan MM, Whitaker LA. Assessment of the preferred vertical position of the ear. *Plast Reconstr Surg* 1993; 91(07):1198–1203, discussion 1204–1207
- 32 Farkas LG. Vertical location of the ear, assessed by the Leiber test, in healthy North American Caucasians 6–19 years of age. *Arch Otorhinolaryngol* 1978;220(1-2):9–13
- 33 McDowell AJ. Goals in otoplasty for protruding ears. *Plast Reconstr Surg* 1968;41(01):17–27
- 34 Farkas LG. Anthropometry of normal and anomalous ears. *Clin Plast Surg* 1978;5(03):401–412
- 35 Farkas LG. Anthropometry of the Head and Face. 2nd ed. New York, NY: Raven Press; 1994
- 36 Brent B. The acquired auricular deformity. A systematic approach to its analysis and reconstruction. *Plast Reconstr Surg* 1977; 59(04):475–485
- 37 Levin BC, Adams LA, Becker GD. Healing by secondary intention of auricular defects after Mohs surgery. *Arch Otolaryngol Head Neck Surg* 1996;122(01):59–66, discussion 67
- 38 Li D, Xu F, Zhang R, et al; Li D1. Surgical reconstruction of traumatic partial ear defects based on a novel classification of defect sizes and surrounding skin conditions. *Plast Reconstr Surg* 2016;138(02):307e–316e
- 39 Stephen J. Plastic Surgery. 2nd ed. Philadelphia, PA: Elsevier; 2006
- 40 Radonich MA, Zaher M, Bisaccia E, Scarborough D. Auricular reconstruction of helical rim defects: wedge resection revisited. *Dermatol Surg* 2002;28(01):62–65
- 41 Antia NH, Buch VI. Chondrocutaneous advancement flap for the marginal defect of the ear. *Plast Reconstr Surg* 1967;39(05): 472–477
- 42 Calhoun KH, Slaughter D, Kassir R, Seikaly H, Hokanson JA. Biomechanics of the helical rim advancement flap. *Arch Otolaryngol Head Neck Surg* 1996;122(10):1119–1123
- 43 Al-Shaham A. Helical advancement: Pearls and pitfalls. *Can J Plast Surg* 2012;20(02):e28–e31
- 44 Fukuzumi S, Tai Y, Kubota J, et al. A new method of earlobe reconstruction. *J Jpn Plast Reconstr Surg* 1985;28:482–489
- 45 Butler CE. Reconstruction of marginal ear defects with modified chondrocutaneous helical rim advancement flaps. *Plast Reconstr Surg* 2003;111(06):2009–2013
- 46 Majumdar A, Townend J. Helix rim advancement for reconstruction of marginal defects of the pinna. *Br J Oral Maxillofac Surg* 2000;38(01):3–7
- 47 Argamaso RV, Lewin ML. Repair of partial ear loss with local composite flap. *Plast Reconstr Surg* 1968;42(05):437–441
- 48 Bialostocki A, Tan ST. Modified Antia-Buch repair for full-thickness upper pole auricular defects. *Plast Reconstr Surg* 1999;103(05): 1476–1479
- 49 Zenn MR. Helical advancement with a posterior auricular pull-through flap: A technique for reconstruction of combined helical and scaphal defects. *Aesthetic Plast Surg* 1999;23(02):131–133
- 50 Ha RY, Trovato MJ. Plastic Surgery of the Ear. *Select Read Plast Surg* 2011;11(03):1–46
- 51 Davis J. Reconstruction of the upper third of the ear with a chondrocutaneous composite flap based on the crus helix. In: Tanzer RC, Edgerton MT, eds. *Symposium on Reconstruction of the Auricle*. St. Louis, MOCV Mosby 1974:247
- 52 Orticochea M. Reconstruction of partial loss of the auricle. *Plast Reconstr Surg* 1970;46(04):403–405
- 53 Yotsuyanagi T, Nihei Y, Sawada Y. Reconstruction of defects involving the upper one-third of the auricle. *Plast Reconstr Surg* 1998;102(04):988–992
- 54 Niamtu J III. Eleven pearls for cosmetic earlobe repair. *Dermatol Surg* 2002;28(02):180–185
- 55 Sharma R, Krishnan S, Kumar S, Verma M. Rotation flap lobuloplasty: technique and experience with 24 partially torn earlobes. *Int J Oral Maxillofac Surg* 2014;43(10):1206–1210
- 56 Narasimhan JK, Jackson IT. A long-term review of Z-plasty technique for repair of split earlobes. *Eur J Plast Surg* 2010;33(03):125–128