

# Management of Panfacial Fracture

Kausar Ali, BA<sup>1</sup> Salvatore C. Lettieri, MD, FACS<sup>2</sup>

<sup>1</sup>Division of Plastic Surgery, Michael E. DeBakey Department of Surgery, Baylor College of Medicine, Houston, Texas

<sup>2</sup>Division of Plastic Surgery, Mayo Clinic, Rochester, MN and Plastic Surgery, Maricopa Integrated Health System, Phoenix, Arizona

Address for correspondence Salvatore C. Lettieri, MD, FACS, 5777 E Mayo Blvd, Phoenix, AZ 85054 (e-mail: Lettieri.Salvatore@mayo.edu).

Semin Plast Surg 2017;31:108–117.

## Abstract

### Keywords

- panfacial fracture
- facial trauma
- sequencing repair
- occlusion restoration
- spatial relationships of midface and mandible

Traumatic panfacial fracture repair is one of the most complex and challenging reconstructive procedures to perform. Several principles permeate throughout literature regarding the repair of panfacial injuries in a stepwise fashion. The primary goal of management in most of these approaches is to restore the occlusal relationship at the beginning of sequential repair so that other structures can fall into alignment. Through proper positioning of the occlusion and the mandibular-maxillary unit with the skull base, the spatial relationships and stability of midface buttresses and pillars can then be re-established. Here, the authors outline the sequencing of panfacial fracture repair for the restoration of anatomical relationships and the optimization of functional and structural outcomes.

The approach for the treatment of panfacial injuries may seem difficult at first, but if a stepwise approach is followed with an understanding of the principles of repair, the outcome can be optimized. There are several mechanisms of injury which exist that propagate along the zones of weakness within the midface and mandible to represent a common fracture pattern. Standard fracture patterns are classically described by LeFort; yet generally, there is a combination of various components of the LeFort fractures and other fractures. The components of the true panfacial fracture include the lower third, the middle third, and upper third of the face, but the involvement of the midface and mandible constitute the same principles of repair, as a true panfacial fracture would dictate. The components of panfacial fractures are listed in ►Table 1. Usually, there is a combination of all of these various fractures.

## Principles of Approach to Panfacial Fracture

One of the primary concerns with regards to the repair of panfacial fractures is airway management. There are four established mechanisms for the airway: oral intubation, nasal intubation, submental intubation, and a tracheostomy.<sup>1</sup> The latter three of these intubations allows for mandibular-maxillary fixation with full dentition. Oral intubation is possible when there is an absence of occlusion or absent teeth that allows the oral tube to be placed posteriorly in the mouth. Nasal intubation is often possible; however, with complex nasal and naso-orbito-ethmoid fractures, in addition to mandibular and palatal fractures, there is concern for postoperative management of the airway.<sup>2</sup> There can be significant edema or packing within the nose in combination with mandibular-maxillary fixation that also leads to concern about maintaining airway patency. Submental intubation has been shown to be a safe approach with the tube out of the way, but the postoperative issues in regards to nasal packing and mandibular-maxillary fixation still exist. A tracheostomy allows the tube to be away from the structures being repaired and also has postoperative control of the airway. Of course, there are concerns about postoperative tracheostomy-related complications; however, the risk of tracheostomy is relatively low when compared with the risk of airway management postoperatively.<sup>1</sup>

Once the airway has been established, the repair of panfacial injuries follows a systematic approach. There are different philosophies about inside-out or bottom-up versus outside-in or top-down approaches. The inside-out thought process is reconstructing the maxillary-mandibular unit as

**Table 1** Structural components primarily involved in panfacial fracture

Upper third	Middle third	Lower third
Frontal bone	Orbit	Mandible
Fronto-orbital bandeau	Zygoma	
Sphenoid sinus	Ethmoid	
	Nose	
	Maxilla	
	Maxillary and mandibular alveolar ridge	

the first major step and then focusing on the midface structures. This would allow the occlusal relationship to be restored and then “built out” from that process. The outside-in, or top-down, mentality would be reconstructing the outer facial frame and the bony pillars, such as the zygomatic arch and the frontal areas, and then addressing the interfacial frame.<sup>3,4</sup> These two thought processes have permeated the literature and teaching for decades. In actuality, the best course of action is to follow a combined process. The primary goal would be to restore the occlusal relationship and then the spatial relationship between the occlusal structures and the skull base.

Historically, the lines of weakness were first described by LeFort in 1901.<sup>5</sup> This was followed by descriptions of the buttresses in 1916 by Cryer<sup>6</sup>, and by illustrations of the vertical pillars and horizontal buttresses.<sup>7</sup> Epstein and Dingman<sup>8</sup> described the palatine and maxillary fractures as important for structural stability of the midface; Ferre et al<sup>9</sup> finalized the importance of this relationship to the cranial base. This led to our understanding of the anatomy and physiology of the bony structural components of the midface in relation to the skull base and the mandible.

Repair of these fractures was previously performed with wires and various methods of fixation techniques, which led

to widened and flattened facies (►Figs. 1, 2). With the advent of rigid fixation in the 1960s, there has been a significant evolution of the principles for restoring the structural relationships between the occlusal services and the skull base, in addition to narrowing the midface appropriately.<sup>7</sup> Currently, there are further soft tissue repair refinements that have led to optimal outcomes.<sup>10</sup> The consequences of suboptimal repair would involve malocclusion with a loss of the structural relationship between the mandible and the midface (►Fig. 3).

### Anatomical Relationships

The components of panfacial fractures are outlined in ►Table 1. The definition of panfacial fracture incorporates the lower-third, middle-third, and upper-third facial components usually in a combination of fractures. There are multiple buttresses within the midface that need to be approached to restore the midface height, midface projection, and midface width, in addition to restoring the occlusal relationship.<sup>7</sup> The medial buttresses are along the nasal frontal bone to the anterior maxillary alveolus. The lateral zygomatic maxillary buttresses extend along the zygoma and malar bone to the lateral maxillary alveolus (►Fig. 4).

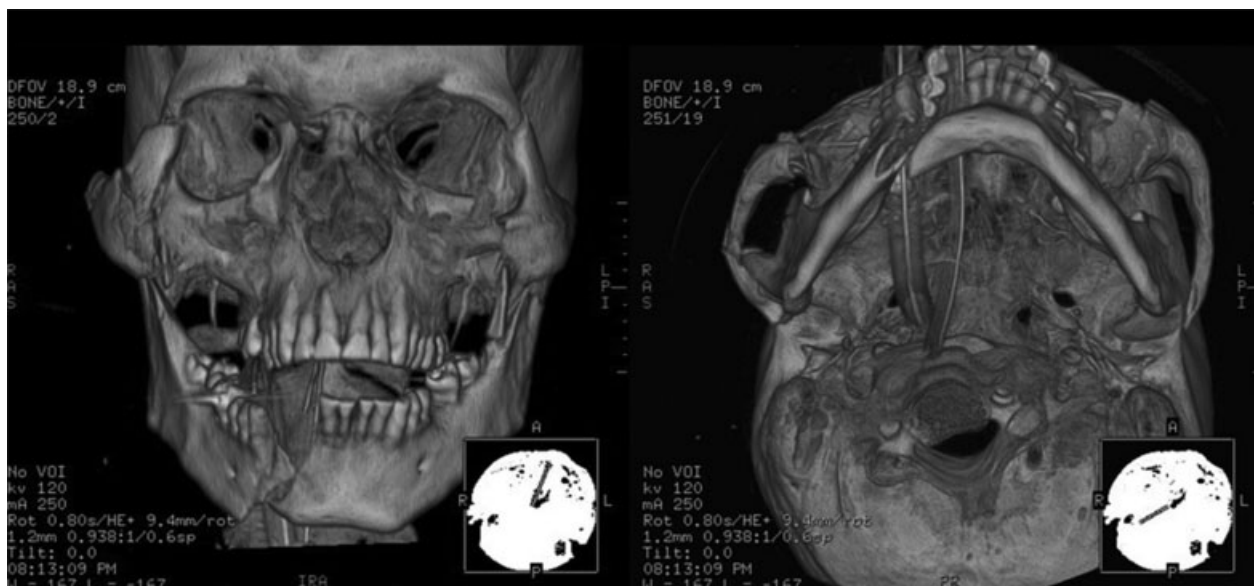

**Fig. 1** Fracture pattern consistent with midface impact. Soft tissue will follow the bone position with widening and flattening.



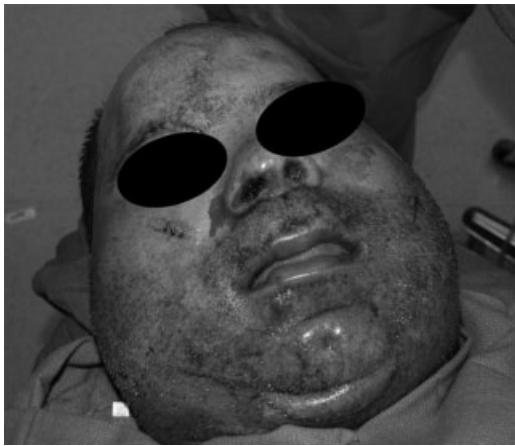

**Fig. 2** Facial widening, open-bite deformity, and flattened facies are shown.

The pterygomaxillary buttress has a medial component that extends from the posterior alveolus and palate to the cranial base, and a lateral component that extends from the lateral pterygoid plate to the greater wing and lateral wall of the sphenoid. There is a central sphenovomerine buttress, which is along the central posterior palate to the floor of the sphenoid sinus (►Fig. 5).<sup>7,10</sup>

With disruption of all of the buttresses and the occlusal relationship, there is a tendency for facial widening, flattening, and rotation of the maxilla. Consequently, there will be an appearance of an obtuse nasolabial angle with impaction of the midface, which will seem like an open-bite deformity. The loss of bony relationships along the sphenoid bone or the lateral walls of the orbit with fractures along the zygomatic arch will result in apparent facial widening.<sup>11</sup> With condylar fractures or ramus fractures, there is also a collapse of the mandibular relationship at the skull base.<sup>12</sup> Therefore, the primary treatment goal is to approach these fractures in a stepwise fashion with proper sequencing of repairs by re-

storing the occlusal relationship and extending out to the repair of all of the buttresses.

## Sequencing

The key to sequencing in panfacial fracture management is to understand both the principles of buttress reconstruction and the need for restoring the spatial relationship of the occlusion in the skull base.<sup>10</sup> With panfacial fractures, there is a compromise of the mandibular–maxillary unit and the relationship between these two structures and the skull base. The midface is also violated with the loss of key components necessary for anatomical alignment. For example, the repair of mandibular–maxillary fractures often will rely on the stable structure of the upper face and vice-versa. With panfacial fractures, there is a loss of the customary structures for anatomical alignment.

The sequencing that will be described assumes that all of the structures have been violated with the loss of anatomical stability. If there are any components that are minimally injured or not fractured, those can be assumed as “repaired” in the sequencing structure.

The first fracture to be repaired would be the palate. There is often a split within the midline or parasagittal component of the palate that needs to be realigned. Perfect structural alignment of the palate is somewhat difficult, so the goal would be to close the fracture and have this structure fixed in position. The options would be either to open up the mucosa and place a plate over the fracture site or to close the fracture and place transmucosal screws, utilizing a locking system (►Fig. 6).<sup>12</sup> Once the fracture has been closed, the fragments of the maxilla will be able to toggle, but not distract. The closure of the fracture will be completed with the restoration of the mandibular–maxillary unit via fixation. Midface impaction will also need to be corrected with disimpaction using Rowe forceps (►Fig. 7).

After the palate is repaired, the mandible will need to be corrected with arch bars. There is the standard

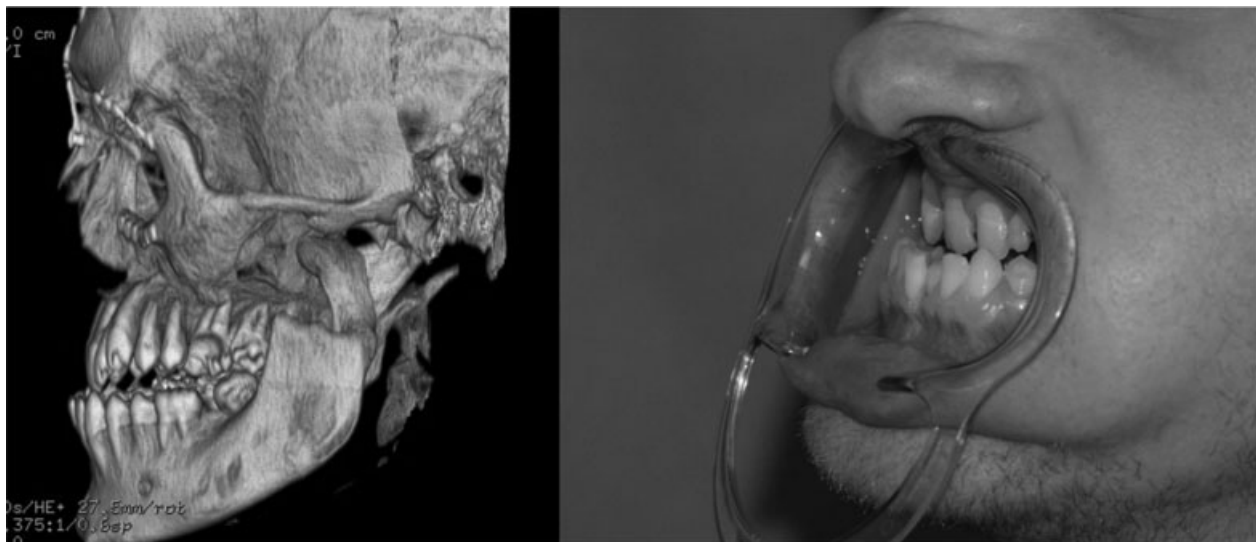

**Fig. 3** Midface was not repaired and the occlusion not restored. The midface collapsed with a class III relationship.



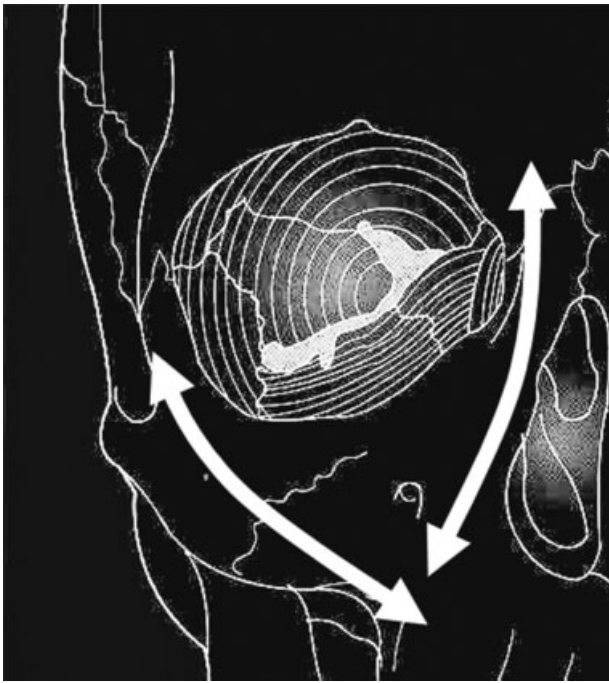

**Fig. 4** The medial and lateral zygomaticomaxillary buttresses have thicker bone stock for fixation. The central area over the maxillary sinus is thin and usually fractured, so it does not lend to screw fixation routinely.

parasymphyseal and angle-type fracture of the mandible, but in patients with panfacial fractures, there may be more comminuted segments of the condyle on either or both sides.<sup>13</sup> With significant fractures to the condyles, loss of the spatial relationship between the mandible and skull base will occur. To address this abnormality, the mandible would



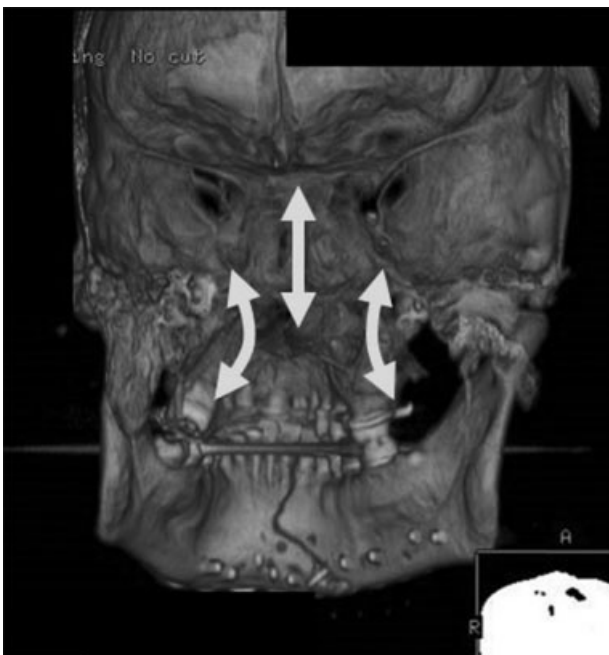

**Fig. 5** The posterior buttresses include the central sphenovomerine and lateral pterygomaxillary components.

be restored to its premorbid condition through mandibular-maxillary fixation and restoration of the occlusion. The goal would be to have the LeFort I level component of the maxilla set with the mandible as a single “block” that would then articulate with the skull base, restoring the spatial relationships between these structures.<sup>12</sup>

An external approach to mandibular repair should be strongly considered in patients with panfacial trauma as they will often have multiple other injuries and require care in the intensive care unit. Oral care after mandibular repair may be somewhat tenuous postoperatively, especially in patients with other morbidities, with higher chances of intraoral dehiscence. Therefore, the severity of injuries is not an absolute indication to perform an external repair, but consideration should be given (►Fig. 8).

Intracondylar fractures can be treated in a normal fashion with closed treatment for functional restoration. Ordinarily, a condyle fracture can be treated closed if there is a stable structural relationship with the midface; however, in panfacial fractures, this is not present. Hence, lower fractures such as subcondylar or low condylar neck fractures often call for open treatment. These can be approached by either endoscopic or retromandibular repair.<sup>14</sup> Once the mandible and the maxilla have been repaired, in addition to restoration of the vertical height, this entire unit will be equivalent to a block that will then be able to articulate and provide stable foundation for the repair of the midface. At this point, the repair of the panfacial fracture can be staged (►Figs. 9, 10). There is no commitment for the repair of the midface because it may take several hours to repair the palate and to restore the mandible and vertical height.

The middle-third and upper-third facial fracture repairs are done via anterior and posterior approaches. The posterior approach (using a coronal incision) would either be curvilinear or a stealth-type incision.<sup>15</sup> The advantages of the stealth incision would be that it would blend within the hairline and stagger the layered hair. It also facilitates closure, as the interstices of the incision are easy to close. The curvilinear incision is more expedient and also lends itself to secondary correction in an easier fashion. Patients that have anterior baldness can have the incision performed posteriorly to the occipital region, so that the scar will be hidden by hair. The standard anterior approach would be for transpalpebral incisions. These would either be transcutaneous or transconjunctival. If a transconjunctival incision is made, a lateral canthotomy will need to be made to have full exposure to the inferior rim. Upper buccal sulcus incisions will also need to be made for the repair of the LeFort I.<sup>16</sup>

Through the coronal incision, the zygomatic arches will need to be exposed if repair is required.<sup>10</sup> Care will need to be taken to dissect along the deep temporal fascia and to elevate the superficial temporal fascia to avoid injury to the frontal branch of the facial nerve. The frontal branch may have some weakness postoperatively, but this is usually a traction injury and will likely recover over time. The dissection over the deep temporal fascia is performed in a posterior to anterior fashion to dissect along the galeotemporal plane and release this galeotemporal fusion point to avoid injury to the frontal





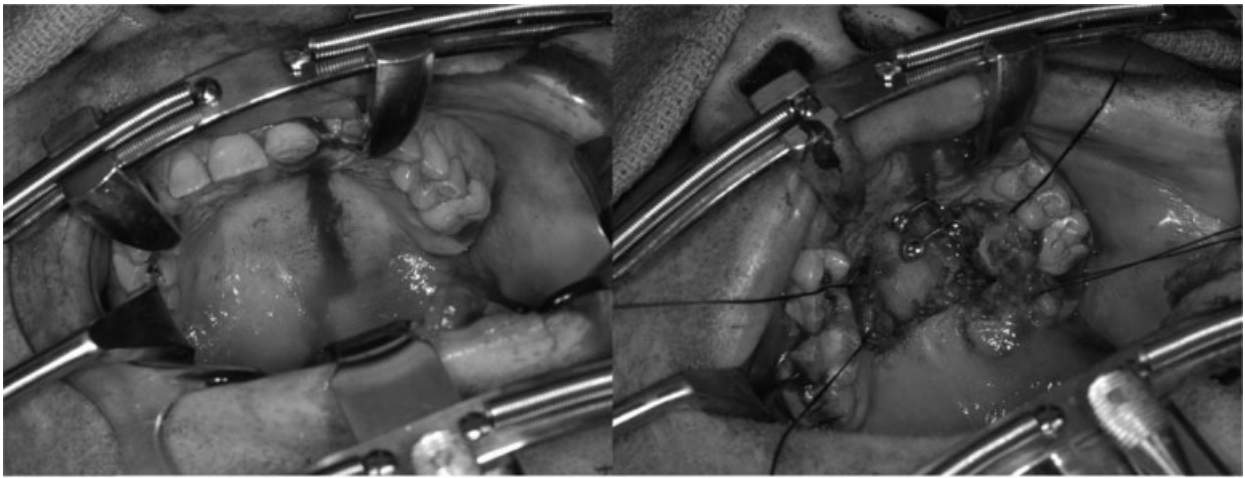

**Fig. 6** Palate fractures need to be closed and held in position. This example depicts opening the fracture and placing a three-dimensional plate. The fracture may rotate slightly, but will not distract. Mandibular–maxillary fixation will restore the occlusion.



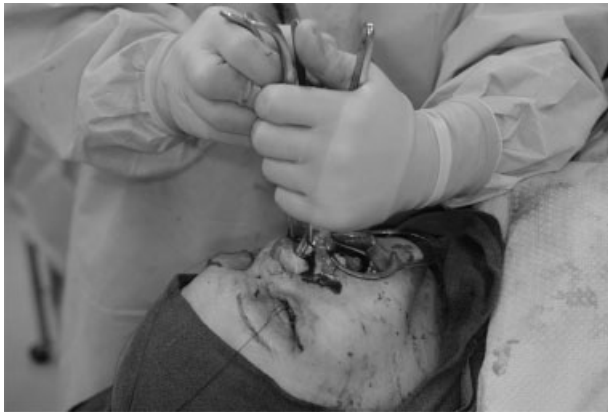

**Fig. 7** The patient's head is held in position and the Rowe disimpaction forceps are placed in the mouth and nose. The maxilla is pulled out. Care must be taken to avoid injury to the skull base and propagation of a cerebrospinal leak.

branch of the facial nerve.<sup>17</sup> The frontal bar and the lateral rims can then be effectively exposed. The zygomatic arch will be exposed by creating a leaflet of tissue, ~1.5 cm superior to the arch. This will facilitate closure at the completion of the case when the fascia will need to be resuspended.

With the naso-orbito-ethmoid components of the fracture, the dissection will need to be performed through the medial portion of the nasal frontal region.<sup>18</sup> Care must be taken to dissect along the nasal frontal region down into the superior orbital area at the superior edge of the ethmoid. The superior trochlea is in this region. If there are small bone fragments in this region, the trochlea may be attached to these fragments; it is safer to just allow these fragments to release and not to disturb them because damage to the superior trochlea may lead to superior oblique muscle dysfunction.<sup>19</sup> Once the tissue is closed upon completion of the procedure, those fragments will lay back down to



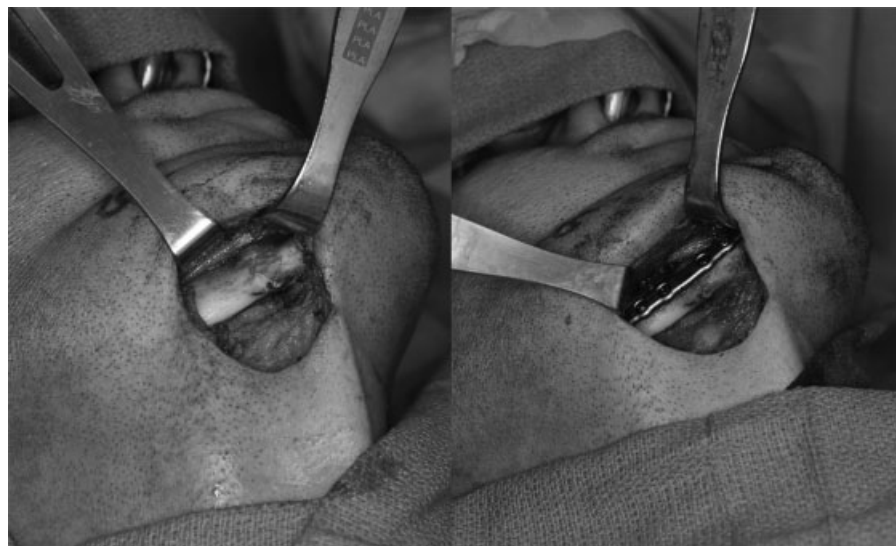

**Fig. 8** Mandible fractures are normally repaired via intraoral incisions. With severe facial trauma, external incisions facilitate the repair and also minimize the risk of intraoral dehiscence. The lingual cortex is readily seen and reduced.



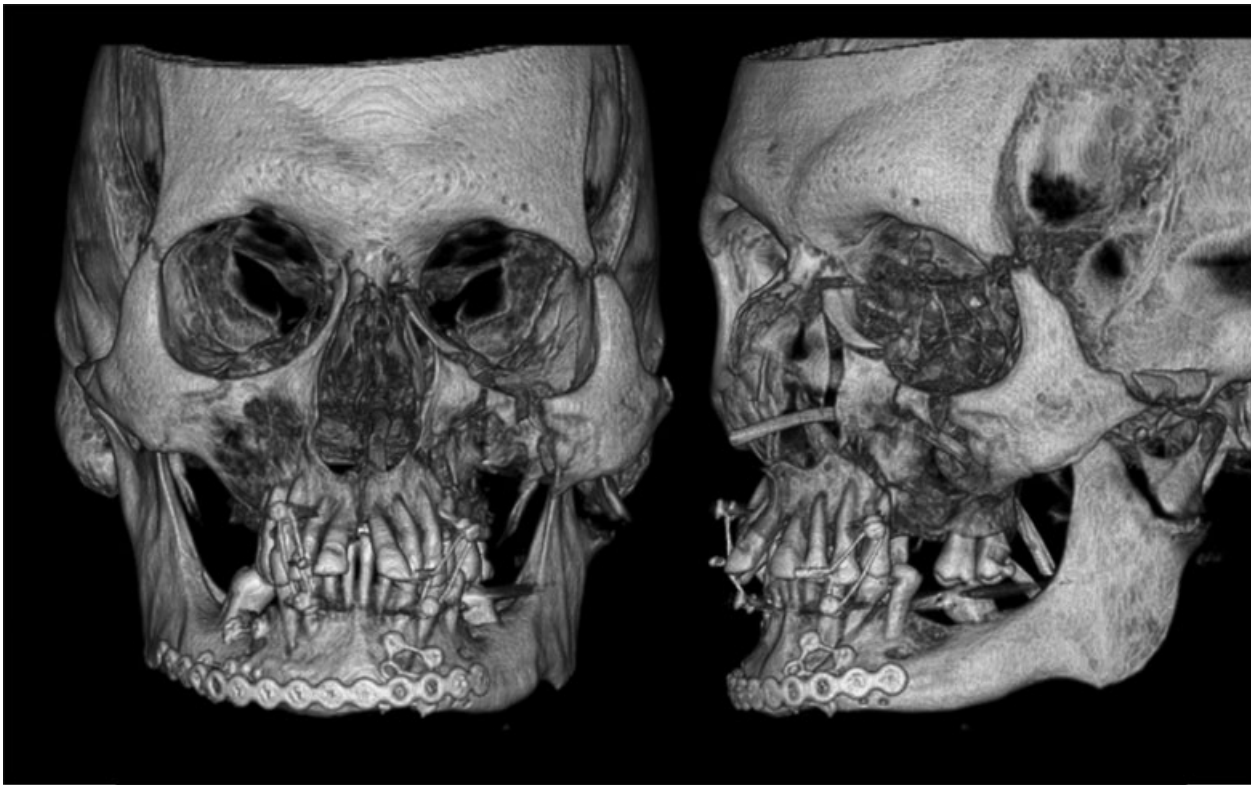

**Fig. 9** The mandible and maxilla need to be restored prior to the mid- and upper-face correction. This example shows the mandibular–maxillary unit working together en bloc.

position and scar down to maintain the function of the superior trochlea. The medial dissection is then performed along the ethmoid, if there is a nasoethmoid fracture component. All of the fractures will need to be exposed before there can be any reduction and subsequent fixation.

At this point, the occlusion and mandibular–maxillary fixation has been reestablished with intact spatial relationships to the skull base. This will assist in restoring the vertical facial height. The malar bones through the LeFort III level will need to be aligned. The zygomaticosphenoid junction, which



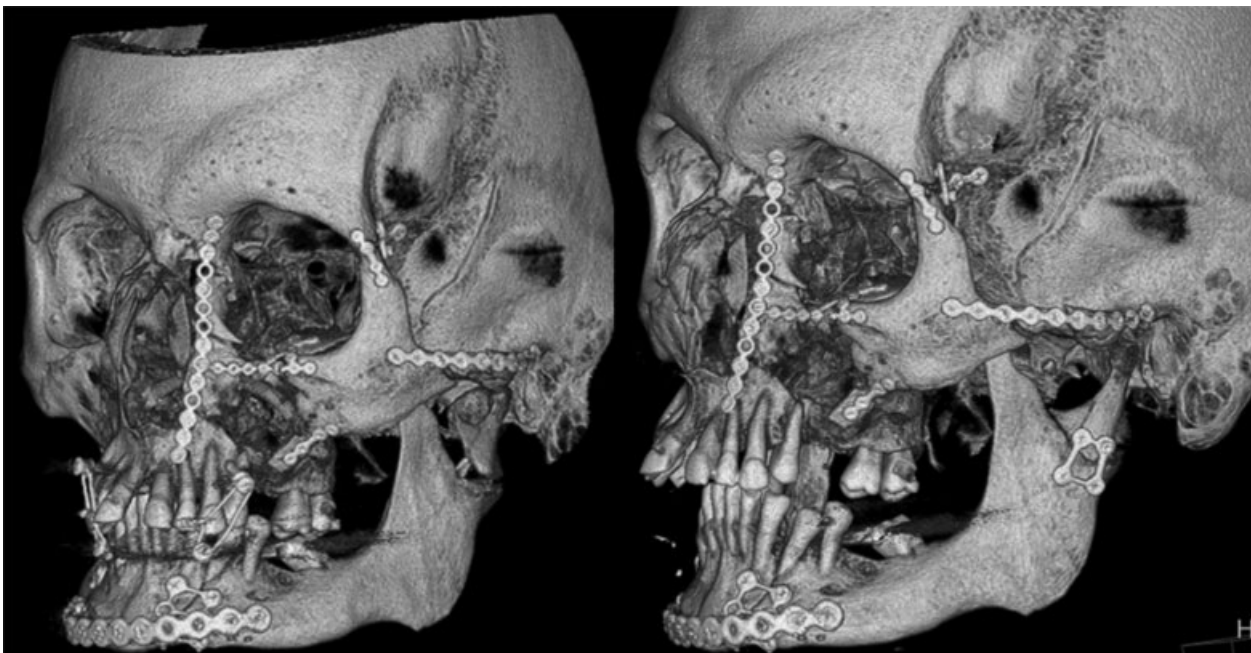

**Fig. 10** The subcondylar fracture can be repaired to restore the spatial relationship with the skull base. The image shows repair of the subcondylar fracture via a retromandibular approach.

is the lateral wall of the orbit, is a wide bone component and usually is not comminuted. This structure is the key to the anatomical alignment of the zygomaticomaxillary complex and can be exposed by two major methods<sup>11</sup>: Tissue can be reflected from the temporalis muscle to expose the zygomaticosphenoid junction from a posterolateral approach or the orbit can be entered and the globe can be reflected medially with the junction seen at that point. This is a wide bone contact point that allows for restoration of the anterolateral positioning of the zygomatic complex (►Fig. 11).

The other area that is difficult to repair is along the zygomatic process, or the zygomatic arch, of the temporal bone if it is sheared off. The zygomatic process of the temporal bone can be visualized by releasing the temporalis muscle posteriorly. This segment is pushed back and held into reduction. A 10-mm-length screw can be passed through this and provide stable fixation and restoration of the posterior portion of the zygomatic arch (►Fig. 12). With restoration of both the zygomaticosphenoid and the zygomatic process of the temporal bone, the bony fragments will begin to align. The zygomatic arch can be held together with a plate because it is somewhat flat in the central region with a gentle bend anteriorly and posteriorly. Quite often, when the inferior rim is viewed after restoration of the zygomaticosphenoid and the zygomaticotemporal components, there is stable positioning of the lateral portion of the inferior rim. With the midface reduced, the medial component of the infraorbital rim is rigidly fixed.

Once the midface is largely restored, the areas that will need to be addressed in the final stages of repair include the naso-

orbito-ethmoid component, the orbital floor, and the LeFort I-level repairs. The naso-orbito-ethmoid region will often be fractured in three types. The type I fracture can be simply plated, but the type II fracture will need wiring. Type III fractures will need bone grafting and wiring.<sup>2</sup> Bone graft is readily harvested from the parietal skull and is used liberally for the reconstruction of the nasal dorsum, the medial orbital wall, and the naso-orbito-ethmoid region. Once the naso-orbito-ethmoid area has been repaired, the medial canthal tendons are reattached and tightened down (►Fig. 13). The LeFort I level repair has the highest degree of forgiveness with regards to anatomical alignment. As noted, there are four buttresses in the area where the LeFort I level is plated. There are the lateral and medial zygomatic and maxillary buttresses for both the right and left sides. Care will need to be taken to avoid screws through the two-thirds, but sometimes this is unavoidable in significant fractures. If there is significant comminution in this area, bone grafting is utilized.<sup>4</sup> Lastly, the orbital floors are typically the final areas to be repaired.<sup>4</sup> Usually, porous polyethylene is of little use in the area because it tends to be soft and may bow slightly in the orbital floor. With panfacial fractures, the orbital floor is generally comminuted and a more stable construct will need to be used, either with a titanium prosthetic or bone grafting. There are commercially available hybrid implants with titanium and porous polyethylene that may also be considered.<sup>20</sup>

## Closure and Recovery

At this point, the face should be completely reconstructed. The mandibular-maxillary fixation will need to be released

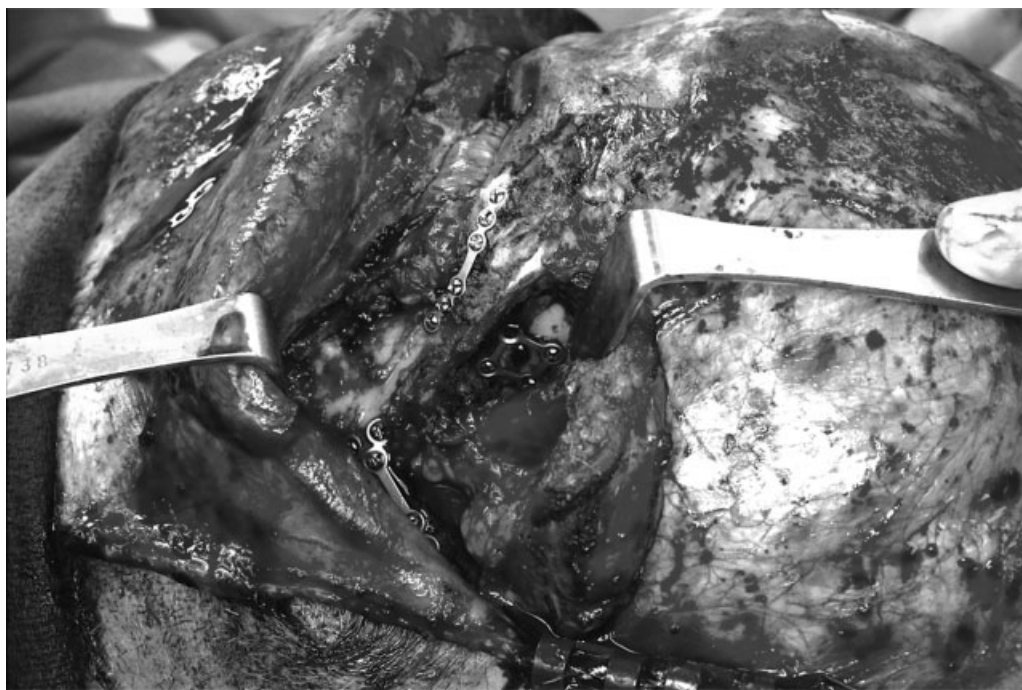

**Fig. 11** The frontozygomatic bone has the strongest point of fixation, but is least reliable for reduction. The lateral wall (zygomaticosphenoid junction) is plated. This is the key to anatomical reduction of a complicated zygomaticomaxillary complex fracture and can be held in reduction with a plate, as shown.





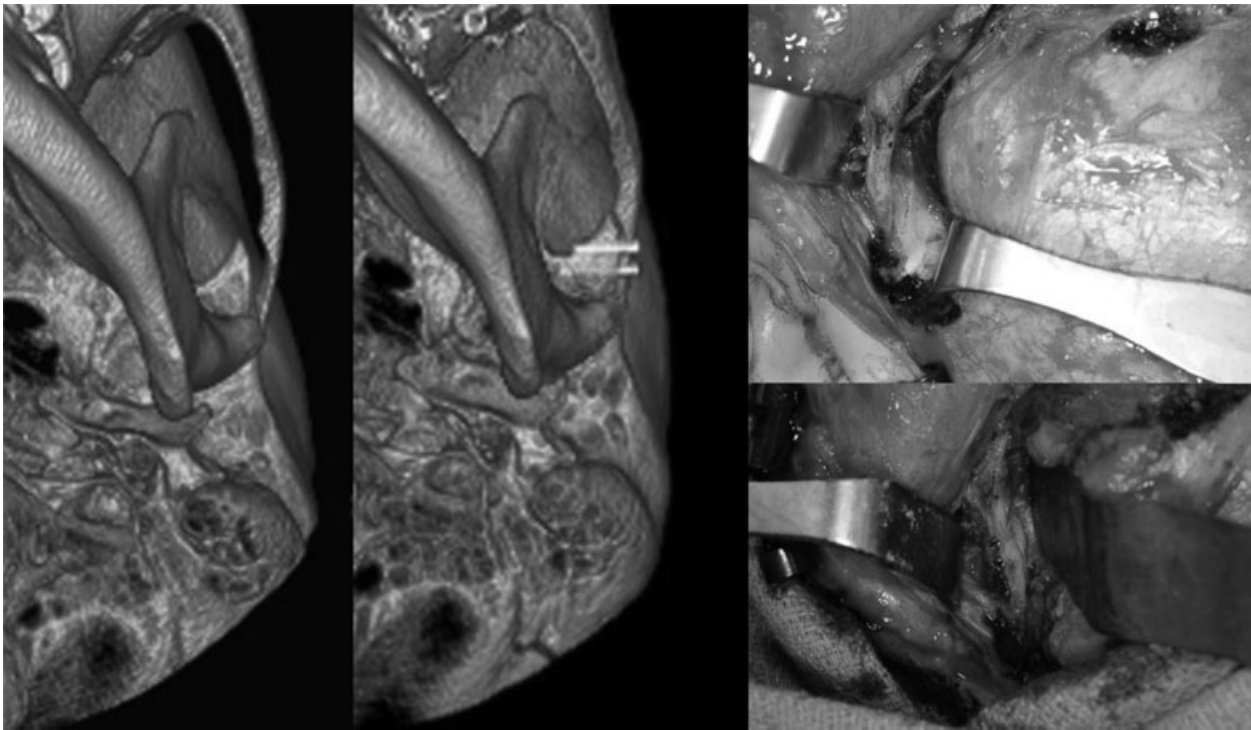

**Fig. 12** The temporalis muscle is retracted exposing the zygomatic process of the temporal bone. The bone stock is thick and will accept a 10-mm-length screw.



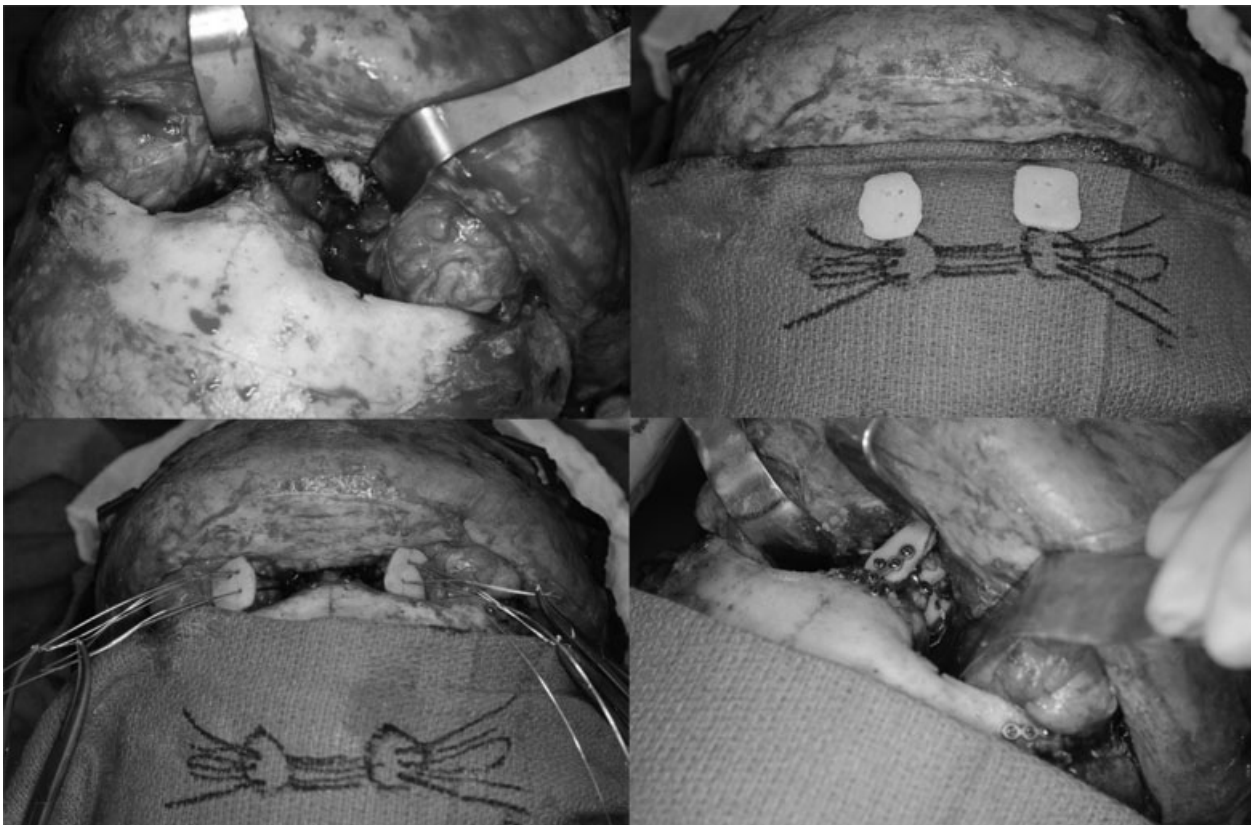

**Fig. 13** Comminuted naso-orbito-ethmoid fractures are easily repaired with bone graft and transnasal wiring. The paired wires are twisted to close down the bone and narrow the intercanthal distance.





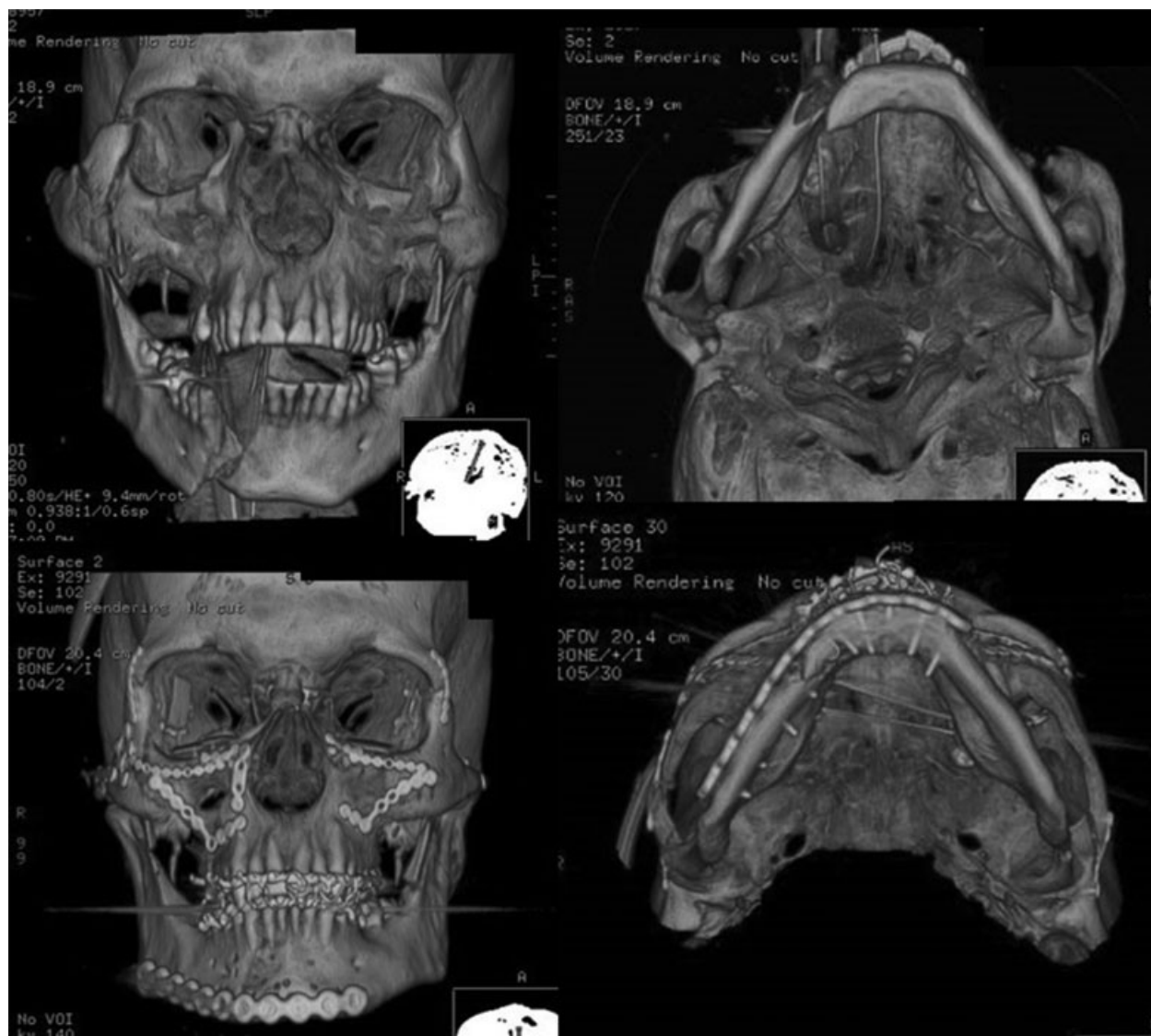

**Fig. 14** Preoperative and postoperative three-dimensional scans show the goal for reduction of the fractures. This is the same patient shown in ►Figure 2.

to assess the occlusion and make sure there is central occlusion with maximum intercuspatation (►Fig. 14). The forced duction test will also need to be performed to verify freely moving orbital cone contents.<sup>21</sup> This will all need to be done in anticipation of closure. The closure of the midface is a very important aspect of panfacial trauma management, so even part of the opening has to do with the anticipation of the closure. The intraoral incisions are closed in the usual fashion with reapproximating the muscle and then the mucosa. This could either be with running sutures or with multiple interrupted sutures, depending on the nature of the tissue that is left. The lateral midface will need to be closed by reapproximating the deep temporal fascia. The malar eminences will be completely degloved, thereby causing a risk of ptosis and the need for resuspension. Although there are techniques to suture the periosteum, there is really no periosteum available with extensive deglovings and panfacial fractures. The deep tissue is grasped on either side of the

infraorbital nerve with a suture placed through this tissue and then resuspended to the inferior rim; this is equivalent to the malar midface lift. With the resuspension of the malar tissue, the inferior rim hardware is covered, which may assist with preventing cicatrice retraction of the lower eyelids postoperatively. The scalp is enclosed with multiple interrupted buried sutures. Staples can be used; however, staples are often difficult to place because of their thickness. Thinner scalps allow staples to be placed with eversion. Staples placed in a thick scalp tend to have overlapping edges without eversion or coaptation of the skin edges. A safe closure would be suturing of the skin with the running locking suture or multiple simple sutures.

The area that can have the biggest problem with postoperative recovery and soft tissue healing is the medial canthal region because the tissue has been completely degloved. Simple external splints do not close down these particular areas. The safest technique would be to use transnasal wires

with stiff external splints secured to the external nose. This allows the nose to be splinted in the midline. The superior component of these external splints will also compress the medial canthal soft tissue and prevent widening of the soft tissue area to help keep the medial canthal tendon repair intact, especially if a nasal or ethmoid fracture has been treated.<sup>22</sup>

## Conclusion

In summary, the sequencing of panfacial fracture repair should be in a stepwise fashion. The restoration of the occlusion is considered the primary goal in the beginning of the sequencing process. The LeFort I level of the maxilla will need to be restored in its width with mandibular-maxillary fixation. This mandibular-maxillary unit is then restored to its vertical height and position in relation to the skull base. The remainder of the midface is subsequently reconstructed by full exposure and reduction with the key elements of repair involving restoration of the lateral wall of the orbit at the zygomaticosphenoid junction and the projection of the zygomatic process of the temporal bone. The naso-orbito-ethmoid fractures are reduced at this point as well. After all of these fractures are addressed, then the LeFort I level can be plated because this is the area that is the most forgiving. Ultimately, panfacial fractures are managed through systematic sequencing steps focusing on the occlusion as the foundation for proper alignment.

## References

- Mittal G, Mittal RK, Katyal S, Uppal S, Mittal V. Airway management in maxillofacial trauma: do we really need tracheostomy/submental intubation. *J Clin Diagn Res* 2014;8(3):77–79
- Rosenberger E, Kriet JD, Humphrey C. Management of nasoethmoid fractures. *Curr Opin Otolaryngol Head Neck Surg* 2013;21(4):410–416
- Nastri AL, Gurney B. Current concepts in midface fracture management. *Curr Opin Otolaryngol Head Neck Surg* 2016;24(4):368–375
- Curtis W, Horswell BB. Panfacial fractures: an approach to management. *Oral Maxillofac Surg Clin North Am* 2013;25(4):649–660
- Patterson R. The Le Fort fractures: René Le Fort and his work in anatomical pathology. *Can J Surg* 1991;34(2):183–184
- Cryer MH. The maxillae. In: *The internal anatomy of the face*. Philadelphia, PA: Lea & Febiger; 1916:76–77
- Gruss JS, Mackinnon SE. Complex maxillary fractures: role of buttress reconstruction and immediate bone grafts. *Plast Reconstr Surg* 1986;78(1):9–22
- Epsteen CM, Dingman RO. Maxillofacial surgery. *Am J Surg* 1952;83(5):613–614
- Ferre JC, Chevalier C, Barbin JY. Réflexions sur la biomécanique de la base du crâne et de la face [The biomechanics of the base of the skull and face]. *Rev Stomatol Chir Maxillofac* 1990;91(1):1–8
- Manson PN, Clark N, Robertson B, et al. Subunit principles in midface fractures: the importance of sagittal buttresses, soft-tissue reductions, and sequencing treatment of segmental fractures. *Plast Reconstr Surg* 1999;103(4):1287–1306, quiz 1307
- Gruss JS, Van Wyck L, Phillips JH, Antonyshyn O. The importance of the zygomatic arch in complex midfacial fracture repair and correction of posttraumatic orbitozygomatic deformities. *Plast Reconstr Surg* 1990;85(6):878–890
- Imazawa T, Komuro Y, Inoue M, Yanai A. Mandibular fractures treated with maxillomandibular fixation screws (MMFS method). *J Craniofac Surg* 2006;17(3):544–549
- Pau M, Reinbacher KE, Feichtinger M, Navysany K, Kärcher H. The mandibular symphysis as a starting point for the occlusal-level reconstruction of panfacial fractures with bicondylar fractures and interruption of the maxillary and mandibular arches: report of two cases. *J Craniomaxillofac Surg* 2014;42(4):e51–e56
- Rabbiosi D, Bardazzi A, Valassina D, Marelli S, Colletti G. Surgical access to condylar fractures in panfacial traumas. *Minerva Stomatol* 2012;61(10):431–441
- Rajmohan S, Tauro D, Bagulkar B, Vyasa A. Coronal/hemicoronal approach – a gateway to craniomaxillofacial region. *J Clin Diagn Res* 2015;9(8):PC01–PC05
- Martou G, Antonyshyn OM. Advances in surgical approaches to the upper facial skeleton. *Curr Opin Otolaryngol Head Neck Surg* 2011;19(4):242–247
- Lettieri S. Frontal branch of the facial nerve: galeal temporal relationship. *Aesthet Surg J* 2008;28(2):143–146
- Pawar SS, Rhee JS. Frontal sinus and naso-orbital-ethmoid fractures. *JAMA Facial Plast Surg* 2014;16(4):284–289
- Grabe HM, McKean EL, Eggenberger ER, Trobe JD. Persistent diplopia and superior oblique muscle dysfunction following dissection of the orbital periosteum in cranial base surgery. *Br J Ophthalmol* 2013;97(10):1330–1332
- Peng MY, Merbs SL, Grant MP, Mahoney NR. Orbital fracture repair outcomes with preformed titanium mesh implants and comparison to porous polyethylene coated titanium sheets. *J Craniomaxillofac Surg* 2017;45(2):271–274
- Jung JH, Holmes JM. Quantitative intraoperative torsional forced duction test. *Ophthalmology* 2015;122(9):1932–1938
- Kahn MT, Yau CW, Fu YA, Ma L. Kahn's wire passer used in medial canthal tendon fixation. *Ophthalm Plast Reconstr Surg* 1991;7(4):298–301