

Osteosclerosis secondary to metastatic oligodendroglioma

Patrick R. Maloney,¹ Vitor Nagai Yamaki,¹
Ravi Kumar,¹ Derek Johnson,²
Christopher Hunt,³ Mark E. Jentoft,⁴
Michelle Clarke¹

Departments of ¹Neurosurgery,
²Neurology, ³Neuroradiology, ⁴Anatomic
Pathology, Mayo Clinic, College of
Medicine, Rochester, MN, USA

Abstract

This paper reviews a case of metastatic 1p/19q codeleted oligodendroglioma causing diffuse osteosclerosis and pain. Primary central nervous system (CNS) tumors rarely metastasize outside the CNS, and metastatic oligodendroglioma is rarer still. The patient in this study had relief of pain after being treated with temozolomide. We discuss this rare presentation and potential treatment options, and review the literature in regards to metastatic oligodendrogliomas.

Introduction

Primary brain tumors are very unlikely to metastasize outside of the central nervous system (CNS). Recent advances in patient care have led to significantly prolonged survival in brain tumor patients. Consequently, metastatic lesions from primary brain tumors have been more often described.¹⁻⁴ In 1969 a published report of 8000 primary CNS tumors reported 35 (0.4%) extracranial metastasis with GBM being the most common to metastasize.⁵ Another review of the literature reported 21 cases of metastatic glioblastoma (GBM) from 1928-1967, and 107 reports of metastatic GBM from 1968-2006.⁶ The increase in reported primary brain tumor extracranial metastasis may be due to a number of factors including: longer survival, better diagnostic technologies, and more aggressive surgical and medical treatments. Rarer still are metastatic oligodendrogliomas.

Bailey and Cushing originally postulated that gliomas never metastasize outside the nervous system as treatment and diagnostic paradigms of the times were limited. Over the years several case series have been described in the literature. In 1927, Liwnicz and Rubinstein reported 116 cases of metastasis from primary brain tumors. In addition, Pasquier *et al.* reviewed 72 cases of entraneural metastases between 1928 and 1980. GBM and medulloblastoma present the highest risk

for extraneural metastasis.⁶ Occult donor-transmitted primary brain tumor malignancies have also been reported in the transplant literature.⁷

Oligodendroglioma (ODG) is a neuroepithelial origin brain tumor, representing 5% of intracranial gliomas.⁸ Anaplastic oligodendroglioma has a median age of diagnosis of 49-years and an incidence rate of 0.17/100,000 persons.⁹ Although local recurrence is common among oligodendrogliomas, extracranial metastasis is extremely rare. Described cases of metastatic ODG report various target sites including: bone, bone marrow, lymph nodes, liver, lung, and scalp.^{5,10-27} In a series of 116 patients with primary brain tumors which metastasized extracranially, only seven (5.25%) of the metastatic lesions were caused by oligodendrogliomas.²⁸

We describe a unique case of anaplastic oligodendroglioma with metastasis to the bone causing severe symptomatic skeletal hyperostosis along with a literature review and discussion of possible mechanisms of the metastasis.

Case Report

A 59-year-old female was referred to our service in 2011 for evaluation of osteosclerosis of unclear origin and a 6 year history of diffuse, progressive polyarthralgia and myalgia. She was diagnosed 16 years previously with a WHO grade III anaplastic oligodendroglioma which was treated with subtotal resection followed by radiation therapy. She was followed radiographically for a number of years without any evidence of tumor recurrence, and was eventually dismissed from follow-up and instructed to return if she developed neurological symptoms.

She developed diffuse pain 10 years after her initial resection which was treated as fibromyalgia, and questionable polymyalgia rheumatic. At the time of evaluation, she had been on 3.5 years of oral corticosteroids which had offered her moderate pain relief. A bone survey was ordered 16 years after her initial resection which showed diffuse mixed areas of sclerosis and lucency involving the axial and appendicular skeleton (Figure 1). Her bone density test showed markedly increased bone mineral density in her bilateral hips and lumbar spine (T-scores +5.4 to +9.7), except for her left femoral neck which was in the normal range for premenopausal women. Additionally, a nuclear medicine bone scan showed diffuse radiotracer uptake in the axial and appendicular skeleton. A CT scan of her abdomen and pelvis showed no evidence of a primary malignancy. The diagnosis was thought to be sclerosing bone dysplasias, myeloproliferative disorders including myelofibrosis, or granuloma-

Correspondence: Patrick Ryan Maloney, Mayo Clinic, College of Medicine, 200 First Street SW, Rochester, MN 55905, USA.

Tel.: +1.507.538.6079 - Fax: +1.507.284.5206

E-mail: maloney.patrick@mayo.edu

Key words: Oligodendroglioma; Osteosclerosis; 1p/19q; Metastasis.

Contributions: PM, VY, RK, manuscript preparation, data collection; DJ, CH, MEJ, MC, critical revision, study supervision.

Conflicts of interest: the authors declare no conflict of interest.

Received for publication: 16 August 2016.

Accepted for publication: 20 October 2016.

This work is licensed under a Creative Commons Attribution NonCommercial 4.0 License (CC BY-NC 4.0).

©Copyright P.R. Maloney *et al.*, 2017

Licensee PAGEPress, Italy

Rare Tumors 2017; 9:6837

doi:10.4081/rt.2017.6837

tous processes including sarcoid. Metastatic disease could not be entirely excluded, but was considered less likely.

Neurological examination was normal. Laboratory analysis including complete blood cell count (CBC), erythrocyte sedimentation rate (ESR), chemistry profile, creatine kinase (CK), aldolase, 25-hydroxyvitamin D, 1,25-dihydroxyvitamin D, serum protein electrophoresis, fungal serologies, sensitive TSH, parathyroid hormone, C-reactive protein (CRP), serum angiotensin converting enzyme (ACE) and urinalysis were unremarkable.

Ten months after the initial evaluation, the patient developed new bilateral L5 radiculopathies and unintentional weight loss. An MRI of the lumbar spine revealed retroperitoneal, epidural and paraspinal enhancing soft tissue masses concerning for metastatic disease (Figure 2). The patient was unable to tolerate MRI imaging of the head and therefore a CT was obtained that showed low attenuation in the deep and subcortical white matter of the right parietal region underlying her previous parietal craniotomy as well as the left frontal convexity hypodensity without contrast enhancement. Given lack of recent intracranial imaging for comparison this was considered indeterminate for post-operative changes versus local recurrence.

CT-guided biopsies of both the sizable retroperitoneal mass and right pelvic ilium were obtained. Each location demonstrated a 1p/19q co-deleted anaplastic oligodendroglioma (Figure 3).

As oligodendroglioma is a chemotherapy-sensitive neoplasm, particularly in the setting of 1p/19q co-deletion, treatment with oral temozolomide was recommended.²⁹ In June 2013, she completed 14 cycles of temozolomide with a good response resulting in radiologically stable disease and improvement of her diffuse pain. However, in December 2013, she was seen at an outside hospital in consultation with our service with increasing bone pain and signs of cranial nerve III palsy. A MRI was performed with a new finding of a T2 hyperintense, solid/cystic mass involving the clivus and skull base, extending to the optic chiasm. (Figure 4). Due to a progression of the disease, the patient started Lomoustine (CCNU) and Avastin with good clinical response and stable radiologic disease.

Discussion

It is extremely rare for primary brain tumors to metastasize outside of the CNS.^{17,27,28,30} Lungs and lymph nodes are the most involved sites with distant metastasis from primary CNS tumors suggesting hematogenous and lymphogenous pathways of dissemination.

Without surgical disruption, brain tumors are unlikely to metastasize via a hematogenous route. The thick walled larger veins of the brain present a difficult barrier to tumor invasion and the fast growth rate of CNS tumors within a space limited organ may compress and thrombose smaller veins further preventing metastatic escape. However, in event of a surgery, these conditions may be violated, increasing risk of metastasis.^{17,31}

Lymphatic spread may present a more viable avenue for metastasis in the undisturbed brain tumor. In 1983 McComb demonstrated lymphatic drainage of cerebrospinal fluid into extracranial tissue which may explain the high incidence of metastasis from CNS tumors in cervical or retroauricular lymph nodes. More recently, functional lymphatic vessels have been described lining the dural venous sinuses.³²

It has been previously suggested that due to the paucity of connective tissue stroma in the brain, sub-populations of cells capable of invasion and spread through connective tissue are not selected for as they are in non-CNS tumors.^{17,31}

A systematic review of the literature found a total of 21 papers reporting 34 cases of bony metastasis from oligodendrogliomas between 1951 and 2014.^{5,10-27,33,34} From the total of 34 cases, 21 (61.7%) were male and the mean age was 38 years (range: 7-71 years). The most common site of bony metastasis was the spinal vertebral body (90%), while the appendicular skeleton involvement was reported in only 6

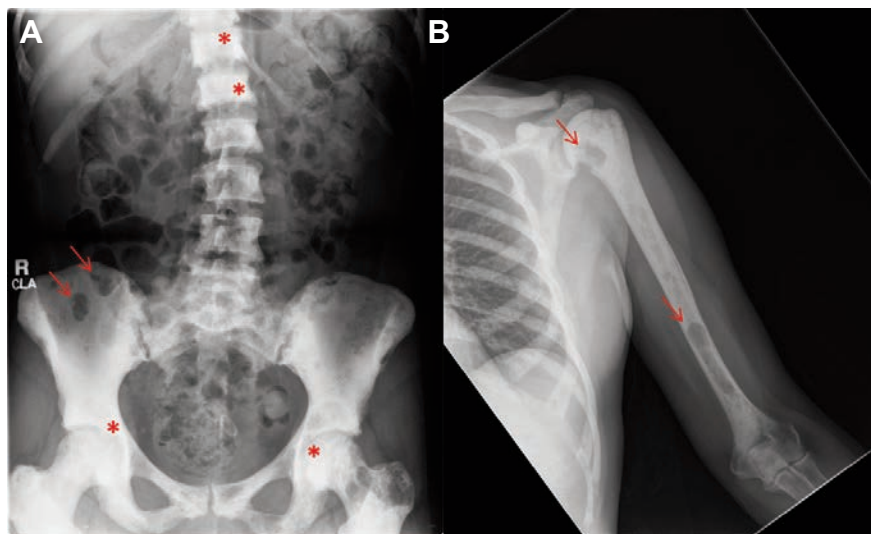

Figure 1. Bone survey for metastatic lesions. A) Diffuse mixed areas of lucency (arrows) and sclerosis (*) in the axial skeleton. B) Scattered areas of erosive scalloping most evident along the left humeral neck and distal region (arrows).

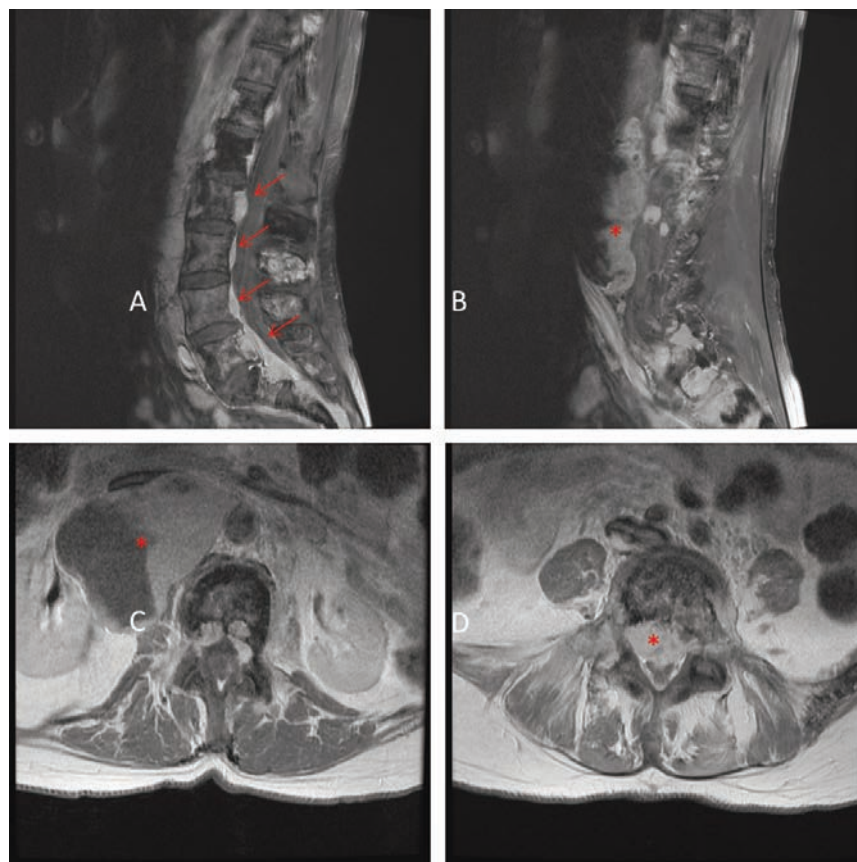

Figure 2. Lumbar spine magnetic resonance imaging (MRI). A,B) Sagittal T1-weighted MR image with contrast showing paraspinal enhancing soft tissue masses (arrows) and a large heterogeneous retroperitoneal mass extending from L1 through S1 (*). C) Axial T1-weighted MR image with contrast showing partially cystic and partially enhancing retroperitoneal mass measuring 6.0x6.8x11.9 cm3 (*). D) Severe narrowing of the spinal canal below the level of L5 (*).

studies. The mean time between the primary tumor and the first symptoms of the metastasis manifestation was 45 months and the overall survival was 54 months on average. The patient's survival after the metastasis diagnosis was 11.9 months.²⁸

Two primary patterns of ODG metastasis have been described.¹⁸ Pattern 1 is characterized by regional recurrence with scalp and cervical lymph node involvement and is associated with multiple craniotomies. Pattern 2 shows distant metastases without regional recurrence, as in this case, and is associated with radiation and chemotherapy, raising the possibility that early aggressive therapy alters the biology of the disease in a way that favors metastasis. It is unknown whether the characterization of *anaplastic* histopathologic grading predisposes these tumors to extraneural metastasis or whether external factors such as longer-survival, multiple craniotomies, and shunts play a larger role.¹⁴

A particular predilection for bone has been reported in oligodendrogliomas. Our patient presented with a disseminated mixed lesion throughout the axial and appendicular skeleton. The predilection for bone tissue was explained by Zustovich *et al.*³⁵ based on the presence of Neural Cell Adhesion Molecule (NCAM), largely expressed by gliomas and also in osteoblasts.^{36,37} Of particular interest in the current case, were the areas of skeletal hyperostosis directly associated with areas of bony tumor involvement. In the vertebral lesions, the patient had a T score 9 points above the mean score expected for her age and sex (Figure 5). Osteoblastic metastatic ODG lesions have been described previously in the literature,^{13,24,38} however this is the first reported case of widespread skeletal hyperostosis secondary to metastatic ODG. The questions of whether initial chemoradiotherapy and/or prolonged survival are risk factors for metastasis of oligodendroglioma are of special importance in the light of recent clinical trial results which have made treatment with both radiation and chemotherapy the standard of care for anaplastic oligodendroglial tumors, particularly those tumors harboring 1p/19q codeletion.²⁹ Further, this case demonstrates that patients with 1p19q co-deleted anaplastic oligodendroglioma disease progression may be symptomatically managed with temozolomide, as this patients pain improved with therapy. Recent data also suggests that combined chemoradiotherapy may prolong survival in patients with WHO grade II glioma as well,³⁹ though this has not yet become the standard of care.

Conclusions

Metastatic oligodendroglioma is a very rare

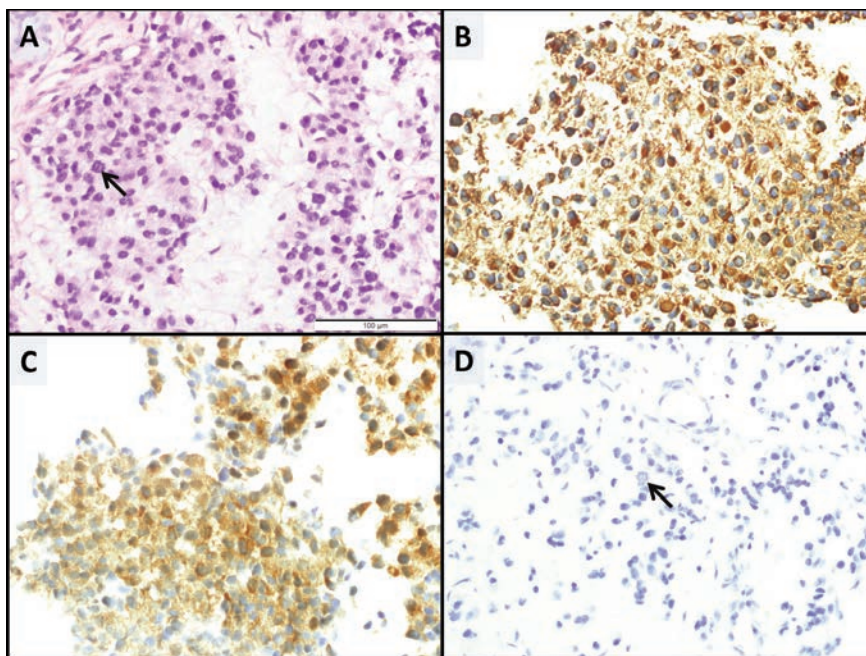

Figure 3. A) Right iliac bone fine needle aspiration/biopsy, 400× original magnification. Hematoxylin and Eosin (H&E) demonstrates the tumor cells to have relatively round nuclei and the tumor has a loose somewhat myxoid background. Mitotic figures are readily identified on the H&E as well as on the immunohistochemical stained slides (arrows). B) GFAP C) Mutant IDH (IDH1-R132H), and D) Oscar Keratin immunohistochemical stains. The tumor cells are noted to be strongly positive for GFAP and Mutant IDH while being negative for Oscar Keratin. This staining profile in conjunction with the morphology and the clinical history of an oligodendroglioma, support the diagnosis of a metastatic oligodendroglioma.

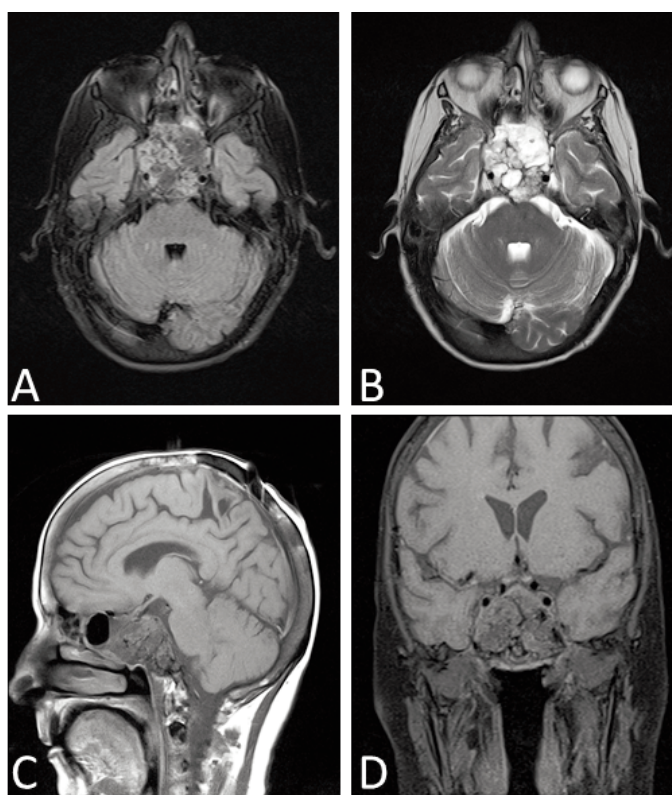

Figure 4. Brain magnetic resonance imaging (MRI) taken on 2015. A) Axial T1-weighted MR image showing an expansile complex cystic/solid mass involving clivus and skull base. B) Axial T2-weighted MR image. C) Sagittal T1 MRI showing involvement of sphenoid sinus and considerable cystic feature of the lesion. D) T1 MRI coronal section.

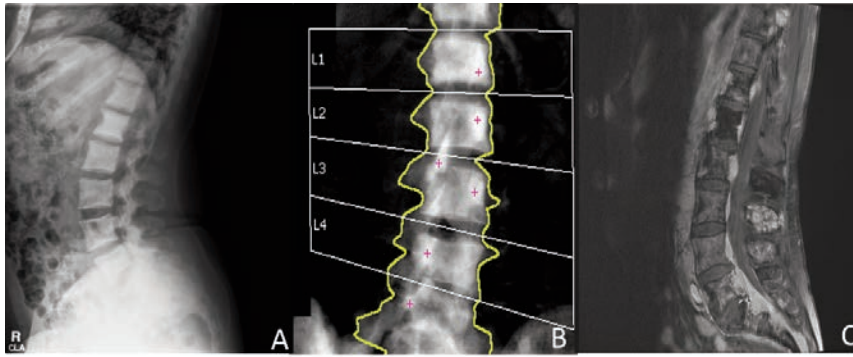

Figure 5. A) Lumbar spine X-ray showing sclerotic lesion in L1 vertebral body. B) Bone densitometry scan showing higher scores in L1 vertebral body (t-score 9.0; z-score 10.2). C) Sagittal lumbar magnetic resonance imaging showing decreased T1 signal at L1 vertebral body corresponding to the area of sclerosis seen on radiographs.

disease with a variety of different manifestations. Our paper presented a new manifestation of oligodendroglial bony metastasis causing osteosclerosis. This suggests a new yet rare differential diagnosis in patients with rheumatologic manifestations and previous history of malignant gliomas.

References

- Martens T, Matschke J, Müller C, et al. Skeletal spread of an anaplastic astrocytoma (WHO grade III) and preservation of histopathological properties within metastases. *Clin Neurol Neurosurg* 2013;115:323-8.
- Nauen DW, Li QK. Cytological diagnosis of metastatic glioblastoma in the pleural effusion of a lung transplant patient. *Diagn Cytopathol* 2014;42:619-23.
- Awan M, Liu S, Sahgal A, et al. Extra-CNS metastasis from glioblastoma: a rare clinical entity. *Exp Rev Anticancer Ther* 2015;15:545-52.
- Kalokhe G, Grimm SA, Chandler JP, et al. Metastatic glioblastoma: case presentations and a review of the literature. *J Neurooncol* 2012;107:21-7.
- Smith DR, Hardman JM, Earle KM. Metastasizing neuroectodermal tumors of the central nervous system. *J Neurosurg* 1969;31:50-8.
- Piccirilli M, Brunetto GMF, Rocchi G, et al. Extra central nervous system metastases from cerebral glioblastoma multiforme in elderly patients. Clinico-pathological remarks on our series of seven cases and critical review of the literature. *Tumori* 2008;94:40.
- Chui A, Herbertt K, Wang L, et al. eds. Risk of tumor transmission in transplantation from donors with primary brain tumors: an Australian and New Zealand registry report. *Transplantation proceedings*; 1999.
- Mork SJ, Lindegaard KF, Halvorsen TB, et al. Oligodendroglioma: incidence and biological behavior in a defined population. *J Neurosurg* 1985;63:881-9.
- Winn HR. *Youmans neurological surgery*. 6th ed. Amsterdam: Elsevier; 2011.
- Al-Ali F, Hendon AJ, Liepmann MK, et al. Oligodendroglioma metastatic to bone marrow. *AJNR Am J Neuroradiol* 2005;26:2410-4.
- Bruggers C, White K, Zhou H, Chen Z. Extracranial relapse of an anaplastic oligodendroglioma in an adolescent: case report and review of the literature. *J pediatric Hematol/Oncol* 2007;29:319-22.
- Giordana MT, Chimenti G, Leonardo E, et al. Molecular genetic study of a metastatic oligodendroglioma. *J Neurooncol* 2004;66:7.
- Jellinger KA, Minauf M, Salzer-Kuntschik M. Oligodendroglioma with extraneural metastases. *J Neurol Neurosurg Psychiatry* 1969;32:249-53.
- Kim JG, Park CO, Hyun DK, Ha YS. Spinal epidural metastasis of cerebral oligodendroglioma. *Yonsei Med J* 2003;44:7.
- Kural C, Pusat S, Sentürk T, et al. Extracranial metastases of anaplastic oligodendroglioma. *J Clin Neurosci* 2011;18:3.
- Lee CC, Jiang JS, Chen ET, et al. Cytologic diagnosis of a metastatic oligodendroglioma in a pleural effusion. A case report. *Acta Cytol* 2006;50:3.
- Li G, Zhang Z, Zhang J, et al. Occipital anaplastic oligodendroglioma with multiple organ metastases after a short clinical course: a case report and literature review. *Diagn Pathol* 2014;9:16.
- Macdonald DR, O'Brien RA, Gilbert JJ, Cairncross JG. Metastatic anaplastic oligodendroglioma. *Neurology* 1989;39:1593-6.
- Merrell R, Nabors LB, Perry A, Palmer CA. 1p/19q chromosome deletions in metastatic oligodendroglioma. *J Neurooncol* 2006;80:5.
- Morrison T, Bilbao JM, Yang G, Perry JR. Bony metastases of anaplastic oligodendroglioma respond to temozolomide. *Can J Neurol Sci* 2004;31:102-8.
- Nakamura O, Watanabe T, Nomura K, Nakajima T. [Diffuse bone marrow metastasis of an anaplastic oligodendroglioma]. No shinkei geka *Neurological surgery* 1985;13:903-9. [Article in Japanese].
- Newman HF, Howard GC, Reid PM. Metastatic oligodendroglioma presenting as a leukoerythroblastic anaemia. *Eur J Surg Oncol* 1985;11:287-8.
- Noshita N, Mashiyama S, Fukawa O, et al. Extracranial metastasis of anaplastic oligodendroglioma with 1p19q loss of heterozygosity—case report. *Neurol Med Chir (Tokyo)* 2010;50:4.
- Spataro J, Sacks O. Oligodendroglioma with remote metastases. Case report. *J Neurosurg* 1968;28:373-9.
- Uzuka T, Kakita A, Inenaga C, et al. Frontal anaplastic oligodendroglioma showing multi-organ metastases after a long clinical course. Case report. *Neurol Med Chir* 2007;47:174-7.
- Volavsek M, Lamovec J, Popovic M. Extraneural metastases of anaplastic oligodendroglial tumors. *Pathol Res Pract* 2009;205:502-7.
- Wu Y, Liu B, Qu L, Tao H. Extracranial skeletal metastasis in anaplastic oligodendroglioma: case report and review of the literature. *J Int Med Res* 2011;39:8.
- Liwnicz BH, Rubinstein LJ. The pathways of extraneural spread in metastasizing gliomas: a report of three cases and critical review of the literature. *Hum Pathol* 1979;10:453-67.
- Gilbert MR, Wang M, Aldape KD, et al. Dose-dense temozolomide for newly diagnosed glioblastoma: a randomized phase III clinical trial. *J Clin Oncol* 2013;31:4085-91.
- Subramanian A, Harris A, Piggott K, et al. Metastasis to and from the central nervous system the 'relatively protected site'. *Lancet Oncol* 2002;3:498-507.
- Pansera F, Pansera E. An explanation for the rarity of extraaxial metastases in brain tumors. *Med Hypoth* 1992;39:88-9.
- Louveau A, Smirnov I, Keyes TJ, et al. Structural and functional features of central nervous system lymphatic vessels. *Nature* 2015;523:337-41.

33. Cappalaere P, Clay A, Adenis L, et al. Les metastases des tumors cerebrales primitives en dehors du nevraxe: a propos de trios observations. *Bull Cancer (Paris)* 1972;59:235-54.
34. Kummer Rv, Volk B, Dorndorf W. Extraneural metastasierendes oligodendrogliom. *Archiv Psychiatrie Nervenkrankheiten* 1977;223:287-93.
35. Zustovich F, Della Puppa A, Scienza R, et al. Metastatic oligodendrogliomas: a review of the literature and case report. *Acta Neurochir (Wien)* 2008;150:4.
36. Garin-Chesa P, Fellingner EJ, Huvos AG, et al. Immunohistochemical analysis of neural cell adhesion molecules. Differential expression in small round cell tumors of childhood and adolescence. *Am J Pathol* 1991;139:275-86.
37. Wang X, Hisha H, Taketani S, et al. Neural cell adhesion molecule contributes to hemopoiesis supporting capacity of stro-mal cell lines. *Stem Cells* 2005;23:1389-99.
38. Ordóñez NG AA, Leavens ME. Extracranial metastases of oligodendroglioma: report of a case and review of the literature. *Neurosurgery* 1961;8:6.
39. Shaw EG, Wang M, Coons SW, et al. Randomized trial of radiation therapy plus procarbazine, lomustine, and vincristine chemotherapy for supratentorial adult low-grade glioma: initial results of RTOG 9802. *J Clin Oncol* 2012;30:3065-70.