

Subclinical enthesopathy in patients with psoriasis and its association with other disease parameters: a power Doppler ultrasonographic study

Abdelhafeez Moshrif¹, Ahmed Mosallam¹, Essam elden M. Mohamed², Wesam Gouda¹, Mostafa Doma¹

Abstract

Objective: This study aimed to determine the prevalence of subclinical enthesopathy in patients with psoriasis using power Doppler ultrasonography (PDUS) and its association with other disease parameters.

Material and Methods: A total of 50 patients with psoriasis (31 females) aged 19-70 years underwent a thorough clinical examination that included assessment of body mass index (BMI) and psoriasis area and severity index (PASI) score. Measurements of inflammatory markers, C-reactive protein (CRP), erythrocyte sedimentation rate (ESR), serum uric acid, and plain radiography of the heels, knees, and sacroiliac joints were performed for all patients. Patients without clinical evidence of arthritis or enthesitis underwent an ultrasonographic (US) examination. According to the US examination, patients were classified into group I (patients with enthesitis) and group II (patients without enthesitis).

Results: In group I, Achilles enthesitis was the most common site of US enthesitis (33.3%), followed by distal patellar enthesitis (22.2%), proximal patellar enthesitis (16.7%), quadriceps enthesitis (16.7%), and plantar aponeurosis enthesitis (11.1%). There was a statistically significant positive correlation between the occurrence of enthesitis and the patient's age, disease duration, PASI score, BMI, and hyperuricemia ($p < 0.05$ for each). In contrast, there was no significant correlation between enthesitis and sex or radiographic sacroiliitis ($p > 0.05$ for each).

Conclusion: In addition to the importance of PDUS as a complimentary tool for examining enthesitis in patients with psoriasis, the presence of high PASI score, increased BMI and hyperuricemia, and a long disease duration can be considered as predictive parameters for the presence of psoriatic enthesitis.

Keywords: Psoriasis, enthesopathy, power Doppler ultrasonography

Introduction

Psoriatic arthritis, a common rheumatic disease occurring in up to one-third of patients with psoriasis, is categorized under seronegative spondyloarthropathies (1, 2). Early recognition and therapeutic interventions, particularly with new biologic treatments, are critical for preventing the destructive and debilitating changes of psoriatic arthritis (3).

Enthesitis, i.e., inflammation at the attachment of tendons and ligaments to the bones, has been suggested to be the unifying feature of psoriatic arthritis and can be considered to be enthesitis-associated disorder rather than a primary synovitic arthropathy (4).

Psoriatic enthesitis, which has been postulated to be the hallmark and initial site of joint inflammation, commonly affects the lower limbs, particularly the Achilles tendon and plantar fascia insertions to calcaneus, and is clinically manifested by the onset of spontaneous pain and tenderness upon pressure, causing difficulty in walking. Otherwise, it can be frequently asymptomatic (5, 6).

The diagnosis of enthesitis in clinical practice is usually based on conventional radiography, which can only demonstrate established bony erosions and spurs and gives little information regarding soft tissues, particularly during the early phases of enthesopathy (7).

Musculoskeletal ultrasonography (MSUS) has been confirmed to be a reliable tool in diagnosing enthesitis and is superior to clinical examination, conventional radiography, and even magnetic resonance imaging, particularly during the early stages of enthesopathic changes (7-9). Furthermore, subclinical enthesitis detected using MSUS, particularly with a power Doppler signal, has a predictive value for



1 Department of Rheumatology, Al-Azhar University School of Medicine, Assiut, Egypt

2 Department of Rheumatology and Andrology, Al-Azhar University School of Medicine, Assiut, Egypt

Address for Correspondence:
Abdelhafeez Moshrif, Department of Rheumatology, Al-Azhar University School of Medicine, Assiut, Egypt

E-mail: dr.moshrif@live.com

Submitted: 8 June 2016

Accepted: 2 November 2016

©Copyright by 2017 Medical Research and Education Association - Available online at www.eurjrheumatol.org.

the development of structural damage in patients with psoriasis (10).

However, there is still a paucity of studies regarding the US findings of psoriatic enthesitis and their association with other clinico-radiographic abnormalities.

This study aimed to determine the prevalence of subclinical enthesopathy in patients with psoriasis using PDUS and to determine its association with other disease parameters.

Material and Methods

This study was conducted at the Departments of Rheumatology and Dermatology in our university hospital. A total of 50 (31 females) patients with psoriasis (clinically diagnosed and confirmed by skin biopsy) were recruited from the outpatient clinic of the Department of Dermatology. The age of the patients ranged from 19 to 70 years, and the duration of psoriasis ranged from 2 to 15 years.

Patients with evidence of other rheumatic or dermatological diseases, gout, malignancies, infections, previous surgical intervention, or local injections in the examined areas were excluded. Informed consent was obtained from each patient. The study was approved by our University Medical Ethics Committee.

A substantial clinical history was obtained from the patients regarding age, sex, disease duration, and previous history of arthritis/arthritis/enthesopathy or relevant drug treatments for psoriasis. In addition, the skin lesion severity was assessed using the psoriasis area and severity index (PASI) score (11). All patients underwent clinical examination with special regard to the presence of Achilles tendinitis, plantar fasciitis, and quadriceps tendinitis or patellar ligament abnormalities. The condition was considered symptomatic if tendons were swollen, pain was spontaneous or elicited along the course of the tendon or at the tendon level or fascial insertion, or any other functional impairment. Body mass index (BMI) was calculated according to the World Health Organization classification, i.e., weight in kg/height in m² (12).

Laboratory studies

Five milliliters of venous blood were collected from each patient; 2 mL on EDTA for erythrocyte sedimentation rate using the Westergren method, and 3 mL for the C-reactive protein using the latex agglutination test and fasting serum uric acid using a spectrophotometer.

Plain X-rays were taken of both sacroiliac joints (anteroposterior view), both feet and heels (an-

Table 1. Demographic findings of the study population

Variables	Patients
Age range (mean±SD), years	19–70 (33.8±11.2)
Sex	
Female	31 (62%)
Male	19 (38%)
Disease duration range (mean±SD), years	2–12 (7.7±3.4)
PASI score range (mean±SD), %	2.7–33.2 (21.1±7.3)
BMI range (mean±SD)	19.5–42 (29.9±6.4)
ESR	
Elevated (>20 mm/h)	6 (12%)
Normal	44 (88%)
CRP	
Positive (>6 mg/L)	9 (18%)
Negative	41 (82%)
Rheumatoid factor	
Positive (>1/8)	4 (8%)
Negative	46 (92%)
SUA	
Normal (<6 mg/dL)	38 (76%)
Elevated	12 (24%)
Radiographic sacroiliitis	6 (12%)
Heel X-ray	
Normal	41 (82%)
Abnormal (calcified Achilles tendon or calcaneal spur)	9 (18%)
Ultrasonographic findings (%)	
Normal	32 (64%)
Abnormal (enthesitis)	18 (36%)

PASI: Psoriasis Area and Severity Index; BMI: Body Mass Index; ESR: erythrocyte sedimentation rate; CRP: C-reactive protein; SUA: serum uric acid

teroposterior and lateral views), and both knees (anteroposterior and lateral views; “standing”).

Real time MSUS using a Toshiba Xario200, Tokyo, Japan with a linear 10–12-MHz probe was performed in a dark room by two rheumatologists (A.M. and W.G.) who were completely trained in MSUS and who were blinded to the clinical data. The contact gel was applied to the skin to provide an acoustic interface.

The following five entheses were bilaterally scanned in longitudinal and axial planes: quadriceps insertion into the upper pole of the patella, patellar tendon insertion into the lower pole of the patella and that into the tibial tuberosity (patient in the supine position and

extending the knees), and Achilles tendon and plantar aponeurosis insertions into the calcaneal bone (patient in the prone position and the feet hanging over the edge of the examination table at 90° flexion). The US findings were scored using the Glasgow Ultrasound Enthesitis Scoring System (GUESS) (13).

Each enthesis was scanned in grayscale to detect morphostructural changes and subsequently with the power Doppler technique to detect abnormal blood flow. The presence of at least one of the following early US findings is diagnostic for enthesitis: loss of normal fibrillar echogenicity, hypoechoic swelling of the tendon insertion, enthesophytes, effusions, and power Doppler signal (14).

Patients were classified according to the presence or absence of enthesitis into group I or group II, respectively. Group I comprised 18 patients (36%) and group II comprised 32 patients (64%).

The results were analyzed by the Statistical Package for the Social Sciences (SPSS) version 11 (SPSS Inc.; Chicago, IL, USA). Categorical data parameters were presented as frequency and percentage. Categorical data were compared using chi-square test.

A descriptive analysis was performed for all study variables, and the values were presented as absolute and relative frequencies for qualitative variables and mean and standard deviation for continuous variables. A p value of <0.05 was considered to be statistically significant.

Results

This study was included 50 patients with psoriasis (19 males and 31 females), and the age ranged from 19 to 70 years (mean, 33.8±11.2 years) and the disease duration ranged from 2 to 15 years (mean, 7.7±3.4 years). Twenty-six percent of patients had PASI score of <15, 30% had PASI score of 15–25, and 44% had PASI score of >25. Regarding BMI, 22% of patients had an average weight (BMI, 18.5–24.9), 34% were overweight (BMI, 25–29.9), and 44% were

obese (BMI, >30). The demographic and clinico-radiographic characteristics of the patients are summarized in Table 1.

Early US signs of enthesitis included loss of normal fibrillar echogenicity, hypoechoic swelling of the tendon insertion, effusions, bursitis, and increased blood flow that is detectable with a power Doppler. In group I, Achilles enthesitis (33.3%) was the most common US signs of enthesitis, followed by distal patellar enthesitis (22.2%), proximal patellar enthesitis (16.7%), quadriceps enthesitis (16.7%), and plantar aponeurosis enthesitis (11.1%) with variable enthesial morphostructural abnormalities (Table 2). Figure 1 shows the different patterns of subclinical enthesitis.

There was a statistically significant positive correlation between US enthesitis and the patient's age, duration of psoriasis, BMI, and hyperuricemia (p<0.05 for each). According to the PASI score severity, 37 (74%) patients had a moderate-to-severe score, whereas 13 (26%) had a mild score. Patients with enthesitis had a more frequent moderate-to-severe PASI score (17/18=94.4%) than those without enthesitis (20/32=62.5%), indicating a significant positive correlation. Conversely, there was no significant correlation between enthesitis and sex distribution or radiographic sacroiliitis (p>0.05 for each) (Table 3).

Discussion

Common sites of enthesitis in psoriatic arthritis include the insertion of the Achilles tendon to the calcaneus bone, insertion of the plantar fascia to the calcaneus bone, insertion of the patellar tendon to the tibial tuberosity, and insertion of tendons to the humerus (15). Many studies have recently documented the validity of MSUS for detecting subclinical enthesitis in patients with psoriasis and psoriatic arthritis (7-9, 14, 16-18).

In their long-term study, McGonagle et al. (4) suggested that psoriatic arthritis is an enthesitis-related disease rather than synovitis-related disease. Salvarani et al. (18) also agreed that patients with isolated peripheral enthesitis can be considered as a subset of patients with psoriatic arthritis. Asymptomatic US enthesopathy was present in 36% of patients in our study, while it was present in 56% (8), 33.3% (14), 11.6% (19), and 32.9% (20) in previous studies.

Achilles enthesitis was the most common US sign in this study. A similar observation was reported by Ozcakar et al. (8), De Simone et al. (17), and Gutierrez et al. (21).

We found a significant correlation between the patient's age and US enthesitis, as previously reported (19, 21, 22). Conversely, we found no significant difference between the sex distribution

Table 2. Distribution of the morphostructural changes in group I

	No. of patients	Enthesial thickness (n=9)		Enthesophyte (n=9)		Bone erosion (n=0)		Bursitis (n=1)	
	with enthesitis (%)	No.	%	No.	%	No.	%	No.	%
Quadriceps enthesitis	3 (16.7%)	1	11.1	2	22.2	0	0.0	0	0.0
Proximal patellar enthesitis	3 (16.7%)	2	22.2	1	11.1	0	0.0	0	0.0
Distal patellar enthesitis	4 (22.2%)	3	33.3	1	11.1	0	0.0	0	0.0
Achilles enthesitis	6 (33.3%)	1	11.1	5	55.5	0	0.0	1	100
Plantar aponeurosis enthesitis	2 (11.1%)	2	22.2	0	0.0	0	0.0	0	0.0

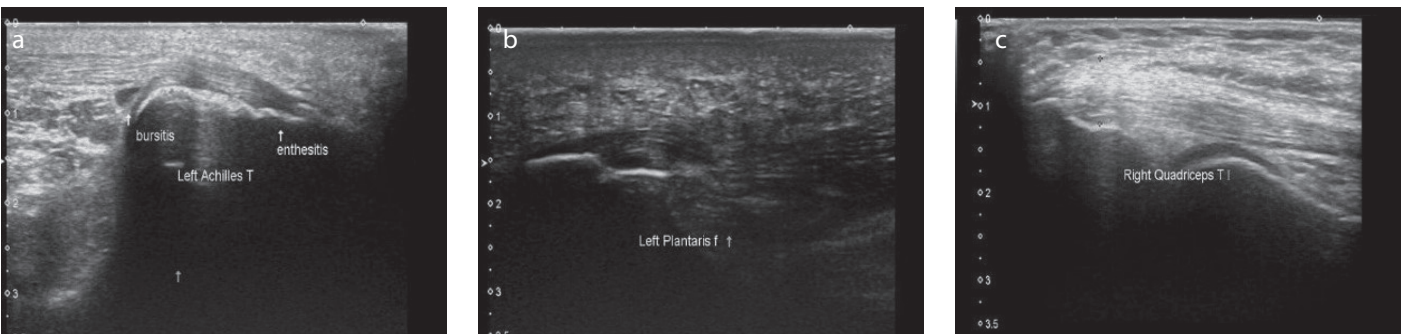

Figure 1. a-c. Different patterns of subclinical US enthesitis. Longitudinal scan of the Achilles tendon showing enthesitis in a male patient with psoriasis aged 58 years. Note the enthesophytes and swelling of the tendon with the loss of its normal fibrillar pattern (a). Longitudinal scan of plantar aponeurosis showing abnormal enthesial insertion into the calcaneus bone with an increased hypoechogenicity of the fascia (b). Longitudinal scan of quadriceps tendon showing thickening of the tendon and enthesophytes at the patellar side in a female patient with psoriasis aged 44 years (c).

Table 3. Correlation between ultrasonographic enthesitis and clinico-radiographic characteristics

Clinico-radiographic characteristics		Ultrasonographic findings				p
		Normal (n=32)		Abnormal (US enthesitis) (n=18)		
		No.	%	No.	%	
Age	<25 years	10	31.3	2	11.1	0.012 (S)*
	25 to <30 years	10	31.3	3	16.7	
	30 to <35 years	8	25.0	3	16.7	
	≥35 years	4	12.4	10	55.5	
Sex dist.	Male	12	37.5	7	38.9	0.922 (NS)*
	Female	20	62.5	11	61.1	
Disease duration	<5 years	11	34.4	2	11.1	0.044 (S)*
	5 to <10 years	11	34.4	4	22.2	
	≥10 years	10	31.2	12	66.7	
PASI score	Mild disease (PASI, <15)	12	37.5	1	5.6	0.035 (S)*
	Moderate dis. (PASI, 15–25)	7	21.9	8	44.4	
	Severe dis. (PASI, >25)	13	40.6	9	50.0	
BMI	Normal weight (18.5–24.9)	9	28.1	2	11.1	0.011(S)*
	Over weight (25–29.9)	14	43.8	3	16.7	
	Obesity (>30)	9	28.1	13	72.2	
SUA	Normal	28	87.5	10	55.6	0.011 (S)*
	Elevated	4	12.5	8	44.4	
SIJ	Normal	30	93.8	14	77.8	0.095 (NS)*
	Abnormal	2	6.3	4	22.2	

*chi-square test

PASI: Psoriasis Area and Severity Index; BMI: Body Mass Index; SUA: serum uric acid; SIJ: sacroiliac joint; S: significant; NS: non-significant

bution and US abnormalities, which was also previously reported (19).

In this study, we found a significant correlation between the disease duration and US enthesitis, which is consistent with that reported by Ozcakar et al. (8) in their study on US of the Achilles tendon in patients with psoriasis and Ash et al. (23) who examined the association between nail changes and subclinical enthesitis. This was contrary to that reported by Naredo et al. (19) and Gutierrez et al. (21). We found a statistically significant correlation between the PASI score and enthesial US findings; the same was reported by Sakkas et al. (24) in patients with psoriatic arthritis and Husic et al. (25) in their study using US for diagnosis and follow-up of psoriatic arthritis.

However, contrary to our study, De Simone et al. (17) in their US study of Achilles tendon enthesitis in 59 patients with psoriasis did not

find a correlation between the PASI score and enthesial US findings, which was same as that reported by Bandinelli et al. (26) in their study on patients with early psoriatic arthritis.

While Eder et al. (20) and Gisondi et al. (22) reported a significant correlation of US enthesitis and BMI, which is the same as our study result, Gutierrez et al. (21) did not find this correlation depending on the mean GUESS score.

We found a statistically significant correlation between hyperuricemia and enthesial US findings. This is in agreement with the study of Pineda et al. (27) who found that hyperuricemia (>6 mg/dL in males and 5.5 mg/dL in females) was clearly correlated with enthesial US findings.

According to the presence of sacroiliitis, we found no considerable difference with US enthesitis, which is in agreement with that report-

ed by Ozcakar et al. (8) in their aforementioned study.

This study has some limitations. First, absence of the analysis of intrinsic enthesopathic findings and independently correlating them to the clinico-radiographic findings of psoriasis. Second, the dichotomous manner of reporting the US findings as normal and abnormal led to considering minute enthesopathic changes as large changes. Third, although the examined entheses were 250, the dichotomous interpretation minimized the size of the study population. Furthermore, the lack of a control group is a prominent limitation because of the presence of age-related and mechanical-induced enthesitis-like lesions. Further large-scale studies with long-term follow-up are required to support our results and to help in the prediction and early diagnosis of psoriatic arthritis.

In conclusion, PDUS is an important tool for examining entheses in patients with psoriasis, and the presence of a high PASI score, an increased BMI, hyperuricemia, and a long disease duration could be considered as predictive parameters for the presence of psoriatic enthesitis.

Ethics Committee Approval: Ethics committee approval was received for this study from the ethics committee of Al Azhar University School of Medicine.

Informed Consent: Written informed consent was obtained from patients who participated in this study.

Peer-review: Externally peer-reviewed.

Author Contributions: Design - A.M., M.D.; Supervision - M.D., E.M.; Materials - W.G., E.M.; Data Collection and/or Processing - W.G., A.M.; Analysis and/or Interpretation - E.M., A.M., W.G.; Writing Manuscript - A.M.; Critical Review - E.M., M.D.

Conflict of Interest: No conflict of interest was declared by the authors.

Financial Disclosure: The authors declared that this study has received no financial support.

References

1. Menter A, Gottlieb A, Feldman SR, Van Voorhees A, Leonardi C, Gordon K, et al. Guidelines of care for the management of psoriasis and psoriatic arthritis, section 1. Overview of psoriasis and guidelines of care for the treatment of psoriasis with biologics. *J Am Acad Dermatol* 2008; 58: 826-50. [CrossRef]
2. Dimitrios TB, Ioannis OT. Psoriatic arthritis. In: Klippel JH, Stone JH, Crofford, L.e.J., White, P.H. (Eds.). *Primer on the Rheumatic Diseases*. Atlanta, GA: Arthritis Foundation 1997; 175–179.
3. Rozenblit M, Lebwohl M. New biologics for psoriasis and psoriatic arthritis. *Dermatol Ther* 2009; 22: 56-60. [CrossRef]

4. McGonagle D, Conaghan PG, Emery P. Psoriatic arthritis: a unified concept twenty years on. *Arthritis Rheum* 1999; 42: 1080-7.
5. Frediani B, Falsetti P, Storri L, Allegri A, Bisogno S, Baldi F, et al. Quadriceps tendon enthesitis in psoriatic arthritis and rheumatoid arthritis: ultrasound examinations and clinical correlations. *J Rheumatol* 2001; 28: 2566-8.
6. Scarpa R, Cuocolo A, Peluso R, Atteno M, Gisoni P, Iervolino S, et al. Early psoriatic arthritis: the clinical spectrum. *J Rheumatol* 2008; 35: 137-41.
7. Galluzzo E, Lischi DM, Taglione E, Lombardini F, Pasero G, Perri G, et al. Sonographic analysis of the ankle in patients with psoriatic arthritis. *Scand J Rheumatol* 2000; 29: 52-5. [\[CrossRef\]](#)
8. Özçakar L, Cetin A, Inanici F, Kaymak B, Gurer CK, Kölemen F. Ultrasonographical evaluation of the Achilles tendon in psoriasis patients. *Int J Dermatol* 2005; 44: 930-2. [\[CrossRef\]](#)
9. Kamel M, Eid H, Mansour R. Ultrasound detection of heel enthesitis: A comparison with magnetic resonance imaging. *J Rheumatol* 2003; 30: 774-8.
10. El Miedany Y, El Gaafary M, Youssef S, Ahmed I, Nasr A. Tailored approach to early psoriatic arthritis patients: clinical and ultrasonographic predictors for structural joint damage. *Clin Rheumatol* 2015; 34: 307-13. [\[CrossRef\]](#)
11. Feldman SR, Krueger GG. Psoriasis assessment tools in clinical trials. *Ann Rheum Dis*. 2005; 46: 65-8. [\[CrossRef\]](#)
12. WHO Expert Consultation. Appropriate body-mass index for Asian populations and its implications for policy and intervention strategies. *Lancet* 2004; 363: 157-63. [\[CrossRef\]](#)
13. Balint PV1, Kane D, Wilson H, McInnes IB, Sturrock RD. Ultrasonography of enthesal insertions in the lower limb in spondyloarthritis. *Ann Rheum Dis* 2002; 61: 905-10. [\[CrossRef\]](#)
14. De Filippis LG, Caliri A, Lo Gullo R, Bartolone S, Miceli G, Cannavò SP, et al. Ultrasonography in the early diagnosis of psoriasis-associated enthesopathy. *Int J Tissue React* 2005; 27: 159-62.
15. Heuft-Dorenbosch L, Spoorenberg A, van Tubergen A, Landewé R, van der Tempel H, Mielants H, et al. Assessment of enthesitis in ankylosing spondylitis. *Ann Rheum Dis* 2003; 62: 127-32. [\[CrossRef\]](#)
16. Filippucci E, De Angelis R, Salaffi F, Grassi W. Ultrasound, skin and joints in psoriatic arthritis. *J Rheumatol* 2009;36 (Suppl I):83-35-38.
17. De Simone C, Guerriero C, Giampietruzzi AR, Costantini M, Di-Gregorio F, Amerio P. Achilles tendinitis in psoriasis: clinical and sonographic findings. *J Am Acad Dermatol* 2003 ;49 :217-22. [\[CrossRef\]](#)
18. Salvarani C, Cantini F, Olivieri I, Macchioni P, Niccoli L, Padula A, et al. Isolated peripheral enthesitis and/or dactylitis: a subset of psoriatic arthritis. *J Rheumatol* 1997; 24: 1106-10.
19. Naredo E, Möller I, de Miguel E, Batlle-Gualda E, Acebes C, Brito E, et al. High prevalence of ultrasonographic synovitis and enthesopathy in patients with psoriasis without psoriatic arthritis: a prospective case-control study. *Rheumatology* 2011; 50: 1838-48. [\[CrossRef\]](#)
20. Eder L, Barzilai M, Peled N, Gladman DD, Zisman D. The use of ultrasound for the assessment of enthesitis in patients with spondyloarthritis. *Clin Radiol* 2013; 68: 219-23. [\[CrossRef\]](#)
21. Gutierrez M, Filippucci E, De Angelis R, Salaffi F, Filosa G, Ruta S, et al. Subclinical enthesal involvement in patients with psoriasis: an ultrasound study. *Semin Arthritis Rheum* 2011; 40: 407-12. [\[CrossRef\]](#)
22. Gisondi P, Tinazzi I, El-Dalati G, Gallo M, Biasi D, Barbara LM, et al. Lower limb enthesopathy in patients with psoriasis without clinical signs of arthropathy: a hospital-based case-control study. *Ann Rheum Dis* 2008; 67: 26-30. [\[CrossRef\]](#)
23. Ash ZR, Tinazzi I, Gallego CC, Kwok C, Wilson C, Goodfield M, et al. Psoriasis patients with nail disease have a greater magnitude of underlying systemic subclinical enthesopathy than those with normal nails. *Ann Rheum Dis* 2012; 71: 553-6. [\[CrossRef\]](#)
24. Sakkas LI, Alexiou I, Simopoulou T, Vlychou M. Enthesitis in psoriatic arthritis. *Semin Arthritis Rheum* 2013; 43: 325-34. [\[CrossRef\]](#)
25. Husic R, Anja Ficjan A, Christina Duftner C, Dejaco C. Use of ultrasound for diagnosis and follow-up of psoriatic arthritis. *EMJ Rheumatol* 2014; 65-72.
26. Bandinelli F, Prignano F, Bonciani D, Bartoli F, Collaku L, Candelieri A, et al. Ultrasound detects occult enthesal involvement in early psoriatic arthritis independently of clinical features and psoriasis severity. *Clin Exp Rheumatol* 2013; 31:219-24.
27. Pineda C, Amezcua-Guerra LM, Solano C, Rodriguez-Henríquez P, Hernández-Díaz C, Vargas A, et al. Joint and tendon subclinical involvement suggestive of gouty arthritis in asymptomatic hyperuricemia: an ultrasound controlled study. *Arthritis Res Ther* 2011; 13: R4. [\[CrossRef\]](#)