

A 30-year-old pregnant patient with massive haemoptysis and influenza A: Atypical presentation of a common pathogen

Philippe Nguyen, Florence Weber and Michèle Mahone

Abstract

A 30-year-old woman presented at 19 weeks of gestation with symptoms of sore throat, rhinorrhea and haemoptysis that progressed to massive haemoptysis. Her medical history included asthma and a history of smoking prior to pregnancy. Investigations revealed no obvious cause of bleeding. Right lower lobe lobectomy was performed, given the suspicion of a lesion within the intermediate bronchus. The patient developed adult respiratory distress syndrome around 36 h postoperatively. Polymerase chain reaction testing on bronchoalveolar lavage samples was positive for influenza A. Therapy with oseltamivir was initiated. She was discharged two weeks later. This is a rare case of a severe complication from seasonal inter pandemic influenza during pregnancy, which underscores the importance of immunization for pregnant women.

Keywords

Haemoptysis, influenza, pregnancy, respiratory infection

Introduction

Pregnancy has been linked to worse prognoses during influenza pandemics. Literature from the 2009 H1N1 influenza pandemic reported few cases of haemoptysis as a presenting symptom.^{1,2} We present a rare case of severe haemoptysis in a pregnant woman, possibly due to influenza.

Case presentation

A 30-year-old woman with a 10 pack-years smoking history and asthma consulted at 14-weeks' gestation for haemoptysis. She had no personal or familial history of arteriovenous malformation or bleeding diathesis. She had no fever, chills, myalgia, chest pain or epistaxis. She had been using her bronchodilator daily since the beginning of the pregnancy due to increased dyspnoea. Her vital signs remained stable except for mild tachycardia, with no recurrence of haemoptysis. Blood work yielded normal coagulation, renal and hepatic function. Initial haemoglobin level was 111 g/L. Chest X-rays showed a small infiltrate in the right middle lobe, which had almost disappeared on repeat films the next day. A ventilation-perfusion scan was negative. Foetal echocardiography was normal. No definite source of bleeding was found, and she was discharged on inhaled fluticasone and standard follow-up with her obstetrician.

She consulted again at 19-weeks' gestation for recurrence of haemoptysis. Despite initial improvement after discharge, five days before this admission she developed a sore throat, rhinorrhoea, and coloured sputum. She had no fever, chills, myalgia, or headache. She had coughed around 100 mL of blood. History was negative for symptoms of thromboembolic disease, gastrointestinal symptoms, tuberculosis risk factors, and symptoms of connective tissue disease. Influenza vaccination status was not noted.

On physical examination, O₂ saturation of 80% was noted which normalized with supplemental oxygen. Crackles were heard in the right inferior lung. Haemoglobin level was 101 g/L. Her blood work-up was normal. Chest X-rays showed an alveolar infiltrate in the right lower lobe. An echocardiogram showed normal cardiac function.

A bronchoscopy showed an organized lesion within the intermediate bronchus that obstructed 80% of the lumen. Coagulated blood and

oozing could be seen behind the lesion. She was immediately transferred to a tertiary centre for possible endobronchial intervention and/or angioembolization.

Upon arrival at the tertiary centre the patient had stable vital signs, with O₂ saturation of 96% on room air. Her haemoglobin concentration had dropped to 85 g/L. She underwent another bronchoscopy during which blood was continuously aspirated and no lesion could be detected. Her O₂ saturation dropped during the procedure and endotracheal intubation became necessary. She was sent for urgent rigid bronchoscopy which revealed bleeding from the right lower lobe, but no endobronchial lesion was seen.

A CT pulmonary angiogram was ordered (Figure 1) which showed no arteriovenous malformation and no pulmonary emboli. Even though the right bronchial artery was deemed adequate for embolization, a decision was made to perform right lower lobectomy because the initial bronchoscopy suggested the possibility of bleeding from an endobronchial lesion.

There were no intraoperative complications and the patient was extubated after less than 24 h. Thirty-six hours after surgery she developed respiratory distress and bilateral pulmonary infiltrates. Her condition worsened and necessitated re-intubation and high-frequency oscillatory ventilation. Bronchoscopy revealed no bleeding from the airway or alveoli, but polymerase chain reaction (PCR) testing from bronchoalveolar lavage was positive for influenza A. Treatment with oseltamivir was started. The patient's condition gradually improved, and she was discharged two weeks later.

Histopathological analysis of the surgical specimen yielded fresh bronchocentric bleeding, respiratory bronchiolitis, and elements of chronic and acute airway inflammation possibly from infection. There were no signs of malignancy, vasculitis or capillaritis.

Department of Internal Medicine, Saint-Luc Hospital, Centre Hospitalier de l'Université de Montreal, Canada

Corresponding author:

Michèle Mahone, Department of Internal Medicine, Saint-Luc Hospital, Centre Hospitalier de l'Université de Montreal, 1058 St-Denis, Montreal, Quebec, H2X 3J4, Canada.

Email: michele.mahone@umontreal.ca

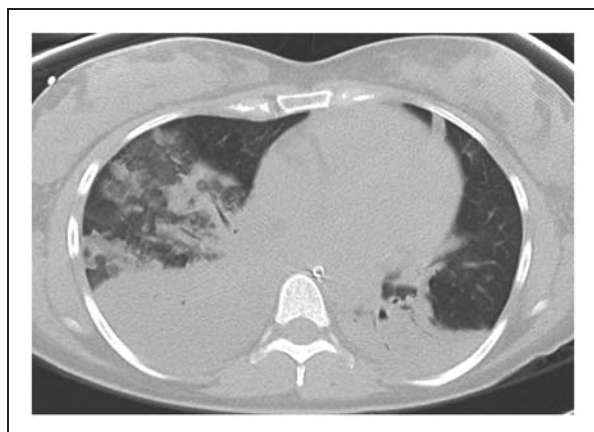

Figure 1. CT scan showing right lower lobe consolidation probably due to bleeding.

The lesion within the intermediate bronchus was determined to be a thrombus. Cultures from one of the specimens yielded *Mycobacterium gordonae*, which was considered to be a contaminant since it is ubiquitous in tap water and soil and since no granuloma were found.

The rest of her pregnancy was complicated with late mild pre-eclampsia and she was induced at 40 weeks, delivering a healthy 3750 g baby boy.

Discussion

This was a case of massive haemoptysis in pregnancy for which a definite aetiology remains unclear. The only pathogen found was influenza virus, which would make this an unusual presentation of a common pathology. This patient presented with inaugural mild haemoptysis five weeks prior to the more severe episode, and never had common flu symptoms. She had upper respiratory symptoms a few days before presenting with massive haemoptysis. The two episodes may not be related. Investigations for other aetiologies were negative, making influenza-induced hemorrhagic bronchiolitis the most probable diagnosis in the second episode (Table 1).

Idiopathic haemoptysis related to pregnancy has also been suggested as a distinct entity by some authors. Hormonal changes during pregnancy might increase the risk of haemoptysis by encouraging angiogenesis and increasing cardiac output.³ These factors may have played a role in the initial presentation of our patient.

Influenza and pregnancy

Historically, mortality and morbidity appeared to be disproportionately increased among pregnant women during influenza pandemics,^{4,5} probably due to changes in their immune systems. Even in non-pandemic influenza seasons, pregnant women tend to have a higher rate of hospitalization from respiratory illness.^{6,7} Data from the 2009 H1N1 influenza pandemic seems to confirm worse prognoses for infected pregnant women. Although pregnant women make up less than 1% of the population in the United States, during the 2009 pandemic up to 10% of hospitalized patients were pregnant and accounted for 5% of the mortality.^{1,2,8–12} Markers of worst prognosis include: (1) young age, (2) underlying conditions including asthma, obesity or diabetes, (3) illness onset in the second or third trimester and (4) initiation of antiviral treatment beyond four days after disease onset.^{1,2,8–12} It is noteworthy that our patient presented at the end of her first trimester with badly controlled asthma, and started receiving oseltamivir around five days after symptom onset.

Table 1. Etiology of haemoptysis in pregnancy.

Pseudo haemoptysis (epistaxis or gastrointestinal bleeding)
Infection (viral, bacterial, tuberculosis, fungi)
Bronchiectasia, bronchitis
Neoplasia (carcinoid, choriocarcinoma, bronchogenic)
Connective tissue disorders, vasculitis
Idiopathic
Cardiac disease (congenital disease, mitral valve and cardiomyopathy)
Vascular (thromboembolic disease, arteriovenous malformation, pulmonary hypertension)
Medications or drugs (cocaine, anticoagulant, aspirin)

Haemoptysis and influenza

Few reports from the influenza A H1N1 pandemic described haemoptysis and diffuse alveolar haemorrhage as symptoms, and no clinical or bronchoscopic descriptions were provided.^{13–15} Gilbert et al.¹⁶ described a case of diffuse alveolar haemorrhage confirmed by bronchoscopy in a 57-year-old African American woman who also presented cardinal symptoms of influenza.

Pathological studies have described changes seen in severe, influenza viral pneumonia.¹⁷ Hemorrhagic tracheitis and bronchitis have been reported,¹⁸ with zones of oedema, haemorrhage, or necrosis in the upper respiratory tract on the internal surface of the larynx and trachea.¹⁹ Our patient did not present changes characteristic of primary influenza viral pneumonia initially; however, her deterioration to adult respiratory distress syndrome (ARDS) after extubation could have been a manifestation of viral pneumonia.

Conclusion

This is a rare case of a severe complication from seasonal inter-pandemic influenza in a pregnant woman. It stresses the importance of immunization for pregnant women, particularly those with additional risk factors such as smoking or asthma. Hormonal and physiological changes due to pregnancy may have contributed to the clinical manifestations of this patient. In retrospect, lobectomy could have been averted through angioembolization, but the possibility of an endobronchial lesion being the source of bleeding weighed heavily in the decision-making process.

References

- Louie JK, Acosta A, Jamieson DJ, et al. Severe 2009 H1N1 influenza in pregnant and postpartum women in California. *N Engl J Med* 2010; 362: 27–35.
- Jamieson DJ, Honein MA, Rasmussen SA, et al. H1N1 2009 influenza virus infection during pregnancy in the USA. *Lancet* 2009; 374: 451–458.
- Peyrat E, Chabbert V, Escamilla R, et al. Idiopathic hemoptysis in pregnant women: a distinct entity? *Respir Med* 2007; 101: 2221–2223.
- Nuzum JW, Pilot I, Stangl FH, et al. Pandemic influenza and pneumonia in a large civilian hospital. *JAMA* 1918; 71: 1562–1565.
- Freeman DW and Barno A. Deaths from Asian influenza associated with pregnancy. *Am J Obstet Gynecol* 1959; 78: 1172–1175.
- Dodds L, McNeil SA, Fell DB, et al. Impact of influenza exposure on rates of hospital admissions and physician visits because of respiratory illness among pregnant women. *CMAJ* 2007; 176: 463–468.
- Neuzil KM, Reed GW, Mitchel EF, et al. Impact of influenza on acute cardiopulmonary hospitalizations in pregnant women. *Am J Epidemiol* 1998; 148: 1094–1102.

8. Siston AM, Rasmussen SA, Honein, et al. Pandemic 2009 influenza A(H1N1) virus illness among pregnant women in the United States. *JAMA* 2010; 303: 1517–1525.
9. Kumar A, Zarychanski R, Pinto R, et al. Critically ill patients with 2009 influenza A (H1N1) infection in Canada. *JAMA* 2009; 302: 1872–1879.
10. The ANZIC Influenza Investigators. Critical Care Services and 2009 H1N1 Influenza in Australia and New Zealand. *N Engl J Med* 2009; 361: 1925–1934.
11. Hayden FG. Clinical aspects of pandemic 2009 influenza A (H1N1) virus infection. *N Engl J Med* 2010; 362: 1708–1719.
12. Cao B, Li X-W, Mao Y, et al. Clinical features of the initial cases of 2009 pandemic influenza A (H1N1) virus infection in China. *N Engl J Med* 2009; 361: 2507–2517.
13. Perez-Padilla R, de la Rosa-Zamboni D, Ponce de Leon S, et al. INER working group on influenza. Pneumonia and respiratory failure from swine-origin influenza A (H1N1) in Mexico. *N Engl J Med* 2009; 361: 680–689.
14. Sertgullarindan B, Ozbay B, Gunini H, et al. Clinical and prognostic features of patients with pandemic 2009 influenza A (H1N1) virus in the intensive care unit. *Afr Health Sci* 2011; 11: 163–170.
15. Tabersi P, Moradi A, Marjani M, et al. Factors associated with death or intensive care unit admission due to pandemic 2009 influenza A (H1N1) infection. *Ann Thorac Med* 2011; 6: 91–95.
16. Gilbert CR, Kumar V and Baram M. Novel H1N1 influenza A viral infection complicated by alveolar hemorrhage. *Respir Care* 2010; 55: 623–625.
17. Taubenberger JK and Morens DM. The pathology of influenza virus infections. *Annu Rev Pathol* 2008; 3: 499–522.
18. Lucke B, Wight T and Kime E. Pathologic anatomy and bacteriology of influenza. *Arch Intern Med* 1919; 24: 154–237.
19. Soto-Abraham MV, Soriano-Rosas J, Díaz-Quiñónez A, et al. Pathological changes associated with the 2009 H1N1 virus. *N Engl J Med* 2009; 361: 2001–2003.