

## TWO HUNDRED AND ONE CASES OF INTRACRANIAL TUBERCULOMA TREATED SURGICALLY

BY

C. ARSENI

*From the Neurosurgical Clinic, Bucharest, Rumania*

Of 38,510 patients admitted to the Neurosurgical Clinic of Bucharest during the 23-year period 1935-57, 2,757 were operated upon for expanding intracranial lesions. These included 201 cases of tuberculoma in patients of ages varying from 3 months to 68 years, the highest incidence being recorded under 30 years of age, particularly in the age group below 20 (Table I). The relative frequency of tuberculoma in children is due to the fact that tuberculous infection is relatively commoner during childhood, usually being followed by tuberculoma within a short interval (one month to one year). In patients under 20, the tuberculoma is usually infratentorial, while after the age of 20 it is equally frequent in the infra- and in the supra-tentorial areas.

TABLE I  
FREQUENCY OF INTRACRANIAL TUBERCULOMA IN  
RELATION TO AGE

Age of patients in years Number	0-10	10-15	15-20	20-30	30-40	40-50	Over 50
	15	49	42	71	10	11	3

FIG. 1.—Horizontal section of the cerebellum. The tuberculoma is clearly outlined.

Supratentorial tuberculomas are observed more often in men than in women, in a proportion of 3 to 1, whereas those localized below the tentorium are found equally in men and in women.

We met with 32 cases of multiple tuberculoma, in 12 of which the lesions were confined to the cerebellum and in four to the brain-stem; the other 16 had both supra- and infra-tentorial tuberculomas.

The most frequently recorded site (Fig. 1) was in the posterior fossa (67%); 62.5% had a median or paramedian localization within the cerebellum, and 4.5% in the brain-stem. In the cerebrum the most frequent sites were the frontal and parietal lobes, and far less often the temporal lobes, the centrum ovale, the basal ganglia, and only exceptionally, the occipital lobe. The incidence was the same in both hemispheres (Table II).

TABLE II  
DISTRIBUTION OF SINGLE AND MULTIPLE  
TUBERCULOMAS

Number of Tuberculomas	Site		
	Cerebrum	Cerebellum	Brain-stem
169 single tuberculomas	51 { R.26 L.25	113 { R.53 L.60	5
32 multiple tuberculomas	16	12	4

Twenty per cent of the total number of tuberculomas were small (less than 15 g.) and these were usually multiple (two to six); 50% of all tuberculomas were of medium size (15 to 20 g.), 27% large (over 20 g.), and 3% were of exceptional size (60 to 100 g.). Clinical symptoms were not proportional to the size of the tuberculoma.

Sixty-six per cent were caseous tuberculomas, 28% were sclerosing, 5.5% were calcified, and one only was described as an abscess. In two-thirds of the cases we noted central necrosis (Fig. 2); in 45% the tuberculoma was in contact with the meninges of the ventricles.

The clinical symptoms were precipitated by infectious diseases, such as measles, whooping-cough, and influenza, in 13% of the cases; by



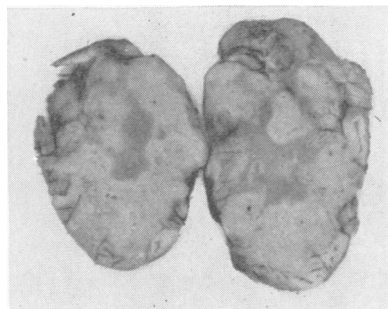

FIG. 2.—Section through a tuberculoma. Necroses are visible in the central area.

cranio-cerebral injuries in 8%; and by pregnancy, which is liable to aggravate the evolution of tuberculomas in the same way as in cerebral tumours, in 1%.

There was a history of tuberculous infection in 52% of our patients. Pulmonary tuberculosis was noted in the history of 43% of the cases, either in its progressive form (21%) or in the form of residual scars (22%). Chronic extrapulmonary tuberculous lesions were found in 9% of the cases, *viz.*, skin tuberculosis (two cases); lymph node tuberculosis (six cases); ophthalmic tuberculosis (one case); laryngitis (one case); osteo-articular tuberculosis (one case); Pott's disease (three cases); cold abscess (one case); pleuro-peritoneal tuberculosis (one case); and epididymitis (two cases).

In one case the tuberculoma appeared simultaneously with the primary infection. In 21% of the patients with active tuberculous lesions the tuberculoma developed at a late stage. It appeared most frequently (31%) several months or years after the start of the chronic disease. The tuberculoma was apparently primary in 43% of cases, but not infrequently (29%) a source of infection could be traced either within the family or in other contacts. Tuberculoma appeared simultaneously with meningitis in only 3%.

In 20% of our cases, the disease had been progressing for less than three months before the patient was admitted to the clinic; in 30% it had lasted for less than one year; in 45% it had started one to two years before admission; and in 5% between two and three years. In 15% of the cases the general health had been impaired, in 53% the degree of ill-health was moderately severe, and in 32% the general condition was good.

The clinical features of intracranial tuberculoma were found to be related to the site of the lesion and were therefore of the same order as in any other expanding intracranial process. Tuberculomas of

the cerebral hemispheres induced a local clinical syndrome in 68% of the cases; in 72% of our patients there were symptoms of intracranial hypertension; 85% of our cases had generalized or focal epileptic fits. In all cases of cerebellar tuberculoma, intracranial hypertension was present, and in 71% of them it was associated with a syndrome of localization (a cerebellar syndrome in 62%, and a syndrome of the ponto-cerebellar angle in 9%). The ponto-cerebellar angle syndrome was associated with a secondary cystic arachnoiditis of the ponto-cerebellar angle, and it was induced by tuberculomas situated in the external third of the cerebellum. In 12% of these cases we noted infratentorial tonic fits.

Tuberculomas situated in the brain-stem always induced local signs and symptoms, whereas raised intracranial tension was delayed or inapparent in 33% (Table III).

TABLE III  
CLINICAL FEATURES OF TUBERCULOMAS OF THE CENTRAL NERVOUS SYSTEM

Symptoms	Brain (67 cases)	Cerebellum (125 cases)	Brain-stem (9 cases)
Signs of intracranial hypertension	72%	100%	33%
Symptoms of localization	68%	71%	100%
No symptoms of localization	32%	29%	—
Fits of epilepsy or tonic fits of posterior fossa	85%	12%	—

There are some indications which may be helpful in arriving at a diagnosis of tuberculoma, and they include the patient's history, the clinical examination, and various complementary tests. We are entitled to expect the presence of a tuberculoma when there is a source of tuberculous infection either in the patient himself or in his environment and when there are poor living conditions or debilitating illnesses. Especially is this the case in a young patient in whom a neurological examination reveals intracranial hypertension, with changes in the fundus oculi noted in 94% of cases, either in the form of active papilloedema (51%) or of early secondary optic atrophy (43%), with or without signs of localization, and with a slow course and a tendency towards remission. A diagnosis of tuberculoma can sometimes be made without the presence of pulmonary lesions and with a negative history of tuberculosis.

The diagnosis may be further clarified by means of chest radiographs, tuberculin tests (positive in 25% of tuberculoma cases in children), and simple skull radiographs when calcification will be found in 5.5% of cases (Figs. 3 and 4). Exceptionally (1%) ophthalmoscopic examination may reveal tuberculous lesions. The E.S.R. is less important for it was increased in only 15% of instances.



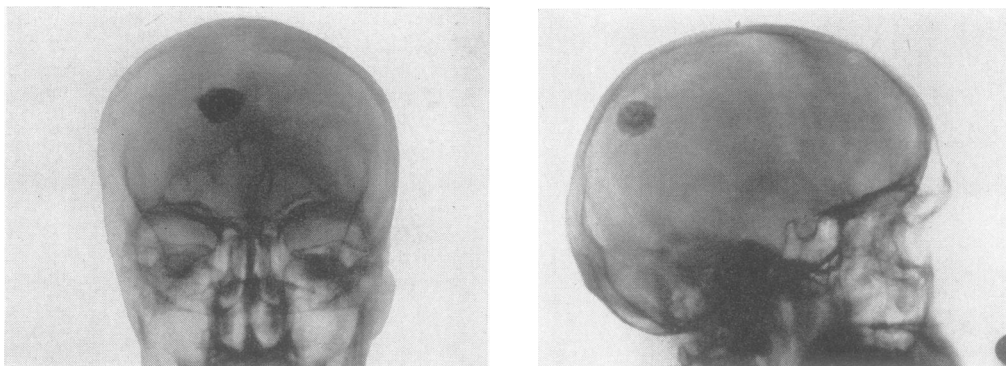

FIGS. 3 and 4.—Frontal and lateral radiographs of skull, showing characteristic tuberculoma calcifications.

Hypochromic anaemia, however, was frequently encountered, with a relatively high lymphocyte count and a lack of eosinophils. Low-grade fever was noted in 10% of the patients.

Based on a correct interpretation of the personal and family history, as well as on the neurological signs and on the complementary tests, a clinical diagnosis of cerebral tuberculoma could be made in 85% of the cases subsequently operated on.

A differential diagnosis from other intracranial expanding processes has to be made. It is sometimes difficult in those cases of tuberculoma in which there is no evidence of a previous tuberculous infection either in the patient himself or in his family, and in which the complementary tests are negative. The reverse frequently occurs in those instances of cerebral tumour in patients having recently suffered from listlessness or having a history of tuberculosis. It may be difficult to establish a differential diagnosis from occlusive basal meningitis appearing some three weeks to three months after some debilitating disease. The distinction from medulloblastoma of the posterior fossa is easily made, although both diseases are commonly met with in children with manifest signs of intracranial hypertension. In medulloblastoma marked cerebellar and pyramidal signs are often prominent and progress rapidly, while in tuberculoma focal signs are usually only slight.

The prognosis depends upon: (a) The general condition; (b) the degree and the duration of the intracranial hypertension; (c) the presence of other tuberculous lesions in the body (visceral tuberculosis in association with tuberculoma of the nervous system is of serious import); (d) the site of the tuberculoma and its relation to the dura mater and the circulation of the cerebrospinal fluid; a tuberculoma of the pons may have a fatal outcome, and tuberculomas which adhere to the dura mater or to the ventricular walls are more liable to induce

meningitis; (e) the moment of surgical intervention, since an operation at a late stage, when there is severe internal hydrocephalus and cachexia, cannot be expected to yield a good result.

The treatment of brain tuberculoma is both medical and surgical. Before the discovery of streptomycin the excision of the tuberculoma alone or with the surrounding nervous tissue was usually followed by meningitis, so in most cases we were content with simple decompression. Of the 60 patients operated on before the days of streptomycin, there was a general operative mortality of 10% and a subsequent mortality from meningitis of 40%. In radical operations, the surgical mortality added to the mortality from meningitis was as high as 84.5%. All cases of tuberculoma excised from the posterior fossa succumbed through meningitis, while six out of eight cases of excision of supratentorial tuberculoma had a fatal outcome. In palliative operations, without excision of the tuberculoma, there was a mortality of 9% through operation and of 28% through meningitis, with a survival rate of 66%. By decompression and leaving the tuberculoma untouched survival times lasting up to 19 years were obtained (Table IV).

We have operated on and treated with streptomycin 141 cases of supra- or infra-tentorial tuberculoma, with a surgical mortality of 6.3%, a mortality from post-operative meningitis of 6%, and mortality from operation plus meningitis of 12%. Complete recovery was obtained in 88% of the cases (Table V).

Surgical mortality was high in tuberculoma of the brain-stem and of the basal ganglia, as well as in cases with hydrocephalus and cachexia. However, six out of eight patients with tuberculoma of the basal ganglia have been operated on, and four of them are alive. Details of these cases may be found in a paper published elsewhere.

TABLE IV

DELAYED RESULTS RELATED TO THE SURGICAL PROCEDURE EMPLOYED IN 60 CASES OF TUBERCULOMA OPERATED BEFORE THE USE OF STREPTOMYCIN

Surgical Procedure	Site	Results			Percentage of Surgical plus Meningitis Mortality
		Alive	Surgical Mortality	Meningitis Mortality	
Palliative (decompression) (47 cases)	Infratentorial (38 cases)	26(70%)	3(8%)	9(26%)	34
	Supratentorial (9 cases)	5(55%)	1(11%)	3(37.5%)	
Radical (excision) (13 cases)	Infratentorial (4 cases)	—	1(25%)	3(100%)	84.5
	Supratentorial (9 cases)	2(22%)	1(11%)	6(75%)	
Total 60 cases			6(10%)	21(40%)	

Mortality from meningitis was early in six cases and it was due to insufficient treatment in one case; to active visceral tuberculosis in three cases; and to multiple brain tuberculomas, causing repeated attacks of meningitis in two; in another two instances meningitis appeared late, three to six

TABLE V

DELAYED RESULTS IN 141 CASES OF TUBERCULOMA OPERATED ON AND TREATED WITH STREPTOMYCIN

Surgical Procedure	Results		
	Alive	Surgical Mortality	Meningitis Mortality
Palliative (decompression) in brain-stem tuberculomas in 6 cases	2 (33%)	2 (33%)	2 (50%)
Radical (excision) infratentorial in 86 cases	76	5	5
Radical (excision) supratentorial in 49 cases	46	2	1
Total: 141 cases	124 (88%)	9 (6.3%)	8 (6%)

months after the operation, in spite of intensive post-operative treatment.

In the last 71 patients we had two post-operative casualties and no case of meningitis. All cases (12) of multiple (two to six) cerebellar tuberculoma recovered.

Streptomycin was used by the intramuscular route only in daily doses of 1 g. at a time, up to 80 g., from the time that the temperature and the cerebrospinal fluid became normal. Lately, we have added I.N.A.H. in doses of 10 mg. per kg. body weight.

## THE AUGUST (1958) ISSUE

The August (1958) issue contains the following papers:—

**Cerebellar Hypoplasia Associated with Systemic Degeneration in Early Life.** R. M. Norman and H. Ulrich.

**Clinical and Electroencephalographic Observations in Alzheimer's Disease.** F. Letemendia and G. Pampiglione.

**Investigations of E.E.G. Findings in Presenile Dementia.** D. W. Liddell.

**The Centrifugal Pathway for Micturition within the Spinal Cord.** P. W. Nathan and Marion C. Smith.

**Language Disorder in a Case of Korsakoff's Syndrome.** P. R. F. Clarke, Maria Wyke, and O. L. Zangwill.

**The Surgical Separation of Siamese Twins Conjoined by the Heads (Cephalopagus Frontalis) Followed by Normal Development.** Maitland Baldwin and Anatole Dekaban.

**Yawning.** Jacques Barbizet.

**Ophthalmic Herpes Zoster with Contralateral Hemiplegia.** C. Anastasopoulos, K. Routsonis, and C. S. Ierodiakonou.

**A Preliminary Report on the Lack of Toxicity of a Preparation of Total Rauwolfia Alkaloids.** Homai M. Colabawalla.

**The Syndrome of Acute Central Cervical Spinal Cord Injury.** Richard C. Schneider, John M. Thompson, and Jose Bebin.

**Proceedings of the Society of British Neurological Surgeons: 57th Meeting.**

**Book Reviews.**

A number of copies are still available and may be obtained from the Publishing Manager, British Medical Association, Tavistock Square, W.C.1, price 17s. 6d.