

Short reports

Fatal case of disseminated infection with the turtle bacillus *Mycobacterium chelonae*

J Paul, C Baigrie, D V Parums

Abstract

An apparently immunocompetent 78 year old woman presented with confusion, subcutaneous abscesses, and lesions of the nasopharynx. Gram positive, acid fast bacilli were isolated from her blood after 10 days' incubation. She was treated with trimethoprim-sulphamethoxazole for presumed disseminated nocardiosis but deteriorated and died. A post mortem examination showed skin and pulmonary lesions and endomyocardial fibrous plaques. Organisms isolated from the skin and lung were indistinguishable from those cultured from the blood. The organism was subsequently identified as *Mycobacterium chelonae*. Primary pulmonary infection and disseminated disease are rarely caused by this organism and bacteraemia is seldom documented.

The clinical presentation and bacteriological and histological findings are difficult to differentiate from those of disseminated nocardiosis. Isolation of the organism may fail without prolonged incubation of initial cultures and there is a danger of its being dismissed as medically unimportant. Diagnosis is further hampered because large pulmonary foci may be poorly revealed by conventional radiological examination of the chest.

Mycobacterium chelonae is one of the so-called "rapidly-growing mycobacteria" and closely resembles *M. fortuitum*, the other medically important member of the group. Once isolated, these bacteria will grow within one or two days on most routine media—unlike most other clinically important mycobacteria—but initial isolation may take from 10 to 30 days.¹ *M. chelonae* is widespread in soil and water² and causes disease in amphibians,³ reptiles⁴ and occasionally in man. The spectrum of human disease varies from local abscess formation (often related to direct inoculation) to focal pulmonary disease, postsurgical sepsis and potentially lethal disseminated illness. Death is a rarely reported outcome of this infection.

Diagnosis is much hampered in the laboratory by the initial slow growth of the organism and its close resemblance to *Nocardia* spp (being aerobic, Gram positive, acid fast,

and variably coryneform or filamentous in appearance). Clinically, diagnosis is also hampered by the considerable overlap between the spectra of disease generated by rapidly growing mycobacteria and *Nocardia* spp.

Case report

A 78 year old woman presented with anorexia, weakness, and shortness of breath. She had a history of congestive cardiac failure and chronic obstructive airways disease. On admission she was confused, cyanosed, and peripherally oedematous. There were large fluctuant subcutaneous swellings on the limbs and on the face, causing distortion of the nose. Some small necrotic, apparently embolic lesions were present in the pulps of the fingers. Results of routine investigations included haemoglobin 14.3 g/dl, white cell count $14 \times 10^9/l$, with 93% polymorphs, and an erythrocyte sedimentation rate/8 mm/first hour. Blood cultures were taken. Chest radiographs showed patchy shadowing of both lower zones. She was treated initially with intravenous cefuroxime followed by oral amoxycillin for presumed chest infection.

After 10 days of incubation of blood cultures (Bactec) Gram positive rods resembling *Propionibacterium* sp were seen. When subcultured on to blood agar and incubated aerobically at 37°C, convex, opaque, grey colonies 1 mm in diameter became apparent within 24 hours. Gram staining showed the organism to have attained a filamentous appearance. Modified Ziehl-Neelsen staining showed acid fastness. Similar organisms were seen and cultured from a cutaneous lesion aspirate.

A presumptive diagnosis of disseminated nocardiosis was made and treatment with intravenous trimethoprim-sulphamethoxazole was started. However, the patient died within 24 hours of treatment having been started. An isolate of the organism was subsequently identified by the Mycobacterial Reference Laboratory, Dulwich, London, as *M. chelonae*. In vitro sensitivity testing showed it to be resistant to all commonly used antibiotics including those recommended for treatment of this infection such as amikacin, doxycycline, trimethoprim, sulphonamides and imipenem.

Public Health
Laboratory, John
Radcliffe Hospital,
Oxford
J Paul

Nuffield Department
of Pathology and
Bacteriology, John
Radcliffe Hospital,
Headington, Oxford
OX3 9DU
C Baigrie
D V Parums

Correspondence to:
Dr DV Parums

Accepted for publication
30 October 1991

Figure 1 Macroscopic photograph taken of the right lung, sliced longitudinally down the middle. Note the large, confluent, necrotic abscesses.



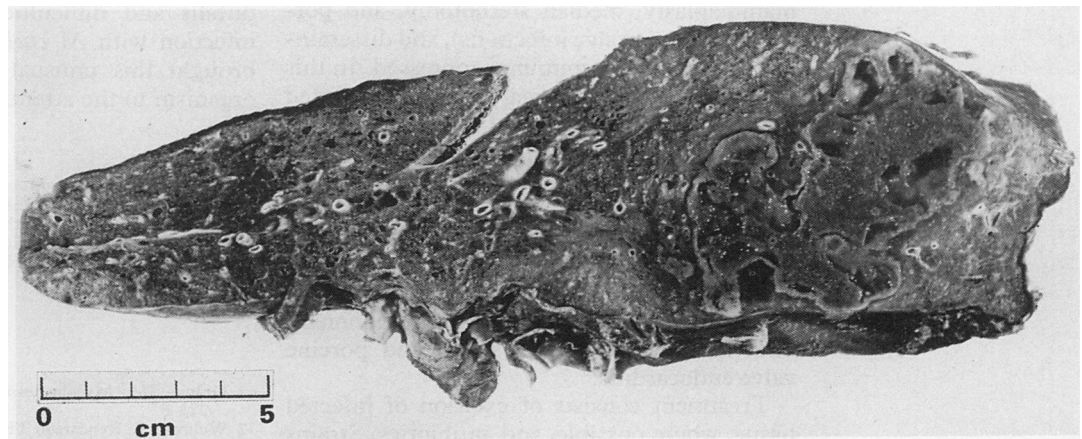

Pathological findings

The body was that of a thin, elderly woman with extremely poor dentition and pitting oedema up to the knees. The nose was misshapen and both nostrils were occluded by haemorrhagic, crusting skin lesions. Similar lesions were noted on the bridge of the nose, left cheek, around the right knee and on the pulps of the fingers. Two well circumscribed pulp infarcts were also present on the right thumb.

Bilateral pleural effusions were present. The right lower lobe was firmly adherent to the chest wall. The left lung weighed 680 g, the right lung weighed 515 g. On slicing the right lung, there were numerous confluent abscess cavities in the lower and middle lobes which were surrounded by areas of hyperaemia (fig 1).

The heart was enlarged (515 g) with left ventricular hypertrophy (17 mm wall thickness) and dilatation. The cardiac valves were normal. Several white, fibrous endomyocardium plaques were present in the left and right ventricles. The remaining organs, including the brain, were normal.

Histological examination of the skin and lungs showed confluent, necrotic, haemor-

rhagic lesions, often involving vessels and showing remarkably little evidence of healing or fibrosis (fig 2). Granulation tissue was seen around intramyocardial vessels and numerous endocardial fibrotic plaques were present.

Despite the absence of brain disease, both the necropsy and subsequent histological findings were considered to be consistent with a diagnosis of disseminated nocardiosis.

Discussion

M. chelonae was isolated from sea turtles, *Chelona corticata*, by Friedman,⁴ who called it the "Schildkröten tuberkelbazillus". He advocated the use of this organism for prophylactic vaccination against tuberculosis, but this was commonly found to cause abscesses at the injection site.¹ The organism has been referred to previously using various names, including the invalidly published *M. friedmanni*¹ and the grammatically incorrect *M. chelonei*.⁵

The rapidly growing mycobacteria *M. chelonae* and *M. fortuitum* are recognised causes of a wide variety of human infections including soft tissue and injection site abscesses,⁶⁻⁸ primary pulmonary disease,^{6,9} disseminated disease,^{6,10} sternotomy infection and prosthetic valve endocarditis.^{6,11,12} They are widespread environmental organisms, which can be cultured from soil and water,² but which seldom infect man. Localised tissue infection and abscess formation can occur following direct inoculation, as may take place during gardening injuries or injection of contaminated solutions.¹⁰ The organisms can survive in antibiotic media and can be isolated from bioprosthetic heart valves stored in such solutions¹³ and can cause prosthetic valve endocarditis.¹¹ Primary pulmonary disease is a rare but well described phenomenon.^{9,14} Disseminated disease may occur in debilitated or immunocompromised patients, or in chronic, untreated disease in the immunocompetent.

Wallace⁶ reviewed 125 cases of rapidly growing mycobacterium infection, consisting mostly of immunocompetent individuals with localised infection, penetrating injury site abscesses, and more rarely, cervical lymphadenitis and keratitis. Other categories of disease included postsurgical sepsis (augmentation

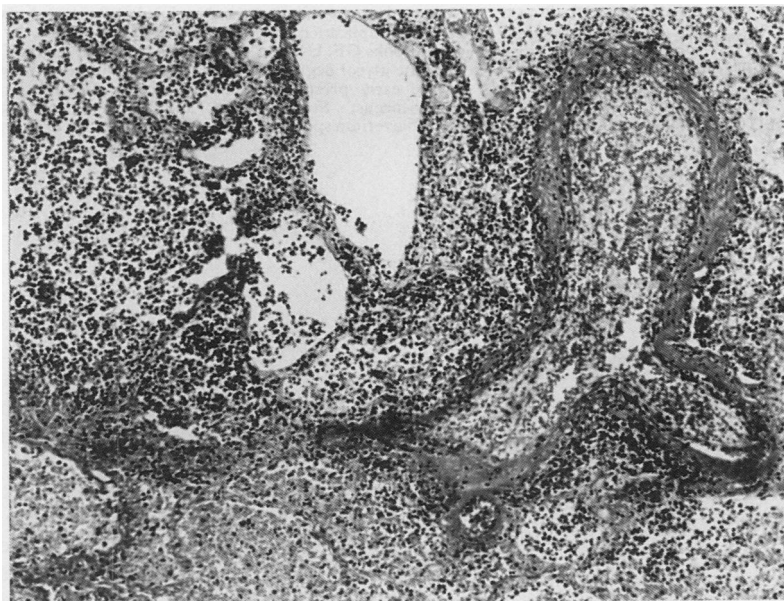

Figure 2 Histological appearances of the lung with necrosis centred around vessels, showing little evidence of granulation tissue or fibrosis (Haematoxylin and eosin).

mammoplasty, median sternotomy, and porcine prosthetic valve infections), and disseminated disease in the immunosuppressed. In this review,⁶ primary pulmonary disease accounted for 24 of 125 cases (17 of 24 *M. chelonae*), 63% of the patients being female with a mean age of 58 years. Only 38% had pre-existing illness. Bacteraemia was recorded in only 12 of 125 cases and was associated with prosthetic valve infection, disseminated disease, line sepsis or chronic chemotherapy. Death is a rarely reported outcome and is associated with pulmonary infection, sternal wound sepsis and porcine valve endocarditis.⁶

Treatment consists of excision of infected tissue, where possible, and antibiotics. Strains commonly exhibit in vitro resistance to most antibiotics, but those that have been successfully used include amikacin, doxycycline, and sulphonamides.¹⁵ Infection is rarely fatal, but endocarditis, sternal wound infection, and pulmonary and disseminated disease carry poor prognoses. When detected early enough, localised pulmonary infection may be treated adequately by excision of the affected lobe.⁹

There are many diagnostic problems associated with *M. chelonae* infection, among them a general lack of awareness which may thwart diagnosis. Large pulmonary lesions may not be readily discernible radiologically.⁶ The organism is apt to cause slowly progressing chronic disease lacking distinctive features. Infective endocarditis of a bioprosthetic heart valve has become clinically evident as late as three years after implantation.¹¹ The slow primary isolation time of the organism may result in its being missed using routine culture methods. When cultured, the organism may be mistaken for a medically unimportant diphtheroid or discounted for not being *M. tuberculosis*. Because *M. chelonae* is widespread in water, isolates may be deemed falsely positive.¹⁶

As in this case the clinical presentation and cultures may be confused with those of nocardiosis. *M. chelonae* produces arylsulphatase, a usefully distinguishing feature from *Nocardia* spp, but testing may not be available in a routine laboratory. More sophisticated methods of identification are appropriate in the reference or research laboratory.¹⁷ We hope that this report has illustrated some of the

pitfalls and difficulties in the diagnosis of infection with *M. chelonae* and that we have brought this unusual and, thus far, elusive organism to the attention of clinical pathologists.

We thank the staff of the Mycobacteria Reference Laboratory, Public Health Laboratory, Dulwich, London, for the identification and sensitivity testing of the isolates of *M. chelonae*. We also thank Professor J Grimley Evans of the Radcliffe Infirmary, Oxford, for permission to publish details of his patient.

- 1 Grange JM. *Mycobacterium chelonae*. *Tubercle* 1981;62:273-6.
- 2 Wolinsky E, Rynearson TK. Mycobacteria in soil and their relation to disease-associated strains. *Am Rev Respir Dis* 1968;97:1032-7.
- 3 Mok WY, Carvalho CM. Occurrence and experimental infection of toads (*Bufo marinus* and *B. granulosus*) with *Mycobacterium chelonae* subsp. abscessus. *J Med Microbiol* 1984;18:327-33.
- 4 Friedmann FF. Der Schildkröten tuberkelbazillus, seine Zuchtung, Biologie und Pathogenität. *Zentralblatt für Bakteriologie, Parasitenkunde, Infektionskrankheiten und Hygiene, I. Orig* 1903;34:647-62; 793-832.
- 5 von Graevenitz A, Berger U. A plea for linguistic accuracy. *Int J Syst Bacteriol* 1980;87:189.
- 6 Wallace RJ Jr, Swenson JM, Silcox VA, et al. Spectrum of disease due to rapidly growing mycobacteria. *Rev Infect Dis* 1983;5:657-79.
- 7 Jackson PG, Keen H, Noble CJ, Simmons NA. Injection abscesses due to *Mycobacterium chelonae* occurring in a diabetic patient. *Tubercle* 1981;62:277-9.
- 8 Hanson PJV, Thomas JM, Collins JV. *Mycobacterium chelonae* and abscess formation in tissues. *Tubercle* 1987;68:297-9.
- 9 Tsukamura M, Nakamura E, Kurita I, Nakamura T. Isolation of *Mycobacterium chelonae* subspecies *chelonae* (*mycobacterium borstelense*) from pulmonary lesions of 9 patients. *Am Rev Respir Dis* 1973;108:683-5.
- 10 Azadian BS, Beck A, Curtis JR, et al. Disseminated infection with *Mycobacterium chelonae* in a haemodialysis patient. *Tubercle* 1981;62:281-4.
- 11 Rumisek JD, Albus RA, Clarke JS. Late *Mycobacterium chelonae* bioprosthetic valve endocarditis: activation of implanted contaminant? *Ann Thorac Surg* 1985;39:277-9.
- 12 Wallace RJ Jr, Musser JM, Hull SI, et al. Diversity of sources of rapidly growing mycobacteria associated with infections following cardiac surgery. *J Infect Dis* 1989;159:708-16.
- 13 Laskowski LF, Marr JJ, Spargona JF. Fastidious mycobacteria grown from porcine prosthetic-heart-valve cultures. *N Engl J Med* 1977;297:101-2.
- 14 Trulock EP, Bolman RM, Genton R. Pulmonary disease caused by *Mycobacterium chelonae* in a heart-lung transplant recipient with obliterative bronchiolitis. *Am Rev Respir Dis* 1989;140:802-5.
- 15 Sanders WE Jr, Howowitz EA. Other mycobacterial species. In: Mandell GL, Douglas RG, Bennett JE, eds. *Principles and practice of infectious diseases*. 3rd edn. 1990:331-98.
- 16 Nye K, Chadha DK, Hodgkin P, et al. *Mycobacterium chelonae* isolation from broncho-alveolar fluid and its practical implications. *J Hosp Infect* 1990;16:257-61.
- 17 Fiss E, Brooks GF. Use of a siderophore detection medium, ethylene glycol degradation, and β -galactosidase activity in the early presumptive differentiation of *Nocardia*, *Rhodococcus*, *Streptomyces*, and rapidly growing *Mycobacterium* species. *J Clin Microbiol* 1991;29:1533-5.