

Effect of respiration on venous return and stroke volume in cardiac tamponade

I. T. Gabe, D. T. Mason, J. H. Gault, J. Ross, Jr., R. Zelis,
C. J. Mills, E. Braunwald, and J. P. Shillingford

From the Cardiology Branch, National Heart Institute, National Institutes of Health, Bethesda, Maryland, U.S.A., and M.R.C. Cardiovascular Unit, Hammersmith Hospital, London W.12

Measurements have been made of pressure and blood velocity in venae cavae and aorta in a patient with severe cardiac tamponade in whom there was pulsus paradoxus. The characteristic pressure changes of pulsus paradoxus were associated with variations in peak blood velocity in the ascending aorta and stroke output. Maximum filling of the right side of the heart occurred during inspiration, and was associated in time with minimum left ventricular stroke volume.

These findings point to competition for space by the ventricles in the distended pericardial sac as being the major factor in the production of pulsus paradoxus.

Pulsus paradoxus has long been recognized and was defined by Gauchat and Katz (1924) as a 'rhythmical pulse which diminishes perceptibly in amplitude or is totally obliterated during inspiration in all palpable arteries.' At the same time they described two groups of cases in which pulsus paradoxus occurred, those with enhanced intrathoracic pressure variation and those with cardiac tamponade. These authors also believed (Katz and Gauchat, 1924) that in cases of tamponade when the intrapericardial pressure was high throughout the respiratory cycle the pulmonary veins increased in size on inspiration, with consequent transient pooling of blood and reduction in the cardiac filling and left ventricular stroke volume. Dock (1961), on the other hand, suggested that in cardiac tamponade pericardial pressure rose during inspiration as a result of traction on the pericardium. Dornhorst, Howard, and Leathart (1952a), supported experimentally by Shabetai *et al.* (1965), considered that in cardiac tamponade there was competition by the two ventricles for a fixed total diastolic volume; the increased right ventricular filling in inspiration results in decreased left-sided filling. Guntheroth, Morgan, and Mullins (1967) have made observations on the blood flow and pressure in experimental tamponade in dogs, and have concluded that the variations in blood pressure during tamponade are the result of respiratory effects on the

right ventricular stroke volume, delayed by transit through the pulmonary bed and exaggerated by a small left ventricular stroke volume in a vasoconstricted state. The recent introduction of a miniature catheter tip electromagnetic velocity probe that can be used at the time of routine cardiac catheterization (Mills and Shillingford, 1967) has enabled us to study in detail the instantaneous pressure flow relation in a case of cardiac tamponade.

Methods

A 24-year-old man, three years before the present investigation at the National Institutes of Health, Bethesda, had developed massive mediastinal adenopathy. Biopsy of a cervical lymph node had confirmed the diagnosis of Hodgkin's disease. He was subsequently treated with radiotherapy to the chest and neck. He became asymptomatic with complete regression of all palpable adenopathy. Six months before admission the cardiothoracic ratio slowly increased and there was a change in the heart contour to a globular shape. Two weeks before admission he developed dyspnoea and orthopnoea. There was pulsus paradoxus. A chest x-ray showed a greatly enlarged globular cardiac outline and a right pleural effusion. During cardiac catheterization 1800 ml. of sero-sanguineous pericardial fluid was removed, with subjective relief and return of vascular and intracardiac pressures to normal limits. Subsequently there was reaccumulation of the pericardial effusion and he later underwent pericardectomy. Since then his condition has been good and he has been free from cardiovascular and respiratory symptoms.

Procedure during cardiac catheterization

Left and right routine cardiac catheterization was performed with the use of a catheter incorporating an electromagnetic velocity probe at its tip* (Mills and Shillingford, 1967) together with a lumen for the simultaneous measurement of pressure. The pressure transducer employed was a Statham P23Gb strain gauge, and recordings were made on an Electronics for Medicine photographic recorder. The natural resonant frequency of the pressure recording system was 45 c/s with a damping ratio of 0.19. The frequency response of the electromagnetic velocity probe system was ± 1 per cent to 10 c/s, with a delay of 5.9/msec. Respiratory movements were recorded from pressure changes within an air-filled compliant tube encircling the chest. Brachial artery pressure was monitored with a P23Db strain gauge.

Recordings of pressure and velocity were made in the superior and inferior venae cavae and in the ascending aorta. Unfortunately, attempts to obtain satisfactory blood velocity records in the pulmonary artery were unsuccessful. The catheter was seen on fluoroscopy to be moving vigorously during each cardiac cycle while it was in the pulmonary artery and the velocity record was greatly disturbed as a result.

Cardiac output was measured by the indicator dilution method, using a Gilford densitometer and indocyanine green. The diameter of the aorta was determined by biplane cine-angiography during the aortic injection of 45 per cent Hypaque.

Pressure and blood velocity were recorded in the superior and inferior venae cavae and in the ascending aorta before and after removal of 1800 ml. of pericardial fluid.

Results

The patient's heart rate averaged 111/min. before pericardiocentesis, while the pressures in the intracardiac chambers and main vessels were: mean right atrial pressure 18 mm. Hg, right ventricular pressure 36/22 mm. Hg, pulmonary artery pressure 36/20 mm. Hg, mean pulmonary artery wedge pressure 22 mm. Hg, and ascending aortic pressure 120/80–70/66 mm. Hg. The cardiac output was 3.4 l./min. (cardiac index 1.9 l. min.⁻¹m.⁻²). The cross-sectional area of the aorta, as measured by angiocardiology, was 4.52 cm.² After removal of 1800 ml. pericardial fluid the heart rate was 98/min. and the pressures were as follows: mean right atrial pressure 5 mm. Hg, right ventricular pressure 24/6 mm. Hg, pulmonary artery pressure 24/8 mm. Hg, mean pulmonary artery wedge pressure 4 mm. Hg, and ascending aortic pressure 120/70 mm. Hg. The cardiac output was 6.4 l./min. (cardiac index 3.6 l. min.⁻¹m.⁻²).

* Now manufactured by S.E. Laboratories, Feltham, Middx., England.

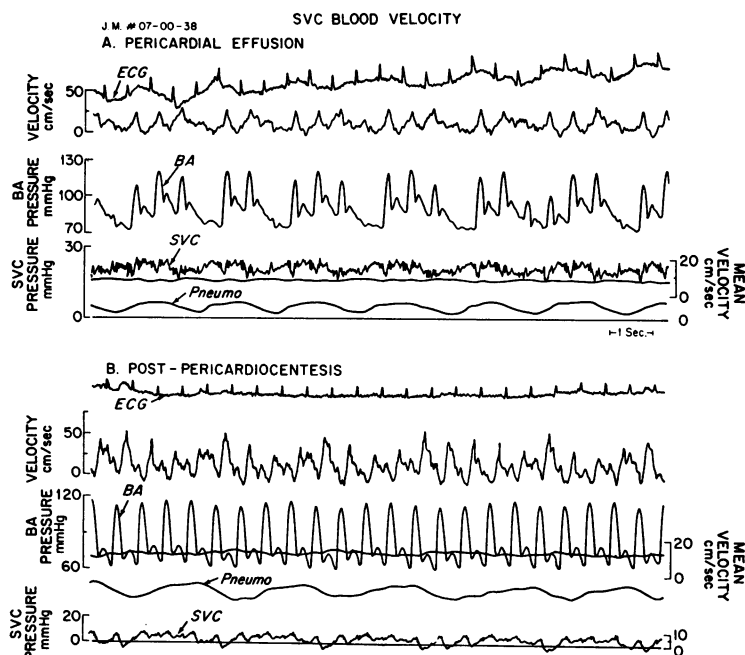

FIG. 1 From above downwards, simultaneous recording of electrocardiogram (ECG), superior vena caval blood velocity, brachial arterial (BA) pressure, superior vena caval (SVC) pressure, and mean velocity before (A) and after (B) pericardiocentesis. In this and the other Figures inspiration is shown by a downward deflexion of the pneumogram (pneumo).

Superior and inferior vena caval flows and pressures

Fig. 1 shows a simultaneous recording of the electrocardiogram, superior vena caval blood velocity and pressures, brachial arterial pressure, and pneumogram before and after pericardiocentesis. The areas below the superior vena caval blood velocity tracing, between successive R waves of the electrocardiogram and above the zero velocity baseline, should be proportional to the superior vena caval stroke volume, that is, the volume delivered through the superior vena cava in each cardiac cycle, if the assumption is made that the vessel size changes little. Such areas over three respiratory cycles, before pericardiocentesis, were measured, and are plotted in Fig. 2, each being expressed relative to the first; also plotted are the brachial arterial pulse pressure, systolic pressure, and the pneumogram. It will be seen that there is a variation in the vena caval flow and brachial arterial pressure during the respiratory cycle. In an expiratory pause, however, the brachial arterial pressure fell only slightly before the steep decline at the next inspira-

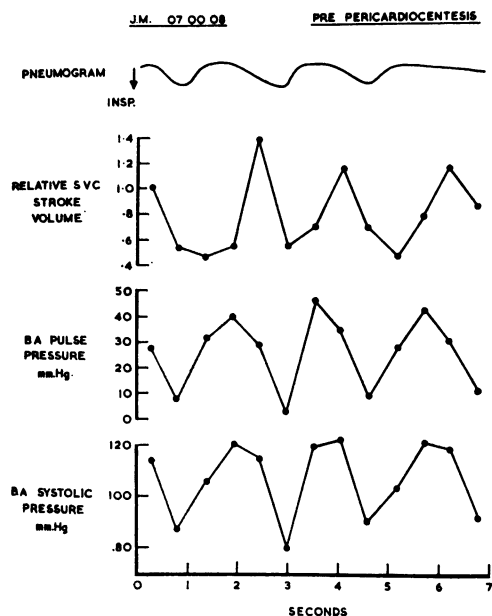

FIG. 2 Relative superior vena caval (SVC) stroke volumes (volumes delivered through the SVC in each cardiac cycle), brachial arterial (BA) pulse pressure, brachial arterial systolic pressure, and pneumogram in the patient with a pericardial effusion.

FIG. 3 Simultaneous recording of the electrocardiogram, superior vena caval (SVC) blood velocity, brachial blood pressure, and pneumogram before pericardiocentesis. Note that during the expiratory pause there is little change in brachial artery pressure until the next inspiration.

tion (Fig. 3). The maximum superior vena caval blood velocity occurs during ventricular systole, and its magnitude varies with respiration, being largest during early inspiration phase and smallest during early expiration. The largest superior vena caval stroke volume occurs during early inspiration, one beat before the smallest pulse pressure detected in the brachial artery. It is likely that the largest right ventricular stroke volume occurs in the cycle following the largest superior vena caval stroke inflow volume.

Aortic pressure and flow Fig. 4 shows the relation between ascending aortic blood velocity, pressure, and the pneumogram. The changes in relative left ventricular stroke volume, measured by planimetry over three respiratory cycles and expressed relative to the first value, are shown in Fig. 5; also shown are the aortic pressure and pulse pressure. The characteristic features in the pressure record of marked pulsus paradoxus are clear; there are similar changes in relative left ventricular stroke volume, which is largest during end-expiration. On expiration the aortic blood velocity rose to as high as 80 cm./sec. and on inspiration there was often little or no left ventricular ejection.

After removal of the pericardial effusion there were only minimal variations in pulse pressure and peak blood velocity in the ascending aorta.

Intrapericardial pressure and haemodynamics Fig. 6 shows tracings of intrapericardial pressures, measured during pericardiocentesis and brachial arterial blood



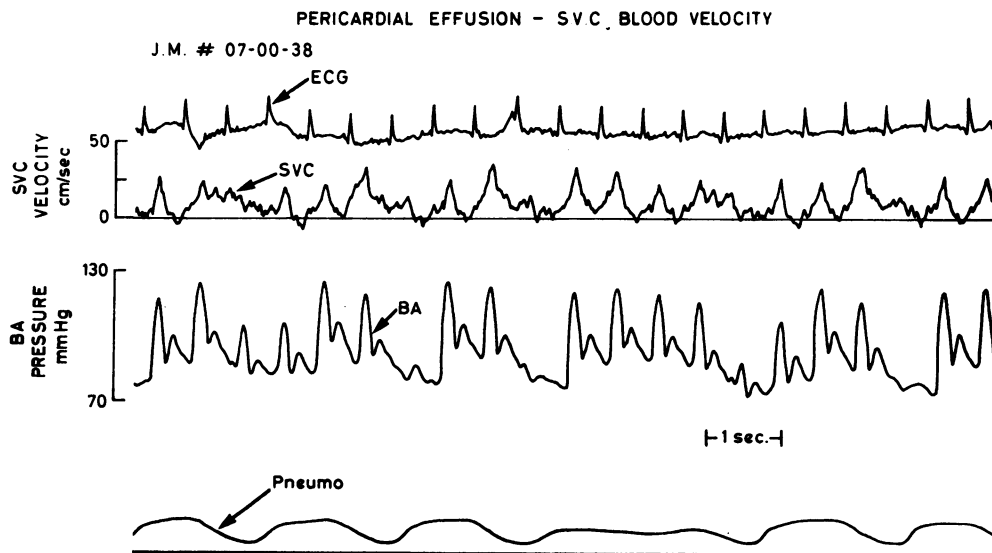

pressure. During systole there is a sudden fall in intrapericardial pressure. This fall is similar in magnitude when the brachial arterial pulse pressure is large or small, suggesting that the volume of blood ejected by the heart in the early part of systole is constant throughout the respiratory cycle, with ejection from the left ventricle smallest when that from the right ventricle is largest. After removal of 1800 ml. pericardial fluid the mean intrapericardial pressure fell from its original value of 18 mm. Hg to -2 mm. Hg.

Discussion

In the normal human subject arterial systolic pressure falls slightly during inspiration. That the act of inspiration is not itself directly responsible for this fall is suggested by the fact that at slow rates of respiration the fall occurs during expiration (Dornhorst, Howard, and Leathart, 1952b). Experimental work in animals has shown (Hoffman *et al.*, 1965; Charlier, 1968) that the larger right ventricular stroke volumes produced during inspiration are delayed in transit through the pulmonary bed, arriving at the left side of the heart two to three beats later; and similar conclusions were reached by Goldblatt *et al.* (1963), who studied the effects of respiration on right and left ventricular size in human subjects.

On physical grounds a similar delay in the transit of blood across the lungs must occur in pulsus paradoxus, but it appears that delay is not the dominant mechanism for the respiratory variations of the pulse then observed. Our findings are consistent with the hypothesis put forward by Dornhorst *et al.* (1952a) who explained the mechanism of the changes in cardiac tamponade as follows: 'normally the inspiratory drop in intrathoracic pressure is equally applied to the left ventricle and pulmonary veins. No change in left ventricular effective pressure ensues and no material immediate change in filling or ejection. Right ventricular effective pressure does increase, because the systematic veins are largely extrathoracic. Thus increased filling of the right ventricle is without effect on the left. When the pericardium is distended the effect is different. In that case increased filling of one ventricle will increase the intrapericardial pressure and hence tend to hinder filling of the other. With inspiration the intrapericardial pressure starts to fall, but does not fall as far as does the intrathoracic pressure because of increased right ventricular filling. Decreased filling of the left ventricle thus occurs.'

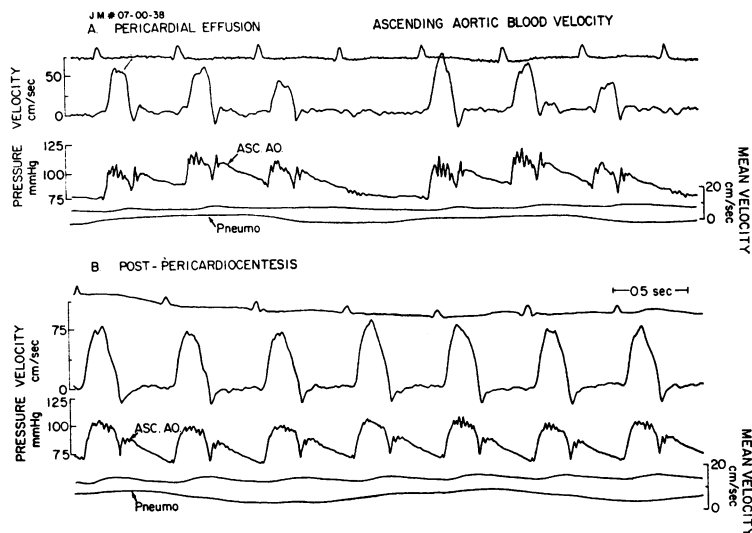

FIG. 4 Simultaneous recording of electrocardiogram, ascending aortic (ASC. AO.) blood velocity and pressure, and pneumogram before (A) and after (B) pericardiocentesis.

Support for this hypothesis is given by the fact that the left ventricular stroke volume decreased simultaneously with the large right ventricular stroke volume and that during an expiratory pause there was little fall in blood

FIG. 5 Relative left ventricular (LV) stroke volume, aortic pulse pressure, aortic systolic pressure, and pneumogram during the respiratory cycle in the patient with a pericardial effusion.



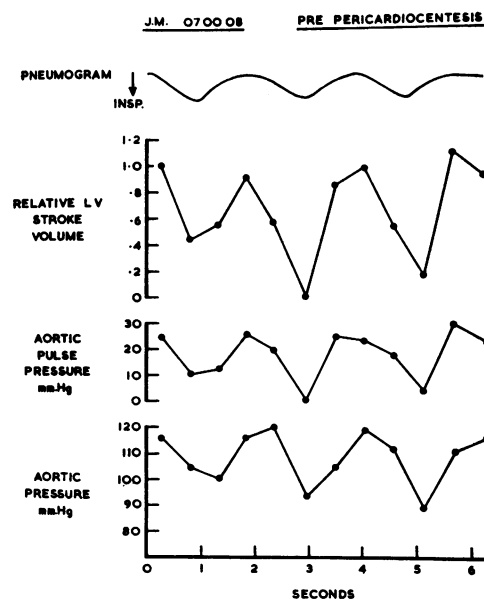

pressure, this only decreasing during the next inspiration. It could be argued that the fall in left-sided stroke volume on inspiration is the result of increased pulmonary venous volume (Golinko, Kaplan, and Rudolph, 1963). It is likely that this is to some extent true, but Shabetai *et al.* (1965) showed that in apnoeic animals a sudden increase of venous return to the right atrium was immediately followed by a decrease in aortic pressure. This important experimental finding argues against the hypothesis of Guntheroth *et al.* (1967), who attributed variation in right ventricular stroke volume largely to transit delay through the pulmonary bed. However, it supports the theory that competition between the ventricles for space within the distended pericardial sac is more important than pulmonary venous pooling as a mechanism for the production of pulsus paradoxus.

References

- Charlier, A. A. (1968). *Beat to Beat Hemodynamic Effects of Lung Inflation and Normal Respiration in Anaesthetized and Conscious Dogs*. Arscia, Brussels.
- Dock, W. (1961). Inspiratory traction on the pericardium. The cause of pulsus paradoxus in pericardial disease. *Archives of Internal Medicine*, **108**, 837.
- Dornhorst, A. C., Howard, P., and Leathart, G. L. (1952a). Pulsus paradoxus. *Lancet*, **1**, 746.
- , —, and — (1952b). Respiratory variations in blood pressure. *Circulation*, **6**, 553.
- Gauchat, H. W., and Katz, L. N. (1924). Observations on pulsus paradoxus (with special reference to pericardial effusions). I. Clinical. *Archives of Internal Medicine*, **33**, 350.
- Goldblatt, A., Harrison, D. C., Glik, G., and Braunwald, E. (1963). Studies on cardiac dimensions in intact, unanesthetized man. II. Effects of respiration. *Circulation Research*, **13**, 448.
- Golinko, R. J., Kaplan, N., and Rudolph, A. M. (1963). The mechanism of pulsus paradoxus during acute pericardial tamponade. *Journal of Clinical Investigation*, **42**, 249.
- Guntheroth, W. G., Morgan, B. C., and Mullins, G. L. (1967). Effect of respiration on venous return and stroke volume in cardiac tamponade. *Circulation Research*, **20**, 381.
- Hoffman, J. I. E., Guz, A., Charlier, A. A., and Wilcken, D. E. L. (1965). Stroke volume in conscious dogs; effect of respiration, posture and vascular occlusion. *Journal of Applied Physiology*, **20**, 865.
- Katz, L. H., and Gauchat, H. W. (1924). Observations on pulsus paradoxus (with special reference to pericardial effusions). II. Experimental. *Archives of Internal Medicine*, **33**, 371.
- Mills, C. J., and Shillingford, J. P. (1967). A catheter tip electromagnetic velocity probe and its evaluation. *Cardiovascular Research*, **1**, 263.
- Shabetai, R., Fowler, N. O., Fenton, J. C., and Masangkay, M. (1965). Pulsus paradoxus. *Journal of Clinical Investigation*, **44**, 1882.

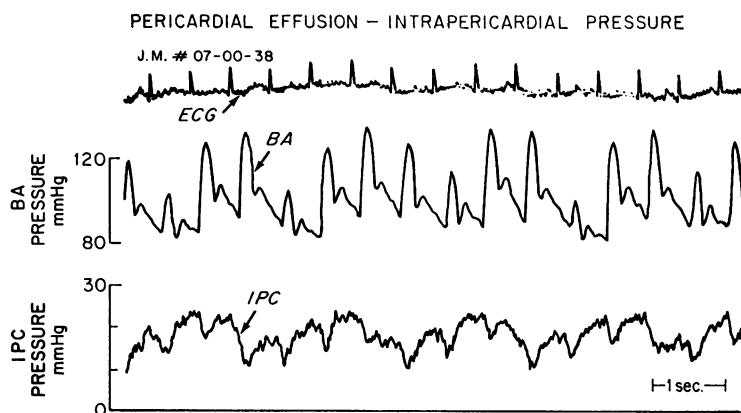

FIG. 6 Simultaneous recording of the electrocardiogram, brachial arterial pressure, and intrapericardial (IPC) pressure in the presence of pericardial tamponade.