

# Giant Cell Tumor Presenting as A Spindle Shaped Tumor Arising From the Costovertebral Junction at D7,d8,d9 Levels

Mihir Upadhyaya<sup>1</sup>, Sachin Kale<sup>1</sup>, Prasad Chaudhary<sup>1</sup>, Sanjay Dhar<sup>1</sup>

## What to Learn from this Article?

If giant cell tumors are identified at an early stage, it is possible to ensure enblock resection and prevent its recurrence.

## Abstract

**Introduction:** Giant cell tumor accounts for 5 to 9 percent of all primary bony tumors. Giant cell tumors are usually found in the long bones, most often the distal femur, proximal tibia, distal radius and rarely arising from the ribs. In this paper, we describe a case of giant cell tumor presented at an unusual location of the costovertebral junction as a dumbbell shaped tumor.

**Case Report:** Authors report a case of a 27 year old male patient with a giant cell tumor arising from the costovertebral junction at D7, D8, and D9 levels compressing the cord. Well-defined osteolysis with nonsclerotic borders were visualized on radiographs and CT scan images. Intermediate signal intensity on T1 sequences and central high signal and peripheral intermediate signal intensity on T2 sequences was visualized on MRI images. CT guided biopsy was reported as a moderately vascular lesion with spindle cell neoplasm suggestive of schwannoma. The cord was decompressed, tumor mass was surgically resected and stabilization with instrumentation was done. Histopathology was suggestive of giant cell tumor.

**Conclusion:** Giant cell tumor may be included in the differential diagnosis in a well-defined lytic lesion when involving the costovertebral junction presenting as a spindle cell tumor on biopsy reports.

**Keywords:** Giant cell tumor, Spindle cell neoplasm, Schwannoma, Costovertebral junction.

## Introduction

Giant cell tumor (GCT) accounts for 5 to 9 percent of all primary bony tumors. Giant cell tumors are usually found in the long bones, most often the distal femur, proximal tibia, and distal radius [1–3] and rarely the ribs. Giant cell tumor of bone is a benign lesion that is usually solitary and locally aggressive. It is believed by some to be potentially malignant. It possibly is the most common bone tumor in the young adults aged 25 to 40. Giant cell tumor is found more commonly in women than men, and occurs most often during the third decade [1–3].

## Case Presentation

A 27 year old male presented with sudden onset bilateral lower

limb weakness (Grade 4/5) of all muscle groups without bowel and bladder involvement. On examination, there was superficial and deep tenderness at the D7,D8,D9 spinous process and a palpable mass at the D7,D8, and D9 paraspinal region on the right side. Radiographs showed scoliotic deformity at upper dorsal spine and soft tissue enhancement in the right mediastinal region at the D6,D7, and D8 region in the anteroposterior view (Fig. 1). Kyphotic deformity noted at the upper dorsal spine and reduction of disc space at D7-D8 and D8-D9 level (Fig. 1). Computed Tomography (CT) confirmed the presence of the lesion, which showed soft tissue density (Figs. 2,3). On Magnetic Resonance Imaging (MRI), the lesion showed intermediate signal intensity on T1 sequences, while on T2 sequences a high signal center and an intermediate signal

Access this article online

Website:  
www.jocr.co.in

DOI:  
2250-0685.367

## Author's Photo Gallery



Dr. Mihir Upadhyaya



Dr. Sachin Kale



Dr. Prasad Chaudhary



Dr. Sanjay Dhar

<sup>1</sup>Department of Orthopaedics, Padmashree Dr.D.Y.Patil Hospital and Research Centre, Nerul, Navi Mumbai. Maharashtra. India.

## Address of Correspondence

Dr. Mihir Upadhyaya,  
271, Enterprise, Forjet Hill Road, Tardeo,  
Mumbai- 400036. Maharashtra. India.  
Email – mihirace@gmail.com.

Copyright © 2015 by Journal of Orthopaedic Case Reports

Journal of Orthopaedic Case Reports | pISSN 2250-0685 | eISSN 2321-3817 | Available on www.jocr.co.in | doi:10.13107/jocr.2250-0685.367

This is an Open Access article distributed under the terms of the Creative Commons Attribution Non-Commercial License (<http://creativecommons.org/licenses/by-nc/3.0>) which permits unrestricted non-commercial use, distribution, and reproduction in any medium, provided the original work is properly cited.

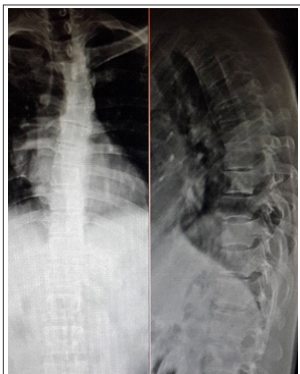

Figure 1: Preoperative X-ray

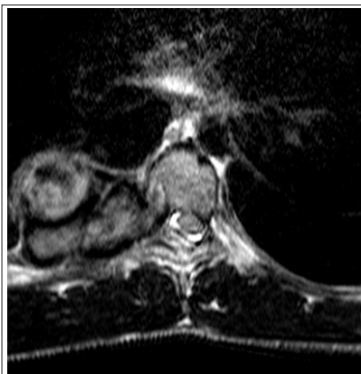

Figure 2: CT scan.

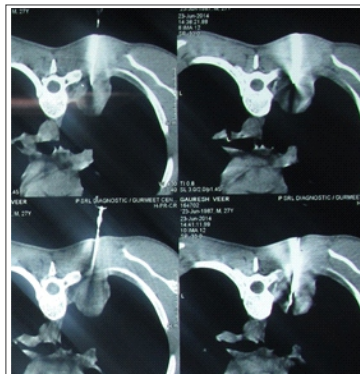

Figure 3: CT scan done during CT guided biopsy.



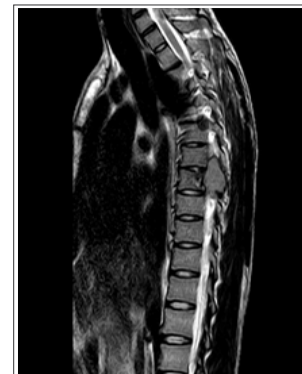

Figure 4: MRI showing the tumor compressing the cord.

periphery were observed (Figs. 4, 5). After administration of paramagnetic contrast agent, both central and peripheral-periosteal enhancement was noted. On CT guided biopsy, sections revealed spindle cell neoplasm containing siderophages. Fibromyxoid stromal matrix was seen. Lesion was moderately vascular with occasional vessels showing mild hyaline thickening of vessel wall. Focally, spindle cells showed neurogenic features suggestive of schwannoma. Laboratory tests (including serum calcium, phosphorus, acid phosphatase, and alkaline phosphatase) were unremarkable. Intraoperatively, we found a large friable tumor mass which was adherent to the pleura of the right lung arising from the D7, D8, D9 costovertebral junction compressing the spinal cord (Fig. 6). Using a right transthoracic (single staged combined anterior and posterior) approach, en bloc tumor resection (Fig. 7) of size (5cm x 5cm) with partial excision of the affected 7th, 8th and 9th rib was done followed by stabilization with heartshield cage and sublaminar wires (Fig. 8). Intraoperatively samples of the tumor mass with the affected ribs were sent for histopathological examination which showed polygonal stromal cells, osteoclastic giant cells and many hemosiderin laden macrophages on high power view (Fig. 9). Postoperatively patient's neurological status improved.

### Discussion

Giant cell tumors are benign, though aggressive neoplasms

accounting for 5 to 9 percent of all primary bony tumors [1]. Giant cell tumors are usually found in the long bones, most often the distal femur, proximal tibia, and distal radius [3]. GCT rarely arises in ribs (<1% in most series) [1, 2]. The posterior parts of the rib (head and tubercle) are most commonly affected, while involvement of the nonepiphyseal portions is very rare. Few case reports have been published with involvement of the anterior middle part of the rib by GCT [4–8]. The studied tumors were generally large with exophytic soft tissue component, causing a palpable lump or compressing and displacing adjacent organs (lung, liver, and breast). On radiographs, GCT of the rib presents as a lytic lesion that may be eccentric and has well-defined, nonsclerotic margins. The lesion causes cortical thinning or even breakthrough and bone expansion [9]. CT clearly demonstrates the osseous lysis caused by the tumor. Matrix calcification is rare. Nevertheless, peripheral calcifications, internal septa (which can also be calcified), and cystic components have been described [4–7]. Disruption of the cortex and extension in the soft tissues can also be appreciated. MRI accurately delineates the tumor, demonstrates the involvement of the adjacent structures, and is helpful for the surgical planning. On the other hand, the MRI features of GCT are not specific. Signal intensity is usually low or intermediate on T1W sequences and high on T2W sequences [9]. Inhomogeneous appearance is common, with signal voids (due to calcifications, hemosiderin, or vascular channels) and intensities indicative of hemorrhage at various stages [4, 7, 9]. Fluid-fluid

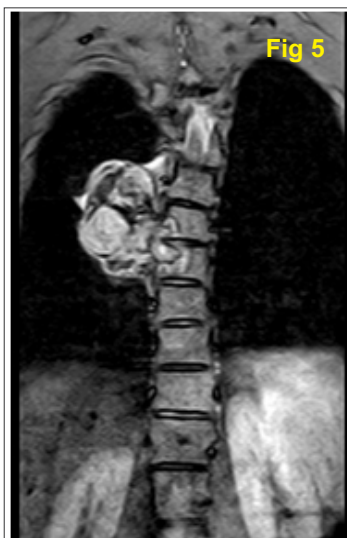

Figure 5: MRI showing the tumor arising from the D7, D8, D9 vertebral levels.

Figure 6: Intraoperative image showing a friable tumor mass compressing the cord.



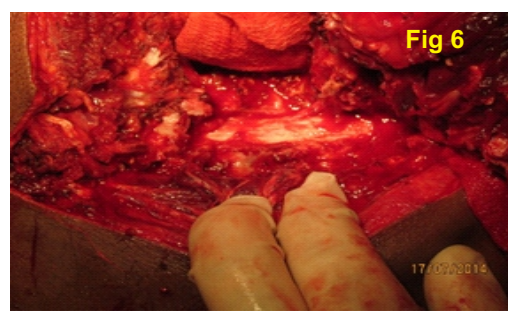

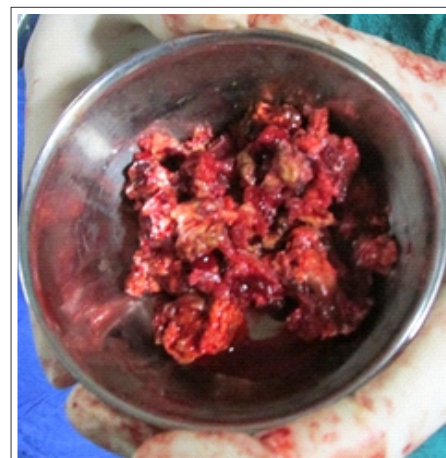

Figure 7: Excised tumor mass.



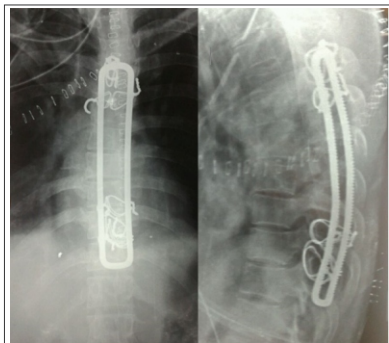

**Figure 8:** Postoperative radiograph showing instrumentation done using heartshield cage and sublaminar wires.



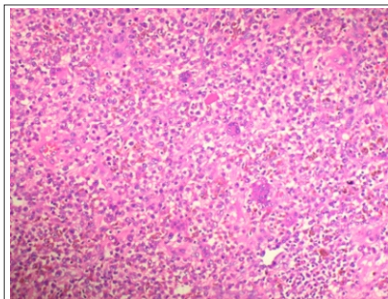

**Figure 9:** Histopathological slide showing polygonal stromal cells, osteoclastic giant cells and many hemosiderin laden macrophages on high power view.

is correlated with the size of GCT [14]. In our case, serum acid phosphatase was normal preoperatively and remained at the same level postoperatively and during follow-up.

### Conclusion

The remarkable features in our case of GCT are (a) The unusual location of the lesion arising from the costovertebral junction (b) Tumor mimicking a schwannoma and performing an en bloc resection of the tumor using a transthoracic approach (combined anterior and posterior approach single stage) and resection of the affected ribs and stabilization of the spine with instrumentation. Despite the multimodality imaging approach, the findings in this case of GCT were atypical and could not establish a preoperative diagnosis. Although remote, the possibility of a giant cell tumor may be included in the differential diagnosis when a well-defined lytic lesion involving the costovertebral junction is reported as a spindle cell tumor on CT guided biopsy.

### Clinical Message

A detailed clinical assessment and meticulous preoperative planning help in en bloc excision of GCT of spine, reduction of the retro-fragments and prevention of recurrence.

### References

- Dahlin D C. "Giant cell tumor of bone: highlights of 407 cases. American Journal of Roentgenology 1985;144(5):955-960.
- Sung H W, Kuo D P, and Shu W P. "Giant-cell tumor of bone: analysis of two hundred and eight cases in Chinese patients. Journal of Bone and Joint Surgery A 1982;64(5):755-761.
- Burgener F A and Kormano M. Differential Diagnosis in Conventional Radiology. Thieme Medical Publishers, New York. 1991 2nd edition.
- Briccoli A, Malaguti C, Iannetti C, Rocca M, and Bertoni F. "Giant cell tumor of the rib." Skeletal Radiology 2003;32(2):107-110.
- Kumar A, Varshney M K, Trikha V, and Rastogi S. "An unusual presentation of a rare chest wall tumour: giant cell tumour of bone". Joint Bone Spine 2007;74(1):100-102.
- Gupta V and Mittal R. "Giant cell tumor of rib—rare location on the anterior aspect". Archives of Orthopaedic and Trauma Surgery 2000;120:231-232.
- Reddy R H V, Queen S, Jilaihawi A N A and Prakash D. "Giant-cell tumour of the rib". European Journal of Cardiothoracic Surgery 2003;24(3):450.
- Shin J S, Lee I S, Kim A, and Kim B H. "Giant cell tumor originating from the anterior arc of the rib". Journal of Korean Medical Science 2002;17(6):849-851.
- Tateishi U, Gladish G W, Kusumoto M et al. "Chest wall tumors: radiologic findings and pathologic correlation: part 1. Benign tumors". Radiographics 2003;23(6):1477-1490.
- Van Nostrand D, Madewell J E, and McNiesh L M. "Radionuclide bone scanning in giant cell tumor." Journal of Nuclear Medicine 1986;27(3):329-338.
- Aoki J, Watanabe H, Shinozaki T et al. "FDG PET of primary benign and malignant bone tumors: standardized uptake value in 52 lesions". Radiology 2001;219(3):774-777.
- Ehara S, Nakayama T, Nishida J, Shiraishi H, Yoshioka H, and Aoki J. "Bone scintigraphic and CT evaluation of chondrosarcoma of the rib: correlation with histological grade in 6 cases". Annals of Nuclear Medicine 2004;18(7):633-636.
- Bartolena T, Rimondi T, Rossi G, Bianchi G, and Alberghini M. "Low grade central chondrosarcoma of the fifth costotransverse joint". Australasian Radiology 2007;51(1):122-125.
- Akahane T, Isobe K, and Shimizu T. "Serum total acid phosphatase for monitoring the clinical course of giant cell tumors of bone—26 Patients with 5 local recurrences". Acta Orthopaedica 2005;76(5):651-653.

**Conflict of Interest: Nil**  
**Source of Support: None**

### How to Cite this Article

Upadhyaya M, Kale S, Chaudhary P, Dhar S. Giant Cell Tumor Presenting as A Spindle Shaped Tumor Arising From the Costovertebral Junction at D7,d8,d9 Levels. Journal of Orthopaedic Case Reports 2016 Jan-Mar;6(1): 20-22