A



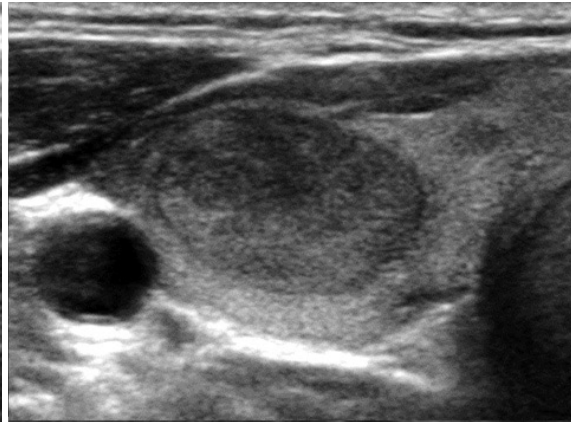

B



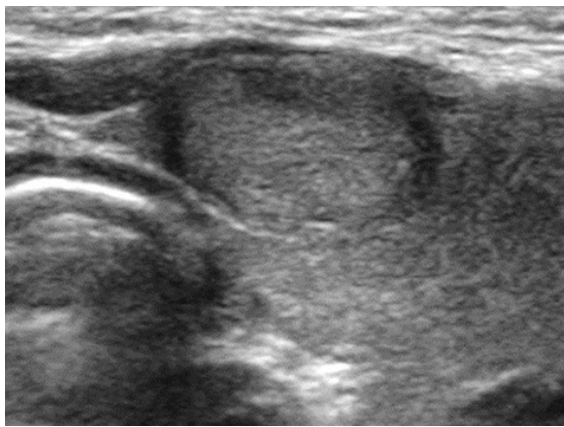

C



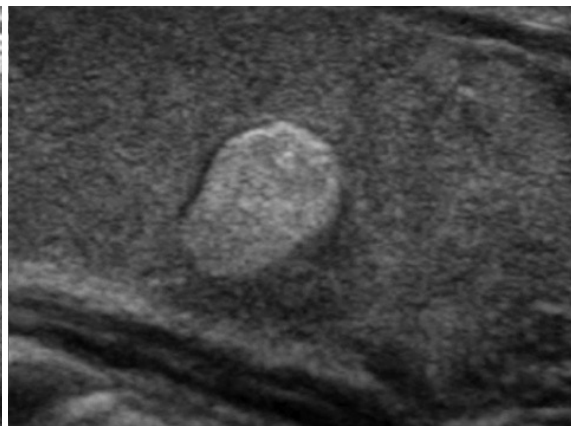

D

Supplementary Fig. 3. Echogenicity.

A. Marked hypoechogenicity. Diagnosis: papillary carcinoma. **B.** Mild hypoechogenicity. Diagnosis: follicular variant papillary carcinoma. **C.** Isoechogenicity. Diagnosis: follicular carcinoma (minimally invasive). **D.** Hyperechogenicity. Diagnosis: benign follicular nodule.