

Atresia of the right atrioventricular orifice with atrioventricular concordance

DAVID F. DICKINSON, JAMES L. WILKINSON, AUDREY SMITH, AND ROBERT H. ANDERSON¹

From Institute of Child Health, Department of Child Health, University of Liverpool; Royal Liverpool Children's Hospital, Liverpool, and Cardiothoracic Institute, Brompton Hospital, London

SUMMARY Three hearts are described in which a fibrous membrane was interposed between the right atrium and a formed but hypoplastic right ventricle, which possessed recognisable inlet, trabecular, and infundibular components. In these hearts the distribution of the conducting tissue was as expected for concordant atrioventricular connections, and contrasts with that seen in the classical type of 'tricuspid atresia'. The distinctive morphological and histological features of these specimens lend further support to our view that the majority of cases of atresia of the right atrioventricular orifice should be regarded as coming within the designation of 'the univentricular heart'.

Opinion is divided regarding the morphology of the ventricular chambers in hearts with 'tricuspid atresia'. Bharati and her colleagues (1976) stated that the anomaly should be considered as a variant of the hypoplastic right heart complex, comparable to hearts with tricuspid stenosis and pulmonary atresia with intact ventricular septum. More recently, Bharati and Lev (1977a) have studied the conducting tissue in these hearts and used their findings in support of this opinion. By contrast, Anderson *et al.* (1977), while agreeing that some cases of 'tricuspid atresia' had hypoplastic right ventricles, argued that the majority were univentricular hearts, the anterior chamber being a rudimentary chamber of right ventricular type comparable to that seen in 'single ventricle with outlet chamber'. We have recently studied 3 cases of 'tricuspid atresia' associated with left juxtaposition of the atrial appendages which are pertinent to this issue.

Since the description of a single case by Birmingham (1893), juxtaposition of the atrial appendages (Dixon, 1954) has been described in association with severe congenital cardiac malformations by many authors (Melhuish and Van Praagh, 1968). Atresia of the right atrioventricular orifice was present in 6 of the 21 new cases and 7 of the 21

previously reported cases reviewed by Melhuish and Van Praagh (1968). Our 3 cases are of particular interest because a potential connection existed between the right atrium and a formed but hypoplastic right ventricle, in contrast to the situation in the majority of cases of 'tricuspid atresia' where the potential connection is with the 'left ventricle' (Rosenquist *et al.*, 1970; Anderson *et al.*, 1977).

Material and methods

The 3 specimens studied were from the pathological collections of the Royal Liverpool Children's Hospital and the Brompton Hospital, London. All died of causes related to their cardiac condition at ages ranging from 2 weeks to 2 months. After morphological study, tissue blocks, including the atrioventricular junctional area were prepared and embedded in paraffin wax. The blocks were sectioned at 10 μ m thickness. Initially, 1 section in 50 was stained using a modification of Masson's technique (Smith *et al.*, 1977). Intermediate sections were prepared and examined from areas of special interest.

Reconstructions of 2 of the blocks were made by projecting the stained sections on to 6 mm Plastazote sheets with a magnification factor of $\times 12$. The outline was traced and cut out and the pieces coloured to identify the histological features. The pieces could then be assembled in an accurate reconstruction of the original tissue block.

¹Robert H. Anderson is supported by the Joseph Levy Foundation and the British Heart Foundation.

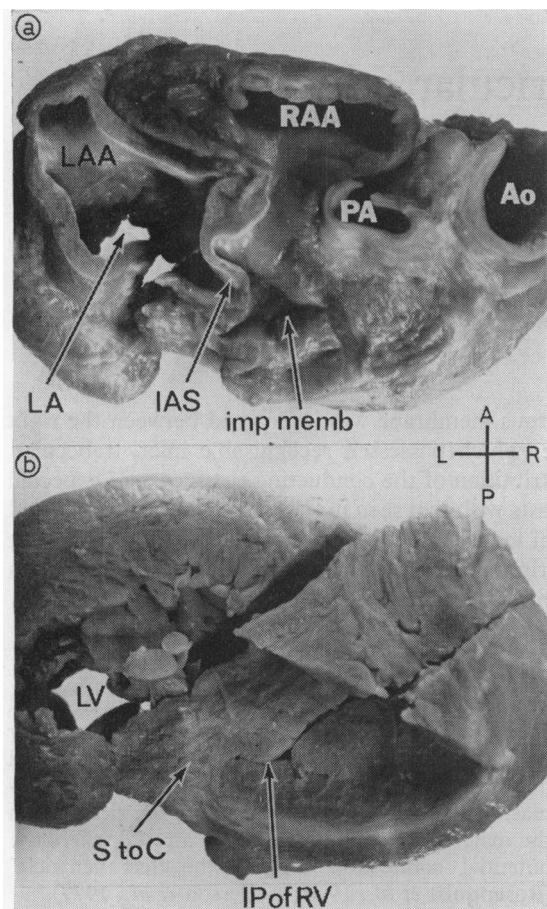

Fig. 1 (a). Case 3 viewed from above showing the floor of the right atrium and the relation of the juxtaposed atrial appendages to each other and to the great arteries. The position of the imperforate 'tricuspid' membrane is indicated (b). The ventricular mass of case 3 viewed from below. The slit-like inlet portion of the right ventricle is indicated. The picture has been reversed photographically so as to retain the same orientation as for Fig. 1a. PA, pulmonary artery; Ao, aorta; LA, left atrium; LV, left ventricle; IP of RV, inlet portion of right ventricle; LAA, left atrial appendage; RAA, right atrial appendage; IAS, interatrial septum; imp memb, imperforate tricuspid membrane; S to C, septum to crux of heart.

Results

Visceroatrial situs solitus with laevocardia was present in all cases. The right atrium was blind ending, but in each case a discrete dimple was present in the floor of the right atrium, taking the form of a deep recess in case 3 (Fig. 1). In cases 1 and 2,

transillumination of the specimen from the ventricular mass showed an area of translucency between the main chamber and the right atrial dimple. Immediately adjacent to this was a smaller area of translucency related to the small inlet area of the right ventricle (Fig. 2).

The main ventricular chamber in all cases showed the morphological characteristics of a left ventricle, possessing an inlet via a mitral valve with paired papillary muscles. The interventricular communication was large in cases 2 and 3 but restrictive in case 1. Its posterior margin was the area between the mitral and pulmonary valves, the pulmonary artery arising from the left ventricle in all 3 specimens. Fibrous continuity between these valves was present only in case 3. A small but discrete inlet septum extended posteriorly to the crux of the heart (Fig. 1 and 3). This arrangement is unlike the morphology of the outlet foramen seen in the majority of cases of 'tricuspid atresia'.

The small inlet portion of the right ventricle could be traced towards the right atrial dimple and possessed fine trabeculations (Fig. 1 and 3). The trabecular zone of the chamber was more coarsely trabeculated and extended down the right shoulder of the ventricular mass. A smooth-walled infundibulum was present in all the hearts and supported the aorta (Fig. 3b).

The histological findings (Table) in all 3 cases confirmed that the right atrial dimple separated the atrial chamber from the right ventricle. The dimple was an imperforate fibrous membrane extending

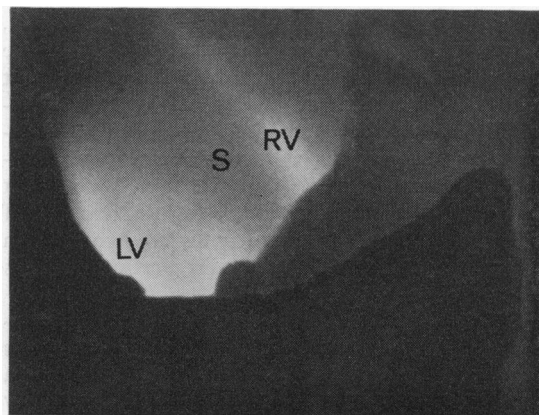

Fig. 2. View of the right atrium of case 1 when transilluminated from the ventricular mass. Two areas of translucency are seen corresponding to the inflow area of the right ventricle and the atrioventricular component of the membranous septum separating the right atrium from the left ventricular outflow tract. LV, left ventricle; RV, right ventricle; S septum.

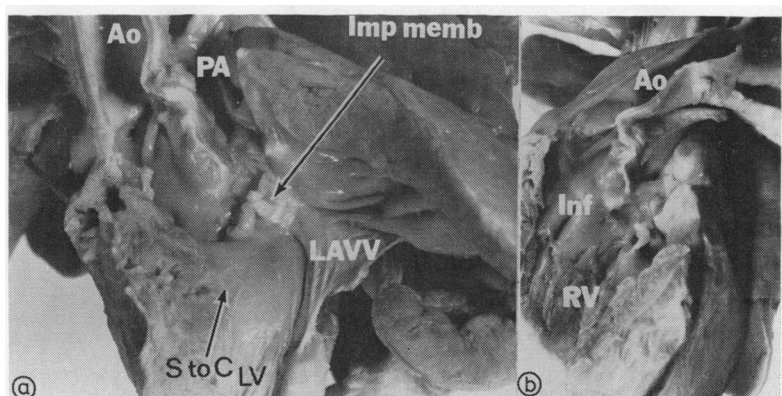

Fig. 3. (a). View of the left ventricle of case 3. The imperforate 'tricuspid' membrane is seen to the right of the smooth surfaced septum which extends to the crux of the heart. (b) View of the right ventricle of case 3 showing the hypoplastic inlet zone, a trabecular zone, and a smooth walled infundibulum, supporting the aorta. Ao, aorta; PA, pulmonary artery; LV, left ventricle; RV, right ventricle; Inf, infundibulum; LAVV, left atrioventricular valve; S to C, septum to crux of heart; Imp memb, imperforate tricuspid membrane.

from the atrial septum to the lateral atrioventricular sulcus, and in all respects was a miniature but imperforate 'tricuspid' valve. The atrioventricular node was disposed in normal fashion in the atrial septum, with the imperforate membrane lateral to it (Fig. 4). The atrioventricular bundle penetrated at the apex of the triangle of Koch, and immediately descended on to the inlet ventricular septum, where, in cases 2 and 3, it branched into typical right and left bundle-branches (Fig. 5). In case 1 a branching bundle was not identified, the penetrating bundle being hypoplastic and merging with ventricular myocardium soon after penetrating through the fibrous anulus. Bundle-branches were identified astride the septum further anteriorly but no connection between the main bundle and either the right or left branch could be identified.

Discussion

Cases of 'tricuspid atresia' have usually been excluded by definition from the category of the univentricular heart (Van Praagh *et al.*, 1964). This view has been challenged on angiographic grounds by Macartney *et al.* (1976), and on morphological grounds by Quero (1970). Lev *et al.* (1969) pointed to the importance of the site of the undeveloped right ventricular inlet component and its relation to the atretic right atrial orifice. Our studies have confirmed the importance of this feature. At that time Lev *et al.* (1969) conceded that hearts with 'tricuspid atresia' and transposition (aorta from outlet chamber) might be considered in the category of the univentricular heart, but more recently (Bharati *et al.*, 1976), they appear to have retracted from this

Table Right atrioventricular orificial atresia with atrioventricular concordance features of conducting tissue

	Atrioventricular node	Common bundle				Left bundle-branch	Right bundle-branch
		Subendocardial	Intramuscular	Relation to ventricular septal defect	Bifurcation		
1	Well formed with ant. extension	0	+	Barely enters myocardium	Absent	Sparse but even distribution; disconnected	Well developed; disconnected
2	Well developed	+	0	On rim of inferior margin	On rim of ventricular septal defect	Well-developed even distribution	Well developed
3	Well developed	+	0	Close to inferior margin	On rim of ventricular septal defect	Well-developed even distribution	Well developed

+, present; 0, absent.

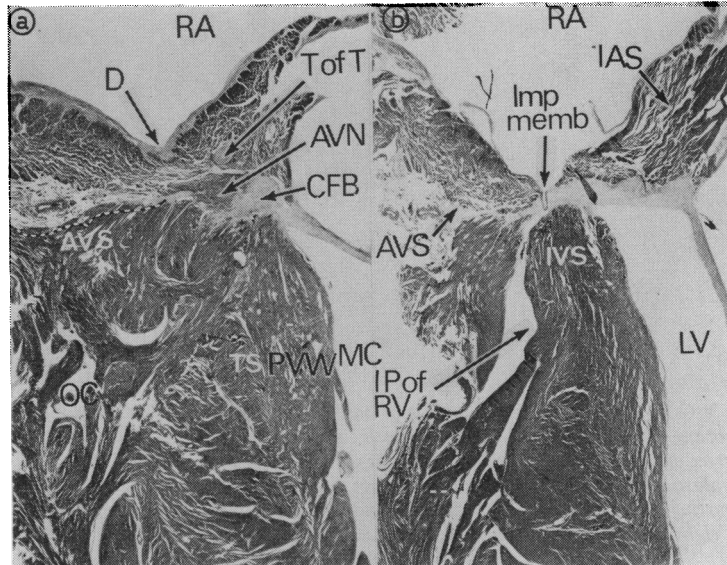

Fig. 4. (a). The histological features in a specimen with 'classical tricuspid atresia'. There is no possibility of a potential connection between the dimple in the floor of the right atrium and the anterior (outlet) chamber of the ventricular mass. (b). The histological features of case 3. An imperforate membrane is interposed between the right atrial dimple and the hypoplastic inlet portion of the right ventricle.

RA, right atrium; LV, left ventricle; MC, main chamber; IP of RV, inlet portion of right ventricle; OC, outlet chamber; T of T, tendon of Todaro; AVN, atrioventricular node; CFB, central fibrous body; IVS, interventricular septum; D, dimple; Imp memb, imperforate membrane; AVS, atrioventricular sulcus; PVW, posterior ventricular wall; IAS, interatrial septum.

view, while still agreeing that hearts with left atrioventricular valve atresia ('tricuspid atresia' with L bulboventricular loop) would be examples of the univentricular heart. Our studies unequivocally show that in the 3 cases reported here the right atrium is in potential communication with the anterior chamber. They are not, therefore, univentricular hearts. However, in the majority of cases of right atrioventricular valve atresia, there is no potential connection between the right atrium and the anterior chamber. Indeed the blind right atrium communicates potentially with the main ventricular chamber via the atrioventricular component of the membranous septum (Rosenquist *et al.*, 1970; Anderson *et al.*, 1977). In this situation, our studies show that the anterior chamber has only trabecular and infundibular components and is directly comparable to the anterior rudimentary chamber seen in 'single ventricle with outlet chamber'. These hearts are, therefore, examples of univentricular hearts with absence of the right atrioventricular connection. We know of no evidence

to support the view (Bharati and Lev, 1977b) that the atrioventricular orifice may be placed anywhere in this situation by secondary haemodynamic changes after the first 2 months of gestation.

The findings with regard to conducting tissue disposition (Table) are entirely in keeping with these concepts. In the cases presently described, the atrioventricular bundle is related to the inlet septum in a fashion directly comparable to that seen in isolated ventricular septal defect with atrioventricular concordance. In contrast, in examples of 'tricuspid atresia' with absent right atrioventricular connection, the ventricular conducting tissues are arranged as in univentricular hearts of left ventricular type with 2 atrioventricular valves ('single ventricle with outlet chamber') (Dickinson *et al.*, 1979).

EMBRYOLOGICAL IMPLICATIONS

In the classical type of 'tricuspid atresia', abnormal development may be explained by failure of lateral expansion of the primitive atrioventricular canal

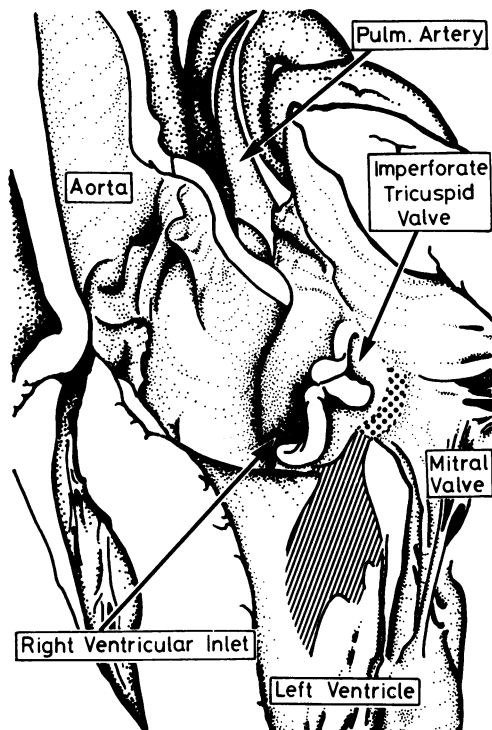

Fig. 5. Diagram of the conducting tissue in case 2. The orientation of the specimen is as in Fig. 3a. The conducting tissue perforates the central fibrous body medial to the imperforate tricuspid membrane and lies on the posterior inferior rim of the ventricular septal defect.

with persistence of the trabecular septum in its anterior, embryonic position (Anderson *et al.*, 1977). The embryonic bulbus therefore persists as the rudimentary chamber and the underdeveloped right atrioventricular inlet portion remains within the main ventricular chamber. However, in the present cases, rightward expansion of the atrioventricular canal has proceeded with normal alignment of atria with the two ventricles and development of the posterior inlet septum. Though the right atrioventricular inlet portion has made contact with the bulbus, the tricuspid valve has failed to develop and remains imperforate. The association, in our 3 cases, with left juxtaposition of the atrial appendages, suggests a more complex abnormality of bulboventricular looping than is usually the case in the classical type of 'tricuspid atresia'. Ventriculoarterial discordance, underdevelopment of the right ventricle, and atresia of the right atrioventricular orifice occur with considerable frequency in left juxtaposition of the atrial appendages (Melhuish and Van Praagh, 1968), and it is possible that

atrioventricular concordance was present in some of the previously described cases. It is not possible to determine this retrospectively from the published reports, and, as we have shown, histological study is usually necessary to confirm atrioventricular concordance.

SURGICAL IMPLICATIONS

The observation that these cases are anatomically distinct from classical 'tricuspid atresia' is of little clinical importance, since in the described cases the right ventricular inlet component was severely underdeveloped and of little functional significance. The presence of ventriculoarterial discordance would in any case preclude the use of the right ventricle in any surgical repair, direct right atrial to pulmonary artery connection being probably the only radical reconstructive operation feasible.

Nevertheless, it is worth while re-emphasising that some cases of atrioventricular concordance with imperforate tricuspid valve have good sized right ventricles, the imperforate valve exhibiting Ebstein's malformation (Rao *et al.*, 1973). Here the distinction between 'tricuspid atresia' with atrioventricular concordance and 'tricuspid atresia' in a univentricular heart may be of considerable importance as the right ventricle might then be surgically 'salvageable'.

References

- Anderson, R. H., Wilkinson, J. L., Gerlis, M., Smith, A., and Becker, A. E. (1977). Atresia of the right atrioventricular orifice. *British Heart Journal*, **39**, 414-428.
- Bharati, S., and Lev, M. (1977a). The conducting system in tricuspid atresia with and without regular (d-) transposition. *Circulation*, **56**, 423-429.
- Bharati, S., and Lev, M. (1977b). Tricuspid atresia. *Journal of Thoracic and Cardiovascular Surgery*, **74**, 328-329.
- Bharati, S., McAllister, H. A., jun, Tautoles, C. J., Miller, R. A., Weinberg, M., jun, Bucheleres, H. G., and Lev, M. (1976). Anatomic variations—underdeveloped right ventricle related to tricuspid atresia and stenosis. *Journal of Thoracic and Cardiovascular Surgery*, **72**, 383-400.
- Birmingham, A. (1893). Extreme anomaly of the heart and great vessels. *Journal of Anatomy and Physiology*, **27**, 139-150.
- Dickinson, D. F., Wilkinson, J. L., Smith, A., Becker, A. E., and Anderson, R. H. (1979). Atrioventricular conduction tissues in univentricular hearts of left ventricular type with absent right atrioventricular connection ('tricuspid atresia'). *British Heart Journal*, **42**, 1-8.
- Dixon, A. St. J. (1954). Juxtaposition of the atrial appendages: two cases of an unusual congenital cardiac deformity. *British Heart Journal*, **16**, 153-164.
- Lev, M., Liberthson, R. R., Kirkpatrick, J. R., Eckner, F. A. O., and Arcilla, R. A. (1969). Single (primitive) ventricle. *Circulation*, **39**, 577-591.
- Macartney, F. J., Partridge, J. B., Scott, O., and Deverall, P. B. (1976). Common or single ventricle: an angiographic and hemodynamic study of 42 patients. *Circulation*, **53**, 543-554.

- Melhuish, B. P. P., and Van Praagh, R. (1968). Juxtaposition of the atrial appendages. A sign of cyanotic heart disease. *British Heart Journal*, **30**, 269-284.
- Quero, M. (1970). Atresia of the atrioventricular orifice associated with a Holmes heart. *Circulation*, **42**, 739-744.
- Rao, P. S., Jue, K. L., Isabel-Jones, J., and Ruttenberg, H. D. (1973). Ebstein's malformation of the tricuspid valve with atresia. *American Journal of Cardiology*, **32**, 1004-1009.
- Rosenquist, G. G., Levy, R. J., and Rowe, R. D. (1970). Right atrial—left ventricular relationships in tricuspid atresia; position of the presumed site of the atretic valve as determined by transillumination. *American Heart Journal*, **80**, 493-497.
- Smith, A., Ho, S. Y., and Anderson, R. H. (1977). Histological study of the cardiac conducting tissue system as a routine procedure. *Medical Laboratory Sciences*, **34**, 223-229.
- Van Praagh, R., Ongley, P. A., and Swan, H. J. C. (1964). Anatomic types of single or common ventricle in man. *American Journal of Cardiology*, **13**, 367-386.
- Requests for reprints to Dr James L. Wilkinson, Institute of Child Health, Alder Hey Children's Hospital, Eaton Road, Liverpool L12 2AP.