

ADDITIONAL FILE

Fig. S1 Lipid peroxidation occurrence in liver of *Astyanax gr. bimaculatus* caught in different sites of the Ocoa River and a reference site (Negro River) during dry and rainy season. Site 1 (Nacimiento, before entering the city), site 2 (Centauros, where sewage from the city is dumped) and site 3 (Caño Seco, after the city and close to a landfill).

^{a,b,c} Bars with different letters indicate significant statistical differences ($p < 0.05$) between monitoring sites for the same season.

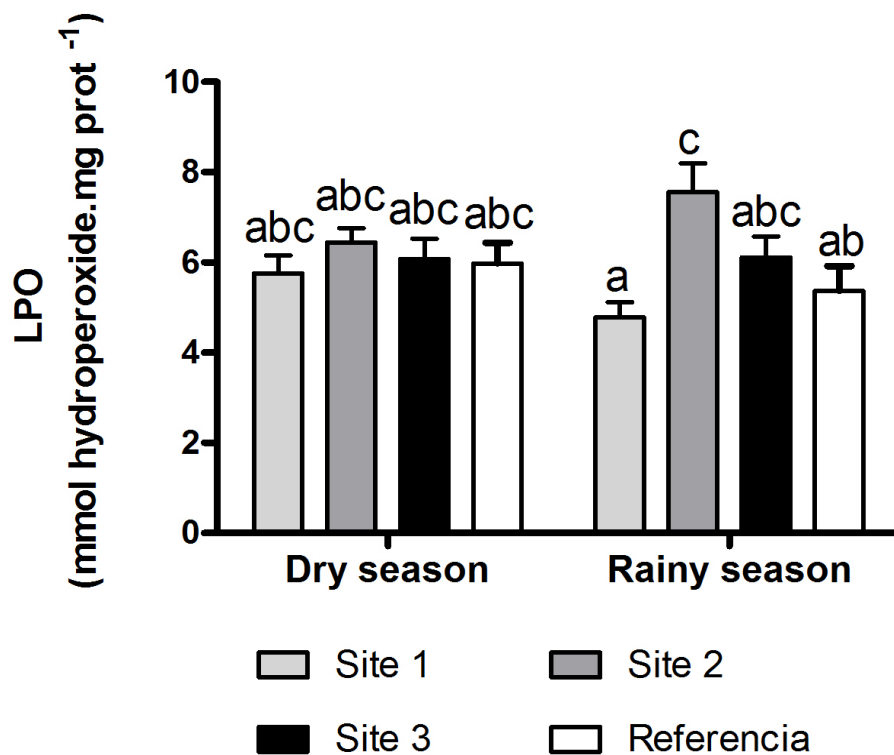

Fig. S2 Histopathological changes in liver of *Aequidens metae* showing pyknotic core (>) and vacuolization (°). Scale bar 50 µm. H & E stain.

