

Budd-Chiari syndrome

Pieter Martens¹ and Frederik Nevens²

Abstract

Budd-Chiari syndrome (BCS) is a rare and potentially life-threatening disorder characterized by obstruction of the hepatic outflow tract at any level between the junction of the inferior vena cava with the right atrium and the small hepatic veins. In the West, BCS is a rare hepatic manifestation of one or more underlying prothrombotic risk factors. The most common underlying prothrombotic risk factor is a myeloproliferative disorder, although it is now recognized that almost half of patients have multiple underlying prothrombotic risk factors. Clinical manifestations can be diverse, making BCS a possible differential diagnosis of many acute and chronic liver diseases. The index of suspicion should be very low if there is a known underlying prothrombotic risk factor and new onset of liver disease. Doppler ultrasound is sufficient for confirming the diagnosis, although tomographic imaging (computed tomography (CT) or magnetic resonance imaging (MRI)) is often necessary for further treatment and discussion with a multidisciplinary team. Anticoagulation is the cornerstone of the treatment. Despite the use of anticoagulation, the majority of patients need additional (more invasive) treatment strategies. Algorithms consisting of local angioplasty, TIPS and liver transplantation have been proposed, with treatment choice dictated by a lack of response to a less-invasive treatment regimen. The application of these treatment strategies allows for a five-year survival rate of 90%. In the long term the disease course of BCS can sometimes be complicated by recurrence, progression of the underlying myeloproliferative disorder, or development of post-transplant lymphoma in transplant patients.

Keywords

Budd-Chiari syndrome, treatment, TIPS, liver transplantation, etiology, outcome

Received: 3 January 2015; accepted: 23 March 2015

Introduction

Budd Chiari syndrome (BCS) is the eponym used for referring to a heterogeneous group of clinical conditions presenting with hepatic venous outflow obstruction. This venous obstruction can be located at any level from the small hepatic veins to the junction of the inferior vena cava (IVC) with the right atrium.¹ This definition excludes sinusoidal obstruction syndrome and hepatic outflow obstruction secondary to right-sided cardiac disease. BCS is a rare and potentially life-threatening condition. The prevalence of BCS is greatly influenced by geographical differences. While BCS is a more common cause of liver disease in certain Asian countries such as Nepal, it is regarded as a rare disease in Western countries.² In the West the estimated incidence of BCS is one in 2.5 million per person-year.³ Geographical variation in anatomical site predilection are also seen between the West and Asia. In the West, thrombosis of the hepatic veins is mostly seen, with less common involvement of the IVC.

In Asia, however, the predominant site of hepatic venous outflow obstruction is the IVC.^{4–6} BCS should be regarded as a hepatic expression of underlying prothrombotic conditions. Geographical differences in these underlying risk factors could explain the variation in anatomical site predilection, with poverty being more common in Asia and oral contraceptive use and myeloproliferative neoplasias being more common in the West.⁷ Irrespective of the cause of hepatic venous outflow obstruction, increased hepatic sinusoidal pressure and portal hypertension quickly ensues, resulting in venous congestion and ischemic damage to the surrounding sinusoidal hepatocytes.⁸ If hepatic sinusoidal

¹Department of Internal Medicine

²Department of Liver and Biliopancreatic Disorders, University Hospital Gasthuisberg KU Leuven, Leuven, Belgium

Corresponding author:

Frederik Nevens, Department of Liver and Biliopancreatic Disorders, University Hospital Gasthuisberg KU Leuven, Leuven, Belgium.
Email: frederik.nevens@uzleuven.be

pressure is not relieved by therapeutic interventions or the development of a venous collateral system, then nodular regeneration, fibrosis and ultimately cirrhosis occur.⁹

Clinical manifestation

The clinical manifestation of BCS is heterogeneous, with presentations ranging from acute liver failure to completely asymptomatic patients.¹ The classic triad of abdominal pain, ascites and hepatomegaly is commonly present in patients, with abdominal pain presenting in 61%, ascites in 83% and hepatomegaly in 67% of patients.³ Other clinical features include fever, pedal edema and truncal hepatic veins. Less common clinical manifestations include esophageal bleeding (5%) and hepatic encephalopathy (9%).³ Up to 20% of patients are completely asymptomatic.¹⁰ The presentation of BCS depends on the extent and rapidity of hepatic venous outflow obstruction and the presence of decompressing venous collaterals. This concept resulted in classifications of BCS as being fulminant, acute, subacute or chronic.⁸ However, pathological evaluation of affected liver tissue illustrates a dissociation between the acuteness of the clinical presentation and the acuteness of the histological damage. Up to 50% of patients clinically classified as acute have histological arguments of chronicity (e.g. fibrosis or cirrhosis).¹¹ The prognostic value of this clinical classification (fulminant, acute, subacute and chronic) in predicting mortality has not been prospectively validated.¹² This classification merits little use in clinical practice. To overcome this limitation, several prognostic indices have been designed to predict mortality and response to therapeutic interventions.^{11,13–15} These score systems incorporate clinical and laboratory features to stratify patients, although their use for the management of the individual patient is debatable.¹⁶

Etiology

BCS is further classified as being primary or secondary, depending on the exact nature of the hepatic venous outflow obstruction. When flow is obstructed by compression or invasion of a lesion outside the hepatic venous outflow track, it is regarded as being secondary BCS; examples include malignant and cystic extrinsic obstruction.¹ If flow is obstructed due to an endoluminal aberration, then it is classified as being primary BCS. By far the most common cause of primary BCS is thrombosis, although geographical differences exist with idiopathic membranous obstructions (webs) being prevalent in Asia.^{17,18} In the West, primary BCS can be regarded as being a rare hepatic presentation of an underlying prothrombotic condition.⁷

The underlying prothrombotic condition is mostly undiagnosed when the hepatic venous outflow obstruction presents. Multicenter data illustrate that between 25% and 46% of patients have multiple coexisting prothrombotic conditions.^{3,19,20} In contrast to vena porta thrombosis, no intima damage fostering thrombosis is seen in primary BCS in the West. Primary BCS is therefore regarded as a result of a unique constellation of prothrombotic conditions. Table 1 summarizes the prevalence of thrombotic risk factors from a recently published European cohort.³ It is worth mentioning that in China the etiology of BCS is different. Data show that prothrombotic disorders are not common in China as a cause of BCS, but endoluminal aberrancies caused by unknown factors (but possibly related to environmental conditions and infection) result in BCS in China.²¹ This review is therefore not applicable to the average Chinese BCS patient.

Myeloproliferative neoplasia (MPN). MPNs are a group of clonal hematological diseases originating from a transformation in a hematopoietic stem cell. Within this group of diseases polycythemia vera, essential thrombocytosis and idiopathic myelofibrosis are collectively referred to as Philadelphia-negative MPNs.²² An essential advance in the subject of MPNs was the detection in 2005 of the Janus kinase 2 (*JAK2*) V617F mutation.^{23,24} This mutation is detected in 90% of patients

Table 1. Distribution prothrombotic risk factors according to ENVIE Cohort.

Risk factor	EN-Vie cohort n/n (%) ³
Myeloproliferative disorder	56/143 (39%)
Inherited thrombophilia	32/154 (21%)
- Factor V Leiden	18/147 (12%)
- G20210A prothrombin	5/144 (3%)
- Protein C deficiency	5/117 (4%)
- Protein S deficiency	3/108 (3%)
- Antithrombin deficiency	3/112 (3%)
Acquired conditions	
- Antiphospholipid antibodies	37/150 (25%)
- Hyperhomocysteinemia	28/129 (22%)
- PNH	15/77 (19%)
- Behçet	4/163 (2.5%)
- Sarcoidosis	2/163 (1%)
- Oral contraceptives	31/93 (33%)
- Pregnancy	6/93 (6%)
Combinations	
- Single risk factor	135/160 (84%)
- Multiple risk factors	74/160 (46%)

PNH: paroxysmal nocturnal hemoglobinuria.

with polycythemia vera and in 50% of patients with essential thrombocythosis and idiopathic myelofibrosis. *JAK2* is a cytoplasmatic tyrosine kinase essential for instigating the intracellular signaling cascade in response to the different growth factor ligands. The *JAK2* V617F mutation results in a constitutive activation of the signal transduction cascade.^{23,24} This mutation is a somatic mutation that can be detected in the peripheral granulocytes or other blood cells originating from the myeloid cell line.²² A recent retrospective analysis illustrates that detecting *JAK2* V617F mutations is the first diagnostic step for diagnosing an MPN underlying a BCS.²⁵ This study also indicates that an underlying MPN confers a more severe form of BCS that can be mitigated by current therapies for BCS. Still a portion of the MPNs do not carry the *JAK2* V617F mutation, but carry different mutations. Numerous new mutations are becoming of interest in patients with an MPN, especially in patients with essential thrombocythosis and primary myelofibrosis. Newer mutations including the *JAK2* exon 12, mutation in the thrombopoietin receptor gene, Tet methylcytosine dioxygenase 2 and calreticulin are gaining interest. In the near future the measurement of these somatic mutations will play an important role in the diagnosis and phenotyping of MPN.^{26–28} In situations when there is no detectable mutation, a bone marrow biopsy is necessary to detect the clonal expansion. Using a diagnostic algorithm with detection of the *JAK2* V617F mutation first avoids bone marrow biopsies in up to 40% of patients.²⁵ Another important finding is that a normal peripheral blood cell count does not exclude an underlying MPN because hemodilution, hypersplenism and iron deficiency can all contribute to normal peripheral blood cell counts.⁷

Inherited thrombophilia. Inherited thrombophilias are germ line mutations that confer a prothrombotic risk. Most inherited thrombophilias result in increased thrombosis due to an impaired neutralization of thrombin (antithrombin deficiency) or a failure to control the generation of thrombin (Factor V Leiden, protein C deficiency, protein S deficiency and the *G20210A* prothrombin (PT) gene mutation).²⁹ Factor V Leiden occurs in up to 25% of patients with BCS. A recent case-control study illustrates that factor V Leiden carries a relative risk of 11.3 for developing BCS.²⁰ Still factor V Leiden is almost always accompanied by other prothrombotic risk factors; especially pregnancy appears to be an important multiplicative risk factor.²⁰ The *G20210A* PT gene mutation is a relatively uncommon prothrombotic risk factor (<5%) with a weak prothrombotic risk, necessitating that other prothrombotic risk factors be considered as causing BCS.^{3,19,20} The role of protein C, protein S and

antithrombin deficiency is difficult to assess because these anticoagulation factors are produced in the liver and synthesis can be diminished during liver injury. Plasma levels are also diminished in the presence of an acute thrombus.⁸ Because a diagnosis of protein C, protein S and antithrombin deficiency is based on plasma level measurement of these factors, a diagnosis is often difficult in the acute presentation of BCS (liver injury or active thrombus) but also in the long run when therapy with vitamin K antagonist is often initiated. Measuring levels of these proteins well below 10%–20% of normal or finding these protein deficiencies in family members argue for an inherited condition.⁸

Acquired conditions. Numerous acquired conditions have been implicated in the development of BCS. Acquired prothrombotic conditions such as Behçet's disease, antiphospholipid syndrome, hyperhomocysteinemia and paroxysmal nocturnal hemoglobinuria (PNH) can contribute to the development of BCS. Behçet's disease is a chronic relapsing systemic inflammatory disease with a high incidence in countries along the silk road (a territorial domain spreading from China to the Mediterranean sea).³⁰ When Behçet's disease causes BCS it most often affects the IVC.^{31,32} PNH is a rare disease that results from a diminished expression of CD55 and CD59, allowing the terminal complement cascade molecule C5 to tip over from the fluid phase of the complement cascade to the solid phase of complement cascade. Here it creates membrane attack complexes in the absence of the inhibitors CD55 and CD59.³³ When PNH causes BCS a liver transplant was generally thought to be contraindicated because of the high chance of recurrence in the liver allograft. However, these data predate the use of the terminal complement inhibitor eculizumab, and reports have been published of successful liver transplantation of PNH with combined use of eculizumab.³⁴ Antiphospholipid syndrome is a prothrombotic disorder that can result in venous and arterial thrombosis. Specific autoantibodies are a core feature of antiphospholipid syndrome.³⁵ In chronic liver disease anticardiolipin antibodies are often present, complicating the exact determinant of the prevalence of antiphospholipid syndrome in BCS.⁷ Lupus anticoagulant is the antibody associated with the highest risk of developing thrombosis. Documenting this antibody or anti- β 2-glycoprotein antibody in the face of a hepatic venous outflow obstruction renders the diagnosis of antiphospholipid syndrome.³⁵ Using these stringent criteria the estimated prevalence of antiphospholipid syndrome in BCS is between 15% and 25%.^{3,7} Hyperhomocysteinemia is a state in which excessive homocysteine (catabolic product of methionine) is

present in the blood. Supraphysiological levels of homocysteine irritate blood vessels and are associated with an increased risk of thrombosis.³⁶ Homocysteine is often elevated due to a vitamin deficiency (vitamin B12, vitamin B6 and folate), chronic disease (chronic liver disease, chronic kidney disease, hypothyroidism) or due to a genetic variant in the methylenetetrahydrofolate reductase (*MTHFR*). The *MTHFR* mutation has been found to increase the risk of BCS;³⁷ the exact prevalence of hyperhomocysteinemia is difficult to assess in BCS because homocysteine is often increased during chronic liver disease.³⁸ Oral contraceptive use is a frequent risk factor for BCS.³ It carries a relatively mild prothrombotic risk necessitating the consideration of other risk factors. Oral contraceptive use shows a predilection for pure hepatic vein involvement.⁷ Other systemic disease (e.g. sarcoidosis, inflammatory bowel disease (IBD), connective tissue diseases) have been less frequently implicated in the development of BCS.³ A recent case-control study indicates that a subgroup of patients with an increased clot lysis time are associated with an increased risk for BCS.³⁹ The measurement of the activity of the fibrinolytic pathway is currently not a standard in the workup for a patient with BCS.¹

Diagnostic workup

An important step in the diagnosis of BCS is to consider the diagnosis in patients presenting with signs or symptoms of hepatic venous outflow obstruction such as painful hepatomegaly, or acute or refractory ascites. The diagnosis should also be considered in any patient with a known prothrombotic condition presenting with acute or chronic liver disease.⁴ The diagnosis of BCS is based on the demonstration of a hepatic venous outflow tract obstruction. This obstruction can be accurately documented by noninvasive imaging such as Doppler ultrasonography, computed tomography (CT) or magnetic resonance imaging (MRI). Doppler ultrasonography is regarded as the initial technique of choice and offers a high sensitivity and specificity.⁴⁰ Sonography findings correlate well with pathologic findings or results of invasive imaging.⁴¹ Table 2 highlights the diagnostic features of BCS on Doppler ultrasonography. CT scan and MRI are imaging modalities that are also efficient in demonstrating a hepatic venous

outflow obstruction. MRI is not as effective as Doppler ultrasonography in documenting intrahepatic collaterals,⁴¹ but MRI and CT are able to better visualize the hepatic parenchyma demonstrating areas of reduced perfusion or necrosis.⁴² MRI and CT offer high spatial resolution, clearly documenting the surrounding anatomy, thereby providing the multidisciplinary team with appropriate images to use for therapeutic planning, such as scheduling a transjugular intrahepatic portosystemic shunt (TIPS).¹ There are no data available regarding the diagnostic superiority of MRI over CT; however, MRI seems more useful in patients with renal impairment and younger patients given the avoidance of radiation. A liver biopsy is not necessary for diagnosis of BCS.¹ Because BCS erratically induces parenchyma damage, sampling error is of great concern when performing a biopsy, making biopsy a less effective method for demonstrating the severity of BCS.⁴³ Standard laboratory analyses (chemistry panel, blood panel, liver and kidney function tests, international normalized ratio (INR), albumin) offer little help in diagnosing BCS. They do, however, offer insight in predicting the severity of disease, the likelihood of mortality and the possible response to therapy. Albumin, PT or INR, bilirubin, alanine aminotransferase (ALT), and creatinine are laboratory inputs for commonly used prognostic indices in BCS (Child-Pugh, model for end-stage liver disease (MELD), Rotterdam index, New Clichy and BCS-TIPS). As mentioned earlier, another important feature of the laboratory workup is the detection of underlying prothrombotic factors. A thorough workup should be undertaken directed at exploring multiple prothrombotic risk factors. The composition of the ascitic fluid is one with a high serum ascites albumin gradient (SAAG > 1.1 g/dl) and high protein count (>2.5 g/dl), which is similar to that of ascites in cardiac disease.⁴⁴ Table 3 illustrates a complete workup for underlying prothrombotic conditions in BCS.

Treatment

The natural history of BCS is not well known because there are no cohorts reported of untreated patients. With increasing therapeutic options becoming available over the past decades, overall survival continues to

Table 2. Features specific for hepatic vein obstruction on Doppler ultrasonography.¹

- A large vein with absent, reversed or turbulent flow
- Large intrahepatic or subcapsular collaterals with continuous flow
- Spider web appearance located at the vicinity of the hepatic vein ostia with absence of hepatic vein flow in that area
- Absent or flat hepatic vein wave form without fluttering
- a hyperechoic cord replacing a normal vein

Table 3. Prothrombotic workup newly diagnosed Budd-Chiari patient.**History**

- Oral contraceptive use
- Personal history of thrombosis
- Family history of thrombosis
- Signs and symptoms of associated diseases

Laboratory analysis

- *JAK2* V617F mutation, if negative a bone marrow biopsy is necessary
- Activated protein C resistance and if present a diagnostic test for Factor V Leiden.
- Levels of protein C, protein S and antithrombin^a
- Molecular test for G20210A prothrombin gene mutation
- Flow cytometry for CD55 and CD99
- Lupus anticoagulant, anti- β_2 -glycoprotein and anticardiolipin^b antibodies
- Homocysteine^c and methylenetetrahydrofolate reductase genetic variant testing.
- (*Testing based on indication, e.g. colonoscopy in Crohn's disease, ACE testing in sarcoidosis.*)

^aMeasurement of protein C, protein S and antithrombin levels are less useful when marked liver injury is present (documented as an increased international normalized ratio (INR)).

^bAnticardiolipin antibodies often are presented in states of chronic liver disease and should be carefully interpreted.

^cHomocysteine levels are often increased with chronic liver disease. If increased levels of homocysteine are present, underlying vitamin deficiency detection is useful.

JAK2: Janus kinase 2; ACE: angiotensin-converting enzyme.

increase, reaching five-year survival rates between 80% and 90%.^{3,45–49} Therapeutic options for BCS include medical management with anticoagulation therapy, decompressing therapies such as recanalization strategies (thrombolytic therapy, stenting and angioplasty) surgical shunting and TIPS and, lastly, orthotopic liver transplantation (OLT). Devoid of randomized, controlled trials (RCTs) comparing one treatment to another, it is impossible for any self-respecting physician to declare one treatment absolutely superior to another.⁵⁰ The rarity of the disease makes it difficult to perform RCTs in patients with BCS. In an effort to continue to improve care, most recommendations regarding treatment are based on case reports, retrospective studies and expert opinions.⁵¹ Recently a stepwise approach to the treatment of BCS was reported, providing an excellent long-term survival benefit.¹⁵ A clinical algorithm is proposed in Figure 1.

Medical management. Medical therapy is oriented toward preventing further progression of the venous thrombosis, managing the often pronounced ascites and treating the underlying prothrombotic condition. Anticoagulation should be administered to patients with BCS.¹ The evidence of using anticoagulation for BCS has been extrapolated from patients presenting with deep vein thrombosis (DVT). In patients with an idiopathic DVT or a DVT with an underlying prothrombotic risk factor that cannot be cured, indefinite anticoagulation is recommended.⁵² A similar strategy is recommended in BCS because of the scarcity of direct evidence in BCS.¹ One retrospective multivariate analysis in 171 patients of whom 72% were receiving anticoagulation revealed a nonsignificant trend toward improved survival (relative

risk (RR)=0.14; 95% confidence interval (CI), 0.02–1.21) in the subgroup of patients with a good prognosis but not in those with intermediate or poor prognoses.⁴⁵ Anticoagulation alone is sufficient in only 10% of patients, especially those with mild disease.⁴⁸ There are no data to suggest a difference in efficacy of glycosaminoglycans (unfractionated heparin or low-molecular weight heparin (LMWH)) as compared to vitamin K antagonists.⁷ An alarmingly high rate of heparin-induced thrombocytopenia (HIT) has been reported with unfractionated heparin in BCS as compared to other indications (12.3%, compared with 2.7%, respectively).^{48,53} Although HIT has been reported in LMWH use, LMWH should be started promptly in a patient with a new diagnosis of BCS because of its rapid method of action.⁷ Vitamin K antagonists should be initiated when deemed clinically desirable (no need for quick reversal of the anticoagulant effect) with an INR goal between 2 and 3.¹ After other therapeutic interventions such as TIPS, surgical portosystemic shunt or liver transplant, anticoagulation will be required. A single retrospective analysis indicates that transplant patients with an underlying MPN well controlled with hydroxyurea benefit from similar antithrombotic effect with aspirin as compared to a vitamin K antagonist.⁵⁴ In DVT practice it is often common for female patients to continue the use of oral contraceptives while receiving anticoagulation. The discontinuation of oral contraceptives during anticoagulation results in heavy menstrual bleeding. Although no direct data exist, similar practice is probably possible in BCS patients. Advice for the management of portal hypertension-related complications in BCS is similar to that for patients with cirrhosis.⁵⁵

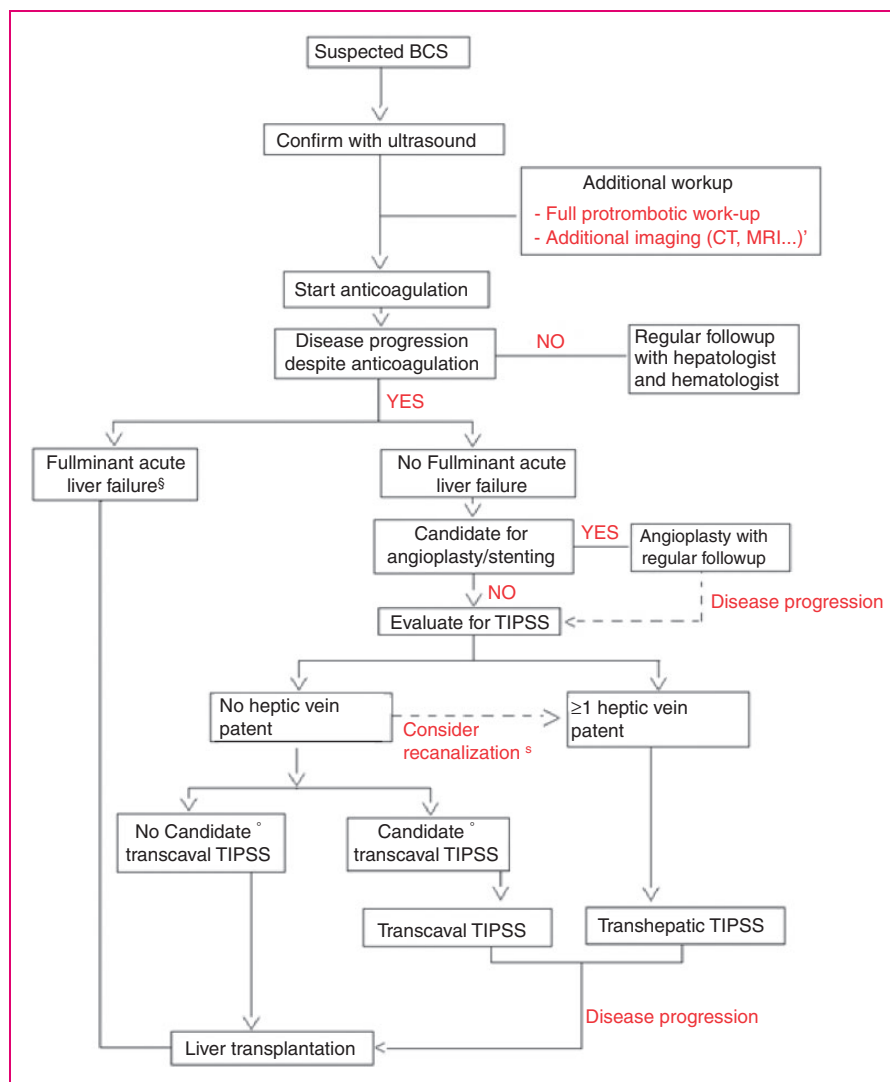

Figure 1. A proposed diagnostic and therapeutic work-up for the patient with Budd Chiari syndrome (BCS).

*Additional imaging after duplex diagnosis is required for future therapeutic planning and for discussion with the multidisciplinary team (evaluation possibility of angioplasty, TIPS or liver transplantation.)

§If the patient presents with acute fulminant liver failure (or BCS-TIPS score >7) immediate referral for liver transplantation seems feasible as first option.

°Suitability for transcaval TIPS depends on the experience of the center with transcaval TIPS.

§If no hepatic veins are patent but thrombus is fresh, recanalization of the hepatic veins can first be tried if successful TIPS placement can be performed by a transhepatic route.

CT: computed tomography; MRI: magnetic resonance imaging; TIPS: transjugular intrahepatic portosystemic shunt.

Decompressive therapies. Decompressive therapies consist of Thrombolytic therapy and angioplasty, Surgical portosystemic shunt and TIPS. OLT however is not part of the decompressive therapies and is a treatment section on its own. such as decompressive therapies and medical management. Thus:

1. medical management
2. decompressive therapies with subsection
 - Thrombolytic therapy and angioplasty
 - Surgical portosystemic shunt

- TIPS
- 3. OLT

Thrombolytic therapy and angioplasty. Thrombolytic therapy offers little benefit in clinical practice. The limited amount of available data on thrombolytic therapy found the benefit to be inconclusive.⁵⁶ The rationale of angioplasty is to decompress the liver while restoring hepatic blood flow. Luminal strategies to restore blood flow include balloon angioplasty with or without

subsequent stenting. Patients with focal or segmental obstructions of the hepatic outflow tract are theoretically eligible for angioplasty. Short-length stenosis presents in 25%⁵⁷ of patients with pure hepatic vein block and up to 60% of patients with an IVC block.⁵⁸ The experience with angioplasty is extensive for patients presenting with an IVC block, with more than 453 patients being reported.¹ The technical success rate is high, in the 95% range with an almost instant post-procedural improvement in signs, symptoms and liver function.¹ Angioplasty of pure hepatic vein block has been less reported.^{59–64} The overall success rate is unclear. In general re-obstruction is more common in patients undergoing balloon angioplasty as compared to stenting. Severe complications occur seldom and rescue liver transplantation was not necessary. Stent migration toward the right atrium has been described, and the choice of stenting versus balloon angioplasty largely depends on local experience. Still, it should be mentioned that patients presenting with a single short-length stenosis of a hepatic vein, if left untreated, have a better outcome than patients with multiple hepatic vein involvement.⁵⁷ Still it is probably worthwhile to screen patients for focal or segmental obstructions of the hepatic outflow tract.¹⁵

Surgical portosystemic shunt. The therapeutic principle of a portosystemic shunt is to convert the portal vein into an outflow tract, thereby decompressing the hepatic sinusoids. Surgical portosystemic shunts have now been almost completely abandoned as a therapeutic option, as illustrated by a follow-up of the EN-Vie cohort showing that not a single patient received a portosystemic shunt in the follow-up period.¹⁵ The observation that perioperative mortality is 25%⁶⁵ and late shunt patency is only 70%⁶⁶ could account for this finding. Surgical portosystemic shunting can also be technically difficult when there is caudate lobe hypertrophy.⁶⁷ Surgical portosystemic shunting failed to show a benefit of survival in four multicenter retrospective multivariate analyses after adjusting for independent prognostic factors.^{11,43,45,68} This consistent inability of surgical portosystemic shunting to show a survival benefit resulted in this treatment option falling out of favor.¹⁵

TIPS. TIPS is a percutaneous image-guided procedure that creates a portocaval shunt that passes through the liver parenchyma.⁶⁹ TIPS has gained wide acceptance (level IA evidence) as a valuable treatment option for secondary prevention of a variceal bleed^{70,71} and refractory ascites.^{72,73} TIPS patency has also significantly improved since the use of polytetrafluoroethylene (PTFE)-covered stents.⁷⁴ Recently TIPS has been reported as being a successful treatment option in

BCS.^{14,75} A TIPS procedure is technically more challenging in a patient with BCS as compared to cirrhosis. In experienced centers the success rate of TIPS placement is 80% in BCS as compared to greater than 90% for cirrhosis.^{2,76} Given the drawbacks of portosystemic shunting, TIPS seems an attractive alternative to decompress the liver, especially since only 18% of patients are well controlled with medical treatment alone.⁴⁸ When adding recanalization therapies (thrombolytic therapy, angioplasty or stenting) of short-length stenosis to the medical treatment, a total of 66.5% of patients were still not adequately managed.¹⁴ These patients are theoretical candidates for TIPS placement. A large European retrospective multicenter study performed in highly experienced TIPS centers involving 124 patients showed improved survival especially in high-risk patients (Rotterdam classification III).¹⁴ The expected five-year OLT-free survival in the high-risk patients was estimated at 42% but increased to 71% after TIPS placement.¹⁴ This five-year OLT-free survival correlates well with the survival of similar BCS patients who underwent transplantation.^{77,78} A more recently published United Kingdom (UK)-based retrospective study confirms the findings that TIPS results in a good long-term outcome, and TIPS patency is excellent when using PTFE-covered stents.⁷⁹ These combined data illustrate that TIPS should be considered first in the patient failing medical management and recanalization therapies before proceeding to OLT. It should be pointed out that the centers performing TIPS in this study had high levels of experience with placing TIPS in BCS patients, resulting in a success rate of 93% of placement. The European retrospective study identified a subgroup with an extraordinarily bad baseline prognosis (defined as BCS-TIPS > 7) probably benefiting more from early OLT instead of a treatment trial with TIPS.⁷⁰ The UK-based retrospective study confirms that a high BCS-TIPS score is associated with a significant increase in mortality, but negates the use of other prognostic indices.⁷⁹ These extremely high-risk patients often have hepatic encephalopathy, thus presenting with fulminant hepatic failure from the onset.¹⁵ A recent follow-up of the EN-Vie cohort illustrated that with this stepwise management up to 70% of invasive-treated patients received TIPS and only 22% received OLT.¹⁵

OLT. OLT is regarded as the salvage therapy when other less-invasive therapies fail and a treatment of choice for those presenting with fulminant hepatic failure from the beginning.^{15,80} About 10%–20% of patients show progressive liver deterioration despite medical management, revascularization strategies and TIPS. In these patients an OLT is the only remaining therapy. Several large retrospective analyses have

evaluated the benefit of OLT in BCS on survival,^{77,78,81} reporting five-year survival rates varying between 71% and 89.4%. Variation between survival rates can be explained by the difference in baseline characteristics of included patients. In a large European study involving 248 patients, more than 50% of patients were Rotterdam class III.⁷⁸ In this group the five-year survival was 71%, which is clearly superior to the 42% five-year survival without invasive therapy.^{45,78} The study by Ulrich et al. included patients with milder disease as characterized by 69% of patients having a Child-Pugh score A or B. In this study the five-year survival rate was 89.4%, which does not differ that much from the survival rate of an untreated Child-Pugh class A.^{77,82} This indicates that the survival benefit of OLT is most pronounced in those BCS patients with worse baseline characteristics. The survival rate and graft function after OLT in BCS patients are similar⁷⁸ or even superior⁷⁷ to those transplanted for other indications. A previous TIPS placement is not associated with a poor outcome after OLT.⁸¹ Early initiation and persistent anticoagulation after OLT is suggested as having a favorable impact on survival.^{4,78} This is illustrated by a European study that had similar rates of bleeding and thrombosis (both 11%), but the mortality associated with bleeding was 1% while the mortality after thrombosis was 40.7%. As mentioned earlier, aspirin associated with hydroxyurea resulted in the same outcome as vitamin K antagonists after OLT for BCS, when the underlying prothrombotic cause was an MPN.⁵⁴ Still it should be underscored that a growing body of evidence indicates that BCS is the result of numerous prothrombotic conditions, suggesting that this practice could carry some risk, especially if a screening for prothrombotic conditions was not fully complete. There is no evidence that the use of immunosuppressives for OLT causes an accelerated malignant transformation of an underlying MPN.²

Prognostic indices

The induction of comparability between studies by different centers is essential for making valid conclusions in rare diseases. To induce comparability, baseline characteristics are often translated into prognostic indices. These scores stratify patients into subgroups for which therapeutics decisions and prognoses might differ. This strategy is necessary because RCTs are impossible to conduct in BCS because of its rarity. Several scores are evaluated in BCS such as the Child-Pugh, MELD, Clichy PI, Rotterdam score, New Clichy PI and BCS-TIPS.¹⁶ Although these scores are useful for comparing large cohorts,^{3,15,45} they lack the prognostic accuracy for managing the individual patient.¹⁶ When these prognostic indices

were evaluated for OLT-free survival in an independent cohort, they all showed an area under receiver-operating characteristic curves (AUROCs) of less than 0.70.¹⁶ Generally prognostic indices with AUROCs between 0.80 and 0.90 are deemed prognostic for managing the individual patient.⁸³ So in clinical practice the choice of therapy should probably be based on the lack of response to a lesser invasive therapy. Although there are no formal criteria for stepping up therapy, some criteria have been described such as persistence of symptoms such as ascites despite treatment, presence of debilitating encephalopathy or progressive deterioration of liver function tests.¹⁵

Follow-up

Current guidelines advocate the systematic follow-up of patients diagnosed with BCS.¹ Yet few data are available on the optimal timing and methods of follow-up. Patients should be monitored for disease progression, although no uniform definition of disease progression exists. In patients with cirrhosis secondary to BCS, the patient should be followed up in a similar fashion as cirrhosis due to other causes.⁵⁵ Because the majority of the patients have an underlying MPN or other prothrombotic condition, regular follow-up should be scheduled with a hematologist. To date no data exist to support an accelerated disease trajectory of the underlying MPN toward acute myeloid leukemia in BCS patients with an underlying MPN treated with OLT. The few data available suggest that pregnancy is possible in patients with BCS. Maternal outcome is good; fetal outcome is most often dictated by the underlying prothrombotic conditions.⁸⁴ It is therefore advisable that pregnant women with a history of BCS receive care in a specialized center with expertise available. The occurrence of benign macro-regenerative liver nodules is common in diseases that manifest with hepatic venous outflow obstruction (BCS, status post-La Fontaine surgery, pericarditis constriva).⁸⁵ The occurrence of hepatocellular carcinoma (HCC) in BCS patients has also been well documented. A French study indicates that up to 11.3% of BCS patients develop an HCC during a period of 18 years' follow-up.⁸⁶ A recent systematic review indicates that the hepatic venous pressure gradient is the most important risk factor for the development of HCC.⁸⁷ The differentiation between benign macro-regenerative nodules and HCC is difficult.¹ A rising alpha-fetoprotein carries a high specificity but lacks diagnostic sensitivity.^{88,89} More recent data indicate that MRI allows for the detection of specific patterns of HCC in BCS patients.⁹⁰ To date no consensus exists about the optimal screening interval and at what timing imaging modalities should be used. Currently most

centers apply a yearly follow-up with ultrasound and measurement of alpha-fetoprotein. When hepatic nodules occur, MRI or liver biopsy is most often used to differentiate benign regenerative nodules from HCC.

Future research

Recent multicenter work has resulted in an increased understanding of BCS and improved outcomes. Continued effort needs to be made in pooling patients and deciding which patients are good candidates for certain therapies. Few data are available on the use of novel anticoagulants (rivaroxaban, apixaban and dabigatran) in BCS. Efforts should be made in addressing the definition of disease progression under certain therapies. Further research is needed to determine the precise role of MRI for differentiating benign liver nodules with HCC in BCS patients.

Conclusion

BCS is a rare and potentially life-threatening condition associated with hepatic venous outflow obstruction. In the West, thrombosis is the main reason for hepatic outflow obstruction. It is currently clear that most patients have multiple underlying prothrombotic conditions, underscoring the importance of a thorough workup. Some prothrombotic factors foster a predilection for occurring in a certain area of the hepatic venous outflow tract (e.g. pure hepatic involvement versus IVC involvement.) In the West there is a predominance of prothrombotic conditions affecting purely the hepatic veins. Doppler ultrasonography is often sufficient for documenting hepatic venous outflow tract obstruction. However, when choosing a treatment strategy among a multidisciplinary team of hepatologists, interventional radiologists and transplant surgeons, other imaging such as CT and MRI is most often necessary. All patients should be started on anticoagulation given the presence of underlying prothrombotic conditions. Still, anticoagulation is sufficient in only 18% of patients in halting the progression of liver disease, often necessitating more-invasive treatment strategies. When imaging reveals a short focal and segmental stenosis within the hepatic outflow tract, recanalization with angioplasty and stenting seems reasonable. However, most patients will have a more diffuse affliction within the hepatic outflow tract. For these patients TIPS is a suitable solution. TIPS efficiently decompresses the liver parenchyma, and has a clear impact on survival. Currently in Europe up to 70% of invasively treated BCSs are effectively treated with TIPS. If despite TIPS there is

progressive liver injury, then patients should be treated with OLT. For the Budd-Chiari patient presenting with fulminant hepatic failure, first-line treatment with OLT seems reasonable. It is clear that for these reasons patients with BCS should be treated in a center able to perform OLT.²

Funding

This research received no specific grant from any funding agency in the public, commercial, or not-for-profit sectors.

Conflict of interest

None declared.

References

1. DeLeve LD, Valla DC, Garcia-Tsao G, et al. Vascular disorders of the liver. *Hepatology* 2009; 49: 1729–1764.
2. Plessier A and Valla DC. Budd-Chiari syndrome. *Semin Liver Dis* 2008; 28: 259–269.
3. Darwish MS, Plessier A, Hernandez-Guerra M, et al. Etiology, management, and outcome of the Budd-Chiari syndrome. *Ann Intern Med* 2009; 151: 167–175.
4. Hoekstra J and Janssen HL. Vascular liver disorders (I): Diagnosis, treatment and prognosis of Budd-Chiari syndrome. *Neth J Med* 2008; 66: 334–339.
5. Qi X, Zhang C, Han G, et al. Prevalence of the JAK2V617F mutation in Chinese patients with Budd-Chiari syndrome and portal vein thrombosis: A prospective study. *J Gastroenterol Hepatol* 2012; 27: 1036–1043.
6. Qi X, He C, Han G, et al. Prevalence of paroxysmal nocturnal hemoglobinuria in Chinese patients with Budd-Chiari syndrome or portal vein thrombosis. *J Gastroenterol Hepatol* 2013; 28: 148–152.
7. Valla DC. Primary Budd-Chiari syndrome. *J Hepatol* 2009; 50: 195–203.
8. Menon KV, Shah V and Kamath PS. The Budd-Chiari syndrome. *N Engl J Med* 2004; 350: 578–585.
9. Cazals-Hatem D, Vilgrain V, Genin P, et al. Arterial and portal circulation and parenchymal changes in Budd-Chiari syndrome: A study in 17 explanted livers. *Hepatology* 2003; 37: 510–519.
10. Hadengue A, Poliquin M, Vilgrain V, et al. The changing scene of hepatic vein thrombosis: Recognition of asymptomatic cases. *Gastroenterology* 1994; 106: 1042–1047.
11. Langlet P, Escolano S, Valla D, et al. Clinicopathological forms and prognostic index in Budd-Chiari syndrome. *J Hepatol* 2003; 39: 496–501.
12. Senzolo M, Cholongitas EC, Patch D, et al. Update on the classification, assessment of prognosis and therapy of Budd-Chiari syndrome. *Nat Clin Pract Gastroenterol Hepatol* 2005; 2: 182–190.
13. Darwish MS, Kim WR, de Groen PC, et al. Can the model for end-stage liver disease be used to predict the prognosis in patients with Budd-Chiari syndrome? *Liver Transpl* 2007; 13: 867–874.
14. García-Pagán JC, Heydtmann M, Raffa S, et al. TIPS for Budd-Chiari syndrome: Long-term results and

- prognostics factors in 124 patients. *Gastroenterology* 2008; 135: 808–815.
15. Seijo S, Plessier A, Hoekstra J, et al. Good long-term outcome of Budd-Chiari syndrome with a step-wise management. *Hepatology* 2013; 57: 1962–1968.
 16. Rautou PE, Moucari R, Escolano S, et al. Prognostic indices for Budd-Chiari syndrome: Valid for clinical studies but insufficient for individual management. *Am J Gastroenterol* 2009; 104: 1140–1146.
 17. Al Himali SH, Al Osaimi AM, Dahab ST, et al. Budd Chiari syndrome: Experience at King Faisal Specialist Hospital and Research Centre, Riyadh, Saudi Arabia. *Saudi J Gastroenterol* 2003; 9: 11–14.
 18. De BK, De KK, Sen S, et al. Etiology based prevalence of Budd-Chiari syndrome in eastern India. *J Assoc Physicians India* 2000; 48: 800–803.
 19. Denninger MH, Chait Y, Casadevall N, et al. Cause of portal or hepatic venous thrombosis in adults: The role of multiple concurrent factors. *Hepatology* 2000; 31: 587–591.
 20. Janssen HL, Meinardi JR, Vleggaar FP, et al. Factor V Leiden mutation, prothrombin gene mutation, and deficiencies in coagulation inhibitors associated with Budd-Chiari syndrome and portal vein thrombosis: Results of a case-control study. *Blood* 2000; 96: 2364–2368.
 21. Dang X, Li L and Xu P. Research status of Budd-Chiari syndrome in China. *Int J Clin Exp Med* 2014; 7: 4646–4652.
 22. Campbell PJ and Green AR. The myeloproliferative disorders. *N Engl J Med* 2006; 355: 2452–2466.
 23. Baxter EJ, Scott LM, Campbell PJ, et al. Acquired mutation of the tyrosine kinase *JAK2* in human myeloproliferative disorders. *Lancet* 2005; 365: 1054–1061.
 24. James C, Ugo V, Le Couedic JP, et al. A unique clonal *JAK2* mutation leading to constitutive signalling causes polycythaemia vera. *Nature* 2005; 434: 1144–1148.
 25. Kiladjian JJ, Cervantes F, Leebeek FW, et al. The impact of *JAK2* and *MPL* mutations on diagnosis and prognosis of splanchnic vein thrombosis: A report on 241 cases. *Blood* 2008; 111: 4922–4929.
 26. Klampfl T, Gisslinger H, Harutyunyan AS, et al. Somatic mutations of calreticulin in myeloproliferative neoplasms. *N Engl J Med* 2013; 369: 2379–2390.
 27. Ortmann CA, Kent DG, Nangalia J, et al. Effect of mutation order on myeloproliferative neoplasms. *N Engl J Med* 2015; 372: 601–612.
 28. Rumi E, Pietra D, Guglielmelli P, et al. Acquired copy-neutral loss of heterozygosity of chromosome 1p as a molecular event associated with marrow fibrosis in *MPL*-mutated myeloproliferative neoplasms. *Blood* 2013; 121: 4388–4395.
 29. Seligsohn U and Lubetsky A. Genetic susceptibility to venous thrombosis. *N Engl J Med* 2001; 344: 1222–1231.
 30. Li HZ, Guo J, Lin H, et al. Silk road occlusion. *Lancet* 2011; 377: 1046.
 31. Bayraktar Y, Balkanci F, Bayraktar M, et al. Budd-Chiari syndrome: A common complication of Behçet's disease. *Am J Gastroenterol* 1997; 92: 858–862.
 32. Bismuth E, Hadengue A, Hammel P, et al. Hepatic vein thrombosis in Behçet's disease. *Hepatology* 1990; 11: 969–974.
 33. Hill A, Kelly RJ and Hillmen P. Thrombosis in paroxysmal nocturnal hemoglobinuria. *Blood* 2013; 121: 4985–4996.
 34. Singer AL, Locke JE, Stewart ZA, et al. Successful liver transplantation for Budd-Chiari syndrome in a patient with paroxysmal nocturnal hemoglobinuria treated with the anti-complement antibody eculizumab. *Liver Transpl* 2009; 15: 540–543.
 35. Giannakopoulos B and Krilis SA. The pathogenesis of the antiphospholipid syndrome. *N Engl J Med* 2013; 368: 1033–1044.
 36. Varga EA, Sturm AC, Misita CP, et al. Cardiology patient pages. Homocysteine and *MTHFR* mutations: Relation to thrombosis and coronary artery disease. *Circulation* 2005; 111: e289–e293.
 37. Li XM, Wei YF, Hao HL, et al. Hyperhomocysteinemia and the *MTHFR* C677T mutation in Budd-Chiari syndrome. *Am J Hematol* 2002; 71: 11–14.
 38. Shetty S and Ghosh K. Thrombophilic dimension of Budd Chiari syndrome and portal venous thrombosis—a concise review. *Thromb Res* 2011; 127: 505–512.
 39. Hoekstra J, Guimaraes AH, Leebeek FW, et al. Impaired fibrinolysis as a risk factor for Budd-Chiari syndrome. *Blood* 2010; 115: 388–395.
 40. Bolondi L, Gaiani S, Li BS, et al. Diagnosis of Budd-Chiari syndrome by pulsed Doppler ultrasound. *Gastroenterology* 1991; 100 (5 Pt 1): 1324–1331.
 41. Miller WJ, Federle MP, Straub WH, et al. Budd-Chiari syndrome: Imaging with pathologic correlation. *Abdom Imaging* 1993; 18: 329–335.
 42. Buckley O, O'Brien J, Snow A, et al. Imaging of Budd-Chiari syndrome. *Eur Radiol* 2007; 17: 2071–2078.
 43. Tang TJ, Batts KP, de Groen PC, et al. The prognostic value of histology in the assessment of patients with Budd-Chiari syndrome. *J Hepatol* 2001; 35: 338–343.
 44. Chung RT, Iafrate AJ, Amrein PC, et al. Case records of the Massachusetts General Hospital. Case 15-2006. A 46-year-old woman with sudden onset of abdominal distention. *N Engl J Med* 2006; 354: 2166–2175.
 45. Darwish MS, Valla DC, de Groen PC, et al. Determinants of survival and the effect of portosystemic shunting in patients with Budd-Chiari syndrome. *Hepatology* 2004; 39: 500–508.
 46. Eapen CE, Velissaris D, Heydtmann M, et al. Favourable medium term outcome following hepatic vein recanalisation and/or transjugular intrahepatic portosystemic shunt for Budd Chiari syndrome. *Gut* 2006; 55: 878–884.
 47. Perelló A, García-Pagán JC, Gilabert R, et al. TIPS is a useful long-term derivative therapy for patients with Budd-Chiari syndrome uncontrolled by medical therapy. *Hepatology* 2002; 35: 132–139.
 48. Plessier A, Sibert A, Consigny Y, et al. Aiming at minimal invasiveness as a therapeutic strategy for Budd-Chiari syndrome. *Hepatology* 2006; 44: 1308–1316.
 49. Rossle M, Olschewski M, Siegerstetter V, et al. The Budd-Chiari syndrome: Outcome after treatment

- with the transjugular intrahepatic portosystemic shunt. *Surgery* 2004; 135: 394–403.
50. Collier R. Legumes, lemons and streptomycin: A short history of the clinical trial. *CMAJ* 2009; 180: 23–24.
51. Janssen HL, García-Pagán JC, Elias E, et al. Budd-Chiari syndrome: A review by an expert panel. *J Hepatol* 2003; 38: 364–371.
52. Bates SM and Ginsberg JS. Clinical practice. Treatment of deep-vein thrombosis. *N Engl J Med* 2004; 351: 268–277.
53. Warkentin TE, Levine MN, Hirsh J, et al. Heparin-induced thrombocytopenia in patients treated with low-molecular-weight heparin or unfractionated heparin. *N Engl J Med* 1995; 332: 1330–1335.
54. Chinnakotla S, Klintmalm GB, Kim P, et al. Long-term follow-up of liver transplantation for Budd-Chiari syndrome with antithrombotic therapy based on the etiology. *Transplantation* 2011; 92: 341–345.
55. Runyon BA. Management of adult patients with ascites caused by cirrhosis. *Hepatology* 1998; 27: 264–272.
56. Sharma S, Texeira A, Texeira P, et al. Pharmacological thrombolysis in Budd Chiari syndrome: A single centre experience and review of the literature. *J Hepatol* 2004; 40: 172–180.
57. Valla D, Hadengue A, el Younsi M, et al. Hepatic venous outflow block caused by short-length hepatic vein stenoses. *Hepatology* 1997; 25: 814–819.
58. Okuda K. Inferior vena cava thrombosis at its hepatic portion (obliterative hepatocavopathy). *Semin Liver Dis* 2002; 22: 15–26.
59. Griffith JF, Mahmoud AE, Cooper S, et al. Radiological intervention in Budd-Chiari syndrome: Techniques and outcome in 18 patients. *Clin Radiol* 1996; 51: 775–784.
60. Martin LG, Henderson JM, Millikan WJ Jr, et al. Angioplasty for long-term treatment of patients with Budd-Chiari syndrome. *AJR Am J Roentgenol* 1990; 154: 1007–1010.
61. Núñez O, de la Cruz G, Molina J, et al. Interventional radiology, angioplasty and TIPS in Budd-Chiari syndrome [article in Spanish]. *Gastroenterol Hepatol* 2003; 26: 461–464.
62. Pelage JP, Denys A, Valla D, et al. Budd-Chiari syndrome due to prothrombotic disorder: Mid-term patency and efficacy of endovascular stents. *Eur Radiol* 2003; 13: 286–293.
63. Qiao T, Liu CJ, Liu C, et al. Interventional endovascular treatment for Budd-Chiari syndrome with long-term follow-up. *Swiss Med Wkly* 2005; 135: 318–326.
64. Witte AM, Kool LJ, Veenendaal R, et al. Hepatic vein stenting for Budd-Chiari syndrome. *Am J Gastroenterol* 1997; 92: 498–501.
65. Langlet P and Valla D. Is surgical portosystemic shunt the treatment of choice in Budd-Chiari syndrome? *Acta Gastroenterol Belg* 2002; 65: 155–160.
66. Panis Y, Belghiti J, Valla D, et al. Portosystemic shunt in Budd-Chiari syndrome: Long-term survival and factors affecting shunt patency in 25 patients in Western countries. *Surgery* 1994; 115: 276–281.
67. Park JS, Federle MP and Sass DA. Education and imaging. Hepatobiliary and pancreatic: Budd-Chiari syndrome presenting as a caudate lobe pseudotumor. *J Gastroenterol Hepatol* 2010; 25: 219.
68. Zeitoun G, Escolano S, Hadengue A, et al. Outcome of Budd-Chiari syndrome: A multivariate analysis of factors related to survival including surgical portosystemic shunting. *Hepatology* 1999; 30: 84–89.
69. Fidelman N, Kwan SW, Laberge JM, et al. The transjugular intrahepatic portosystemic shunt: An update. *AJR Am J Roentgenol* 2012; 199: 746–755.
70. García-Pagán JC, Caca K, Bureau C, et al. Early use of TIPS in patients with cirrhosis and variceal bleeding. *N Engl J Med* 2010; 362: 2370–2379.
71. Rössle M, Haag K, Ochs A, et al. The transjugular intrahepatic portosystemic stent-shunt procedure for variceal bleeding. *N Engl J Med* 1994; 330: 165–171.
72. Rössle M. The transjugular intrahepatic portosystemic shunt. *J Hepatol* 1996; 25: 224–231.
73. Rössle M, Ochs A, Gulberg V, et al. A comparison of paracentesis and transjugular intrahepatic portosystemic shunting in patients with ascites. *N Engl J Med* 2000; 342: 1701–1707.
74. Hernández-Guerra M, Turnes J, Rubinstein P, et al. PTFE-covered stents improve TIPS patency in Budd-Chiari syndrome. *Hepatology* 2004; 40: 1197–1202.
75. Fitsiori K, Tsitskari M, Kelekis A, et al. Transjugular intrahepatic portosystemic shunt for the treatment of Budd-Chiari syndrome patients: Results from a single center. *Cardiovasc Intervent Radiol* 2014; 37: 691–697.
76. Boyer TD and Haskal ZJ. The role of transjugular intrahepatic portosystemic shunt (TIPS) in the management of portal hypertension: Update 2009. *Hepatology* 2010; 51: 306.
77. Ulrich F, Pratschke J, Neumann U, et al. Eighteen years of liver transplantation experience in patients with advanced Budd-Chiari syndrome. *Liver Transpl* 2008; 14: 144–150.
78. Mentha G, Giostra E, Majno PE, et al. Liver transplantation for Budd-Chiari syndrome: A European study on 248 patients from 51 centres. *J Hepatol* 2006; 44: 520–528.
79. Tripathi D, Macnicholas R, Kothari C, et al. Good clinical outcomes following transjugular intrahepatic portosystemic stent-shunts in Budd-Chiari syndrome. *Aliment Pharmacol Ther* 2014; 39: 864–872.
80. Senzolo M, Cholongitas EC, Patch D, et al. Update on the classification, assessment of prognosis and therapy of Budd-Chiari syndrome. *Nat Clin Pract Gastroenterol Hepatol* 2005; 2: 182–190.
81. Segev DL, Nguyen GC, Locke JE, et al. Twenty years of liver transplantation for Budd-Chiari syndrome: A national registry analysis. *Liver Transpl* 2007; 13: 1285–1294.
82. Darwish MS and Kamath PS. Liver transplantation for Budd-Chiari syndrome: When is it really necessary? *Liver Transpl* 2008; 14: 133–135.
83. Kamath PS, Wiesner RH, Malinchoc M, et al. A model to predict survival in patients with end-stage liver disease. *Hepatology* 2001; 33: 464–470.

84. Aggarwal N, Suri V, Chopra S, et al. Pregnancy outcome in Budd Chiari syndrome—a tertiary care centre experience. *Arch Gynecol Obstet* 2013; 288: 949–952.
85. Newerla C, Schaeffer F, Terracciano L, et al. Multiple FNH-like lesions in a patient with chronic Budd-Chiari syndrome: Gd-EOB-enhanced MRI and BR1 CEUS findings. *Case Rep Radiol* 2012; 2012: 685486.
86. Moucari R, Rautou PE, Cazals-Hatem D, et al. Hepatocellular carcinoma in Budd-Chiari syndrome: Characteristics and risk factors. *Gut* 2008; 57: 828–835.
87. Ren W, Qi X, Yang Z, et al. Prevalence and risk factors of hepatocellular carcinoma in Budd-Chiari syndrome: A systematic review. *Eur J Gastroenterol Hepatol* 2013; 25: 830–841.
88. Havlioglu N, Brunt EM and Bacon BR. Budd-Chiari syndrome and hepatocellular carcinoma: A case report and review of the literature. *Am J Gastroenterol* 2003; 98: 201–204.
89. Shin SH, Chung YH, Suh DD, et al. Characteristic clinical features of hepatocellular carcinoma associated with Budd-Chiari syndrome: Evidence of different carcinogenic process from hepatitis B virus-associated hepatocellular carcinoma. *Eur J Gastroenterol Hepatol* 2004; 16: 319–324.
90. Yang C, Xu K, Zheng J, et al. Hepatocellular carcinoma in Budd-Chiari syndrome: Enhancement patterns at dynamic gadolinium-enhanced T1-weighted MR imaging. *Cell Biochem Biophys* 2014; 70: 661–666.