

## Case Report

# Case of Rapid Progression of Hemiatrophy on the Face: A New Clinical Entity?

**Hisashi Nomura, Shohei Egami, Tomoaki Yokoyama, and Makoto Sugiura**

*Department of Dermatology, Shizuoka Municipal Shimizu Hospital, 1231 Miyakami, Shimizu-ku Shizuoka 424-0911, Japan*

Correspondence should be addressed to Hisashi Nomura; [nomurahisashi@a3.keio.jp](mailto:nomurahisashi@a3.keio.jp)

Received 4 May 2015; Accepted 19 August 2015

Academic Editor: Soner Uzun

Copyright © 2015 Hisashi Nomura et al. This is an open access article distributed under the Creative Commons Attribution License, which permits unrestricted use, distribution, and reproduction in any medium, provided the original work is properly cited.

A lot of diseases, including lupus profundus, morphea, lipodystrophy, and Parry-Romberg syndrome, may manifest progressive hemifacial atrophy. These diseases usually progress slowly and rapid progression of atrophy is extremely rare. We report a case of elderly-onset rapid progression of hemifacial atrophy only in three weeks. Our case did not meet variable differential diagnoses. We discuss the clinical character of the patient against the past of literature and suppose it may be a new clinical entity.

## 1. Introduction

Various diseases, such as lupus profundus, morphea, lipodystrophy, and Parry-Romberg syndrome, may manifest progressive facial hemiatrophy. Atrophy in these diseases usually progresses slowly over months or years, and rapid progression of atrophy is extremely uncommon. We report a patient with late-onset (65 years old) rapid progression of hemifacial atrophy only in three weeks. Our patient does not meet various differential diagnoses. We discuss the clinical character of the patient against the past of literature and suspect it may be a new clinical entity.

## 2. Case Report

A 65-year-old woman was admitted to our department with complaints of facial asymmetry. The patient and her family noted that skin atrophy of the right cheek had progressed three weeks ago. Physical examination revealed soft-tissue atrophy of right cheek without any symptoms (Figure 1(a)). She was otherwise healthy and had not experienced any notable trauma or injection record at the lesion. There was no family history of craniofacial defects. The laboratory examination revealed slightly high levels of rheumatoid factor (RF) (26 IU/mL), but other inspection items, including antinuclear antibody and anti-double-strand DNA antibody, were within

normal limits. Computed tomography scan revealed subcutaneous tissue atrophy at the right upper jaw (Figure 1(b)). The maxillary bone was not involved. The histopathology of the lesion showed the degeneration of adipocytes without inflammatory cell infiltration in fat layer and almost normal epidermis and connective tissues of dermis. Neurological disorder was not detected by neurological physical examination, electroencephalogram, and magnetic resonance imaging. She did not require any treatment. No progression of atrophy was observed one year later from the first admission at the time of this writing.

## 3. Discussion

Although variable diseases may cause progressive facial hemiatrophy, the clinical course and characteristic in our patient are definitely different from those of conventional disorder. Lupus profundus and morphea profundus were not consistent with histopathological and laboratory analysis results of our patient. The clinical course and normal cholesterol and glucose metabolism of the patient were inconsistent with lipodystrophy. Fat atrophy due to trauma or injection at the lesion was also ruled out by the patient. One of the other representative diseases which manifest facial hemiatrophy is Parry-Romberg syndrome (PRS) [1–3]. However, PRS usually begins in the first or second decade of life [4], and it

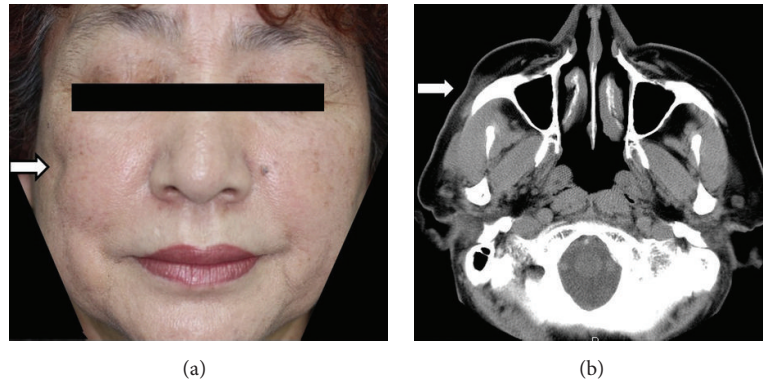

FIGURE 1: (a) Clinical manifestation at admission. (b) Axial computed tomography images, with soft-tissue settings, showing atrophy of subcutaneous fat on the right side of the face.

progresses slowly over 2 to 20 years before stabilizing [1]. The clinical course of our patient is inconsistent with PRS. It is notable that, in our patient, the atrophy had progressed in only 3 weeks. However, Blair, in a review of 772 cases of progressive facial hemiatrophy, noted that “in some cases, it seems to ‘burn itself out’ suddenly at a very early stage, resulting in only a minimal deformity, the atrophy usually limited to the distribution of one of the trigeminal nerve branches” [5]. This description closely matches the features of our patient. It may be possible that our cases and Blair’s cases would be categorized as another subtype of hemifacial atrophy and a new clinical entity. We suppose that these cases have been overlooked because of inconsistency with conventional disorder and its minimal and subtle deformity. More cases should be studied to clarify the features of such a patient group.

### Conflict of Interests

The authors declare that they have no conflict of interests.

### References

- [1] J. El-Kehdy, O. Abbas, and N. Rubeiz, “A review of Parry-Romberg syndrome,” *Journal of the American Academy of Dermatology*, vol. 67, no. 4, pp. 769–784, 2012.
- [2] M. M. Tollefson and P. M. Witman, “En coup de sabre morphea and Parry-Romberg syndrome: a retrospective review of 54 patients,” *Journal of the American Academy of Dermatology*, vol. 56, no. 2, pp. 257–263, 2007.
- [3] S. N. Tolkachjov, N. G. Patel, and M. M. Tollefson, “Progressive hemifacial atrophy: a review,” *Orphanet Journal of Rare Diseases*, vol. 10, no. 1, article 39, 2015.
- [4] J. Stone, “Parry-Romberg syndrome: a global survey of 205 patients using the internet,” *Neurology*, vol. 61, no. 5, pp. 674–676, 2003.
- [5] B. O. Rogers, “Progressive facial hemiatrophy: Romberg’s disease, a review of 772 cases,” in *Transactions of the Third International Congress of Plastic Surgery*, vol. 66 of *International Congress Series*, pp. 681–686, Excerpta Medica, 1963.