Immunohistochemical quantification of the cobalamin transport protein, cell surface receptor and Ki-67 in naturally occurring canine and feline malignant tumors and in adjacent normal tissues

Supplementary Material

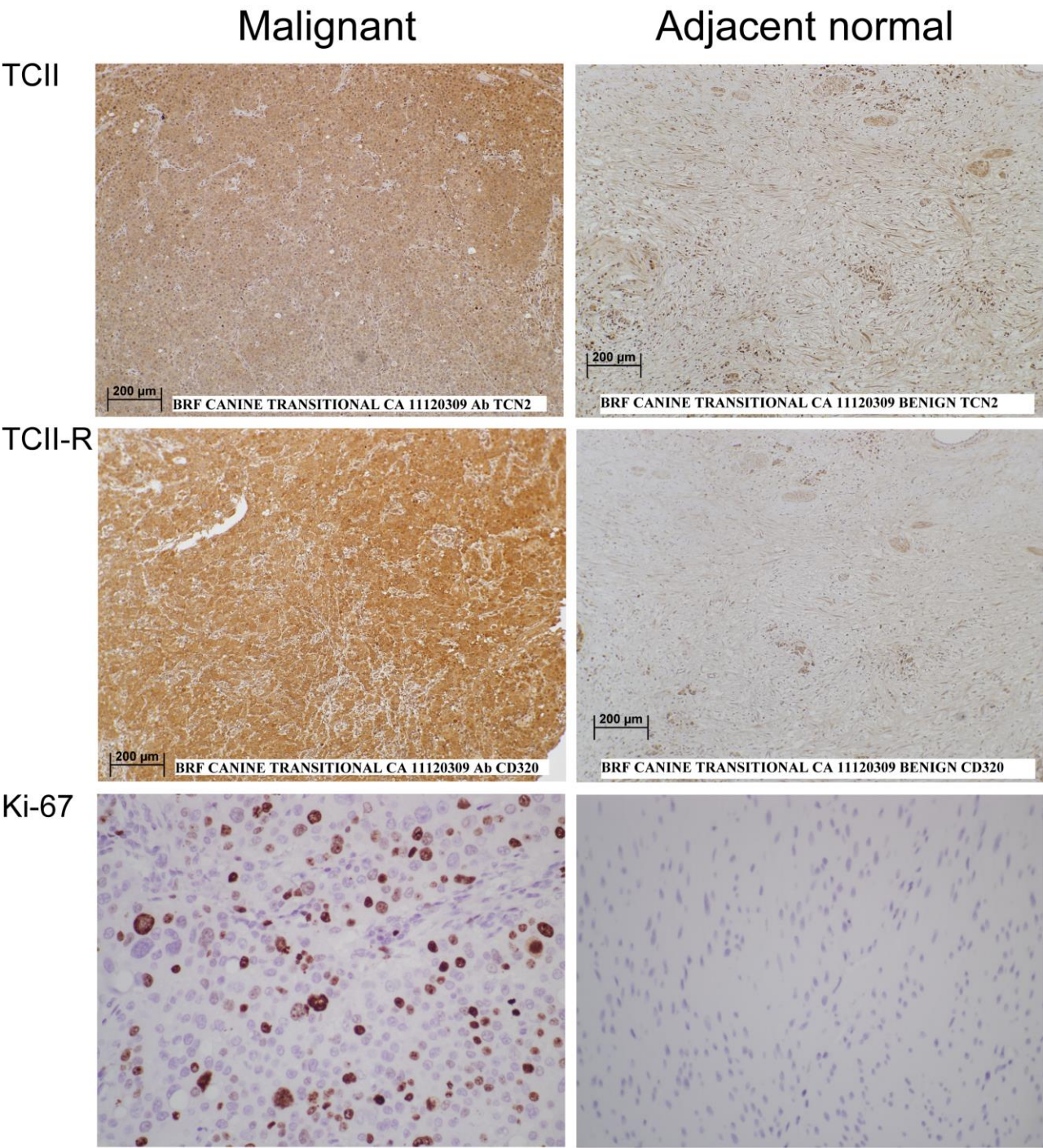

High resolution digital images of stained canine tissue sections, Case 30.

Malignant

Adjacent normal

TCII



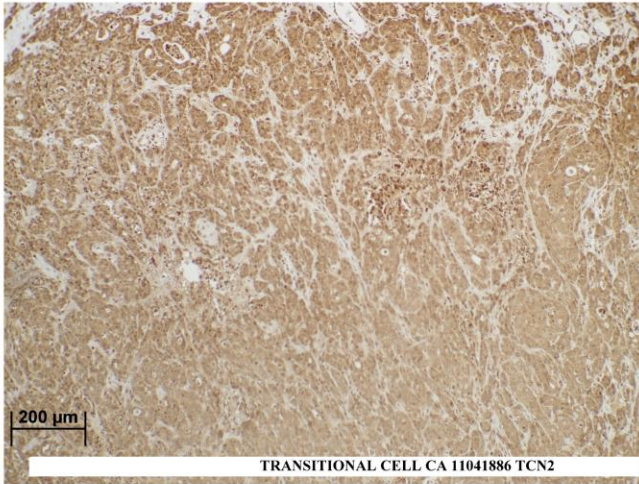

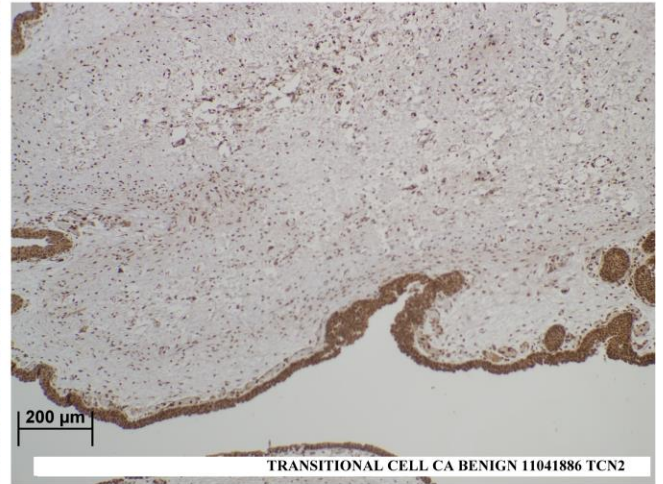

TCII-R



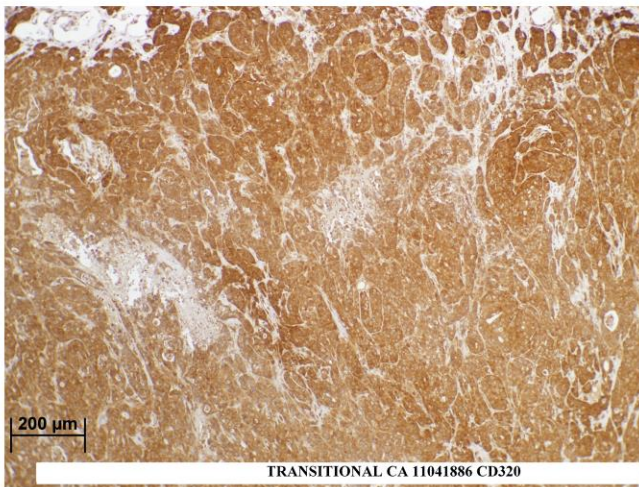

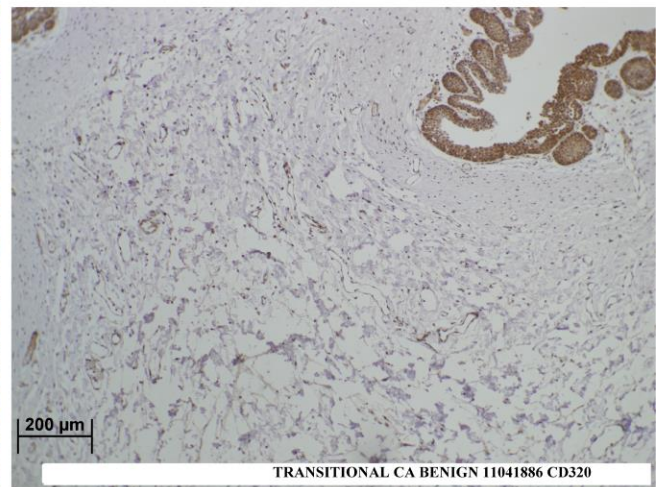

Ki-67



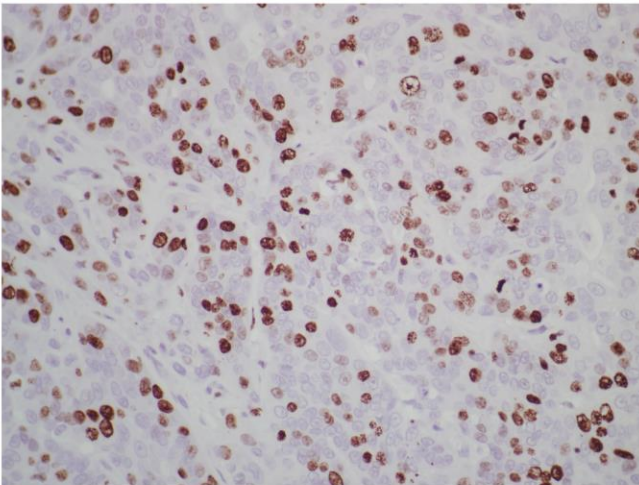

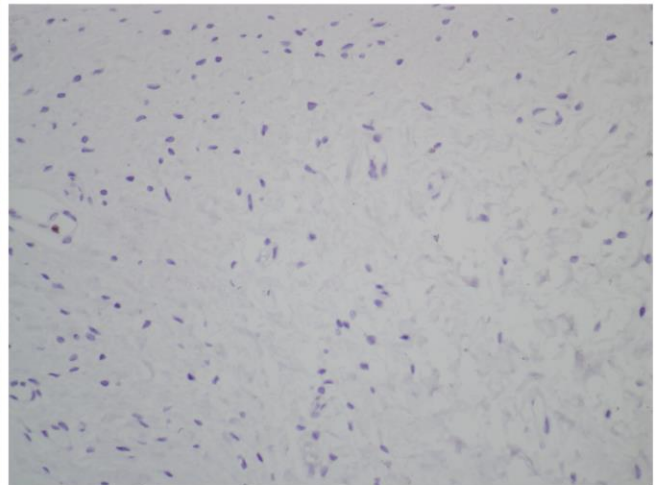

High resolution digital images of stained feline tissue sections, Case 36.