## **SUPPLEMENTAL DIGITAL CONTENT**

**Figure:** Representative T2-weighted MRIs of lateral ventricles and 4<sup>th</sup> ventricle in rats anesthetized with pentobarbital and isoflurane. There was no difference in ventricle size with type of anesthesia.

**Pentobarbital**



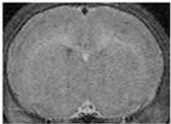

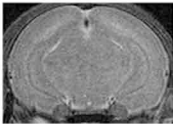

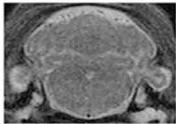

**Isoflurane**



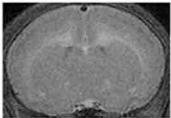

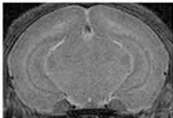

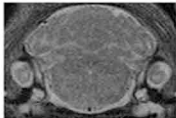

**Frontal Horns**

**Temporal Horns**

**4th Ventricle**