

## Short Report: Serum *Aspergillus* Galactomannan for the Management of Disseminated Histoplasmosis in AIDS

Sébastien Rivière, Blandine Denis, Marie-Elisabeth Bougnoux, Fanny Lanternier, Marc Lecuit, and Olivier Lortholary\*

Service des Maladies Infectieuses et Tropicales, Centre d'Infectiologie Necker – Pasteur, Paris, France;  
Service de Microbiologie, Hôpital Necker-Enfants Malades, Paris, France; Université Paris-Descartes, Paris, France;  
Institut Pasteur, Centre National de Référence Mycoses Invasives et Antifongiques, CNRS URA3012, Paris, France

**Abstract.** Disseminated histoplasmosis is an emerging infection in patients with cellular immune deficiency in non-endemic countries, caused by the migration from endemic regions and the development of travels. Diagnosis can be challenging in this context because rapid diagnostic tools such as *Histoplasma* antigen detection or appropriate molecular tools are generally unavailable, serology is often negative in immunosuppressed patients, and isolation of the fungus from cultures often takes several weeks. Here, we report the contribution of galactomannan serum detection for the management of an HIV-infected patient with disseminated histoplasmosis.

### INTRODUCTION

Histoplasmosis caused by *Histoplasma capsulatum* var. *capsulatum* is endemic in the United States, the Caribbean, and Central and South America and occurs with much less frequency in Africa and South East Asia.<sup>1,2</sup> Disease can be caused by primary infection following airborne exposure or to reactivation of a latent infection. Histoplasmosis is the most frequently reported endemic mycosis in Europe and most cases occur in immunosuppressed patients, with a reactivation several years after the primary infection.<sup>3–7</sup>

Its diagnosis can be challenging, because serological methods based on specific antibody detection are usually not reliable in immunocompromised patients with histoplasmosis and *Histoplasma* antigen detection in blood, urine, and cerebrospinal fluid, which is a specific and sensitive assay for patients with disseminated disease, and is often unavailable in Europe.<sup>2,8–10</sup> Furthermore, immune reconstitution inflammatory syndrome (IRIS) can occur and its distinction with a relapse is not always easy.<sup>4,11</sup> Interestingly, several authors have reported a non-specific positive *Aspergillus* galactomannan (GM) assay at the diagnosis in patients with culture-proven histoplasmosis.<sup>12–14</sup> Here, we have studied the possible contribution of the GM assay, in comparison with *Histoplasma* antigen and 1,3- $\beta$ -D-glucan (BG) detections, for the diagnosis of disseminated histoplasmosis and histoplasmosis-associated IRIS in a patient with acquired immunodeficiency syndrome (AIDS).

### CASE REPORT

A 43-year-old woman was first admitted to our department in July 2010 for painful oral mucous ulcerations with gingival hemorrhage. She had been diagnosed with human immunodeficiency virus-1 (HIV-1) infection in 2003, during her fourth pregnancy. She discontinued antiretroviral therapy and was lost to follow-up until September 2009, when she first complained of oral mucous lesions. Several local therapies and a fluconazole oral regimen had shown no efficacy.

On physical examination at admission, she had mild fever (38.3°C), and palatine ulcerations were present. Fixed and

rubbery cervical lymph nodes were found. Abdomen was soft on palpation without hepatosplenomegaly. Skin examination showed multiple facial nodular lesions. White blood cells count was 4,600/mm<sup>3</sup> (67% neutrophils, 17% lymphocytes), hemoglobin level was 105 g/L, and platelet count was normal. Blood lactate dehydrogenase level was 798 IU/L ( $N \leq 460$  IU/L). The CD4+ cell blood count was 50/mm<sup>3</sup> (6%) and HIV-1 viral load was 7,700 copies/mL. The serum galactomannan (Platelia *Aspergillus* EIA, BioRad, Marnes la Coquette, France) was highly positive with an index of 28, (negative if the index value was  $< 0.5$ ). Interestingly, BG (Fungitell assay) was also positive (252 pg/mL, negative when  $< 80$ ), and *Histoplasma* antigen detected in serum (10 equine infectious anemia [EIA], positive when  $\geq 3$  EIA) at the French National Reference Center for Invasive Mycoses and Antifungals, Institut Pasteur, Paris (Alpha *Histoplasma* EIA test kit, IMMY laboratory). Chest and abdomen computed tomography were normal. Skin and oral mucous ulcerations biopsies and lymph node aspiration were performed and showed intra- and extra-cellular small yeasts. Cultures of the skin biopsies grew *Histoplasma* sp. The colonoscopy showed several ulcerations and histopathological analysis showed intracellular small yeasts compatible with *H. capsulatum* var. *capsulatum*.

She was treated with liposomal amphotericin B (3 mg/kg/d) for 14 days and then with itraconazole (200 mg orally twice daily), with rapid and major clinical improvement. The GM value, *Histoplasma* antigen, and BG decreased to 7.8, 5.5 EIA, and 194 pg/mL at Day 14, respectively, and GM to 6.6 at 1 month (Figure 1). Combined antiretroviral therapy (cART) associating tenofovir, emtricitabine and raltegravir were initiated during hospitalization. After 3 weeks, HIV viral load was 139 copies/mL and CD4+ cell count was 69/mm<sup>3</sup>.

She was lost to follow-up for several weeks and discontinued her medications. Three months after discharge, HIV viral load was 430,289 copies/mL and CD4+ cell count had fallen to 42/mm<sup>3</sup> (Figure 1).

Five months after the initial diagnosis of disseminated histoplasmosis, she was readmitted for swollen cervical bilateral lymph nodes, nausea, and diarrhea. Physical examination was otherwise unremarkable excepting a remaining nodular lesion on her chin. A novel lymph node biopsy showed numerous intracellular small yeasts on histological analysis. A tight stenosis of the ascending colon was found at endoscopy, with no fungus on biopsy examination. We first suspected a relapse and liposomal amphotericin B was restarted for 14 days with

\* Address correspondence to Olivier Lortholary, Service des Maladies Infectieuses et Tropicales, Hôpital Necker – Enfants Malades, 149 rue de Sèvres, 75743 PARIS Cedex 15, France. E-mail: olivier.lortholary@pasteur.fr

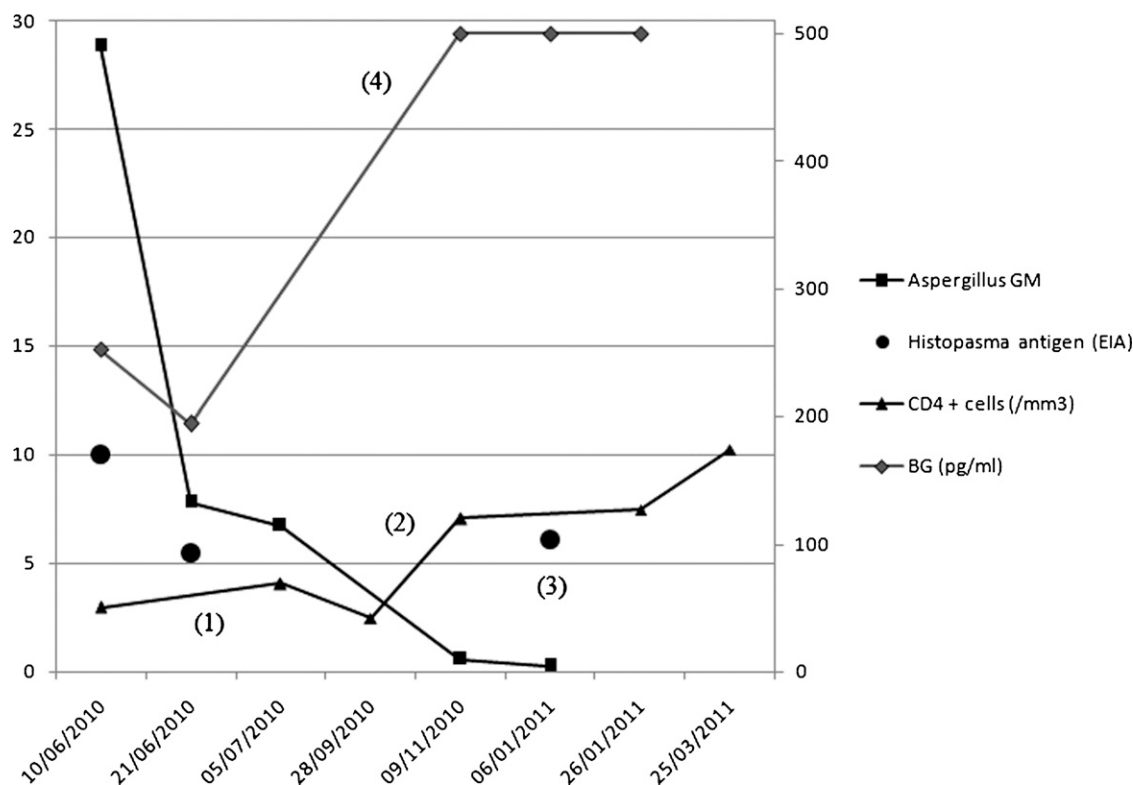

FIGURE 1. Evolution of *Aspergillus* galactomannan (GM), *Histoplasma* antigen, CD4+ cell count and 1,3-β-D-glucan (BG) from diagnosis to latest follow-up data. The decrease in CD4+ cell count between Months 2 and 4 is caused by treatment discontinuation (1). The patient then restarted antiretroviral therapy (2). When she presented an immune reconstitution inflammatory syndrome (IRIS) at 5 months, *Aspergillus* GM continued to decrease, whereas *Histoplasma* antigen remained stable (3). The BG exhibited different kinetics than other antigen-based assays.

only a mild decrease in the lymph nodes size. She had restarted cART a few weeks before admission and HIV viral load was down to 140 copies/mL and CD4+ cell count was 120/mm<sup>3</sup> (Figure 1) by this time. Fungal cultures of both lymph node and colon remained negative. In this context, an IRIS rather than a relapse was considered. The GM index had continued to decrease and was then at 0.59, *Histoplasma* antigen level was stable (6.1 EIA), reinforcing the diagnosis of IRIS. Noteworthy, BG was still > 500 pg/mL at the time of IRIS. No anti-inflammatory treatment of IRIS was prescribed.

## DISCUSSION

Diagnosis of histoplasmosis in HIV-infected patients in non-endemic areas can be challenging: isolation of *Histoplasma* from cultures is the reference procedure but can take weeks. Detection of circulating *H. capsulatum* antigen is very useful for diagnosis and follow-up of patients with disseminated histoplasmosis, but is unavailable in most countries in Europe, and serology is often negative in immunosuppressed patients. Recently, a reverse transcription-PCR technique has proved useful for fast, sensitive, and specific diagnosis; however, this technique is not available on a routine setting.<sup>9</sup>

When a diagnosis of disseminated histoplasmosis is suspected, the GM assay, with its known cross-reactivity with *H. capsulatum* antigen, can be of interest. A previous study has shown that 69% of serum specimen that were positive for *Histoplasma* antigen were also positive in the GM assay, especially those with a high *Histoplasma* antigen level.<sup>12</sup> The

decrease of *Histoplasma* antigen serum titer is known to be well correlated in HIV-infected patients with response to treatment, and its increase with relapse.<sup>10</sup> To our knowledge, the monitoring of the course of GM assay values in patients with disseminated histoplasmosis has not been described and could be helpful to assess response to therapy and to distinguish a relapse from an IRIS in HIV-infected patients. In our case, we indeed observed an early and significant decrease of GM index after antifungal therapy initiation, which was correlated with clinical improvement (Figure 1). When our patient was readmitted for a probable IRIS, the GM index had not risen, consistent with *Histoplasma* antigen titer (0.59 and 6.1 EIA, respectively, Figure 1). Thus, in areas such as Europe where it is available and inexpensive, GM assay can be a surrogate marker of disseminated histoplasmosis in patients with AIDS. However, in patients who do not have AIDS or with non-disseminated histoplasmosis, circulating antigen levels are lower and the GM assay may lack sensitivity.<sup>15</sup>

On the other hand, BG exhibited a kinetic differing from other antigen-based markers: it was positive at diagnosis, significantly decreased after antifungal treatment initiation, but increased at the diagnosis of IRIS, which was made clinically and based on tissue reaction in addition to biological results (negative lymph node, blood, colon fungal cultures, and HIV viral load decreased by 2 log<sub>10</sub> copies/mL and CD4+ cells increased from 42/mm<sup>3</sup> from total to 98 /mm<sup>3</sup> [from 2% to 10% of total lymphocytes], Figure 1). Preliminary data have reported BG detection in serum of patients with positive *Histoplasma* antigen.<sup>16,17</sup> In a previous report, 87% of serum specimens positive for *Histoplasma* antigen

were found positive for BG.<sup>17</sup> However, several authors have shown that BG was not reliable for monitoring the effectiveness of treatment in patients with *Candida* endocarditis and in HIV-infected patients with *Pneumocystis* pneumonia.<sup>18–20</sup> Thus, if BG could also be a potential alternative to *Histoplasma* antigen detection, this method would probably not be suitable for follow-up, is not yet commonly available, and is expensive.

In conclusion, positive *Aspergillus* GM is a reliable surrogate marker of *Histoplasma* antigen load in the follow-up of AIDS-associated disseminated histoplasmosis, especially when *Histoplasma* antigen is not available in tropical areas and also in non-endemic areas such as Europe.

Received February 21, 2012. Accepted for publication April 10, 2012.

Authors' addresses: Sébastien Rivière, Service des Maladies Infectieuses et Tropicales, Hôpital Necker – Enfants Malades, Paris, France; present address: Service de Médecine Interne, hôpital Saint-Antoine, Paris, France, E-mail: sebastien.riviere@sat.aphp.fr. Blandine Denis, Fanny Lanternier, and Marc Lecuit, Service des Maladies Infectieuses et Tropicales, Hôpital Necker – Enfants Malades, Paris, France, E-mails: blandine.denis@nck.aphp.fr, fanny.lanternier@nck.aphp.fr, and marc.lecuit@nck.aphp.fr. Marie-Elisabeth Bournoux, Service de Microbiologie, Hôpital Necker – Enfants Malades, 149 rue de Sèvres, 75743 PARIS Cedex 15, E-mail: marie-elisabeth.bournoux@nck.aphp.fr. Olivier Lortholary, Institut Pasteur, Centre National de Référence Mycologie et Antifongiques, Unité de Mycologie Moléculaire, Paris, France; and Service des Maladies Infectieuses et Tropicales, Hôpital Necker – Enfants Malades, Paris, France, E-mail: olivier.lortholary@pasteur.fr.

## REFERENCES

1. Versalovic J, 2011. Histoplasma, Blastomyces, Coccidioides, and other dimorphic fungi causing systemic mycoses. Brant ME, Johnson EM, eds. *Manual of Clinical Microbiology*. Tenth edition. Washington, DC: ASM Press, 1902–1918.
2. Kauffman CA, 2007. Histoplasmosis: a clinical and laboratory update. *Clin Microbiol Rev* 20: 115–132.
3. Antinori S, Magni C, Nebuloni M, Parravicini C, Corbellino M, Sollima S, Galimberti L, Ridolfo AL, Wheat LJ, 2006. Histoplasmosis among human immunodeficiency virus-infected people in Europe: report of 4 cases and review of the literature. *Medicine (Baltimore)* 85: 22–36.
4. Peigne V, Dromer F, Elie C, Lidove O, Lortholary O, The F, 2011. Imported acquired immunodeficiency syndrome-related histoplasmosis in metropolitan France: a comparison of pre-highly active anti-retroviral therapy and highly active anti-retroviral therapy ras. *Am J Trop Med Hyg* 85: 934–941.
5. Ashbee HR, Evans EG, Viviani MA, Dupont B, Chrysanthou E, Surmont I, Tomsikova A, Vachkov P, Ereno B, Zala J, Tinteln K, 2008. Histoplasmosis in Europe: report on an epidemiological survey from the European Confederation of Medical Mycology Working Group. *Med Mycol* 46: 57–65.
6. Warnock DW, Dupont B, Kauffman CA, Sirisanthana T, 1998. Imported mycoses in Europe. *Med Mycol* 36 (1 Suppl): 87–94.
7. Dupont B, Crewe Brown HH, Westermann K, Martins MD, Rex JH, Lortholary O, Kauffmann CA, 2000. Mycoses in AIDS. *Med Mycol* 38 (Suppl 1): 259–267.
8. Wheat LJ, 2006. Improvements in diagnosis of histoplasmosis. *Expert Opin Biol Ther* 6: 1207–1221.
9. Buitrago MJ, Bernal-Martinez L, Castelli MV, Rodriguez-Tudela JL, Cuenca-Estrella M, 2011. Histoplasmosis and paracoccidioidomycosis in a non-endemic area: a review of cases and diagnosis. *J Travel Med* 18: 26–33.
10. Wheat LJ, Freifeld AG, Kleiman MB, Baddley JW, McKinsey DS, Loyd JE, Kauffman CA, 2007. Clinical practice guidelines for the management of patients with histoplasmosis: 2007 update by the Infectious Diseases Society of America. *Clin Infect Dis* 45: 807–825.
11. Breton G, Adle-Biasette H, Therby A, Ramanoelina J, Choudat L, Bissuel F, Huerre M, Dromer F, Dupont B, Lortholary O, 2006. Immune reconstitution inflammatory syndrome in HIV-infected patients with disseminated histoplasmosis. *AIDS* 20: 119–121.
12. Wheat LJ, Hackett E, Durkin M, Connolly P, Petraitiene R, Walsh TJ, Knox K, Hage C, 2007. Histoplasmosis-associated cross-reactivity in the BioRad Platelia *Aspergillus* enzyme immunoassay. *Clin Vaccine Immunol* 14: 638–640.
13. Narreddy S, Chandrasekar PH, 2008. False-positive *Aspergillus* galactomannan (GM) assay in histoplasmosis. *J Infect* 56: 80–81.
14. Jones O, Cleveland KO, Gelfand MS, 2009. A case of disseminated histoplasmosis following autologous stem cell transplantation for Hodgkin's lymphoma: an initial misdiagnosis with a false-positive serum galactomannan assay. *Transpl Infect Dis* 11: 281–283.
15. Kauffman CA, 2008. Diagnosis of histoplasmosis in immunosuppressed patients. *Curr Opin Infect Dis* 21: 421–425.
16. Pickering JW, Sant HW, Bowles CA, Roberts WL, Woods GL, 2005. Evaluation of a (1→3)-beta-D-glucan assay for diagnosis of invasive fungal infections. *J Clin Microbiol* 43: 5957–5962.
17. Egan L, Connolly P, Wheat LJ, Fuller D, Dais TE, Knox KS, Hage CA, 2008. Histoplasmosis as a cause for a positive Fungitell (1 → 3)-beta-D-glucan test. *Med Mycol* 46: 93–95.
18. Koga M, Koibuchi T, Kikuchi T, Nakamura H, Miura T, Iwamoto A, Fujii T, 2011. Kinetics of serum beta-D-glucan after *Pneumocystis* pneumonia treatment in patients with AIDS. *Intern Med* 50: 1397–1401.
19. Watanabe T, Yasuoka A, Tanuma J, Yazaki H, Honda H, Tsukada K, Honda M, Gatanaga H, Teruya K, Kikuchi Y, Oka S, 2009. Serum (1 → 3) beta-D-glucan as a noninvasive adjunct marker for the diagnosis of *Pneumocystis* pneumonia in patients with AIDS. *Clin Infect Dis* 49: 1128–1131.
20. Lefort A, Chartier L, Sendid B, Wolff M, Mainardi JL, Podglajen I, Desnos-Ollivier M, Fontanet A, Bretagne S, Lortholary O, 2012. Diagnosis, management and outcome of *Candida* endocarditis. *Clin Microbiol Infect* 18: E99–E109.