

what's your diagnosis?

Cyst in the liver and cough with copious purulent sputum

Nisar A. Wani,^a Aijaz A. Rawa,^a Tasleem Kosar,^a Farooq A. Ganai^b

From the ^aDepartment of Radiodiagnosis and Imaging, ^bDepartment of Cardiovascular Thoracic Surgery, Sher-i-Kashmir Institute of Medical Sciences (SKIMS), Srinagar, India

Correspondence: Nisar A. Wani · Department of Radiodiagnosis and Imaging, Sher-i-Kashmir Institute of Medical Sciences (SKIMS), Srinagar - 190011 India · ahmad77chinar@rediffmail.com · Submitted: June 2010 Accepted: October 2010

Ann Saudi Med 2011; 31(2): 206

PMID: ****

DOI: 10.4103/0256-4947.77504

A 40-year-old woman presented with a history of pain in the right lower chest, fever and cough with purulent sputum in the previous 20 days. She was treated for a presumed lower respiratory tract infection and her fever subsided, but she continued to produce 400-500 mL of purulent sputum daily, which was blood-tinged on two occasions. Her past medical history was unremarkable. On examination she was pale and afebrile; pulse and blood pressure were normal. Local examination of the chest with palpation and auscultation revealed reduced breath sounds in the right infrascapular region, with some crepitations. Abdominal examination found an enlarged liver. Blood investigations revealed a hemoglobin of 9 g/dL and a white blood cell count of $14 \times 10^9/L$ with 10% eosinophils. Serum bilirubin, alkaline phosphatase and transaminase levels were normal. Chest X-ray showed an elevated right hemidiaphragm and right lower zone consolidation; no air fluid level or pleural effusion was seen. Abdominal ultrasonography revealed a right lobe liver cyst with internal echoes inside and wall calcification. The patient was further evaluated by contrast-enhanced multidetector-row CT (MDCT) on a 64-detector row CT. Transverse CT through the chest showed soft issue attenuation due to consolidation in the lower lobe of right lung involving lateral basal, medial basal and posterior basal segments with rounded and elongated fluid attenuation areas within it (Figure 1). CT images through the upper abdomen showed a cystic mass in segment VII of liver with a focus of air attenuation in it anteriorly (Figure 2). The cyst wall showed curvilinear calcification; bile ducts were not dilated.

What is the diagnosis?

What is the treatment and what are the relevant procedural precautions?

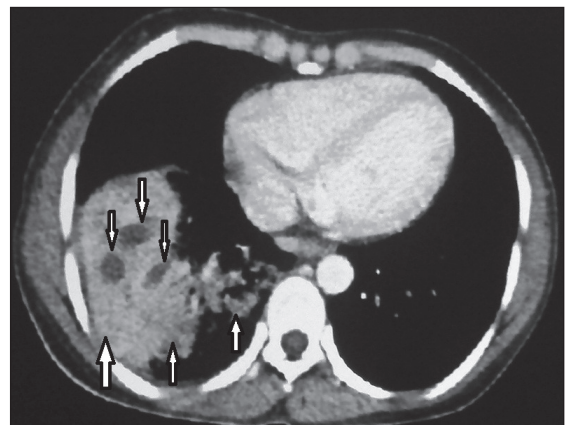

Figure 1. Axial CT of chest and lung. Transverse CT image through the lower chest shows a soft tissue attenuation due to parenchymal consolidation in the lateral, posterior and medial basal segments of right lower lobe (upward arrows) with rounded and linear fluid-attenuation areas inside it (downward arrow).

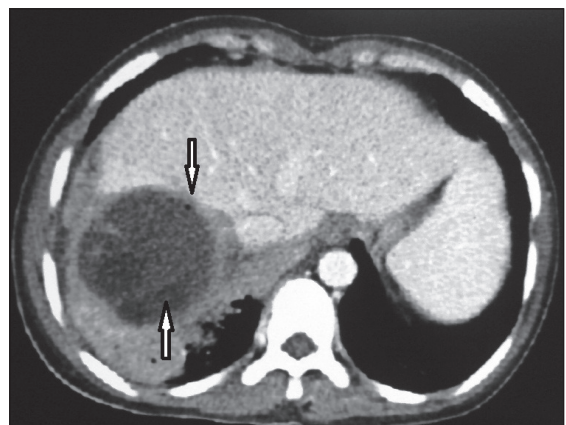

Figure 2. Axial CT of abdomen and liver. Transverse CT image through superior aspect of liver showing a cyst in segment VII of right lobe of liver (upward arrow) with a focus of air in it anteriorly adjacent to wall (downward arrow).

FOR THE ANSWER, VISIT: <http://www.saudiannals.net>