

Supplementary Figure 1. Responding tumor growth kinetics and histopathology mediated by instigating MDA-MB-231 breast cancer cells. (A) Growth kinetics of instigating and responding tumors implanted bilaterally in Nude mice (n=5). **(B)** Histopathology of resulting responding tumors when injected contralaterally to instigating MDA-MB-231 tumors. Left: Alpha smooth muscle actin (α SMA) staining of myofibroblasts and pericytes (brown) and hematoxylin counterstaining of nuclei (blue). Center: Masson's Trichrome staining for collagen (blue) and cell nuclei (dark pink). Right: Staining for SV40 large T antigen (LgT) to identify responding tumor cells. Magnification: 20x. **(C)** Serial sections of responding tumors growing contralaterally to BPLER instigator tumors (left) or MDA-MB-231 instigating tumors (right) stained for α SMA (brown, top) or mouse endothelial cell antigen (MECA32, brown, bottom); nuclei counterstained with hematoxylin (blue). Images indicate that α SMA⁺ cells did not exclusively associate with MECA32⁺ cells. Scale bar = 100 μ m.

Anti- α SMA

Responder
Lung Met

Normal
Lung

Subcutaneous
Instigator



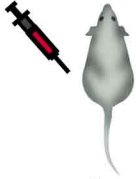

Intravenous
Responder Cells



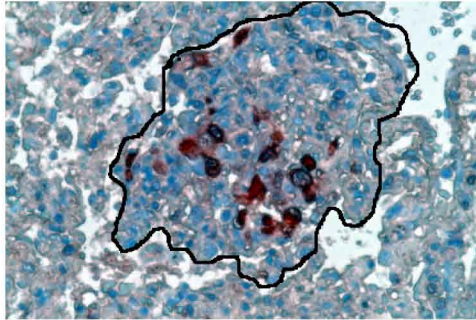

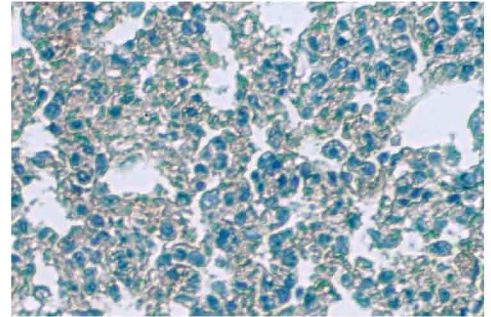

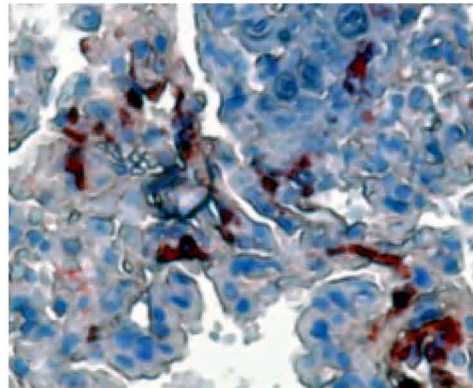

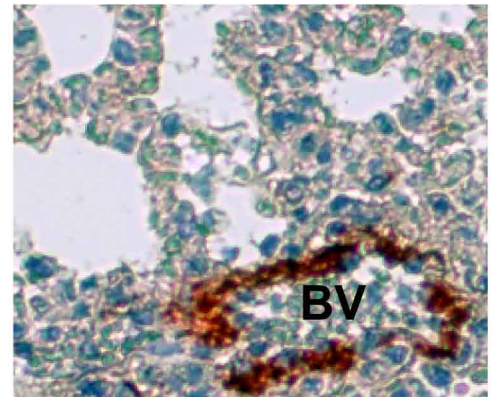

Supplementary Figure 2. Instigating tumors facilitate stromal desmoplasia in responding lung tumor colonies. Cartoon shows schematic of the systemic instigation of lung metastases. Images represent responder cell colonies formed in the lungs of mice bearing subcutaneous instigating tumors (left panels) compared with normal lungs from tumor-free mice (right panels). Lung tissues were stained for α SMA (brown) and nuclei counterstained with hematoxylin (blue). Outline (top left) shows a responding tumor in the lung. Bottom right indicates staining of a normal blood vessel (BV) in the lung.

Responder Cells + Instigator BMCs

Anti- α SMA



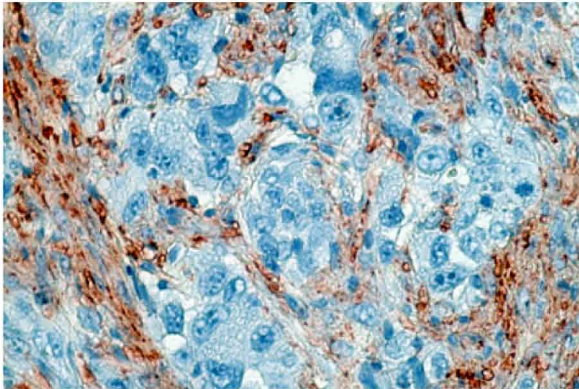

Anti-MECA 32



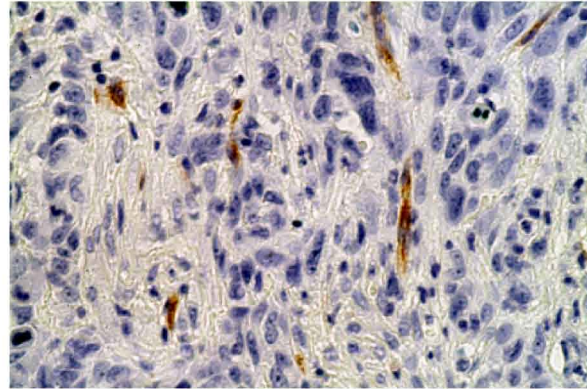

Supplementary Figure 3. Instigating BMCs enhance myofibroblast-rich desmoplastic stroma in responding tumors. Photomicrographs represent growing responding tumors resulting from admixture of responder cells with BMCs from instigator-bearing mice. Serial sections were stained for α SMA (brown, left) or MECA32 (brown, right) and hematoxylin-stained nuclei (blue).



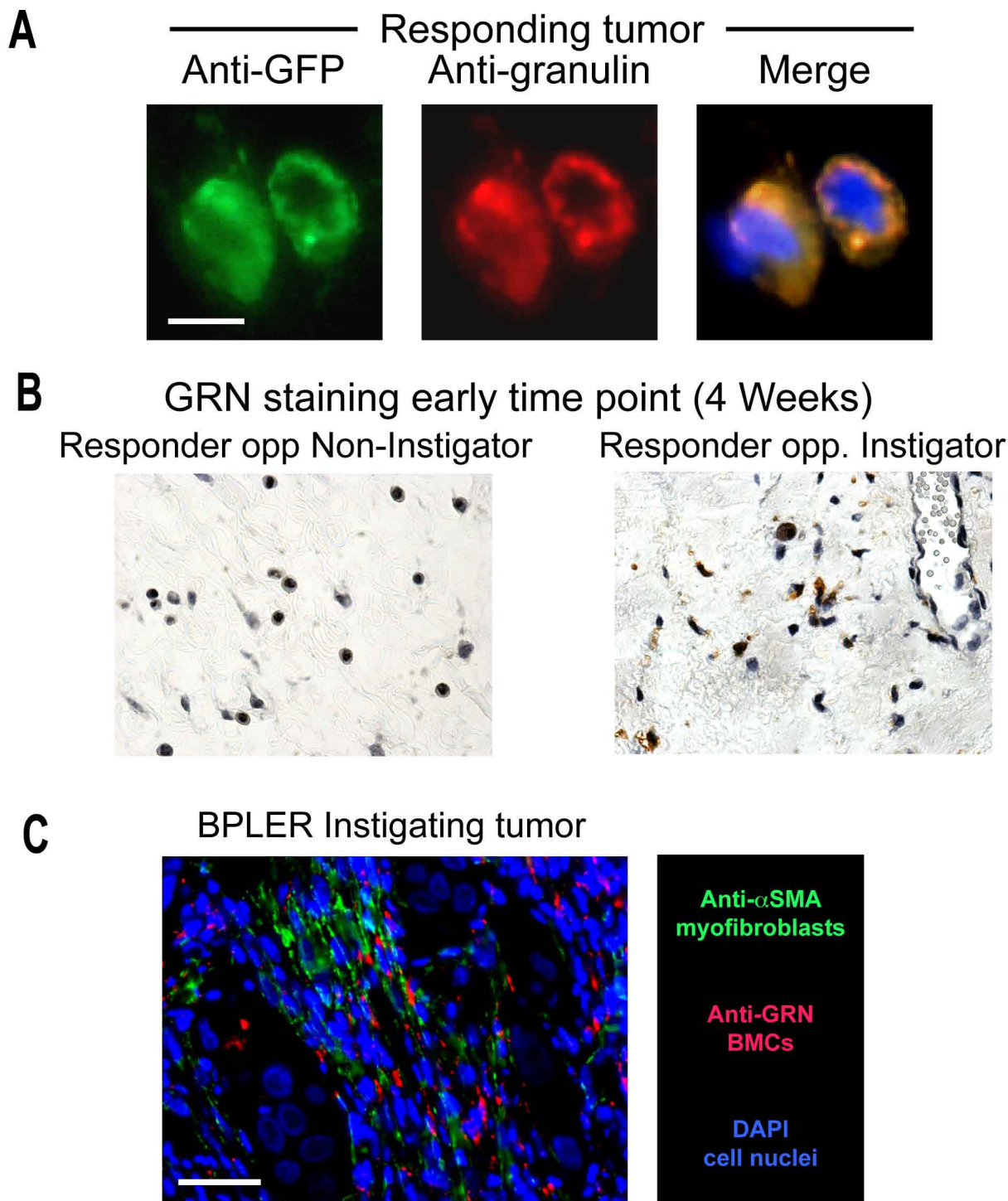

Supplementary Figure 4. GRN+ hematopoietic cells in the tumor stroma are BM-derived but do not give rise directly to tumor myofibroblasts. (A) Immunofluorescent images of responding tumors growing contralaterally to instigating tumors for 4 weeks: staining for GFP+ BM-derived cells (green) and Granulin (red). Analysis indicated that the majority of GRN+ cells in the responding tumor stroma were BM-derived (yellow). Scale bar=12.5 μ m. (B) Staining for GRN (brown) and cell nuclei (blue) in responder plugs recovered opposite non-instigating tumors (left) or instigating tumors (right) 4 weeks after injection. (C) Merged immunofluorescent image of a BPLER instigating tumor after 12 weeks of in vivo growth. GRN+ BMCs (red) were closely associated with stromal myofibroblasts (green); cell nuclei were stained with DAPI (blue). Scale bar = 50 μ m.



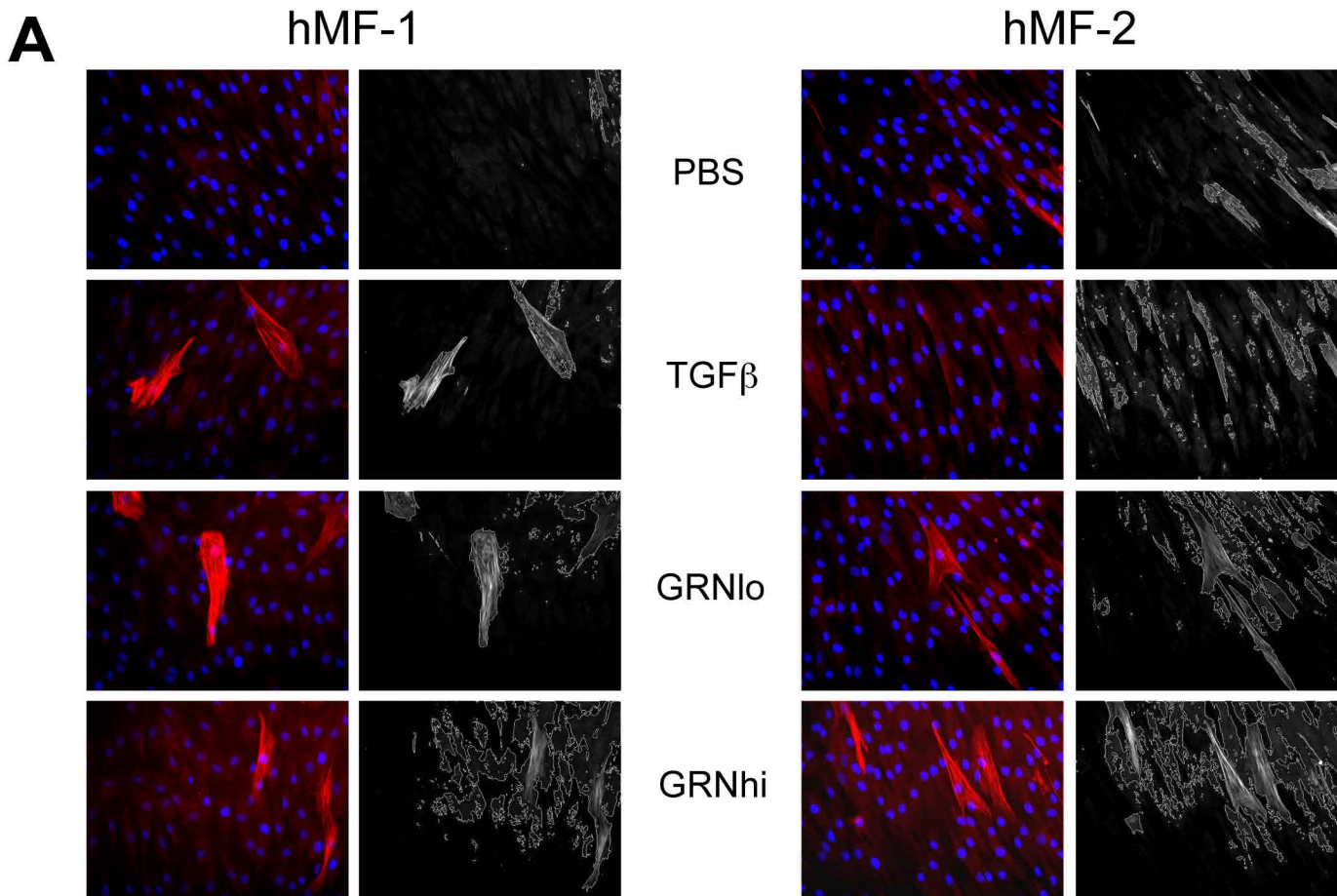

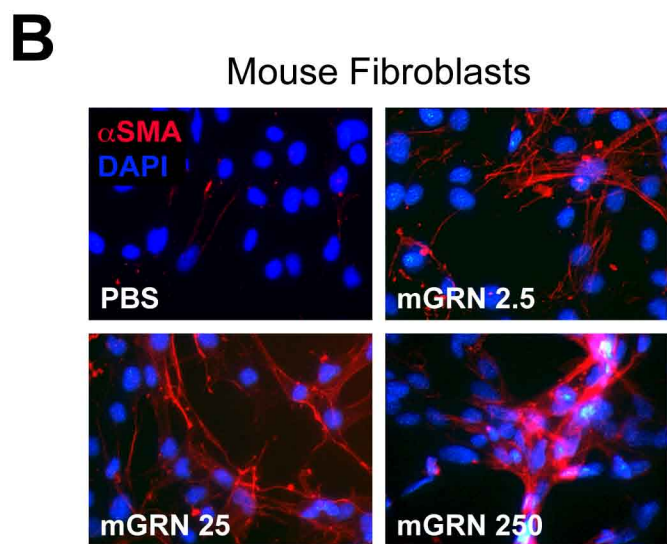

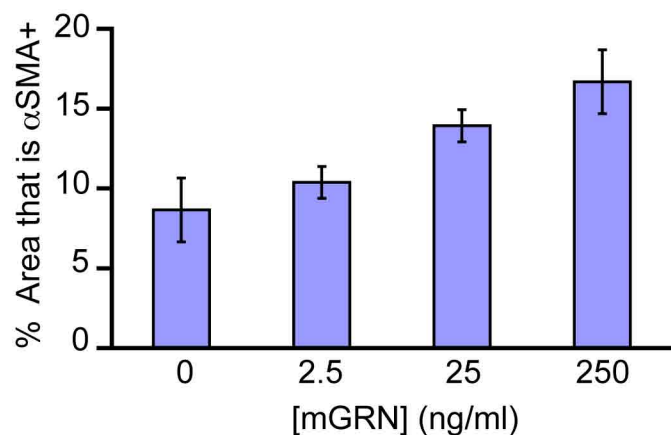

Supplementary Figure 5. GRN induces α SMA expression in human mammary and primary murine fibroblasts in a dose-dependent fashion. (A) Representative images and CellProfiler outlines used for quantification of α SMA (red) expression in two different preparations of cultured primary human mammary fibroblasts (hMF-1 and hMF-2) treated as indicated; cell nuclei were stained with DAPI (blue). This figure corresponds with data represented in Fig 6. **(B)** Cultured primary mouse fibroblasts, CH310T1/2, were treated with control PBS or indicated doses of recombinant mouse GRN and stained for α SMA (red) and DAPI (blue). Graph represents CellProfiler quantification of the percent total image area covered by α SMA+ staining (see Methods) at indicated doses of GRN treatment (n=10 images per group).

A

Responders + hMF + PBS



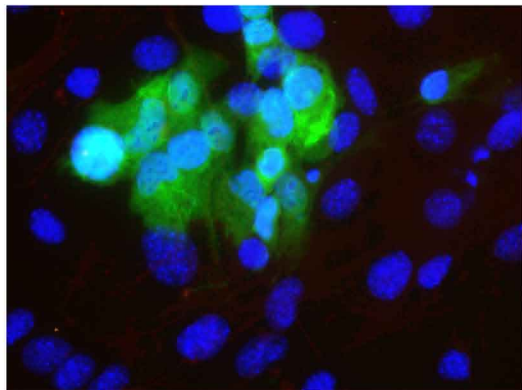

Responders + hMF + GRN



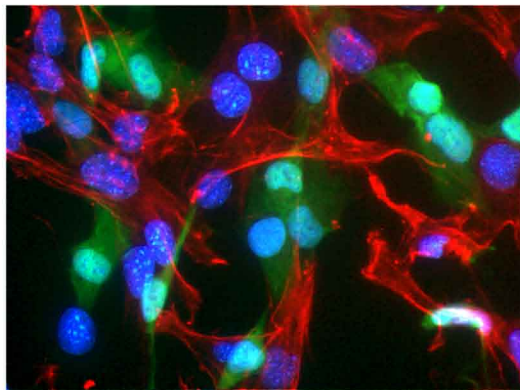

GFP+ Resp

 α SMA

DAPI

B

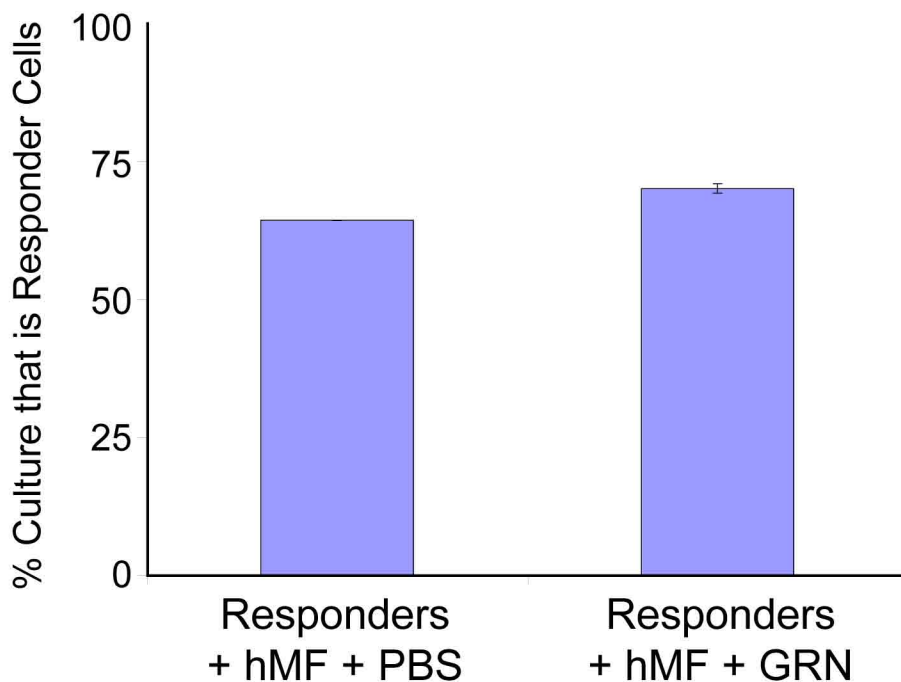

Supplementary Figure 6. GRN-activated fibroblasts do not affect the proliferation of responder cells *in vitro*. (A) Images show GFP+ responding tumor cells (green) co-cultured with human mammary fibroblasts (hMF) at a 1:1 ratio and treated for 6 days with either PBS (left) or GRN (right). Cultures were stained with anti- α SMA to visualize activated fibroblasts (red) and nuclei stained with DAPI (blue). (B) Graph represents the contribution of GFP+ responder cells to the indicated cultures after 6 days, as determined by flow cytometry (n=6 per group). At the start of the experiment (d0), responder cells were cultured with fibroblasts at a ratio of 1:1.

Tissue Microarray Analysis by CellProfiler

GRN Positive Breast Cancer

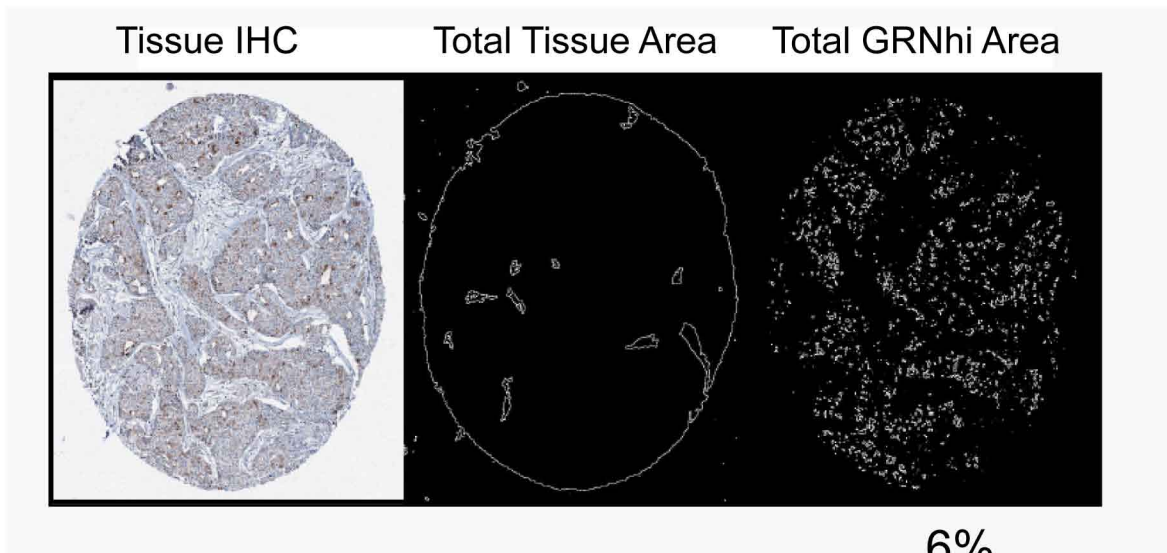

GRN Negative Breast Cancer



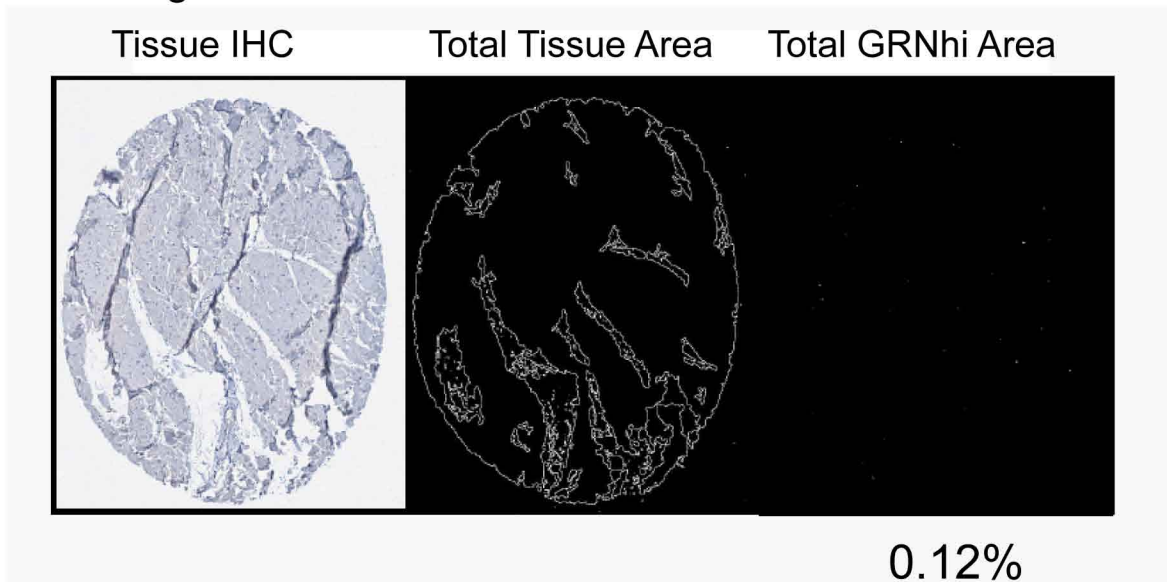

Supplementary Figure 7. CellProfiler analysis of GRN staining of human breast tumor tissue microarray. Examples of a GRN-positive (top) and a GRN-negative (bottom) tumor stained for GRN using antibody HPA028747. Human tissues were stained for GRN (brown, left panels) and outlines of total tissue area (center panels) and high-intensity GRN staining (right panels) were calculated by CellProfiler software. Numbers indicate percentage of total tissue image area occupied by high-intensity GRN expression.

A



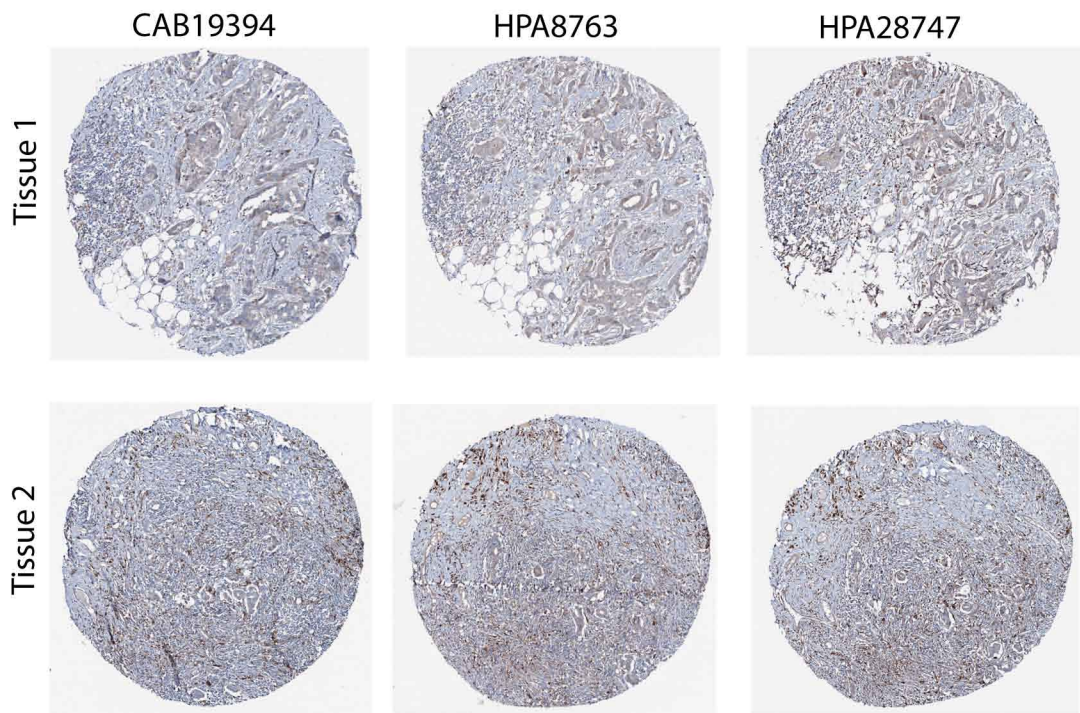

B

	CAB19394			HPA8763		
	Correlation coefficient	Sig (2-tailed)	N	Correlation coefficient	Sig (2-tailed)	N
Age	0.129	0.137	134	0.094	0.281	132
Tumor size	0.180	0.037	134	0.301	0.000	132
Grade	0.150	0.083	134	0.414	0.000	132
Nodal Stage	0.027	0.771	122	0.112	0.227	119
Histological subtype	-0.193	0.026	134	-0.275	0.001	132
Her 2 status	0.021	0.815	131	0.166	0.06	129
Her2 subtype	0.106	0.23	130	0.1	0.259	128
Manual ER status	0.151	0.081	134	-0.251	0.004	132
Manual PR status	0.048	0.579	134	-0.294	0.001	132
Triple negative	0.257	0.003	130	0.211	0.017	128
Molecular subtype	0.132	0.129	134	0.120	0.171	132
Luminal B	0.006	0.947	130	0.067	0.452	128
Luminal A	-0.191	0.032	127	-0.238	0.007	125
Basal	0.257	0.003	130	0.211	0.017	128
KI673g	0.124	0.184	117	0.352	0.000	115

Supplementary Figure 8. GRN staining and clinicopathological characteristics of 144 cases of breast cancer. (A) Representative images of breast tumor tissues stained with anti-GRN antibodies: CAB19394, HPA8763, and HPA28747. **(B)** Correlation of GRN staining (antibodies CAB19394 and HPA8763) with indicated clinicopathologic features in the breast cancer patient cohort used to construct tissue microarrays. Statistically significant positive correlations are represented in red typeface, negative correlations in blue, and no significant correlation in black.

Age		Endocrine treatment		ER status	
Mean	65	No	47	Negative	19
Median	64	Yes	96	Positive	125
(Range)	34-97	Missing	1	PgR status	
Menopausal status		Tamoxifen	67	Negative	44
Pre	20	AI	3	Positive	100
Peri	3	Tam + AI	25	HER2 IHC	
Post	118	Missing	49	0	88
Missing	3	Chemotherapy		1	30
Type of surgery		No	113	2	12
Breast conserving	63	Yes	30	3	9
Mastectomy	81	Missing	1	Missing	5
Multifocal disease		FEC	26	Molecular subtype	
No	107	CMF	3	Normal	7
Yes	37	Taxol	2	Luminal A	8
Tumour size (mm)		Neoadjuvant	2	Luminal B	109
Mean	26	Recurrence		HER2	5
Median	20	No	115	Basal	15
Range	6-145	Yes	29		
<=20 mm (T1)	73	Follow-up			
>20 mm(T2+)	71	Mean	5.78		
Examined nodes		Median	6.55		
Mean	11.40	Range	0.33-7.55		
Median	12.00	Vital status			
Range	0-25	Dead	103		
Nodal Stage		Alive	41		
0	73	Dead from breast cancer	122		
1-3	35	Histological subtype			
>=4	21	Mixed ductal and lobular	3		
Missing	15	Ductal	104		
NHG		Lubular	27		
I	22	Tubular	7		
II	64	Medullary	3		
III	58				

Table S1. Clinicopathologic characteristics of breast cancer patient cohort used to construct tissue microarray.