

Homozygous Mutations in *NEUROD1* Are Responsible for a Novel Syndrome of Permanent Neonatal Diabetes and Neurological Abnormalities

Oscar Rubio-Cabezas,^{1,2} Jayne A.L. Minton,¹ Iren Kantor,³ Denise Williams,⁴ Sian Ellard,¹ and Andrew T. Hattersley¹

OBJECTIVE—*NEUROD1* is expressed in both developing and mature β -cells. Studies in mice suggest that this basic helix-loop-helix transcription factor is critical in the development of endocrine cell lineage. Heterozygous mutations have previously been identified as a rare cause of maturity-onset diabetes of the young (MODY). We aimed to explore the potential contribution of *NEUROD1* mutations in patients with permanent neonatal diabetes.

RESEARCH DESIGN AND METHODS—We sequenced the *NEUROD1* gene in 44 unrelated patients with permanent neonatal diabetes of unknown genetic etiology.

RESULTS—Two homozygous mutations in *NEUROD1* (c.427_428del and c.364dupG) were identified in two patients. Both mutations introduced a frameshift that would be predicted to generate a truncated protein completely lacking the activating domain. Both patients had permanent diabetes diagnosed in the first 2 months of life with no evidence of exocrine pancreatic dysfunction and a morphologically normal pancreas on abdominal imaging. In addition to diabetes, they had learning difficulties, severe cerebellar hypoplasia, profound sensorineural deafness, and visual impairment due to severe myopia and retinal dystrophy.

CONCLUSIONS—We describe a novel clinical syndrome that results from homozygous loss of function mutations in *NEUROD1*. It is characterized by permanent neonatal diabetes and a consistent pattern of neurological abnormalities including cerebellar hypoplasia, learning difficulties, sensorineural deafness, and visual impairment. This syndrome highlights the critical role of *NEUROD1* in both the development of the endocrine pancreas and the central nervous system in humans. *Diabetes* 59:2326–2331, 2010

Monogenic permanent neonatal diabetes (PNDM) is typically diagnosed within the first 6 months of birth in contrast to polygenic autoimmune type 1 diabetes, which is usually diagnosed later in childhood or in young adults (1,2). PNDM is both phenotypically and genetically heterogeneous. Most patients present with isolated diabetes, but in some cases diabetes appears in the context of a more complex multisystemic syndrome. Dominant mutations in three genes (*KCNJ11*, *ABCC8*, and *INS*) are the cause of PNDM in ~50% of cases, and in the majority diabetes is an isolated finding (3,4). Recessive mutations, autosomal or X-linked, have been described in 10 genes (*ABCC8*, *GCK*, *EIF2AK3*, *FOXP3*, *IPF1*, *PTF1A*, *GLIS3*, *SLC2A2*, *SCL19A2*, and *WFS1*). These are rare and often result in extrapancreatic features in addition to neonatal diabetes (3). The genetic cause remains unknown in up to 40% of patients with PNDM (4).

From a pathogenetic perspective, a number of different mechanisms can lead to PNDM. Firstly, β -cells may be present but not functional as in patients with activating mutations in *KCNJ11* and *ABCC8*, the genes encoding the two subunits of the ATP-sensitive K^+ channel (Kir6.2 and SUR1, respectively). Secondly, the number of β -cells may be reduced due to an increased destruction, either by apoptosis (*INS* and *EIF2AK3*) or as a consequence of an autoimmune insult (*FOXP3*). Finally, there may be a reduced number of β -cells as a result of impaired pancreatic development, affecting either the whole pancreas (*IPF1* and *PTF1A*) or endocrine cells (*GLIS3*) specifically (3).

Pancreatic development is coordinated by a complex interplay of signaling pathways and transcription factors that determine early pancreatic specification as well as the later differentiation of exocrine and endocrine lineages (5,6). The basic helix-loop-helix (bHLH) transcription factor *NEUROD1* (also known as *BETA2*) plays an important role in the development of the endocrine pancreas. *NEUROD1* expression, along with *NEUROG3* and *INS1*, specifies the endocrine lineage (7). *Neurod1*^{-/-} mice fail to develop mature islets, leading to ketosis-prone diabetes and death within the first few days of life (8).

Heterozygous loss-of-function mutations in *NEUROD1* have previously been identified as a very rare cause of maturity-onset diabetes of the young (MODY) and late-onset diabetes in humans, with only five families reported to date (9–12). We assessed the role of *NEUROD1* in PNDM and describe two unrelated probands with homozy-

From the ¹Institute of Biomedical and Clinical Science, Peninsula Medical School, University of Exeter, Exeter, U.K.; the ²Department of Endocrinology, Hospital Infantil Universitario Niño Jesús, Madrid, Spain; the ³Department of Pediatrics, J6sa Andr6s Hospital, Ny6regyh6za, Hungary; and the ⁴West Midlands Regional Clinical Genetics Service, Birmingham Women's Hospital, Birmingham, U.K.

Corresponding author: Andrew T. Hattersley, andrew.hattersley@pms.ac.uk. Received 5 January 2010 and accepted 20 June 2010. Published ahead of print at <http://diabetes.diabetesjournals.org> on 23 June 2010. DOI: 10.2337/db10-0011.

O.R.-C., J.A.L.M., and I.K. contributed equally to this study.

© 2010 by the American Diabetes Association. Readers may use this article as long as the work is properly cited, the use is educational and not for profit, and the work is not altered. See <http://creativecommons.org/licenses/by-nc-nd/3.0/> for details.

The costs of publication of this article were defrayed in part by the payment of page charges. This article must therefore be hereby marked "advertisement" in accordance with 18 U.S.C. Section 1734 solely to indicate this fact.

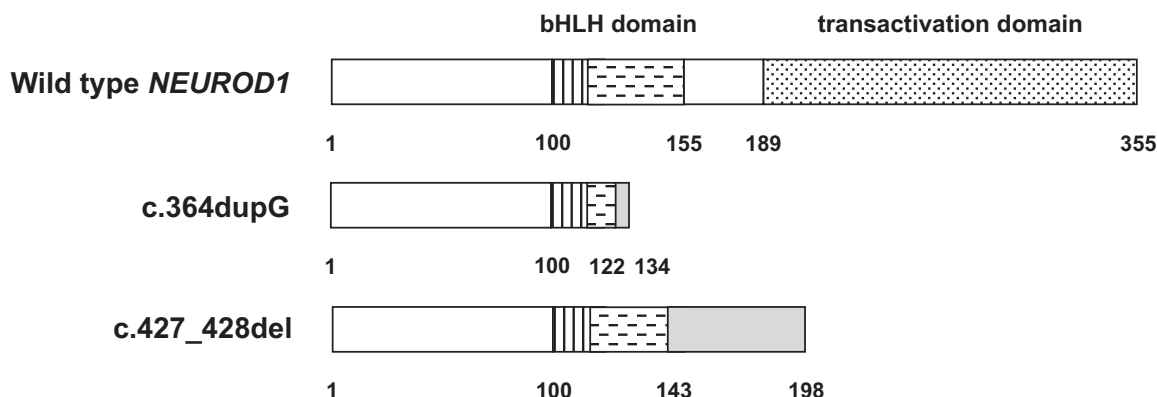

FIG. 1. Schematic organization of *NEUROD1* protein and effect of the two mutations on its structure. Numbers refer to the amino acids bordering the functional domains. Both mutations result in the generation of a truncated protein lacking the transactivation domain. The abnormal protein sequence between the frameshift and the termination codon is colored in gray.

gous truncating *NEUROD1* mutations who have PNDM and similar neurological abnormalities.

RESEARCH DESIGN AND METHODS

This study was conducted in accordance with the Declaration of Helsinki. The study protocol was approved by the local ethics committee, and written informed consent was obtained from the parents or guardians of each patient. **Study population.** We studied 44 probands with PNDM diagnosed before 6 months of age, who had been referred to the Molecular Genetics Laboratory at the Peninsula Medical School in Exeter, U.K. Mutations in *KCNJ11*, *ABCC8*, *INS*, and *GCK* had been excluded. The relevant clinical information was obtained from the medical records.

NEUROD1 gene analysis. Genomic DNA was extracted from peripheral leukocytes using standard procedures. The single coding exon of *NEUROD1* was PCR amplified in three overlapping fragments using specific primers for each amplicon tagged with 5' M13 tails to allow sequencing to be performed with a universal M13 primer (primers and conditions available upon request). Single-strand sequencing was carried out using standard methods on an ABI 3730 sequencer (Applied Biosystems, Warrington, U.K.). Sequences were compared with the published template (accession no. NM_002500) using Mutation Surveyor (version 3.20; SoftGenetics). Sequence variants were tested for their presence in family members whenever DNA was available.

Homozygosity mapping. High-density single nucleotide polymorphism (SNP) genotyping was carried out on the Affymetrix human 10K Xba chip by Medical Solutions Nottingham (formerly GeneService) (Nottingham, U.K.). Processing of genomic DNA was performed in accordance with the Affymetrix protocol. In-house Perl scripts were developed to automatically identify genomic homozygous segments, defined by at least 20 consecutive homozygous SNPs marking a region that exceeded 3 cM (13).

RESULTS

Molecular genetics. Two novel homozygous mutations in *NEUROD1*, a single base pair duplication (c.364dupG) and a two-base pair CT deletion (c.427_428del), were identified in two unrelated probands. Both mutations result in a frameshift and a premature truncation of the C terminus of the expressed protein (p.Asp122Glyfs*12 and p.Leu143Alafs*55, respectively), leading to mutated proteins completely lacking the transactivation domain (Fig. 1). These mutations had not been previously documented and were not present in 200 alleles from healthy unrelated individuals. No mutations were identified in the remaining 42 patients.

The two homozygous probands inherited the mutation from their heterozygous parents (Fig. 2). In family A with the c.364dupG mutation, parents were known to be first cousins and, consistent with parental consanguinity, SNP genotyping analysis of the proband revealed a total genomic homozygosity value of 6.0% (13). The mutation-containing homozygous segment was the largest homozygous segment (46.6-Mb long) and spanned 2q31.1–2q36.1 delimited by the SNPs rs726032

to rs724149. In contrast, in family B, the parents of the patient with the homozygous c.427_428del mutation were not known to be related and, in keeping with this, total genomic homozygosity value was very low (0.3%). However, the mutation in both parents was inherited on an extended haplotype of 10.4 Mb between positions Chr2q31.1–32.1 (SNPs rs2884471–rs722385), suggesting that the mutation arose from a single common ancestor.

Clinical features. The two probands were diagnosed with permanent diabetes within the first 2 months of life and had presented with intrauterine growth retardation (birth weights 1,490 and 2,230 g at 34 and 38 weeks of gestation, respectively), reflecting reduced insulin secretion in utero. They had no evidence of pancreatic exocrine dysfunction and normal pancreatic size on abdominal scanning (see supplementary information, available in an online appendix [<http://diabetes.diabetesjournals.org/cgi/content/full/db10-0011/DC1>]). In addition to diabetes, they presented with a similar pattern of neurological abnormalities including moderate-to-severe developmental delay, profound sensorineural deafness, and visual impairment due to myopia and diffuse retinal dystrophy. Brain magnetic resonance imaging scans showed severe cerebellar hypoplasia with no other major intracranial abnormalities (Fig. 3 and supplementary information). A more detailed clinical description is given in Table 1.

There was limited availability of other family members for genetic and clinical testing. The diabetes status, age of diagnosis, treatment, and genetic testing result of family members are shown in Fig. 2. We assessed glucose tolerance in the four parents of the two probands who were proven heterozygous carriers of the mutations. In family A (c.364dupG mutation), the mother had been diagnosed with type 2 diabetes at 33 years, despite having a normal BMI, and was treated with glicazide. In contrast, the father (also aged 33 years) had normal fasting (4–6 mmol/l) and postprandial (5–7 mmol/l) blood glucose levels on several occasions. In family B (c.427_428del mutation), the mother and father underwent standard oral glucose tolerance tests (aged 33 and 37 years, respectively) that confirmed normal glucose tolerance (6.2 and 4.8 mmol/l, respectively, at 2 h). No heterozygous family members in either family had any developmental delay or neurological features on clinical examination.

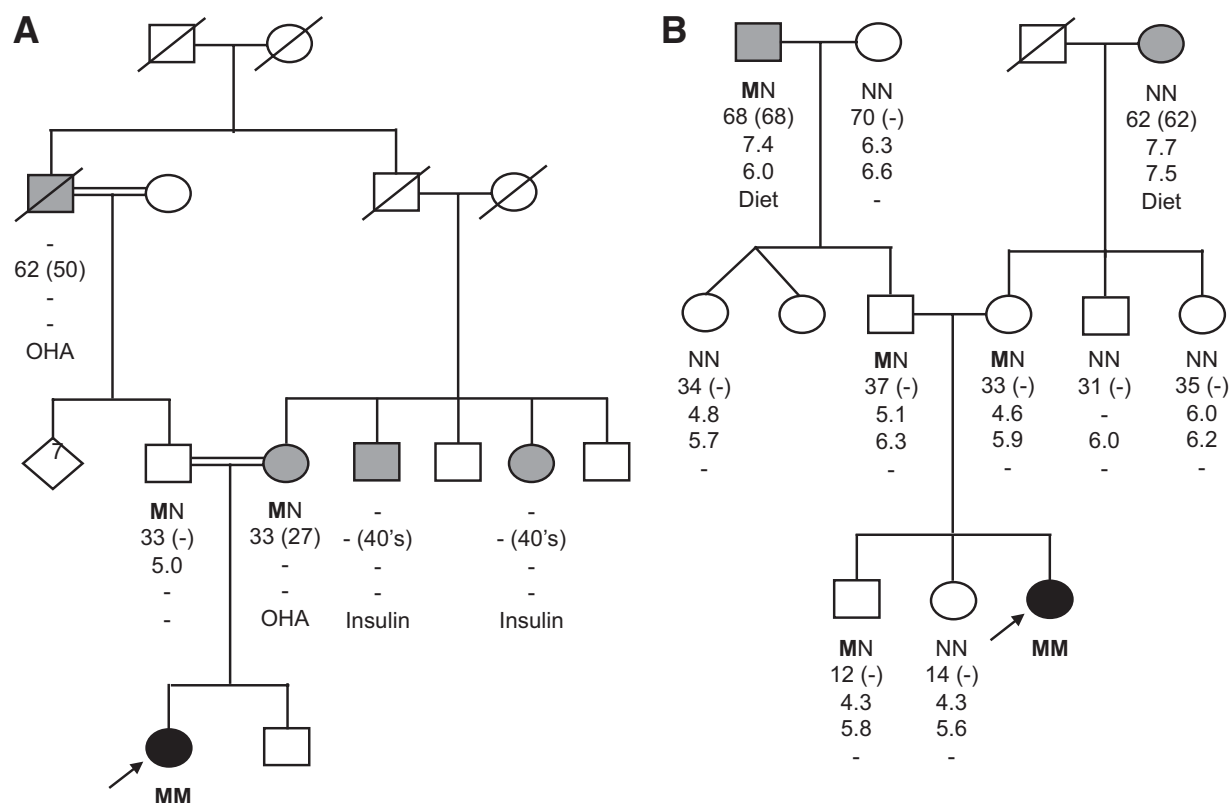

FIG. 2. Extended pedigrees of the two families showing inheritance of *NEUROD1* mutations (family A, c.364dupG [A]; family B, c.427_428del [B]). Genotype is shown underneath each symbol; M and N denote mutant and wild-type alleles, respectively. Directly below the genotype is the age of the individual at testing or the age at diagnosis of diabetes if diabetic, followed by the most recent treatment for diabetes. Subjects who were genotyped were tested for diabetes. Squares represent male family members, and circles represent female subjects. Black-filled symbols denote patients with neonatal diabetes, and gray-filled symbols represent patients with later-onset diabetes. A dash denotes information not applicable or not available. An arrow denotes the proband in each family. OHA, oral hypoglycemic agents.

DISCUSSION

We report the first two cases of PNDM caused by homozygous mutations in *NEUROD1*. The patients with this novel autosomal recessive syndrome not only had early-onset permanent diabetes but also presented with developmental delay, cerebellar hypoplasia, and hearing and visual impairment. This is the 13th gene in which mutations have

been described in patients with permanent neonatal diabetes.

NEUROD1, a tissue-specific member of the bHLH family of transcription factors, is expressed in developing pancreatic islets and in mature β -cells. It forms a heterodimer with the ubiquitous bHLH transcription factor E47 that binds to specific E-box motifs on specific

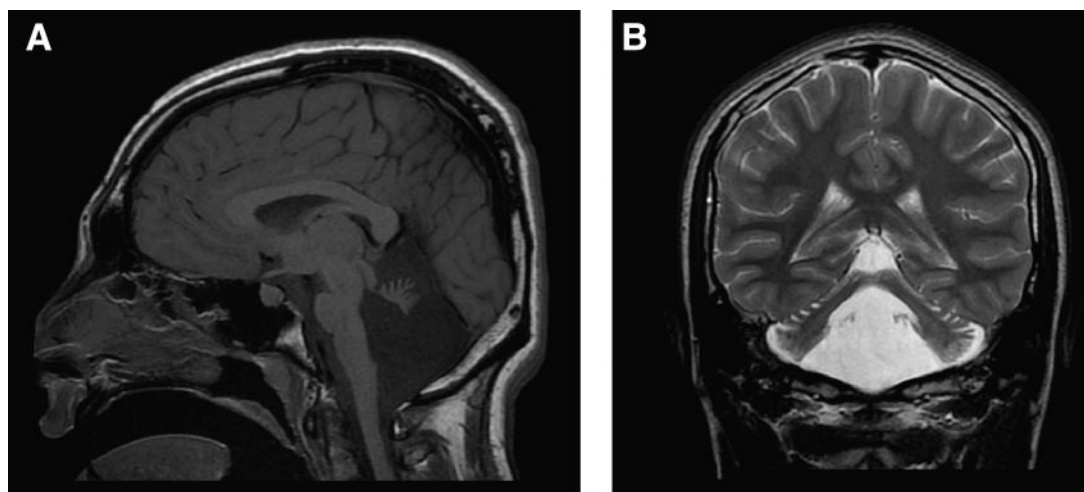

FIG. 3. Magnetic resonance imaging of the brain in a proband from family A demonstrating the typical neuroimaging findings of *NEUROD1*-PNDM. **A:** Sagittal T1-weighted image. **B:** Coronal T2-weighted image. There is significant cerebellar hypoplasia, particularly of cerebellar vermis inferiorly, the posterior fossa is well formed. Supratentorial midline structures and myelination are normal.

TABLE 1
Clinical features of the two patients with homozygous *NEUROD1* mutations

	Case A (c.364dupG)	Case B (c.427_428del)
Sex	Female	Female
Country of origin	Pakistan	Hungary
Parental consanguinity	Yes (first cousins)	No
Birth information		
Gestational age (weeks)	34	38
Birth weight (g)	1,490	2,230
Birth weight (SDS)	−2.06	−1.92
Diabetes		
Age at diagnosis (weeks)	8	4
Blood glucose (mmol/l)	31.8	24.0
Ketosis	Yes	No
C-peptide	N/A	Undetectable
Exocrine function	Normal	Normal
Pancreas size	Normal (MRI scan)	Normal (CT scan)
Current insulin dose (units · kg ^{−1} · day ^{−1})	1.1	Not known
Neurological features		
Developmental delay	Yes	Yes
Cerebellar hypoplasia	Severe cerebellar hypoplasia on MRI	Severe cerebellar hypoplasia on MRI
Sensori-neural deafness	Yes (hearing aids [80 dB loss])	Yes (hearing aids)
Visual impairment	Severe myopia, diffuse retinal dystrophy (ERG reduced to approx. 25%)	Moderate myopia, pigmental epithelial atrophy and enlarged fovea
Seizures	No epilepsy; two hypoglycemic seizures (at 7 and 15 years)	No epilepsy

CT, computed tomography; ERG, electroretinography; MRI, magnetic resonance imaging; SDS, SD score.

target genes, including *INS*, *GCK*, and *ABCC8*, to regulate their expression (14–16). The two homozygous *NEUROD1* mutations both introduce a frameshift that results in truncated proteins lacking the transactivation domain, which has been shown to be important for the interaction of *NEUROD1* with its main coactivator, p300 (17). These are likely to have no biological activity, as shown previously for a different frameshift mutation (c.616dupC, p.His206Profs*38) identified in a patient with *NEUROD1*-MODY (9). The two patients have a remarkably consistent phenotype (Table 1), with clinical features in keeping with the known expression and biology of this transcription factor, and this provides further evidence that the homozygous mutations in *NEUROD1* are causative.

Both patients have neonatal diabetes but a normal pancreas on scanning and no evidence of exocrine dysfunction. This is consistent with the central role of *NEUROD1* in islet development. Mice lacking *Neurod1* die shortly after birth from severe diabetic ketoacidosis (8). Histological examination of the *Neurod1*-deficient pancreas shows an impaired islet morphogenesis with a reduction in the number of endocrine cells—especially β -cells (8).

In addition to diabetes, our two patients presented with a similar pattern of neurological features, including developmental delay, cerebellar hypoplasia, and visual and hearing impairment. This is in keeping with the abundant expression of *NEUROD1* in the developing and mature nervous system. Interestingly, the initial *Neurod1*-null mice that rapidly died from diabetes had

TABLE 2
Comparison of the major features seen in *Neurod1*-deficient mice (refs. 8 and 18–22) and *NEUROD1*-deficient patients with homozygous *NEUROD1* mutations

	Mouse model	Patient features
Endocrine pancreas	<ul style="list-style-type: none"> ● Early-onset ketosis-prone diabetes ● Failure of mature islets development 	● Permanent neonatal diabetes
Exocrine pancreas	<ul style="list-style-type: none"> ● Striking reduction in both beta and alpha cells 	● Normal
Enteroendocrine cells	<ul style="list-style-type: none"> ● Postnatal-onset acinar cell polarity defects (indirect effect?) ● Lack of secretin- and cholecystokinin-producing cells (remaining enteroendocrine cells normal) 	● Not known
Cerebral cortex	<ul style="list-style-type: none"> ● Normal 	● Normal
Dentate gyrus (hippocampus)	<ul style="list-style-type: none"> ● Seizures ● >95% decrease of granule cells 	● No epilepsy
Cerebellum	<ul style="list-style-type: none"> ● Severe hypoplasia ● Impaired coordination and ataxia ● Decrease of granule cells 	<ul style="list-style-type: none"> ● Severe hypoplasia ● Ataxia
Retina	<ul style="list-style-type: none"> ● Blindness ● Decreased synapses and loss of outer nuclear layer 	<ul style="list-style-type: none"> ● Myopia ● Retinal dysfunction
Inner ear	<ul style="list-style-type: none"> ● Deafness and imbalance ● Shortened cochlear duct, sensory epithelia abnormalities, and degeneration of acoustic ganglions 	● Sensorineural deafness

no obvious anatomic and histologic abnormalities of the brain (8). However, it is possible to explore the role of *Neurod1* in the nervous system by rescuing *Neurod1*-null mice either by expressing a transgene encoding the mouse *Neurod1* gene under the insulin promoter (18) or by crossing the null mutation into a different genetic background to reduce the severity of the diabetes (19). The rescued *Neurod1*-null mice show a similar neuronal phenotype consisting of impaired balance, ataxic gait, circling, and swaying head movement as a result of impaired cerebellum development (18–20). Furthermore, rescued *Neurod1*-deficient mice have abnormal hearing and vision as a result of severe sensory neuronal defects in the inner ear and neural retina, respectively (20–22). The main feature seen in the mouse that was not present in our patients was epilepsy (19). The remarkable similarity between the *NEUROD1*-deficient patients and the *Neurod1*-deficient mice (Table 2) strongly supports a similar biological role of this transcription factor across species.

Homozygous mutations in *PTF1A*, which encodes another bHLH transcription factor, also cause a syndrome of neonatal diabetes and cerebellar hypoplasia/aplasia (23). However, in this condition the pancreatic phenotype is not limited to the islets; affected patients have pancreatic hypoplasia/aplasia. In keeping with the islets representing <1% of the endocrine pancreas, the size of the pancreas was found to be normal in our two patients with homozygous *NEUROD1* mutations. This suggests that shared developmental pathways are important during development in the pancreas and the cerebellum.

Although heterozygous loss-of-function mutations in *NEUROD1* have previously been identified as a very rare cause of diabetes in humans (9–12), diabetes was present in only one of four heterozygous mutation-carrying parents. Their age at the time of the study ranged from 33 to 39 years and does not exclude the possibility of developing diabetes later in life. In addition, incomplete penetrance has been described in some of the families with *NEUROD1* diabetes (9). Homozygous mutations in other known MODY genes, namely *GCK* and *IPF1*, have previously been associated with isolated PNDM and isolated pancreatic agenesis, respectively (24,25). We have shown that homozygous mutations in another MODY gene are also associated with a more severe phenotype of neonatal diabetes.

In conclusion, homozygous mutations in *NEUROD1* constitute a rare novel autosomal recessive cause of neonatal diabetes with severe neurological abnormalities. This confirms the important role that *NEUROD1* plays in the development of both the pancreas and the nervous system in humans.

ACKNOWLEDGMENTS

This work was funded by European Union FP6 Integrated Program 2006–2010 EuroDia (LSHM-CT-2006-518153) and the Wellcome Trust (grants 067463/Z/2/Z and 083270/Z/07/Z). O.R.-C. is supported by an “Ayuda para contratos post-Formación Sanitaria Especializada” from the “Instituto de Salud Carlos III” (FIS CM06/00013). S.E. is employed as a core member of staff within the National Institute for Health Research-funded Peninsula Clinical Research Facility. A.T.H. was a Wellcome Trust Research Leave Fellow.

No potential conflicts of interest relevant to this article were reported.

O.R.-C. researched clinical data and wrote the manuscript. J.A.L.M. researched molecular genetic data and reviewed the manuscript. I.K. and D.W. researched clinical data and reviewed the manuscript. S.E. and A.T.H. reviewed and edited the manuscript.

We thank Ann-Marie Patch from the Peninsula Medical School for her excellent support with homozygosity mapping analysis.

REFERENCES

- Iafusco D, Stazi MA, Cotichini R, Cotellessa M, Martinucci ME, Mazzella M, Cherubini V, Barbetti F, Martinetti M, Cerutti F, Prisco F, the Early Onset Diabetes Study Group of the Italian Society of Paediatric Endocrinology and Diabetology. Permanent diabetes mellitus in the first year of life. *Diabetologia* 2002;45: 798–804
- Edghill EL, Dix RJ, Flanagan SE, Bingley PJ, Hattersley AT, Ellard S, Gillespie KM. HLA genotyping supports a nonautoimmune etiology in patients diagnosed with diabetes under the age of 6 months. *Diabetes* 2006;55:1895–1898
- Aguilar-Bryan L, Bryan J. Neonatal diabetes mellitus. *Endocr Rev* 2008;29: 265–291
- Edghill EL, Flanagan SE, Patch AM, Boustred C, Parrish A, Shields B, Shepherd MH, Hussain K, Kapoor RR, Malecki M, MacDonald MJ, Støyer J, Steiner DF, Philipson LH, Bell GI, the Neonatal Diabetes International Collaborative Group, Hattersley AT, Ellard S. Insulin mutation screening in 1,044 patients with diabetes: mutations in the *INS* gene are a common cause of neonatal diabetes but a rare cause of diabetes diagnosed in childhood or adulthood. *Diabetes* 2008;57:1034–1042
- Habener JF, Kemp DM, Thomas MK. Minireview: transcriptional regulation in pancreatic development. *Endocrinology* 2005;146:1025–1034
- Oliver-Krasinski JM, Stoffers DA. On the origin of the beta cell. *Genes Dev* 2008;22:1998–2021
- Bernardo AS, Hay CW, Docherty K. Pancreatic transcription factors and their role in the birth, life and survival of the pancreatic beta cell. *Mol Cell Endocrinol* 2008;294:1–9
- Naya FJ, Huang HP, Qiu Y, Mutoh H, DeMayo FJ, Leiter AB, Tsai MJ. Diabetes, defective pancreatic morphogenesis, and abnormal enteroendocrine differentiation in *BETA2/neuroD*-deficient mice. *Genes Dev* 1997;11: 2323–2334
- Malecki MT, Jhala US, Antonellis A, Fields L, Doria A, Orban T, Saad M, Warram JH, Montminy M, Krolewski AS. Mutations in *NEUROD1* are associated with the development of type 2 diabetes mellitus. *Nat Genet* 1999;23:323–328
- Kristinsson SY, Thorolfsson ET, Talseth B, Steingrimsdottir E, Thorsson AV, Helgason T, Hreidarsson AB, Arngrimsson R. MODY in Iceland is associated with mutations in *HNF1alpha* and a novel mutation in *NeuroD1*. *Diabetologia* 2001;44:2098–2103
- Liu L, Furuta H, Minami A, Zheng T, Jia W, Nanjo K, Xiang K. A novel mutation, Ser159Pro in the *NeuroD1/BETA2* gene contributes to the development of diabetes in a Chinese potential MODY family. *Mol Cell Biochem* 2007;303:115–120
- Gonsorciková L, Pruhová S, Cineke O, Ek J, Pelikánová T, Jørgensen T, Eiberg H, Pedersen O, Hansen T, Lebl J. Autosomal inheritance of diabetes in two families characterized by obesity and a novel H241Q mutation in *NEUROD1*. *Pediatr Diabetes* 2008;9:367–372
- Woods CG, Cox J, Springell K, Hampshire DJ, Mohamed MD, McKibbin M, Stern R, Raymond FL, Sandford R, Malik Sharif S, Karbani G, Ahmed M, Bond J, Clayton D, Inglehearn CF. Quantification of homozygosity in consanguineous individuals with autosomal recessive disease. *Am J Hum Genet* 2006;78:889–896
- Naya FJ, Stellrecht CM, Tsai MJ. Tissue-specific regulation of the insulin gene by a novel basic helix-loop-helix transcription factor. *Genes Dev* 1995;9:1009–1019
- Cerf ME. Transcription factors regulating beta-cell function. *Eur J Endocrinol* 2006;155:671–679
- Chae JH, Stein GH, Lee JE. *NeuroD*: the predicted and the surprising. *Mol Cells* 2004;18:271–288
- Sharma A, Moore M, Marcora E, Lee JE, Qiu Y, Samaras S, Stein R. The *NeuroD1/BETA2* sequences essential for insulin gene transcription colocalize with those necessary for neurogenesis and p300/CREB binding protein binding. *Mol Cell Biol* 1999;19:704–713
- Miyata T, Maeda T, Lee JE. *NeuroD* is required for differentiation of the

- granule cells in the cerebellum and hippocampus. *Genes Dev* 1999;13:1647–1652
19. Liu M, Pleasure SJ, Collins AE, Noebels JL, Naya FJ, Tsai MJ, Lowenstein DH. Loss of BETA2/NeuroD leads to malformation of the dentate gyrus and epilepsy. *Proc Natl Acad Sci U S A* 2000;97:865–870
 20. Liu M, Pereira FA, Price SD, Chu MJ, Shope C, Himes D, Eatock RA, Brownell WE, Lysakowski A, Tsai MJ. Essential role of BETA2/NeuroD1 in development of the vestibular and auditory systems. *Genes Dev* 2000;14:2839–2854
 21. Morrow EM, Furukawa T, Lee JE, Cepko CL. NeuroD regulates multiple functions in the developing neural retina in rodent. *Development* 1999;126:23–36
 22. Pennesi ME, Cho JH, Yang Z, Wu SH, Zhang J, Wu SM, Tsai MJ. BETA2/NeuroD1 null mice: a new model for transcription factor-dependent photoreceptor degeneration. *J Neurosci* 2003;23:453–461
 23. Sellick GS, Barker KT, Stolte-Dijkstra I, Fleischmann C, Coleman RJ, Garrett C, Gloyn AL, Edghill EL, Hattersley AT, Wellauer PK, Goodwin G, Houlston RS. Mutations in PTF1A cause pancreatic and cerebellar agenesis. *Nat Genet* 2004;36:1301–1305
 24. Njølstad PR, Søvik O, Cuesta-Muñoz A, Bjørkhaug L, Massa O, Barbetti F, Undlien DE, Shiota C, Magnuson MA, Molven A, Matschinsky FM, Bell GI. Neonatal diabetes mellitus due to complete glucokinase deficiency. *N Engl J Med* 2001;344:1588–1592
 25. Stoffers DA, Zinkin NT, Stanojevic V, Clarke WL, Habener JF. Pancreatic agenesis attributable to a single nucleotide deletion in the human IPF1 gene coding sequence. *Nat Genet* 1997;15:106–110